**S.J.M SUPER SPECIALITY HOSPITAL,  
IVF AND TRAUMA CENTRE**

**X-RAY REPORT**



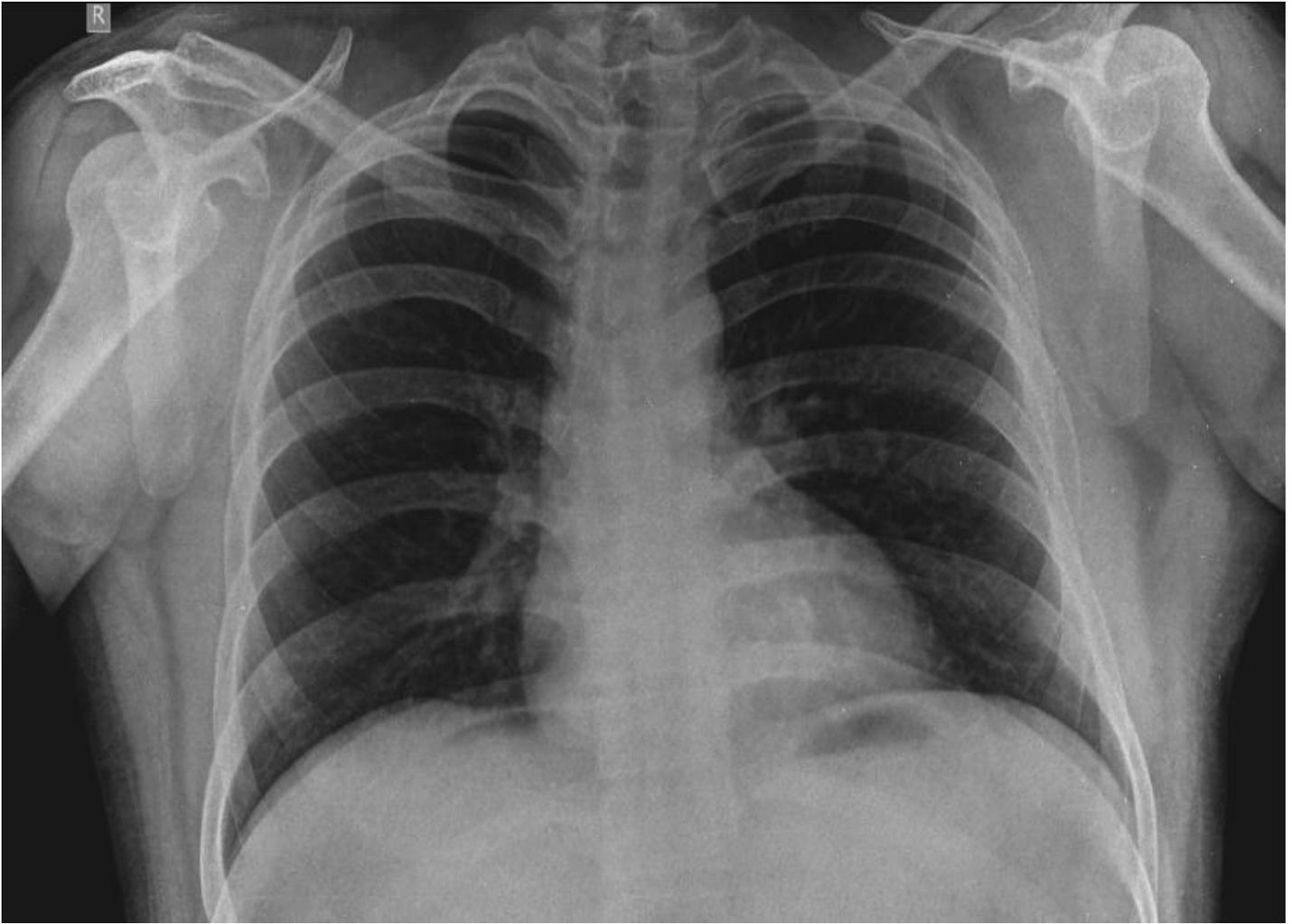

<b>Patient ID.</b>	19021(OPD)	<b>Name</b>	DHARMENDRA KUMAR	<b>Sex/Age</b>	M/34 YR.Y
<b>Date</b>	05-06-2022 01:24 PM	<b>Ref. Physician</b>	BANK OF BARODA	<b>Chest, CHEST</b>	

### **X-RAY CHEST PA VIEW**

#### **OBSERVATION:**

The lung fields are clear.

Both hila are normal.

Cardiophrenic and costophrenic angles are normal.

The trachea is central.

The mediastinal and cardiac silhouette are normal.

Cardiothoracic ratio is normal.

Bones of the thoracic cage are normal.

Soft tissues of the chest wall are normal.

#### **IMPRESSION:**

- **No significant abnormality seen.**



Dr. SANTOSH BHARAT RATHOD  
MBBS,DNB  
CONSULTANT RADIOLOGIST