

Dr. Shalini Shetty
 MBBS, MS (Oph), FRCS (UK)
 Sr. Consultant - Ophthalmology

Place Label Here **Mr: MD Mukhtar Ansari**
30/M 1138501



If label not available, write Pt. Name, UHID No.,
 Age, Sex, Date, Name of Treating Physician

Allergies :	Fall Risk Assessment		Wt: _____ Ht: _____ T: _____ P: _____ BP: _____
	H/o fall (within 1 year)	Yes No	Pain _____/10 <input type="checkbox"/> Psychological & Social Assessment done
Mobility Aid	Yes No		
Gait	Dep. Indep		

Routine Eye test

R L
 6/6 6/6
 without glasses
 N/G N/G

Colour vision

Medicine Reconciliation Dose & Frequency
 Advice & Plan

$$\frac{17}{17}$$

$$\frac{17}{17}$$

Clinically normal
 Kindly get this document scanned at the counter for the record purpose

[Signature]
 Signature and Date

DEPT. OF APOLLO HEALTH CHECK



CASE RECORD

AHB 0001138501 MR. MD MUKHTAR ANSARI Age: 30 Year(s) Year(s)/Male 25 Mar 2023 9:52:06 AM	Age :	Sex : M/F
Age :		UHID :

Physical Examination

General :	Build	Height 165.5	Weight 70.3	BMI :
	Anaemia	Icterus	Cyanosis	Clubbing
		Oedema	Glands	

HEAD & NECK :

ENT :

CVS :

Heart Rate & Rhythm	all bpm
B.P. : Supine	$\frac{125}{84}$ Sitting
	Standing $SpO_2 98\%$
Chest shape	normal
Heart Sounds	<u>Echo</u> <u>Screening</u> <u>Report</u>
Murmurs	- Normal LV. Syst. funct.
	No RHTA, EF: 60%
Thrills	

RS :

Rate & Type	
Breath Sounds	

87-Cm

Dr. MEHTA .Y
MBBS, DNB (Family Medicine)
Senior Consultant
Reg. No. : ANP20010000845KTK

AUB - 1138501

Place Label Here

MR. MD AMUKHTAR ANSARI

Age - 30

If label not available, write Pt. Name, UHID No.,
Age, Sex, Date, Name of Treating Physician

Form # OP1



Allergies : <u>NIL</u>	Fall Risk Assessment		Wt: <u>70.3</u> Ht: <u>165-5</u> T: _____ P: <u>94</u> BP: <u>125/84</u>
	H/o fall (within 1 year)	Yes <input type="checkbox"/> No <input checked="" type="checkbox"/>	Pain <u>0</u> /10 <input checked="" type="checkbox"/> Psychological & Social Assessment done
Mobility Aid	Yes <input type="checkbox"/> No <input checked="" type="checkbox"/>		
Gait	Dep. <input checked="" type="checkbox"/> Indep. <input type="checkbox"/>		

- ① Thrombocytopenia - Ethnic
- ② Mildly elevated CrATP
- ③ LDL-C-113, TG-168
- ④

Adv

Low fat, low carb diet
Regular exercise -
Good Hydration :

Kindly get this document scanned at the counter for the record purpose


Signature and Date



DEPARTMENT OF BIOCHEMISTRY

Name : Mr. MD MUKHTAR ANSARI
 UHID : AHB.0001138501 / AHBHC120014
 SIN \ LRN : 8629393 \ 3765124
 Specimen : Plasma
 Ref Doctor : Dr. MHC

Age : 30Yr 3Mth 5Days Gender : Male
 W/BNo/RefNo : AHC



Collected on : 25-MAR-2023 01:01:23 PM Received on : 25-MAR-2023 02:15:48 PM Reported on : 25-MAR-2023 02:47:29 PM

2022 MEDIWHEEL FULL BODY HEALTH CHECK UP MALE BELOW 40 YEARS

TEST NAME	RESULT	BIOLOGICAL REFERENCE INTERVALS	UNITS
GLUCOSE - SERUM / PLASMA (POST PRANDIAL) (HEXO KINASE)	74	Non-Diabetic : <=140	mg/dL
GLUCOSE - PLASMA (POST PRANDIAL)		Impaired Glucose Tolerance : 140-199 Diabetic : >=200	

Report Status:Final
 * - Abnormal Value

* END OF REPORT *

Govindaraju N L

CHECKED BY 1254311
 723076

Printed On : 25-MAR-2023 03:08:42 PM

GOVINDARAJU N L Dr.SABHARI PRIYA S
 Clinical Biochemist Registrar

APOLLO HOSPITALS

Patient Details
 Date: 25-Mar-23
 Name: MUKHTAR ANSARI MD ID: abb138501
 Age: 30 y Sex: M

Time: 13:05:26

Height: 165 cms

Weight: 70 Kgs



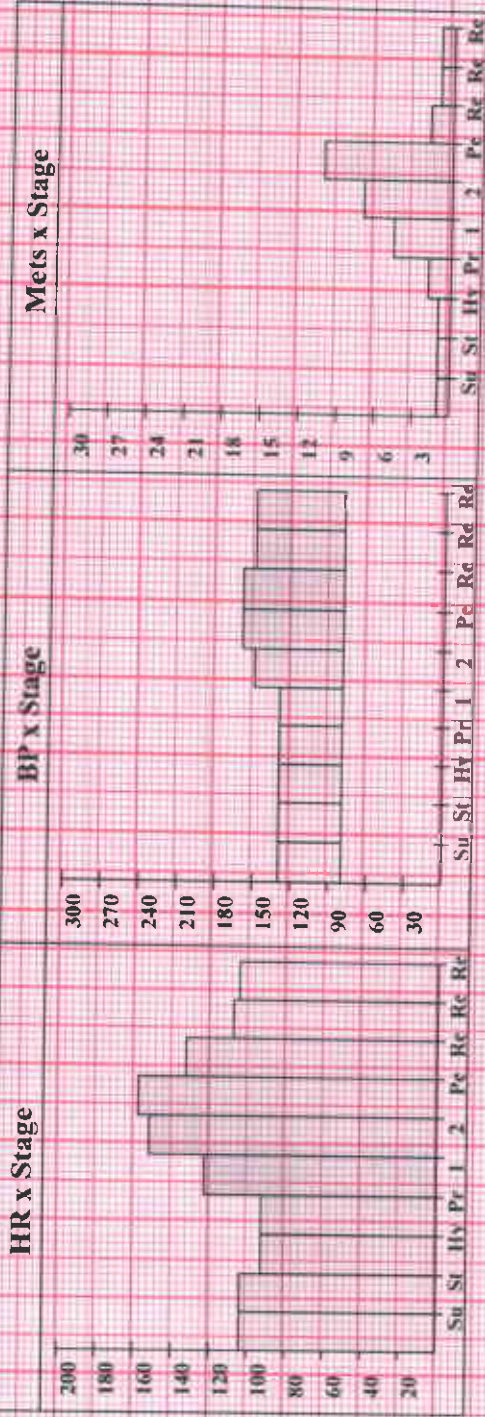

Interpretation

GOOD EFFORT TOLERANCE
 NORMAL HR AND BP RESPONSE
 NO ANGINA OR ARRHYTHMIAS
 NO SIGNIFICANT ST-T CHANGES NOTED
 IMP:- STRESS TEST NEGATIVE FOR INDUCIBLE ISCHEMIA

Doctor: DR K M NAIR

Ref. Doctor: AHC

YOUR CLINICAL TEST RESULTS

Mr. MD MUKHTAR ANSARI

MALE / 30 Yrs / AHB.0001138501 / AHBHC120014

2022 MEDIWHEEL FULL BODY HEALTH CHECK UP MALE BELOW 40 YEARS

Date : 25/03/2023

HEMOGRAM

Test Name	Result	Unit	Level	Range
Hemoglobin :Oxyhemoglobin method(Photometric measurement)	14.7	g/dL	●	13-17
RBC Count (Impedance)	5.28	x(10) ¹² /l	●	4.5 - 5.5
Packed cell volume (Calculated)	44	%	●	40 - 50
MCV (Derived from RBC histogram)	82 *	fl	●	83 - 101
MCH (Calculated)	28	pg	●	27 - 32
MCHC (Calculated)	34	g/dl	●	31.5 - 34.5
RDW (Calculated)	15.6 *	%	●	11.60-14.00
Platelet Count (Impedance)	127 *	x(10) ⁹ /l	●	150 - 450
WBC Count (Impedance)	5.7	x(10) ⁹ /l	●	4 - 11
Neutrophils	40	%	●	40 - 80
Lymphocytes	46 *	%	●	8.6 -23.8
Monocytes	7	%	●	2 - 10
Monocytes	7	%	●	2 - 10
Eosinophils	6	%	●	1 - 6
Basophils	1	%	●	0 - 2
ERYTHROCYTE SEDIMENTATION RATE (ESR) (Teflon Capillary Photometry)	6	mm/1st hr	●	Adult Male- 0 - 10

URINE ROUTINE (CUE)

Test Name	Result	Unit	Level	Range
Color :	Yellow			Yellow
Volume :	30	ml		
Appearance	Clear			Clear
pH	6.0			

● Within Normal Range ● Boderline High/Low ● Outside Range

YOUR CLINICAL TEST RESULTS

Mr. MD MUKHTAR ANSARI

MALE / 30 Yrs / AHB.0001138501 / AHBHC120014

2022 MEDIWHEEL FULL BODY HEALTH CHECK UP MALE BELOW 40 YEARS

Date : 25/03/2023

Test Name	Result	Unit	Level	Range
Specific Gravity	<=1.005			1.016 - 1.022
Protein :	NEGATIVE			NEGATIVE
Glucose:	NEGATIVE			NEGATIVE
Ketone	NEGATIVE			NEGATIVE
Bile Salts :	NEGATIVE			NEGATIVE
Bile Pigments:	NEGATIVE			NEGATIVE
Urobilinogen	0.2	E.U./dL	●	0.2 - 1.0
Blood :	NEGATIVE			NEGATIVE
Nitrate:	NEGATIVE			NEGATIVE
Leucocyte Esterases	NEGATIVE			NEGATIVE
RBC	Nil	Cells/hpf		0 - 2
Pus Cells	1-2 /h.p.f	/HPF		0 - 5
Epithelial Cells	Occasional			Occasional - Few

BLOOD GROUPING AND TYPING (ABO and Rh)

Test Name	Result	Unit	Level	Range
Blood Group:	A			
Rh (D) Type:	POSITIVE			
Method:	COLUMN AGGLUTINATION			

LIVER FUNCTION TEST (PACKAGE)

Test Name	Result	Unit	Level	Range
ALT(SGPT) - SERUM	21	U/L	●	<= 50
GLOBULIN - SERUM - CALCULATED	2.8	g/dL	●	Adult 2.0 - 4.0
ALBUMIN:GLOBULIN (RATIO) - CALCULATED	1.7		●	0.8 - 2.0
ALBUMIN - SERUM	4.7	g/dL	●	Adult- 3.5-5.2
ALKALINE PHOSPHATASE -	67	U/L	●	Adult: 30 - 120

Within Normal Range
 Boderline High/Low
 Outside Range

YOUR CLINICAL TEST RESULTS

Mr. MD MUKHTAR ANSARI

MALE / 30 Yrs / AHB.0001138501 / AHBHC120014

2022 MEDIWHEEL FULL BODY HEALTH CHECK UP MALE BELOW 40 YEARS

Date : 25/03/2023

SERUM

Test Name	Result	Unit	Level	Range
AST (SGOT) - SERUM	27	U/L	●	<= 50
BILIRUBIN, TOTAL - SERUM	1.10	mg/dL	●	0.30-1.20

NEPHROLOGY RENAL PROFILE (RANDOM)

Test Name	Result	Unit	Level	Range
CHLORIDE - SERUM	105	mmol/L	●	98 - 107

LIPID PROFILE TEST (PACKAGE)

Test Name	Result	Unit	Level	Range
Total Cholesterol	169	mg/dL	●	"Desirable : <200 Borderline : 200 – 239 High Risk : >239 "

NEPHROLOGY RENAL PROFILE (RANDOM)

Test Name	Result	Unit	Level	Range
CREATININE - SERUM	1.08	mg/dL	●	Male : 0.9 -1.3

LIVER FUNCTION TEST (PACKAGE)

Test Name	Result	Unit	Level	Range
GGTP: GAMMA GLUTAMYL TRANSPEPTIDASE - SERUM	85 *	U/L	●	<= 55

GLUCOSE - SERUM / PLASMA (FASTING)

Test Name	Result	Unit	Level	Range
Glucose - Plasma (Fasting)	85	mg/dL	●	"Non-Diabetic :<= 100 Impaired Fasting Glucose:100-125 Diabetic :>= 126 "

GLYCATED HEMOGLOBIN (HBA1C) - WHOLE BLOOD

Test Name	Result	Unit	Level	Range
Glycosylated Hemoglobin (HbA1c)	5.2	%	●	"NON-DIABETICS<=5.6 PRE-DIABETIC: 5.7-6.4 DIABETIC>=6.5"

LIPID PROFILE TEST (PACKAGE)

● Within Normal Range ● Boderline High/Low ● Outside Range

YOUR CLINICAL TEST RESULTS

Mr. MD MUKHTAR ANSARI

MALE / 30 Yrs / AHB.0001138501 / AHBHC120014

2022 MEDIWHEEL FULL BODY HEALTH CHECK UP MALE BELOW 40 YEARS

Date : 25/03/2023

Test Name	Result	Unit	Level	Range
HDL CHOLESTEROL - SERUM	44	mg/dL	●	"Low : <40High: >59"
LDL Cholesterol (Direct LDL)	113 *	mg/dL	●	"Optimal : <100Near/Above Optimal: 100 – 129Borderline High: 130 – 159High: 160 – 189Very High: > 189"

NEPHROLOGY RENAL PROFILE (RANDOM)

Test Name	Result	Unit	Level	Range
POTASSIUM - SERUM	4.5	mmol/L	●	3.5-5.1

LIVER FUNCTION TEST (PACKAGE)

Test Name	Result	Unit	Level	Range
PROTEIN TOTAL - SERUM	7.5	g/dL	●	ADULT: 6.0 - 8.5

NEPHROLOGY RENAL PROFILE (RANDOM)

Test Name	Result	Unit	Level	Range
SODIUM - SERUM	136	mmol/L	●	135 - 145

THYROID PROFILE - I(T3,T4 AND TSH)

Test Name	Result	Unit	Level	Range
TOTAL T3: TRI IODOTHYRONINE - SERUM	117.1	ng/dL	●	Adults: 87 - 178
TOTAL T4: THYROXINE - SERUM	8.7	µg/dL	●	5.93 - 13.29

LIPID PROFILE TEST (PACKAGE)

Test Name	Result	Unit	Level	Range
Triglycerides - Serum	168 *	mg/dL	●	"Normal: < 150Borderline High: 150 – 199High: 200 – 499Very High: > 499"
TOTAL CHOLESTEROL/HDL CHOLESTEROL RATIO(Calculated)	3.8		●	< 5.0

THYROID PROFILE - I(T3,T4 AND TSH)

Test Name	Result	Unit	Level	Range
THYROID STIMULATING	3.16	µIU/mL	●	0.34 - 5.6

● Within Normal Range
● Boderline High/Low
● Outside Range

YOUR CLINICAL TEST RESULTS

Mr. MD MUKHTAR ANSARI

MALE / 30 Yrs / AHB.0001138501 / AHBHC120014

2022 MEDIWHEEL FULL BODY HEALTH CHECK UP MALE BELOW 40 YEARS

Date : 25/03/2023

HORMONE (TSH)

NEPHROLOGY RENAL PROFILE (RANDOM)

Test Name	Result	Unit	Level	Range
UREA - SERUM	22	mg/dL	●	15 - 45
URIC ACID - SERUM	7.9 *	mg/dL	●	Adult Male: 3.0 - 7.0

LIPID PROFILE TEST (PACKAGE)

Test Name	Result	Unit	Level	Range
VLDL CHOLESTEROL - SERUM	34	mg/dl	●	Desirable: <30

LIVER FUNCTION TEST (PACKAGE)

Test Name	Result	Unit	Level	Range
BILIRUBIN DIRECT - SERUM	0.21 *	mg/dL	●	upto 0.4
BILIRUBIN INDIRECT - SERUM - CALCULATED	0.89	mg/dL	●	0.1 - 1.0

NEPHROLOGY RENAL PROFILE (RANDOM)

Test Name	Result	Unit	Level	Range
BICARBONATE (HCO3) - SERUM	26		●	Healthy Adults: 22 - 29

● Within Normal Range ● Boderline High/Low ● Outside Range

YOUR CLINICAL TEST RESULTS

Mr. MD MUKHTAR ANSARI

MALE / 30 Yrs / AHB.0001138501 / AHBHC120014

2022 MEDIWHEEL FULL BODY HEALTH CHECK UP MALE BELOW 40 YEARS

Date : 25/03/2023

INVESTIGATIONS NOT DONE / NOT YET REPORTED / NOT PART OF PACKAGE(LAB,RADIOLOGY & CARDIOLOGY)

Haematology

STOOL ROUTINE

Biochemistry

GLUCOSE - SERUM / PLASMA (RANDOM)

GLUCOSE - SERUM / PLASMA (POST PRANDIAL)

CARDIOLOGY

ECHO/TMT - OPTIONAL

Ultrasound Radiology

ULTRASOUND - WHOLE ABDOMEN

CARDIOLOGY

ECG

X Ray

X-RAY CHEST PA

● Within Normal Range ● Boderline High/Low ● Outside Range

DEPARTMENT OF RADIOLOGY

AH-QF-RD-04

Patient's Details :	Mr. MD MUKHTAR ANSARI		M	030Y
UHID :	AHB.0001138501	Ward/Bed No. :		AHC / AHC
I.P.No./Bill No. :	AHBHC120014	Scanned on :		25-Mar-2023 11:30
Accession Number :	10601.123034892	Reported On :		25-Mar-2023 11:34:08
Referring Doctor :	null			

X-RAY CHEST PA VIEW

Clinical information – health check up

Lung fields appear clear bilaterally with normal bronchovascular markings.
 Cardiac silhouette and cardiothoracic ratio appear normal.
 Costophrenic angles appear normal on both sides.
 Domes of the diaphragm appear normal.
 Underlying bony and soft tissue shadows appear normal.

=====

IMPRESSION:

No definite abnormality noted on the chest radiograph.

=====

Suggested clinical and other investigation correlation.

Dr sam k George
Resident

---END OF THE REPORT---

N.B.: This is only a professional opinion and not the final diagnosis. Radiological investigations are subject to variations due to technical limitations. Hence, correlation with clinical findings and other investigations should be carried out to know true nature of illness.

DEPARTMENT OF RADIOLOGY

Patient's Details : Mr. MD MUKHTAR ANSARI	M 030Y
UHID : AHB.0001138501	Ward/Bed No. : AHC / AHC
I.P.No./Bill No. : AHBHC120014	Scanned on : 25-Mar-2023 12:49
Accession Number : 10601.223027390	Reported On :
Referring Doctor : null	

ULTRASOUND WHOLE ABDOMEN SCREENING

Clinical Information: - Routine health checkup.

Liver appears normal in size, shape and echopattern. No focal parenchymal lesions identified. No evidence of intra/extrahepatic biliary tree dilatation noted. Portal vein appears to be of normal size.

Gallbladder moderately distended. No definite calculi identified. No evidence of abnormal wall thickening.

Spleen appears normal in size, shape and echopattern. No focal parenchymal lesions identified.

Pancreas: Head appears normal. Rest obscured by bowel gas.

Both kidneys appear normal in size, shape and echopattern. Corticomedullary differentiation appears maintained. No sonological evidence of calculi or hydronephrosis seen on either side.

Urinary bladder is moderately distended and appears normal. No evidence of abnormal wall thickening.

Prostate appears normal in size. Normal echopattern noted within the gland.

No evidence of ascites or pleural effusion seen.

=====

IMPRESSION:

USG study of the abdomen shows no definite abnormality.

- *Suggested clinical correlation.*

=====

(Enclosed report) Ak



DR. SHADAB ALAM
ASSOCIATE CONSULTANT
RADIOLOGIST

N.B. : This is only a professional opinion and not the final diagnosis. Radiological investigations are subject to variations due to technical limitations. Hence, correlation with clinical findings and other investigations should be carried out to know true nature of illness.

ate 70
 160
 ASD 85
 345
 c 373
 AXIS--
 55
 41
 26

AHB 0001138601
 MR. MD MUJIBHAR ANSARI
 Age: 30 Year(s) Year(s)/Male
 26 Mar 2023 9:50:43 AM



Lead: Standard Placement



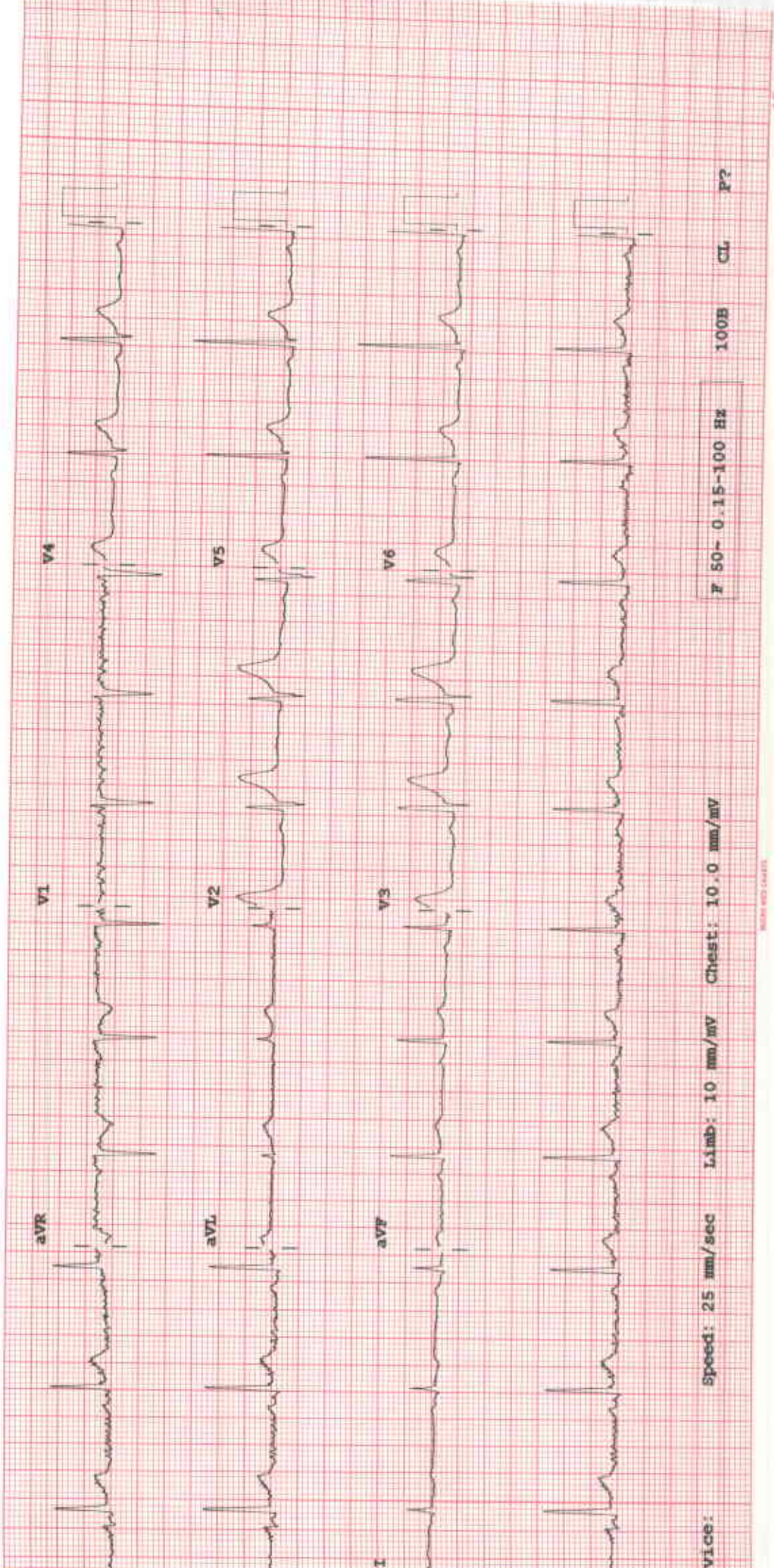

Speed: 25 mm/sec Limb: 10 mm/mV Chest: 10.0 mm/mV F 50~0.15-100 Hz 100B CL P2