SUBURBAN DIAGNOSTICS - VASHI



Patient Name: TANUJA MORE

Patient ID: 2208806360

Date and Time: 29th Mar 22 12:44 PM



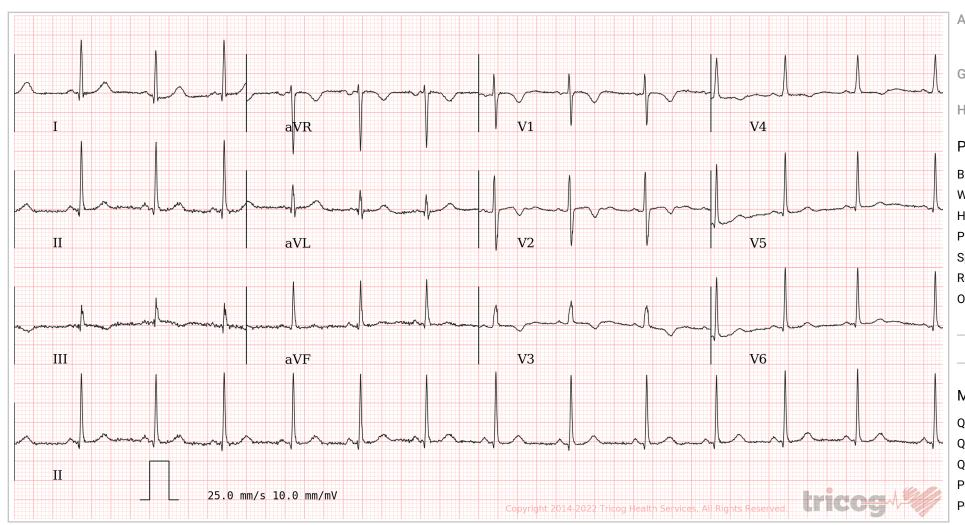

Age 21 4 27 years months days

Gender Female

Heart Rate 82bpm

Patient Vitals

BP: NA
Weight: NA
Height: NA
Pulse: NA
Spo2: NA
Resp: NA
Others:

Measurements

QSRD: 78ms
QT: 366ms
QTc: 427ms
PR: 118ms

P-R-T: 39° 46° 12°

Sinus Rhythm, Normal Axis. T wave changes in lead III and Anterior wall leads. Kindly correlate clinically. Please correlate clinically.

REPORTED BY

ALIMAN

Dr.Anand N Motwani M.D (General Medicine) Reg No 39329 M.M.C

Disclaimer: 1) Analysis in this report is based on ECG alone and should be used as an adjunct to clinical history, symptoms, and results of other invasive and non-invasive tests and must be interpreted by a qualified physician. 2) Patient vitals are as entered by the clinician and not derived from the ECG.