

ASHMEE - CARE ULTRASOUND & PATHOLOGY CENTRE KANPUR, MR. KARAN  
KATIYAR 35/MALE

30/AUG/2021  
11:04:43

TEI D 100% G 50%  
PRC 80/30 X/M C/D  
PHS 6

Abdominal  
AC2941 General



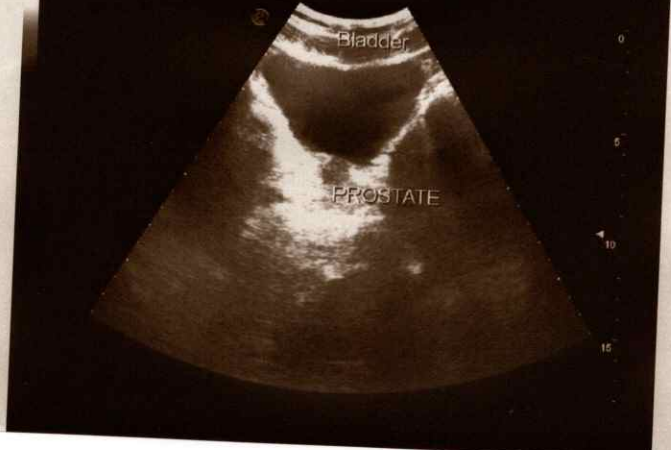

ASHMEE - CARE ULTRASOUND & PATHOLOGY CENTRE KANPUR, MR. KARAN  
KATIYAR 35/MALE

30/AUG/2021  
11:04:16

TEI D 100% G 50%  
PRC 80/30 X/M C/D  
PHS 6

Abdominal  
AC2941 General



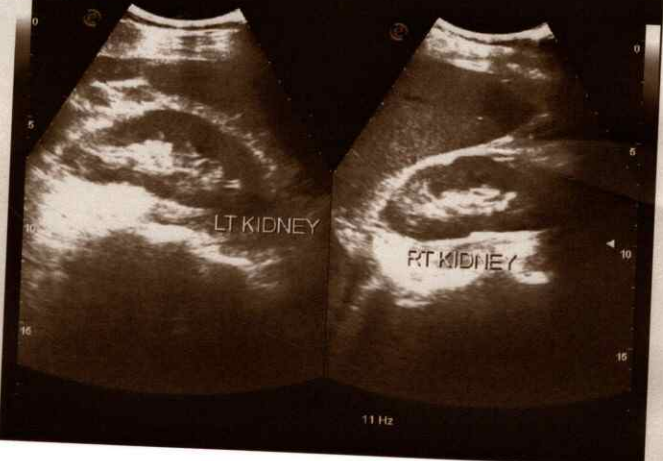

ASHMEE - CARE ULTRASOUND & PATHOLOGY CENTRE KANPUR, MR. KARAN  
KATIYAR 35/MALE

30/AUG/2021  
11:03:46

TEI D 100% G 50%  
PRC 80/30 X/M C/D  
PHS 6

Abdominal  
AC2941 General



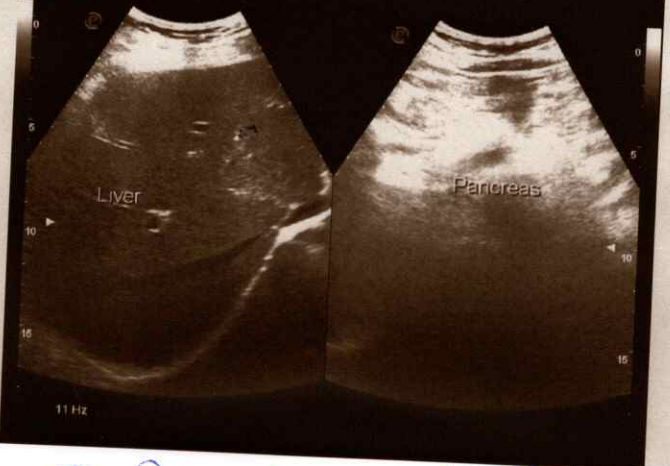

G-B. operated