

COMPREHENSIVE MEDICAL EXAMINATION REPORT

NAME Mr. REDDY KASBOLA SRIDHAR
 AGE 37 yrs / male
 MARITAL STATUS Married CHILDREN: M F
 IDENTIFICATION (IF ANY) A mole on the (L) cheek.



PAST HISTORY

Any family H/o : High Blood Pressure, Heart Disease, Tuberculosis, Diabetes, Asthma, Cancer
 Mother x 6 months

Any personal H/o Major illness like : Typhoid.....NIL.....Jaundice.....1996.....Etc.

Any H/o STD.....NIL.....Skin infection.....NIL

H/o Blood Transfusion.....NIL.....Recent Vaccination.....COVISHIELD 2 doses ✓

H/o Epilepsy.....NIL.....Giddiness.....NIL

H/o Surgery.....NIL.....Fracture in the past.....NIL

Any Personal H/O.

High Blood Pressure, Heart Disease Tuberculosis, Diabetes, Asthma, Cancer

Drug Abuse, Drug Allergy, Micturition, Bowels, Alcohol, Smoking, Sleep, MC, Wt. Loss/Wt. Gain

Present illness / Medication

GENERAL EXAMINATION

Conjunctiva :

Skin :

Ears :

Nose :

Throat & Oral Cavity :

NAD

Bone, Joints :

Nutritional Status :

Lymph Nodes :

Edema Feet :

Varicose Veins :

(N)
 Well Nourished
 NPD
 NIL
 NIL

Distant Vision : Near Vision :

Right Eye: opt 30/25 NIB, NIP

With glasses / Without glasses

left Eye: 6/6

with glasses / without glasses

Right Eye: not able to read

With glasses / Without glasses

left Eye: N6

with glasses / without glasses

Colour Vision : RE colour vision defect for red & green present
LE normal

Ophthalmologist's Signature

DR. KATTA
M.B.B.S. D.O.
RCS 3361 (AMC)

Right Ear

Left Ear

Hearing : (N)

(N)

Rinne's Test ;

Weber Test :

Discharge : NIL NIL

SYSTEMIC EXAMINATION

Pulse : 80 bpm B.P. : 120/80 mmHg

Lungs : A. Shape of Chest R/L symmetrical
B. Breath Sounds R/L - clear ⊕
C. Adventitious Sounds NO

Heart : A. Sounds S1 S2 ⊕
B. Murmurs NO murmur

Nervous System

Abdomen : A. Liver NPD
B. Spleen NPD
C. Piles NIL
D. Any Lump NIL

A. Higher Function :
B. Cranial Nerves :
C. Sensory System :
D. Motor System :
E. Jerks :
(N)

General : A. Hernia]
B. Hydrocele] NAD
C. Varicocele]

Breast : Rt _____ Lt. _____

CANDIDATE'S DECLARATION

I hereby solemnly declare that I am not suffering from Asthma, Hypertension, Diabetes, Occult Psychological disorders or any other ailment which can be suppressed without my voluntary declaration.

Date :

Linda Kelly
Signature

Place :

Note : General Physical Examination and Investigation included in the health check-up Have certain limitations and may not be able to detect all latent and asymptomatic diseases. Any new symptoms developing after the health check-up or persisting thereafter should be brought to the attention of the treating physician.

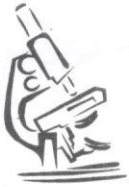

PARKLINE DIAGNOSTICS PVT. LTD.

L.G. 3, 4 & 5, Bhuvana Towers, S.D. Road, Secunderabad - 500 003. Tel : +91 40-2784 5852, 6649 1787, 7995421787, 7093445852, Fax : +91 40 2784 7864 Email parklinediagnostics@gmail.com www.parklinediagnostics.com



NABL Accredited
Certificate No.MC-2566

ENT CONSULTATION

S.No. 1910283

Emp.No.

Date

29/03/22

Name Mr. Reddy Kasarla
Sridhar

Age 31 Yrs

Sex

M/F

EARS :

Right

Left

EAC

: patent, no Cerumen.

-ob-

TM

: Intact, pearl white.
Cone of light (+)

-ob-

TFT

: Rinne's +ve

Rinne's +ve

Weber's - centralised

NOSE

: Septum (N). Bil. Turbinates (N). PNS - (N) not tender

THROAT

: Oropharynx (N). Bil. Uvula } (N) moving
Arytonoids } bil.

NECK

: (N)

IMPRESSION:

ENT Clinically NAD.

Dr. D. Hari Krishna Reddy
MS (ENT)
Head & Neck Surgeon
Reg. No: 88379

DT: 29/03/2022

To
pure law diagnostics.
see bad.

SUB: skipping of dental check up.

Wishu Reddy.
emp id: 125516
8121246047.

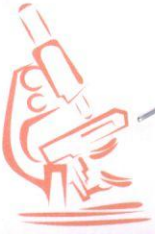

PARKLINE DIAGNOSTICS PVT. LTD.

L.G 3, 4 & 5, Bhuvana Towers, Sarojini Devi Road, Secunderabad - 500 003.
Tel. +91 40 2784 5852, 6649 1787, 77995421787, 7093445852, Fax : + 91 40 2784 7864
Email : parklinediagnostics@gmail.com, www.parklinediagnostics.com



TEST REPORT

Name : Mr . REDDY KASARLA SRIDHAR [125516]
Age / Gender : 31 Years / Male
Ref.By : Medi Wheel
Req. No : BIL1914283

TID : UMR0755044
Registered on : 29-Mar-2022 08:43 AM
Reported On : 29-Mar-2022 11:18 AM

Ultrasound Whole Abdomen

LIVER is normal shape, size (14.5 cms) and increased echopattern.
No evidence of focal lesion. No intrahepatic biliary ductal dilatation.
Hepatic and portal vein radicals are normal.

GALL BLADDER shows normal shape and has clear contents.
Gall bladder wall is of normal thickness.
CBD is of normal calibre.

PANCREAS has normal shape, size and uniform echopattern.
No evidence of ductal dilatation or calcification.

SPLEEN shows normal shape, size and echopattern.

KIDNEYS move well with respiration and have normal shape, size and echopattern.
Cortico- medullary differentiations are well madeout.
No evidence of calculus or hydronephrosis.
Right kidney measures 10.1 x 5.1 cms, Left kidney measures 9.6 x 6.9 cms.

URINARY BLADDER shows normal shape and wall thickness.
It has clear contents. No evidence of diverticula.


PROSTATE shows normal shape, size and echopattern.

No evidence of free fluid in the abdomen

IMPRESSION:

* Grade I Fatty liver.

Suggested clinical correlation and follow up


Dr. Abid Yazden
Consultant Radiologist

The Test marked with*are not accredited by NABL

Lab Timings (Weekdays) : 7.00 am to 8.30 pm
Sundays & Holidays : 7.00 am to 1.00 pm

Radiologists Timings (Weekdays) : 7.30 am to 1.30 pm
& 5.30 pm to 7.45 pm
Sundays & Holidays : 7.30 am to 9.30 am



PARKLINE DIAGNOSTICS PVT. LTD.

L.G 3, 4 & 5, Bhuvana Towers, Sarojini Devi Road, Secunderabad - 500 003.
Tel. +91 40 2784 5852, 6649 1787, 77995421787, 7093445852, Fax : + 91 40 2784 7864
Email : parklinediagnostics@gmail.com, www.parklinediagnostics.com



NABL Accredited
Certificate No.: MC-2566

TEST REPORT

Name : Mr . REDDY KASARLA SRIDHAR [125516]
Age / Gender : 31 Years / Male
Ref.By : Medi Wheel
Req. No : BIL1914283

TID : UMR0755044
Registered on : 29-Mar-2022 08:43 AM
Reported On : 29-Mar-2022 10:18 AM

X-RAY CHEST PA VIEW

Lung fields are clear.

Cardia is normal.

Hila are normal.

C P angles are free.

Bony cage is normal.

Soft tissues are normal.

IMPRESSION : NORMAL CHEST X-RAY




Dr. D.J. MOHAN
MD DMRD
(Reg No. 8095)
Consultant Radiologist

The Test marked with*are not accredited by NABL

Lab Timings (Weekdays) : 7.00 am to 8.30 pm
Sundays & Holidays : 7.00 am to 1.00 pm

Radiologists Timings (Weekdays) : 7.30 am to 1.30 pm
& 5.30 pm to 7.45 pm
Sundays & Holidays : 7.30 am to 9.30 am

Page 1 of 1

ID: 1914283

29-03-2022 09:13:45 AM

CARDIART

Reddy Kasarla Sridhar

Male 31Years

HR : 73 bpm
P : 117 ms
PR : 169 ms
QRS : 76 ms
QT/QTc : 373/411 ms
P/QRS/T : 37/52/38 °
RV5/SV1 : 0.734/0.546 mV

NSP
WNL
(Signature)

Dr. NAVEEN KUMAR .C
M.D., D.M.
Consultant Cardiologist
Reg. No. 52291

Diagnosis Information:
Sinus Rhythm
Poor R Wave Progression(V3)

Report Confirmed by:

PATIENT SUMMARY REPORT

PARKLINE DIAGNOSTICS PVT.LTD

ID : 1914283
NAME : **MR REDDY KASARLA SRIDHAR**
AGE / SEX : 31 / MALE

HEIGHT (cm) : 174
WEIGHT (kg) : 94
PROTOCOL : BRUCE

REF. BY : MEDIWHEEL
DONE BY : DR NAVEEN KUMAR C
TECHNICIAN : G.M.SURESH

CASE HISTORY :

MEDICATION :

OBJECT OF TEST : Routine Check Up.

RISK FACTOR : None.

ACTIVITY : Very Active.

OTHER INVESTIGATION : E C G

REASON FOR TERMINATION : THR ACHIEVED

EXERCISE TOLERANCE : Good (> 10 METS).

EXERCISE INDUCED ARRHYTHMIAS : No.

HAEMO RESPONSE : Normal.

CHRONO RESPONSE : Normal.

FINAL IMPRESSION :

EXTRA COMMENTS :

negative for inducible ischemia

Confirmed By :


DR. NAVEEN KUMAR .C

Signature M.D., D.M.

Consultant Cardiologist

Reg. No.