

AHLG2.0000030373
MR. BANIK PRASENJIT
Age: 33 Year(s) Year(s)/Male
10 Jun 2023 9:26:10 AM



- Impressions:
1. Obesity Class II
(BMI 38.9)
 2. Hypertensive on medication
(BP. 130/80 mm of Hg)
 3. Fatty Liver (Gr II)
(SLOT 67, SLOT 128)
 4. Type 2 Diabetes mellitus
(FBS 135, PPBS 261)

Dr. Prabin Kumar Saikia
MD (Gen Medicine), FCGP, FICP, PGDHHM
Registration No.-7523, Assam
Consultant Physician, APHC
Apollo Hospitals Guwahati-781005

Recommended:

1. Dietician's consultation.
2. Regular exercise.

① GLYCOMET SR 500mg
1 x dose before meals
x continue

② METFORMIN 300mg
1 x before dinner daily x 3 months

Prescribed by: HSDIC, FIBROSCAN, VITAMIN

Dr. Saikia
12/06/2023.

Name : Mr. BANIK PRASENJIT Age : 33Yr 0Mth 0Days Gender : Male
UHID : AHLG2.0000030373 / APHCAH15982 W/BNo/RefNo : AHC
SIN \LRN : 121352777 \ 9565655
Specimen : Blood
Ref Doctor : Dr. Prabin Kumar Saikia



Collected on : 10-JUN-2023 10:15:42 AM Received on : 10-JUN-2023 03:22:51 PM Reported on : 10-JUN-2023 03:24:55 PM

TEST NAME **RESULT**

BLOOD GROUPING AND TYPING

ABO Group: A
Rh (D) Type: POSITIVE
Report Status:Final

KINDLY CORRELATE RESULTS WITH CLINICAL FINDINGS.

* END OF REPORT *



CHECKED BY : 1078548

First Report Printed On : 10-JUN-2023 03:25:14 PM

Printed On : 10-JUN-2023 03:34:22 PM

CONSULTANTS

DR. DEEPA BHUYAN
MOIC, BLOOD BANK

* The results relate to sample tested only. Partial reproduction of reports is prohibited.



MC-3480

Name : Mr. BANIK PRASENJIT
 UHID : AHLG2.0000030373 / APHCAH15982
 SIN \ LRN : 121352774 \ 121352779 \ 121352776 \ 9565655
 Specimen : Serum
 Ref Doctor : Dr. Prabin Kumar Saikia
 Age : 33Yr 0Mth 0Days
 Gender : Male
 W/BNo/RefNo : AHC



Collected on : 10-JUN-2023 10:15:42 AM
 Received on : 10-JUN-2023 12:22:07 PM
 Reported on : 10-JUN-2023 02:04:15 PM

MediWheel Full Body Health Check up-Male below 40Yrs

TEST NAME	RESULT	BIOLOGICAL REFERENCE INTERVALS	UNITS
TOTAL T3: TRI IODOTHYRONINE - SERUM (Eclia)	1.7	Healthy Adults	nmol/L
TOTAL T4: THYROXINE - SERUM (Eclia)	120	Euthyroid: 1.2-3.1 Healthy Adults	nmol/L
TSH: THYROID STIMULATING HORMONE - SERUM (Eclia)	2.52	Euthyroid: 66-181 Healthy Adults	uIU/mL
ALT(SGPT) - SERUM / PLASMA (UV With P5P-IFCC)	128 *	Healthy Males:-16-63	U/L
ALBUMIN - SERUM (Brom Cresol Green)	3.7	Healthy Adults-3.5-5.2	g/dL
GLOBULIN-SERUM(Calculated)	4.3 *	Healthy Adults :1.8 - 3.6	
ALBUMIN:GLOBULIN-SERUM(RATIO)(Calculated)	1 *	0 - 0	
ALKALINE PHOSPHATASE - SERUM/PLASMA PNPP,AMP Buffer-IFCC	103	Healthy Adults:40-150	U/L
AST (SGOT) - SERUM (UV With P5P-IFCC)	67 *	Healthy Adults:15 - 37	U/L
BILIRUBIN, TOTAL - SERUM (Modified Doumas Ref. method/Jendrassik & Grof.)	0.6	Healthy Adults:<=1.0	mg/dL

CONSULTANTS

Page 1 of 4

DR. I. KALITA, MD DR. T. SARMA, DCP DR. P. GOSWAMI, MD DR. M. SAIKIA, MD(BIOCHEMISTRY)
 DR. A. VERMA, DCP DR. M. BARMAN, MD DR. D.J. LAHON, MD (MICRO) DR. M. SARMA, MD (MICRO)

* The results relate to sample tested only. Partial reproduction of reports is prohibited.



MC-3480

Name : Mr. BANIK PRASENJIT Age : 33Yr 0Mth 0Days Gender : Male
UHID : AHLG2.0000030373 / APHCAH15982 W/BN0/RefNo : AHC
SIN \ LRN : 121352774 \ 121352779 \ 124352776 \ 9565655
Specimen : Serum
Ref Doctor : Dr. Prabin Kumar Saikia



Collected on : 10-JUN-2023 10:15:42 AM Received on : 10-JUN-2023 12:22:07 PM Reported on : 10-JUN-2023 02:04:15 PM

CHOLESTEROL - SERUM / PLASMA (Cholesterol Oxidase)	131	Desirable: <200 Borderline: 200 - 240 High Risk: >=240	mg/dL
GGTP: GAMMA GLUTAMYL TRANSPEPTIDASE - SERUM (L-gamma-glutamyl-3-carboxy-4-nitranylde)	79	Healthy Men: 15 - 85	U/L
GLUCOSE -PLASMA (FASTING) (Hexokinase)	135 *	Non-Diabetic: <=100 Pre-Diabetic: 100-125 Diabetic: >=126	mg/dL
HDL CHOLESTEROL - SERUM / PLASMA (Direct Measurement)	25 *	Low: <40 High: >=60	mg/dL
TOTAL CHOLESTEROL/HDL CHOLESTEROL RATIO(Calculated)	5.2 *	Desirable : < 4.5	
LDL CHOLESTEROL - SERUM / PLASMA (DIRECT LDL) (Homogenous Method)	76	Optimal: <100 Near Optimal: 100-129 Borderline High: 130-159 High: 160-189 Very High: >=190	mg/dL
PROTEIN, TOTAL - SERUM (Biuret)	8.0	Healthy Adults: 6.4-8.3	mg/dl

CONSULTANTS

Page 2 of 4

DR. I. KALITA, MD

DR. T. SARMA, DCP

DR. P. GOSWAMI, MD

DR. M. SAIKIA, MD(BIOCHEMISTRY)

DR. A. VERMA, DCP

DR. M. BARMAN, MD

DR. D.J. LAHON, MD (MICRO)

DR. M. SARMA, MD (MICRO)

* The results relate to sample tested only. Partial reproduction of reports is prohibited.

Name : Mr. BANIK PRASENJIT Age : 33Yr 0Mth 0Days Gender : Male
 UHID : AHLG2.0000030373 / APHCAH15982 W/BNo/RefNo : AHC
 SIN \ LRN : 121352774 \ 121352779 \ 121352776 \ 9565655
 Specimen : Serum
 Ref Doctor : Dr. Prabin Kumar Saikia



Collected on : 10-JUN-2023 10:15:42 AM Received on : 10-JUN-2023 12:22:07 PM Reported on : 10-JUN-2023 02:04:15 PM

TRIGLYCERIDES - SERUM (Glycerol Phosphate Oxidase)	189 *	Normal : <150 Borderline High : 150-199 High : 200-499 Very High : >=500	mg/dL
UREA - SERUM (Enzymatic,Urease-GLDH) (Urease)	13 *	<50 years:19-44	mg/dL
URIC ACID - SERUM (Modified Uricase)	4.9	Healthy Men: 3.5 - 7.2	mg/dL
VLDL CHOLESTEROL - SERUM CALCULATED.	37.8 *	Desirable:<30	
BILIRUBIN CONJUGATED (DIRECT) - SERUM (Jendrassik & Grof)	0.2	Healthy Adults:0.0-0.5	mg/dL
CREATININE - SERUM JAFTE METHOD	0.8	Healthy Men: 0.72 - 1.25	mg/dL
GLUCOSE - PLASMA (POST PRANDIAL) (Hexokinase) POST PRANDIAL (Hexokinase)	261 *	Normal: <140 Pre-Diabetic: 140-199 Diabetic :->=200	mg/dL

TOUCHING LIVES

CONSULTANTS

Page 3 of 4

DR. I. KALITA, MD

DR. T. SARMA, DCP

DR. P. GOSWAMI, MD

DR. M. SAIKIA, MD(BIOCHEMISTRY)

DR. A. VERMA, DCP

DR. M. BARMAN, MD

DR. D.J. LAHON, MD (MICRO)

DR. M. SARMA, MD (MICRO)

* The results relate to sample tested only. Partial reproduction of reports is prohibited.



MC-3480

Name : Mr. BANIK PRASENJIT Age : 33Yr 0Mth 0Days Gender : Male
UHID : AHLG2.0000030373 / APHCAH15982 W/BNo/RefNo : AHC
SIN \LRN : 121352778 \ 121352775 \ 9565655
Specimen : Urine
Ref Doctor : Dr. Prabin Kumar Saikia



Collected on : 10-JUN-2023 10:15:42 AM Received on : 10-JUN-2023 12:07:00 PM Reported on : 10-JUN-2023 02:39:01 PM

MediWheel Full Body Health Check up-Male below 40Yrs

TEST NAME	RESULT	BIOLOGICAL REFERENCE INTERVALS	UNITS
URINE- BENCE JONES PROTEINS	Negative	Negative	
URINE ROUTINE (CUE)			
Color,:	Pale yellow	Pale Yellow/amber	
Transparency:	Clear	Clear	
Specific Gravity(Strip Method)	1.010 *	1.016 - 1.026	
pH(Strip Method+ Ph Paper)	6.0	4.6 - 8	
Glucose:(Benedicts+Strip Method)	Nil	Negative	
Protein :(Strip+Heat Method)	Trace	Negative	
DEPOSITS:(Microscopy)			
RBC	Not seen	Upto 3 Cells/hpf	
WBC/Pus Cells	2-4 /HPF	Upto to 5 Cells/hpf	
Squamous epithelial cells	0-1 /HPF	Up to 20	
Casts:(Microscopy)	Not Detected	Absent	/lpf
Crystals:	Not Detected	Absent	/lpf
Nitrite	Negative	Negative	
URINE SUGAR	Nil		
HEMOGRAM(CBC+ESR+RECTIC+PS)			
Hemoglobin	13.7	13.0 - 18.0	g/dl
RBC COUNT	5.05	4.5 - 5.5	Million/ul
MCV	87.1	82.0 - 92.0	fl
MCH	27.1	26.0 - 32.0	pg
MCHC	31.1	31.0 - 36.0	g/dl
RDW-CV	15.1 *	11.6 - 14	%
RETICULOCYTE COUNT	2.44	Healthy Adult :-0.5-2.5%	%

CONSULTANTS

Page 1 of 2

DR. I. KALITA, MD

DR. T. SARMA, DCP

DR. P. GOSWAMI, MD

DR. M. SAIKIA, MD(BIOCHEMISTRY)

DR. A. VERMA, DCP

DR. M. BARMAN, MD

DR. D.J. LAHON, MD (MICRO)

DR. M. SARMA, MD (MICRO)

* The results relate to sample tested only. Partial reproduction of reports is prohibited.



MC-3480

Name : Mr. BANIK PRASENJIT Age 33Yr 0Mth 0Days Gender Male
UHID : AHLG2.0000030373 / APHCAH15982 W/BNNo/RefNo : AHC
SIN ILRN : 121352778 \ 121352775 \ 9565655
Specimen : Whole Blood (EDTA)
Ref Doctor : Dr. Prabin Kumar Saikia

Collected on : 10-JUN-2023 10:15:42 AM Received on : 10-JUN-2023 12:07:00 PM Reported on : 10-JUN-2023 02:39:01 PM

Platelet Count	309	150 - 400	10 ³ /mm ³
Differential Count			%
Neutrophils	76.6 *	45 - 75	%
Lymphocytes	20.4	20 - 40	%
Eosinophils	1.5	1 - 6	%
Monocytes	1.3 *	2 - 10	%
Basophils	0.2	0 - 2	%
PERIPHERAL SMEAR			
RBC:	Normocytic & normochromic		
WBC:	Relative Neutrophilia +		
Platelets:	Adequate on the smear		
Hemoparasites	No hemoparasites		
PACKED CELL VOLUME [PCV]	44	40 - 50	%
Report Status:Final			

KINDLY CORRELATE RESULTS WITH CLINICAL FINDINGS.

* END OF REPORT *



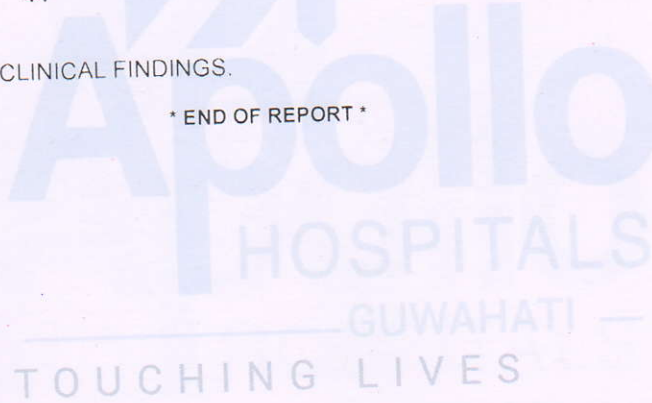

CHECKED BY : 1078546

First Report Printed On : 11-JUN-2023 09:15:09 AM
Printed On : 11-JUN-2023 09:15:10 AM

DR. ASHWIN VERMA, D.C.P
ASSOCIATE CONSULTANT PATHOLOGIST
REGD NO. 5340 AMC

CONSULTANTS

Page 2 of 2

DR. I. KALITA, MD DR. T. SARMA, DCP DR. P. GOSWAMI, MD DR. M. SAIKIA, MD(BIOCHEMISTRY)
DR. A. VERMA, DCP DR. M. BARMAN, MD DR. D.J. LAHON, MD (MICRO) DR. M. SARMA, MD (MICRO)

* The results relate to sample tested only. Partial reproduction of reports is prohibited.

APOLLO HOSPITALS GUWAHATI
 LOTUS TOWER GUWAHATI
 GUWAHATI

Station
 Telephone:

EXERCISE STRESS TEST REPORT

Patient Name: MR BANIK PRASENJIT ,
 Patient ID: 06162
 Height:
 Weight:

DOB: 10.12.1989
 Age: 33yrs
 Gender: Male
 Race: Indian

Study Date: 10.06.2023
 Test Type: --
 Protocol: BRUCE

Referring Physician: --
 Attending Physician: --
 Technician: --

Medications:
 --

Medical History:
 --

Reason for Exercise Test:
 --

Exercise Test Summary

Phase Name	Stage Name	Time in Stage	Speed (mph)	Grade (%)	HR (bpm)	BP (mmHg)	Comment
PRETEST	SUPINE	02:07	0.00	0.00	93	140/80	
	STANDING	00:57	0.00	0.00	82	140/80	
EXERCISE	STAGE 1	03:00	1.70	10.00	105	140/80	
	STAGE 2	03:00	2.50	12.00	120	150/80	
	STAGE 3	03:00	3.40	14.00	139	160/80	
	STAGE 4	01:28	4.20	16.00	141	160/80	
RECOVERY		05:10	0.00	0.00	100	130/80	

The patient exercised according to the BRUCE for 10:27 min:s, achieving a work level of Max. METS: 13.40. The resting heart rate of 80 bpm rose to a maximal heart rate of 164 bpm. This value represents 87 % of the maximal, age-predicted heart rate. The resting blood pressure of 140/80 mmHg , rose to a maximum blood pressure of 160/80 mmHg. The exercise test was stopped due to Fatigue.

Interpretation

Summary: Resting ECG: normal.
 Functional Capacity: normal.
 HR Response to Exercise: appropriate.
 BP Response to Exercise: normal resting BP - appropriate response.
 Overall impression: Normal stress test.

Conclusions

TMT IS NEGATIVE FOR INDUCIBLE MYOCARDIAL ISCHAEMIA.

Physician _____



Technician _____

DR. NAZRUL ISLAM
 MBBS, PGDCC.
 Jr. Consultant Cardiologist
 Apollo Hospitals, Guwahati
 Unit : International Hospital



APOLLO HOSPITALS GUWAHATI

Unit : International Hospital
(A unit of Assam Hospitals Ltd.)

Krishna
Check By

DEPARTMENT OF RADIOLOGY & IMAGING

Division of Colour Doppler & Ultrasonography

Patient ID:	AHLG20000030373	Patient Name:	MR BANIK PRASENJIT
Age:	33 Years	Sex:	M
Accession Number:	106202310234753	Modality:	DX
Study Date:	10-Jun-2023	Study:	Chest PA
Referring Physician:	Dr.PRABIN KUMAR SAIKIA		

CHEST PA VIEW

- No active parenchymal lesion is seen in the lung fields.
- Hilar shadows are normal.
- Cardiac size is normal.
- Hemidiaphragms are normal. CP angles are normal.
- Bony thorax is intact.

Saurabh

Dr. Saurabh Choudhury, MD
Consultant Radiology

Date: 10-Jun-2023 10:32:40



S Hazarika, MD R. Baruah, DMRD P. Hatimota, MD R. Sarmah, MD A. Agarwal, MD M. Gohain, MD, S. Choudhury, MD
Discrepancy or transcription error if detected should be sent for correction

Patient ID:	0000030373	Patient Name:	BANIK PRASENJIT
Age:	33 Years	Sex:	M
Accession Number:		Modality:	US
Study Date:	10-Jun-2023	Study:	W/A
Referring Physician:	DR P KR SAIKIA		

USG OF WHOLE ABDOMEN

LIVER

The liver is enlarged in size with bright parenchymal echotexture. No focal lesion is seen. The intrahepatic portal and hepatic venous system are normal. The intrahepatic bile ducts are not dilated.

GALL BLADDER

The gall bladder is normally distended and shows smooth contour. There is no obvious echoreflexive calculus in the gall-bladder. GB wall thickness is within normal limit.

CBD

The CBD is normal in course and calibre. No obvious luminal pathology in visualized portion.

SPLEEN

The spleen is normal in size and echotexture. No focal lesion is noted.

PANCREAS

The pancreas is normal in size and echotexture. No focal lesion is seen. Pancreatic duct is not dilated.

KIDNEYS

Both the kidneys are normal in size, shape, position and echotexture. Cortico-medullary differentiation is maintained. No evidence of calculi or calyceal dilatation on either side. Ureters are not dilated.

Right kidney measures – 109 mm

Left kidney measures – 115 mm

URINARY BLADDER

The urinary bladder is normal in capacity and contour. The wall is not thickened. No intraluminal calculus or mass is seen.

PROSTATE

The prostate gland is normal in size. It weighs about 15 gms.

SEMINAL VESICLE

Both the seminal vesicles appear normal.

No ascites or lymphadenopathy is seen.

Impression:

- **Hepatomegaly with grade – II fatty infiltration**
- **Rest of organs imaged are within normal limits.**

Saurabh


Dr. Saurabh Choudhury, MD
Consultant Radiology

Date: 10-Jun-2023 11:09:57

S Hazarika, MD R. Baruah, DMRD P. Hatimota, MD R. Sarmah, MD A. Agarwal, MD M. Gohain, MD, S. Choudhury, MD
Discrepancy or transcription error if detected should be sent for correction

Patient Details : Mr. BANIK PRASENJIT | Male | 33Yr 0Mth 0Days

UHID : AHLG2.0000030373 **Patient Location:** AHC

Patient Identifier: APHCAH15982 

DRN : 100089809 **Completed on :** 10-JUN-2023 10:16


Ref Doctor : Dr. Prabin Kumar Saikia

ECC

Impression

POOR R WAVE PROGRESSION IN V1-V3

--- END OF THE REPORT ---


DR. MOITREYEE BARUAH
MBBS, PGDCC
Jr. Consultant Cardiologist
Apollo Hospitals, Guwahati
Unit: International Hospital