

DEPT. OF APOLLO HEALTH CHECK



AHB.0001136191
MR. AMAN HEGDE
Age: 35 Year(s) Year(s)/Male
11 Mar 2023 9:56:43 AM

CASE RECORD



Age :

Sex : M/F

UHID :

Physical Examination

General :

Build

Height

172.2

Weight

76.4 kg

BMI :

Anaemia

Icterus

Cyanosis

Clubbing

Oedema

Glands

HEAD & NECK :

ENT :

CVS :

Heart Rate & Rhythm

100 bpm

B.P. : Supine

122/87 mm Hg

Sitting

Standing

SpO2 99

Chest shape

ECHO Screening Report

Heart Sounds

Normal LV Systolic func.

Murmurs

LVEF 60%

Thrills

No. RWMA

RS :

Rate & Type

Breath Sounds

absent 98 C

Aman Hegde

AHB-0001135181

35-year

HT - 172.2 cm

WT - 76.4 kg

HR - 100 bpm

BP - 122/87

11/3/23

By Dr. Manu Reddy

Regular health check up.

LDL: 128 mg/dL

TSH: (A)

triglyceride: 174

DM: fully free

Adv

→ Avoid. Alcohol / Regular exercise / non fat diet

→ to. keep do vit D levels

→ K/A in opd after 3 months / lypd profile / vit D





DEPARTMENT OF BIOCHEMISTRY

Name : **Mr. AMAN HEGDE** Age : **35Yr 9Mth 14Days** Gender : **Male**
 UHID : **AHB 0001135181 / AHBHC119187** W/BNo/RefNo : **AHC**
 SIN \ LRN : **8583959 \ 3746574**
 Specimen : **Plasma**
 Ref Doctor : **Dr. MHC**



Collected on : **11-MAR-2023 12:32 45 PM** Received on : **11-MAR-2023 01:07:14 PM** Reported on : **11-MAR-2023 01:37 27 PM**

2022 MEDIWHEEL FULL BODY HEALTH CHECK UP MALE BELOW 40 YEARS

<u>TEST NAME</u>	<u>RESULT</u>	<u>BIOLOGICAL REFERENCE INTERVALS</u>	<u>UNITS</u>
GLUCOSE - SERUM / PLASMA (POST PRANDIAL) (HEXO KINASE) GLUCOSE - PLASMA (POST PRANDIAL)	67	Non-Diabetic : <=140 Impaired Glucose Tolerance : 140-199 Diabetic : >=200	mg/dL

Report Status:Final

* - Abnormal Value

* END OF REPORT *

Govindaraju N L

CHECKED BY 138762
723076

Printed On : 11-MAR-2023 02:06:20 PM

GOVINDARAJU N L Dr SABHARI PRIYA S
Clinical Biochemist Registrar

YOUR CLINICAL TEST RESULTS

Mr. AMAN HEGDE

MALE / 35 Yrs / AHB.0001135181 / AH8HC119187

2022 MEDIWHEEL FULL BODY HEALTH CHECK UP MALE BELOW 40 YEARS

Date : 11/03/2023

HEMOGRAM

Test Name	Result	Unit	Level	Range
Hemoglobin :Oxyhemoglobin method(Photometric measurement)	16.9	g/dL	●	13-17
RBC Count (Impedance)	5.89 *	x(10) ¹² /l	●	4.5 - 5.5
Packed cell volume (Calculated)	51 *	%	●	40 - 50
MCV (Derived from RBC histogram)	87	fl	●	83 - 101
MCH (Calculated)	29	pg	●	27 - 32
MCHC (Calculated)	33	g/dl	●	31.5 - 34.5
RDW (Calculated)	12.7	%	●	11.60-14.00
Platelet Count (Impedance)	221	x(10) ⁹ /l	●	150 - 450
WBC Count (Impedance)	5.92	x(10) ⁹ /l	●	4 - 11
Neutrophils	56	%	●	40 - 80
Lymphocytes	34	%	●	8.6 - 23.8
Monocytes	9	%	●	2 - 10
Eosinophils	1	%	●	1 - 6
Basophils	0	%	●	0 - 2
ERYTHROCYTE SEDIMENTATION RATE (ESR) (Teflon Capillary Photometry)	21 *	mm/1st hr	●	Adult Male- 0 - 10

URINE ROUTINE (CUE)

Test Name	Result	Unit	Level	Range
Color :	Yellow			Yellow
Volume :	30	ml		
Appearance	Clear			Clear
pH	6.0			
Specific Gravity	1.020		●	1.016 - 1.022

● Within Normal Range

● Borderline High/Low

● Outside Range

YOUR CLINICAL TEST RESULTS

Mr. AMAN HEGDE

MALE / 35 Yrs / AHB.0001135181 / AHBHC119187

2022 MEDIWHEEL FULL BODY HEALTH CHECK UP MALE BELOW 40 YEARS

Date : 11/03/2023

Protein :	NEGATIVE			NEGATIVE
Glucose:	NEGATIVE			NEGATIVE
Ketone	NEGATIVE			NEGATIVE
Bile Salts :	NEGATIVE			NEGATIVE
Bile Pigments:	NEGATIVE			NEGATIVE
Urobilinogen	0.2	E.U./dL	●	0.2 - 1.0
Blood :	NEGATIVE			NEGATIVE
Nitrate:	NEGATIVE			NEGATIVE
Leucocyte Esterases	NEGATIVE			NEGATIVE
RBC	Nil	Cells/hpf		0 - 2
Pus Cells	1-2 /h.p.f	/HPF		0 - 5
Epithelial Cells	Occasional			Occasional - Few

BLOOD GROUPING AND TYPING (ABO and Rh)

Test Name	Result	Unit	Level	Range
Blood Group:	O			
Rh (D) Type:	POSITIVE			
Method:	COLUMN AGGLUTINATION			

LIVER FUNCTION TEST (PACKAGE)

Test Name	Result	Unit	Level	Range
ALT(SGPT) - SERUM	30	U/L	●	<= 50
GLOBULIN - SERUM - CALCULATED	2.7	g/dL	●	Adult 2.0 - 4.0
ALBUMIN:GLOBULIN (RATIO) - CALCULATED	1.7		●	0.8 - 2.0
ALBUMIN - SERUM	4.5	g/dL	●	Adult- 3.5-5.2
ALKALINE PHOSPHATASE - SERUM	73	U/L	●	Adult: 30 - 120
AST (SGOT) - SERUM	23	U/L	●	<= 50

Within Normal Range
 Boderline High/Low
 Outside Range

YOUR CLINICAL TEST RESULTS

Mr. AMAN HEGDE

MALE / 35 Yrs / AHB.0001135181 / AHBHC119187

2022 MEDIWHEEL FULL BODY HEALTH CHECK UP MALE BELOW 40 YEARS

Date : 11/03/2023

BILIRUBIN, TOTAL - SERUM	1.05	mg/dL	●	0.30-1.20
--------------------------	------	-------	---	-----------

NEPHROLOGY RENAL PROFILE (RANDOM)

Test Name	Result	Unit	Level	Range
CHLORIDE - SERUM	104	mmol/L	●	98 - 107

LIPID PROFILE TEST (PACKAGE)

Test Name	Result	Unit	Level	Range
Total Cholesterol	177	mg/dL	●	"Desirable : <200 Borderline : 200 - 239 High Risk : >239 "

NEPHROLOGY RENAL PROFILE (RANDOM)

Test Name	Result	Unit	Level	Range
CREATININE - SERUM	1.18	mg/dL	●	Male : 0.9 -1.3

LIVER FUNCTION TEST (PACKAGE)

Test Name	Result	Unit	Level	Range
GGTP: GAMMA GLUTAMYL TRANSPEPTIDASE - SERUM	41	U/L	●	<= 55

GLUCOSE - SERUM / PLASMA (FASTING)

Test Name	Result	Unit	Level	Range
Glucose - Plasma (Fasting)	86	mg/dL	●	"Non-Diabetic : <= 100 Impaired Fasting Glucose: 100-125 Diabetic : >= 126 "

GLYCATED HEMOGLOBIN (HBA1C) - WHOLE BLOOD

Test Name	Result	Unit	Level	Range
Glycosylated Hemoglobin (HbA1c)	6.1	%	●	"NON-DIABETICS <= 5.6 PRE-DIABETIC: 5.7-6.4 DIABETIC >= 6.5"

LIPID PROFILE TEST (PACKAGE)

Test Name	Result	Unit	Level	Range
HDL CHOLESTEROL - SERUM	36	mg/dL	●	"Low : <40 High : >59"

Within Normal Range
 Boderline High/Low
 Outside Range

YOUR CLINICAL TEST RESULTS

Mr. AMAN HEGDE

MALE / 35 Yrs / AHB.0001135181 / AHBHC119187

2022 MEDIWHEEL FULL BODY HEALTH CHECK UP MALE BELOW 40 YEARS

Date : 11/03/2023

LDL Cholesterol (Direct LDL)	128 *	mg/dL	●	"Optimal : <100Near/Above Optimal: 100 – 129Borderline High: 130 – 159High: 160 – 189Very High: > 189"
------------------------------	-------	-------	---	---

NEPHROLOGY RENAL PROFILE (RANDOM)

Test Name	Result	Unit	Level	Range
POTASSIUM - SERUM	4.5	mmol/L	●	3.5-5.1

LIVER FUNCTION TEST (PACKAGE)

Test Name	Result	Unit	Level	Range
PROTEIN TOTAL - SERUM	7.2	g/dL	●	ADULT: 6.0 - 8.5

NEPHROLOGY RENAL PROFILE (RANDOM)

Test Name	Result	Unit	Level	Range
SODIUM - SERUM	140	mmol/L	●	135 - 145

THYROID PROFILE - I(T3,T4 AND TSH)

Test Name	Result	Unit	Level	Range
TOTAL T3: TRI IODOTHYRONINE - SERUM	123.46	ng/dL	●	Adults: 87 - 178
TOTAL T4: THYROXINE - SERUM	7.2	µg/dL	●	5.93 - 13.29

LIPID PROFILE TEST (PACKAGE)

Test Name	Result	Unit	Level	Range
Triglycerides - Serum	174 *	mg/dL	●	"Normal: < 150Borderline High: 150 – 199High: 200 – 499Very High: > 499" < 5.0
TOTAL CHOLESTEROL/HDL CHOLESTEROL RATIO(Calculated)	4.9		●	

THYROID PROFILE - I(T3,T4 AND TSH)

Test Name	Result	Unit	Level	Range
THYROID STIMULATING HORMONE [TSH]	2.74	µIU/mL	●	0.34 - 5.6

NEPHROLOGY RENAL PROFILE (RANDOM)

Within Normal Range
 Boderline High/Low
 Outside Range

YOUR CLINICAL TEST RESULTS

Mr. AMAN HEGDE

MALE / 35 Yrs / AHB.0001135181 / AHBHC119187

2022 MEDIWHEEL FULL BODY HEALTH CHECK UP MALE BELOW 40 YEARS

Date : 11/03/2023

Test Name	Result	Unit	Level	Range
UREA - SERUM	23	mg/dL	●	15 - 45
URIC ACID - SERUM	6.4	mg/dL	●	Adult Male: 3.0 - 7.0

LIPID PROFILE TEST (PACKAGE)

Test Name	Result	Unit	Level	Range
VLDL CHOLESTEROL - SERUM	35	mg/dl	●	Desirable: <30

LIVER FUNCTION TEST (PACKAGE)

Test Name	Result	Unit	Level	Range
BILIRUBIN DIRECT - SERUM	0.23 *	mg/dL	●	upto 0.4
BILIRUBIN INDIRECT - SERUM - CALCULATED	0.82	mg/dL	●	0.1 - 1.0

NEPHROLOGY RENAL PROFILE (RANDOM)

Test Name	Result	Unit	Level	Range
BICARBONATE (HCO ₃) - SERUM	28		●	Healthy Adults: 22 - 29

● Within Normal Range ● Boderline High/Low ● Outside Range

YOUR CLINICAL TEST RESULTS

Mr. AMAN HEGDE

MALE / 35 Yrs / AHB.0001135181 / AHBHC119187

2022 MEDIWHEEL FULL BODY HEALTH CHECK UP MALE BELOW 40 YEARS

Date : 11/03/2023

INVESTIGATIONS NOT DONE / NOT YET REPORTED / NOT PART OF PACKAGE (LAB, RADIOLOGY & CARDIOLOGY)

Haematology

STOOL ROUTINE

Biochemistry

GLUCOSE - SERUM / PLASMA (RANDOM)

GLUCOSE - SERUM / PLASMA (POST PRANDIAL)

CARDIOLOGY

ECHO/TMT - OPTIONAL

Ultrasound Radiology

ULTRASOUND - WHOLE ABDOMEN

CARDIOLOGY

ECG

X Ray

X-RAY CHEST PA

● Within Normal Range

● Boderline High/Low

● Outside Range

DEPARTMENT OF RADIOLOGY

AH-QF-RD-04

Patient's Details :	Mr. AMAN HEGDE	Ward/Bed No. :	M 035Y
UHID :	AHB.0001135181	Scanned on :	AHC / AHC
I.P.No./Bill No. :	AHBHC119187	Reported On :	11-Mar-2023 10:54
Accession Number :	10601.123028972		11-Mar-2023
Referring Doctor :	null		11:22:25

X-RAY CHEST FRONTAL VIEW

Clinical Information: Health checkup.

Lung fields appear clear bilaterally with normal bronchovascular markings.

Cardiac silhouette and cardiothoracic ratio appear normal.

Costophrenic angles appear normal on both sides.

Domes of the diaphragm appear normal.

Underlying bony and soft tissue shadows appear normal.

=====

IMPRESSION:

No definite abnormality noted on the chest radiograph.

-Suggested clinical and other investigation correlation

=====

Dr Saksham Sharma
Radiology Resident

N.B. : This is only a professional opinion and not the final diagnosis. Radiological investigations are subject to variations due to technical limitations. Hence, correlation with clinical findings and other investigations should be carried out to know true nature of illness.

AH-QF-RD-04

DEPARTMENT OF RADIOLOGY

Patient's Details :	Mr. AMAN HEGDE		M	035Y
UHID :	AHB.0001135181	Ward/Bed No. :		AHC / AHC
I.P.No./Bill No. :	AHBHC119187	Scanned on :		11-Mar-2023 10:54
Accession Number :	10601.123028972	Reported On :		11-Mar-2023 11:22:25
Referring Doctor :	null			

---END OF THE REPORT---

N.B. : This is only a professional opinion and not the final diagnosis. Radiological investigations are subject to variations due to technical limitations. Hence, correlation with clinical findings and other investigations should be carried out to know true nature of illness.

DEPARTMENT OF RADIOLOGY

Patient's Details : Mr. AMAN HEGDE	
UHID : AHB.0001135181	M 035Y
I.P.No./Bill No. : AHBHC119187	Ward/Bed No. : AHC / AHC
Accession Number : 10601.223022758	Scanned on : 11-Mar-2023 10:06
Referring Doctor : null	Reported On :

ULTRASOUND WHOLE ABDOMEN

Clinical Information: - Routine health checkup.

Liver appears normal in size, shape and shows diffuse increase in echogenicity. No focal parenchymal lesions identified. No evidence of intra/extrahepatic biliary tree dilatation noted. Portal vein appears to be of normal size.

Gall bladder is partially distended.

Spleen appears normal in size, shape and echopattern. No focal parenchymal lesions identified.

Pancreas: Head appears normal. Rest obscured by bowel gas shadows.

Both kidneys appear normal in size, shape and echopattern. Corticomedullary differentiation appears maintained. No evidence of calculi or hydronephrosis seen on either side.

Urinary bladder is partially distended.

Prostate appears grossly normal.

No evidence of ascites or pleural effusion seen.

IMPRESSION:

Fatty liver.

- Suggested clinical correlation.

=====

Enclosed report) MI

DR. ANJITHA S
RESIDENT

DR. ARUNA R. PATIL
MD, DNB, FRCR
CONSULTANT

N.B. : This is only a professional opinion and not the final diagnosis. Radiological investigations are subject to variations due to technical limitations. Hence, correlation with clinical findings and other investigations should be carried out to know true nature of illness.

APOLLO HOSPITALS

Patient Details

Name: AMAN HEGDE ID: AHB1135181
 Date: 11-Mar-23
 Age: 35 y Sex: M

Time: 12:03:37

Height: 172 cms

Weight: 76 Kgs



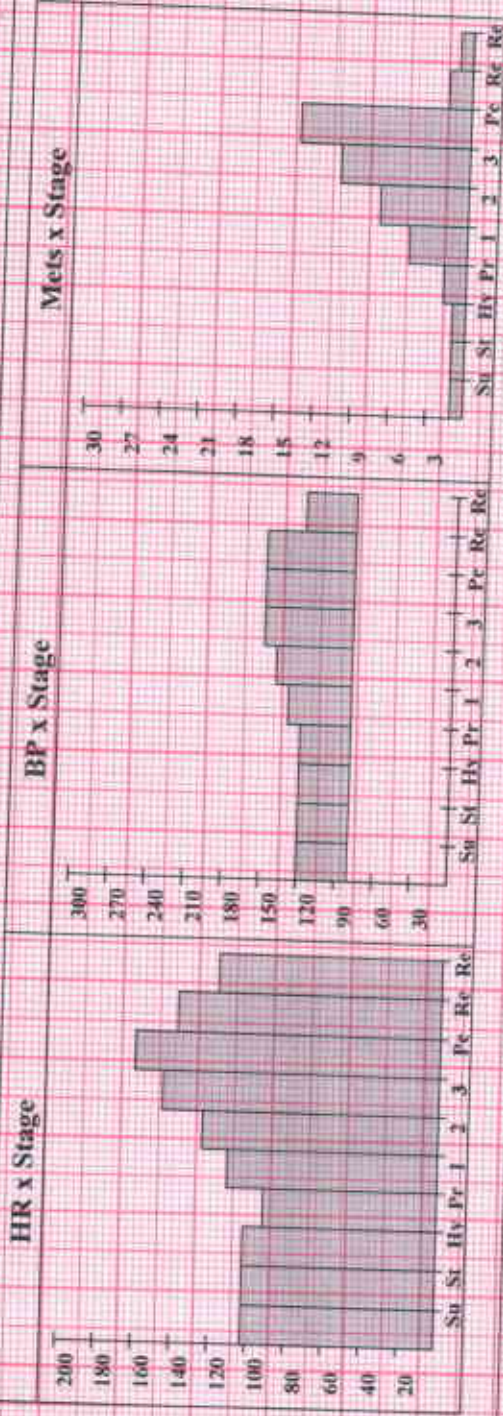

Interpretation

GOOD EFFORT TOLERANCE
 NORMAL HR AND BP RESPONSE
 NO ANGINA OR ARRHYTHMIAS
 NO SIGNIFICANT ST-T CHANGES NOTED
 IMP:- STRESS TEST NEGATIVE FOR INDUCIBLE ISCHAEMIA.

AMN

Ref. Doctor: AIJC

(Summary Report edited by user)

Doctor: DR K M NAIR

Scholar CS-20 V1.9

[Signature]

AHB.0001135181
35 Years

AMAN HEGDE
Male

11-Mar-23 10:50:23 AM

Rate 77
PR 198
QRSD 86
QT 387
QTc 438
--AXIS--
P 63
QRS 60
T 41

AHB.0001135181
MR. AMAN HEGDE
Age: 35 Year(s) 0 Month(s)
11 Mar 2023 8:35:42 AM



12 Lead; Standard Placement



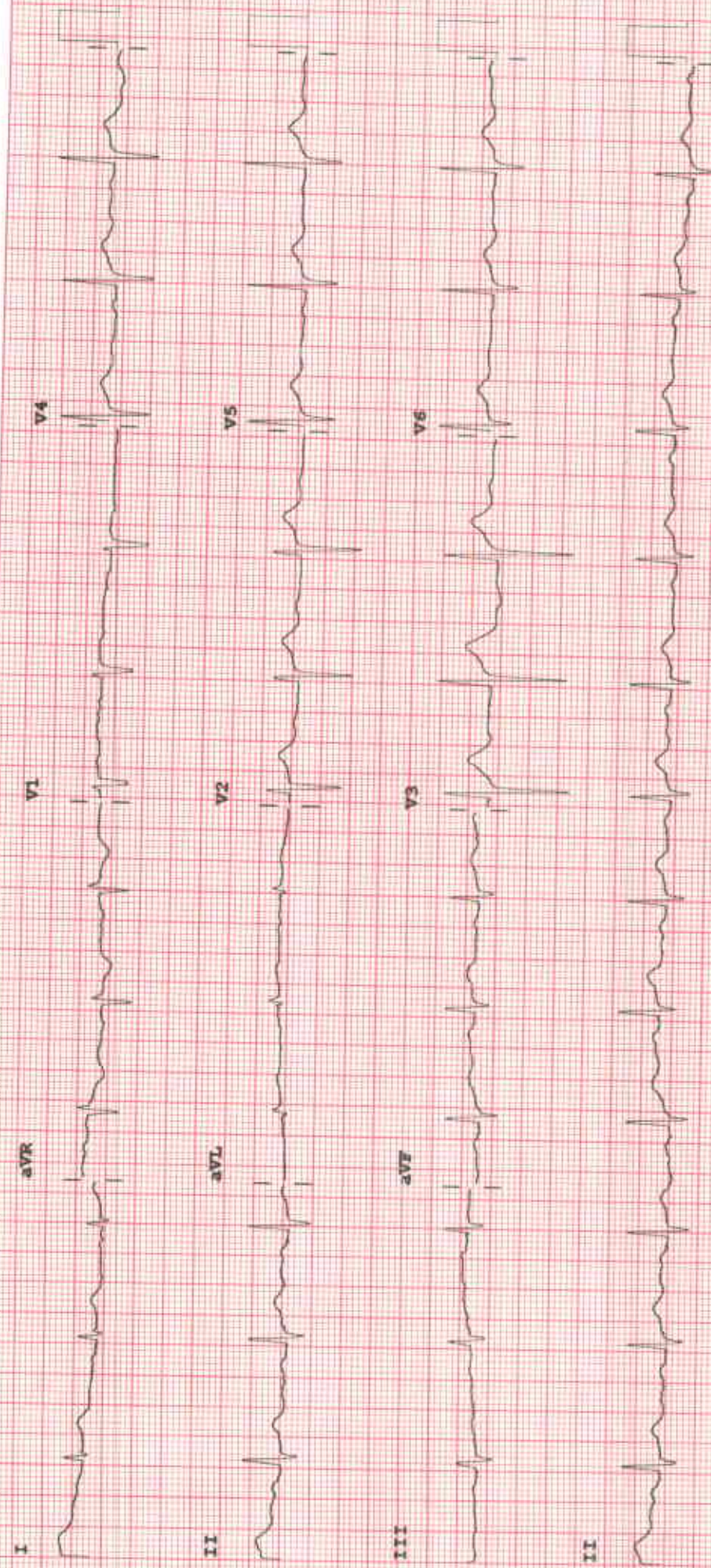

Device: Speed: 25 mm/sec Limb: 10 mm/mV Chest: 10.0 mm/mV P 50~ 0.15-100 Hz 100H CL P?