

आपका आधार क्रमांक / Your Aadhaar No

2253 8670 8041

आधार — आम आदमी का अधिकार



भारत सरकार

GOVERNMENT OF INDIA

ममता शुक्ला

Mamta Shukla

जन्म वर्ष / Year of Birth : 1977

महिला / Female

Mamta Shukla
8960813318

2253 8670 8041



Age / Gender: 44/Female
Patient ID: IDCD0190512122
Patient Name: Mrs.MAMTA SHUKLA

Date and Time: 23rd Jul 21 11:00 AM



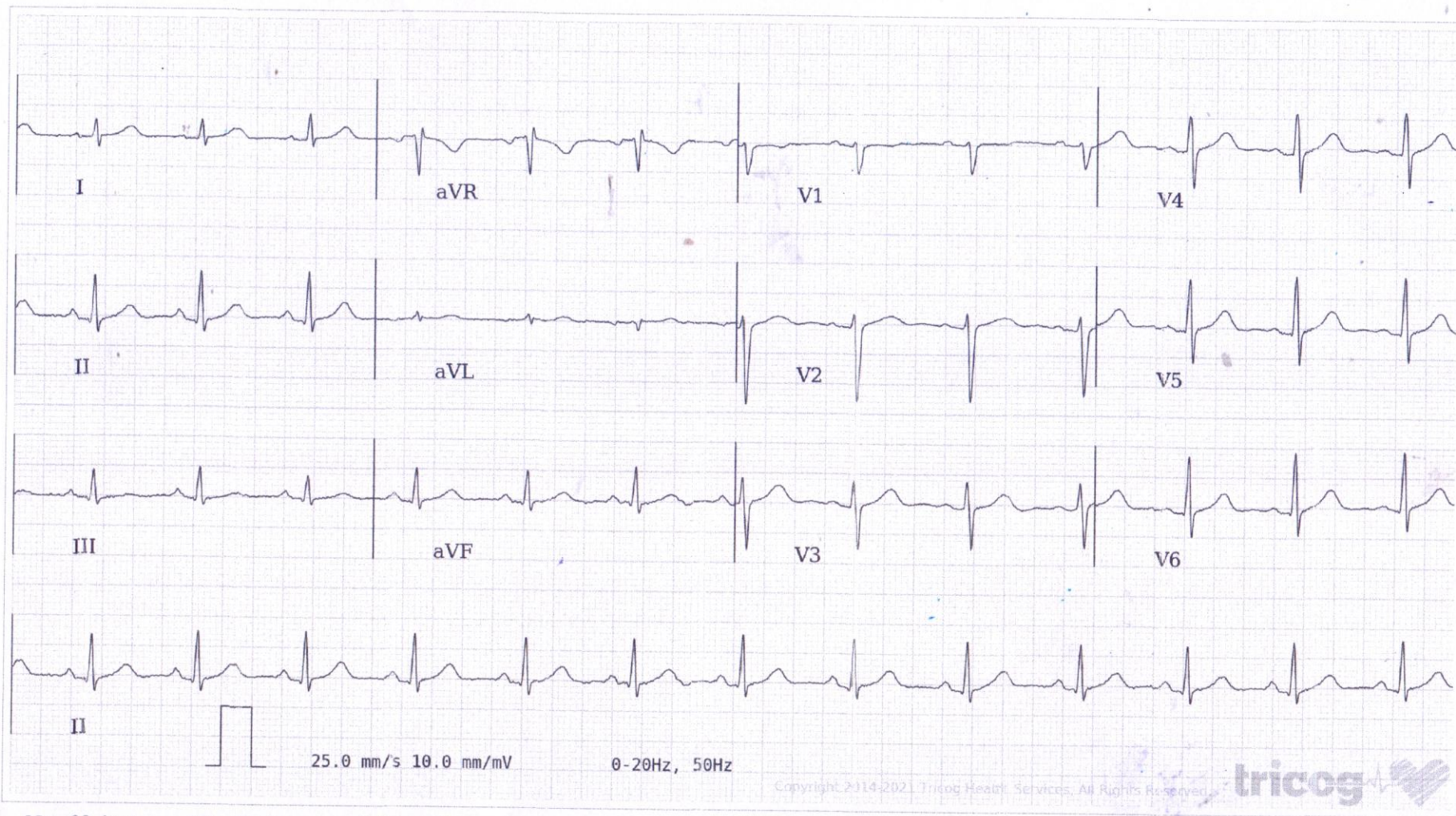

AR: 82 bpm VR: 82 bpm QRSD: 92 ms QT: 380 ms QTc: 443 ms PRI: 156 ms P-R-T: 75° 67° 49°

ECG Within Normal Limits: Sinus Rhythm, Normal Axis. Please correlate clinically.

AUTHORIZED BY

Dr. Charit
MD, DM: Cardiology

REPORTED BY

Dr Kavitha A

Disclaimer: Analysis in this report is based on ECG alone and should only be used as an adjunct to clinical history, symptoms and results of other invasive and non-invasive tests and must be interpreted by a qualified physician.

63382