

HEALTH CHECK UP

Name : Davidson Singh

Date : 9/3/24

Age : 24y

Sex : Male / Female
 Male

Marital status : Married / Single
 Married

PERSONAL HISTORY

Habits : Smoking / Tobacco & Snuff / Alcohol no

Drug allergy if any :

Medical : / no

Surgical :

Height 173 cm Weigh 84 Kg. BP 120/70 Pulse 60nd

Vision : Rt 6/60 Lt 6/60 With Spectacles Rt 6/6 Lt 6/9

Colour Vision : Normal / Abnormal Near Vision MSABE

FAMILY HISTORY

Father Mother Siblings

CVS : Heart Sound Normal Murmurs Absent Thrills Absent

RS : Rate /mt Breath sounds Normal Adventitious Absent

ABDOMEN : Tenderness Absent Rigidity Absent Bowel sound Normal

Liver NAD Kidney NAD Hernia Absent

CNS : Cranial Nerves NAD Sensory System..... NAD Motor System..... NAD

ENT NAD

Remarks

Dr. Bharti Jeswani
MBBS

Dr. Seema Kale
MBBS, MD

Dr. S. K. Suri
MBBS

Dr. Meenakshi
MBBS

HOME SAMPLE COLLECTION FACILITY AVAILABLE

Licensee : Bharti Medicare Pvt. Ltd. The Apollo Clinic, C-70, Major Sudesh Kumar Marg, Opp. Madhav Park, Near Main Market, Rajouri Garden, New Delhi-110 027
Phone : (011) 2591 8222 / 8333 / 8444, 9811061009, E-mail : rajourigarden@theapolloclinic.com, Website : www.apolloclinicrajourigarden.com

MSME UAM NO. : DL11E0021531

Patient Name	: Mr. Ravinder Singh	MR No	: FRAJ.0000243446
Age/Sex	: 34 Y/M	Visit No	: FRAJOPV119001
Pres Doctor	:	Bill Date	:09-03-2024 08:44
Ref.by	: SELF	Report Date	: 10-03-2024 10:39

X-RAY CHEST PA VIEW

- Both lungs fields do not show any active parenchymal lesion.
- Both costophrenic angles are normal.
- B/L hila appear normal in size & density.
- Both domes of diaphragm are normal.
- Cardiac silhouette appears normal.
- Visualised soft tissues and bony cage appear normal.

IMPRESSION:- NORMAL STUDY.

To be correlate clinically.

Dr. Rahul Gera
Consultant Radiologist.

BOB

NAME - RAVINDER SINGH

I Don't need stool sample

Bank of Baroda.
Delhi - Sultanpur mazar Branch.

Pranav
9/03/2024

ID: 30

09-03-2024 12:55:08

ravinder singh

Male 34Years

cm / mmHg

kg

Req. No. :

Room No. :

Diagnosis Information:

Sinus bradycardia with sinus arrhythmia

Inferior T wave abnormality is nonspecific

Borderline ECG

HR : 51 bpm

P : 104 ms

PR : 156 ms

QRS : 92 ms

QT/QTcBz : 388/358 ms

P/QRS/T : 26/-3/-6 °

RV5/SV1 : 1272/0.800 mV

Report Confirmed by:



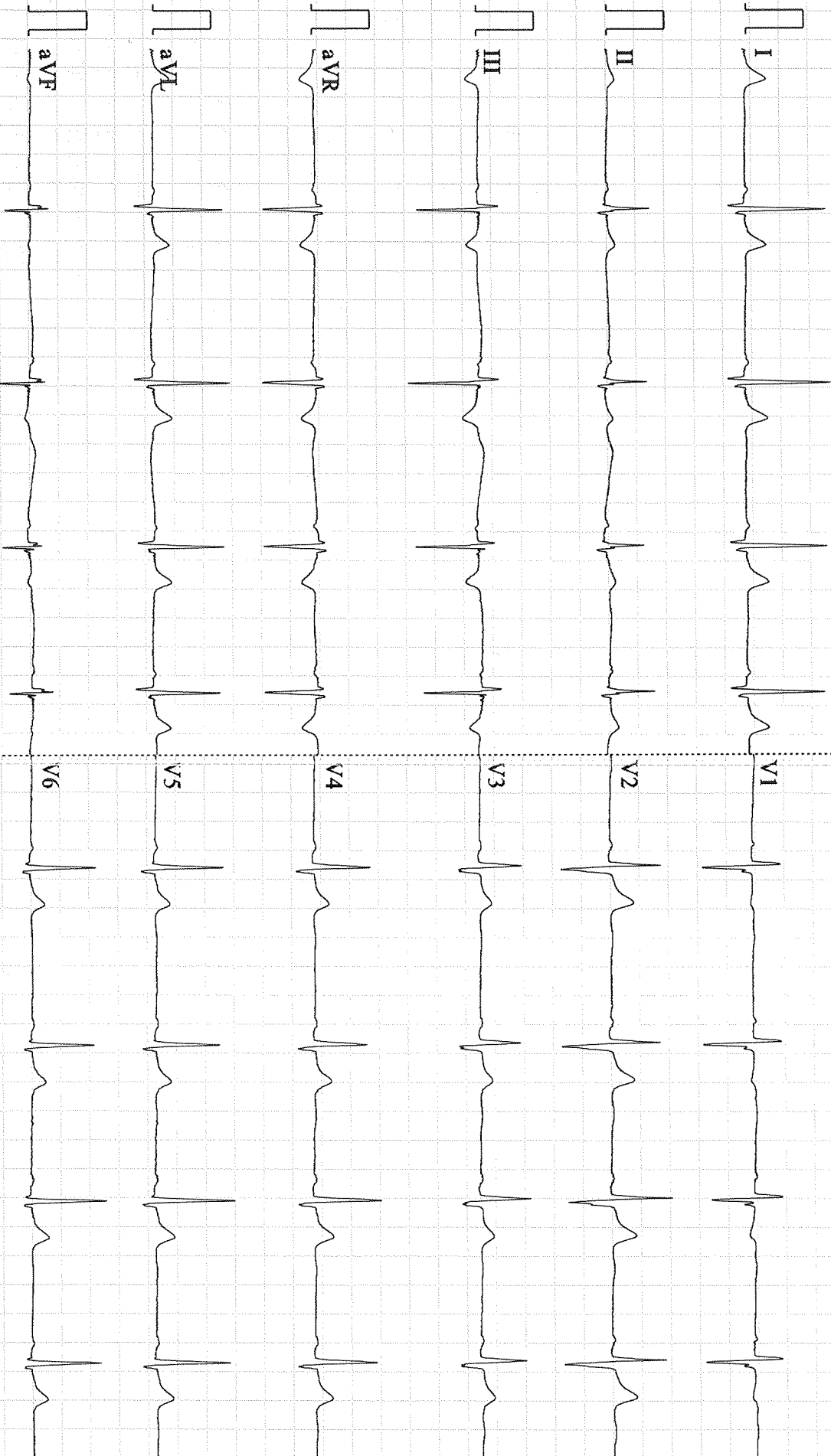

NAME: MR RAVINDER SINGH
REF

AGE: 34 / Sex / M
DATE 09/03/2024


ECHO ADULT (COLOUR DOPPLER)

DIMENSIONS		NORMAL	DIMENSIONS		NORMAL
Ao (ed)	29.0 mm	(1.5 cm/m ²)	IVS (Ed)	10.4 mm	(0.6-1.2cm)
LA (es)	39.0 mm	(1.5 cm/m ²)	LVPW (Ed)	10.0 mm	(.6-1.1cm)
RVID (ed)	Normal	(0.9cm/m ²)	EF	60.0 %	(0.62-0.85)
LVID (ed)	46.0 mm	(2.6-3.4 cm/m ²)	FS	30.0	
LVID (es)	27.0 mm				

MORPHOLOGICAL DATA

Mitral Valve	Normal	Interatrial Septum	Normal
Aortic Valve	Normal	Interventricular Septum	Normal
Tricuspid Valve	Normal	Pulmonary Artery	Normal
Pulmonary Valve	Normal	Aorta	Normal
Right Ventricle	Normal	Right Atrium	Normal
Left Ventricle	Normal	Left Atrium	HIGH Normal
Pericardium	Normal		
Colour Doppler	Normal, NO PAH, IVC NORMAL, LV DIASTOLIC FUNCTION NORMAL.		
Wall motion	Normal		

IMPRESSION : NORMAL STUDY



DR SEEMA KALE MD
SEN. (PHYSICIAN)



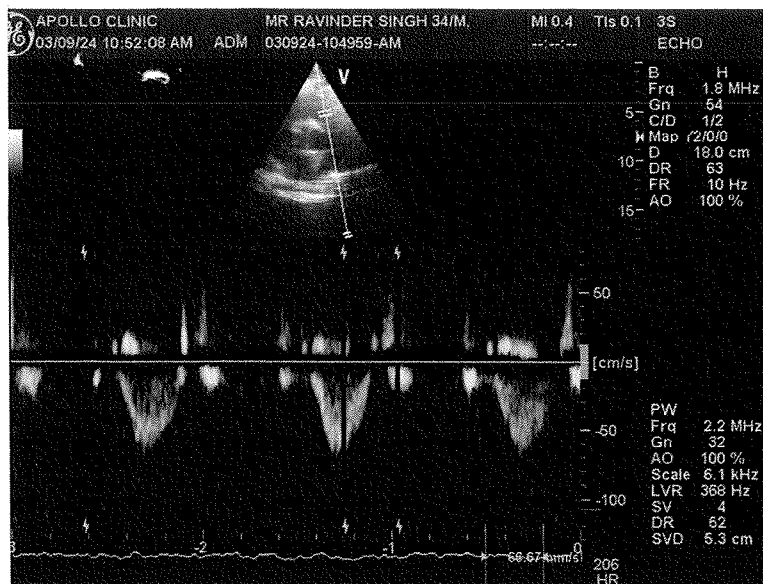

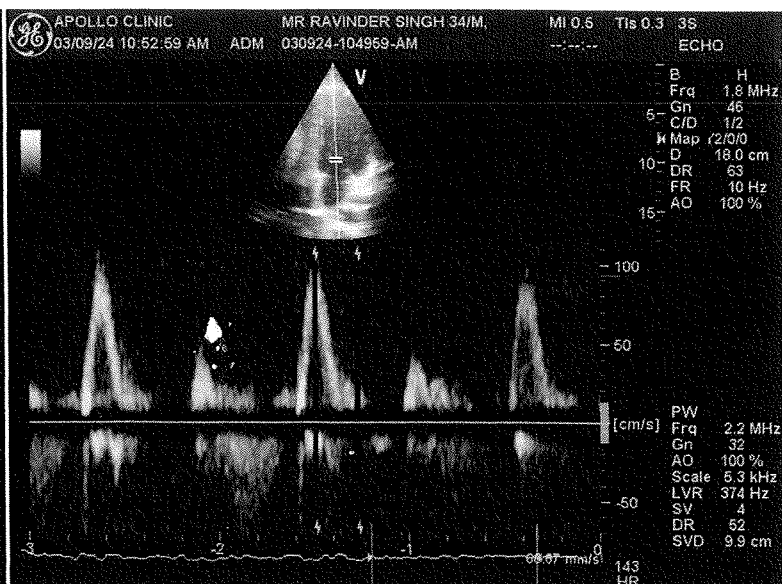

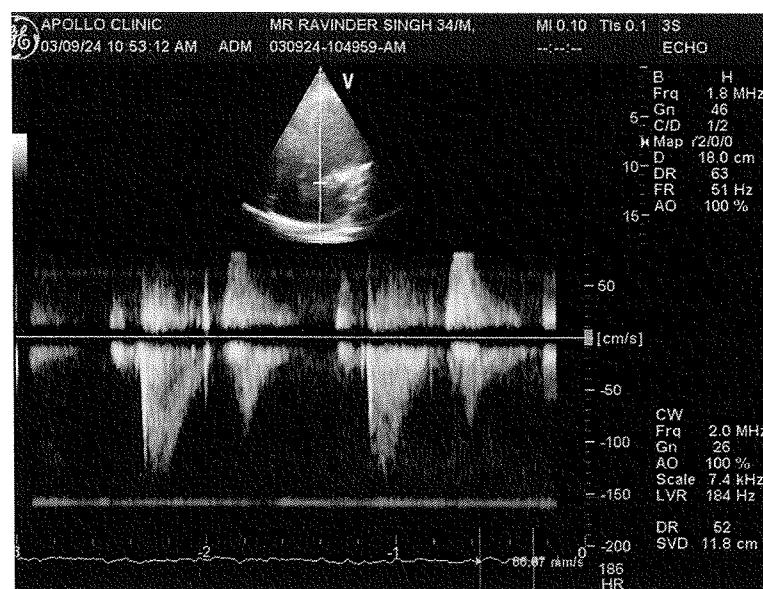

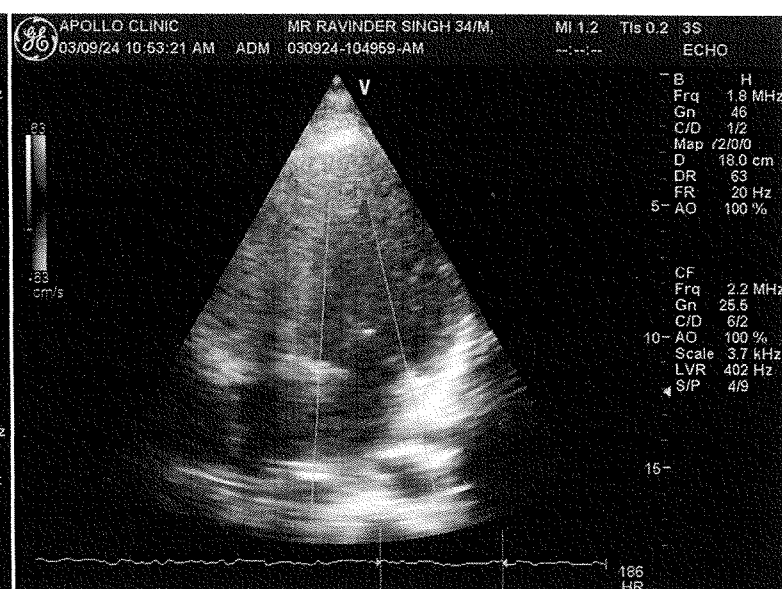

Patient Name	: Mr. Ravinder Singh	MR No	: FRAJ.0000243446
Age/Sex	: 34 Y/M	Visit No	: FRAJOPV119001
Pres Doctor	:	Bill Date	:09-03-2024 08:44
Ref.by	: SELF	Report Date	: 09-03-2024 16:51

ULTRASOUND WHOLE ABDOMEN

LIVER: Liver is normal in shape, size and echotexture. No focal intra-hepatic lesion detected. Intra-hepatic biliary radicals are not dilated. Portal vein is normal in calibre.

GALL BLADDER: Gall bladder is well visualized. Its wall thickness is normal. No calculus or mass lesion is seen in gall bladder. Common bile duct is normal (not dilated).

PANCREAS: Pancreas appears normal in size and echopattern.

SPLEEN: Spleen appears normal in size and echopattern.

KIDNEYS: Both kidneys are normal in position, size and outline. Cortico-medullary differentiation of both kidneys is maintained. Central sinus echoes are compact. No calculus / hydronephrosis seen.

Visualised parts of retroperitoneum do not show any lymphadenopathy.

URINARY BLADDER: Urinary bladder is well distended and shows clear contents.

PROSTATE: Prostate is normal in shape, size and echotexture.

No free fluid detected.

IMPRESSION:- NORMAL STUDY

To be correlate clinically.


Dr. Shailza Minocha
Consultant Radiologist.

Disclaimer: Renal calculi less than 5mm could be missed on an Ultrasound. NCCT KUB is the modality of choice for the same.

Patient Name : Mr. Ravinder Singh
UHID/MR No. : FRAJ.0000243446
Visit Date : 09-03-2024 08:42
Sample Collected on : 09-03-2024 09:00
Ref Doctor : SELF
Emp/Auth/TPA ID : 4654655
Sponsor Name : MEDIWHEELS HEALTH CARE

Age / Gender : 34Y/Male
OP Visit No : FRAJOPV119001
Reported on : 09-03-2024 15:07
Specimen : Whole Blood (Edta)
Pres Doctor: :


DEPARTMENT OF LABORATORY MEDICINE

TEST NAME	RESULT	BIOLOGICAL REFERENCE INTERVALS	UNITS
COMPLETE BLOOD COUNT			
Hb (Haemoglobin) Method: Non Cyanide	14.2	13 - 18	gm/dl
PCV/Haematocrit Method: RBC pulse height detect	42.8	40 - 50	%
ESR. Method: Westergren's Method	07	0 - 20	mm/1st Hr
TLC Method: DC Detection Method	5300	4000 - 10000	/cumm.
RBC COUNT. Method: DC Detection Method	4.3*	5 - 6	Million/cmm
PLATELET COUNT Method: DC Detection Method	2.54	1.5 - 4.1	lakh/cumm.
MCV Method: Derived	97.7	77 - 98	fl
MCH Method: Derived	32.0	27 - 32	pg
MCHC Method: Derived	33.1	31.5 - 34.5	gm/dl
NEUTROPHIL Method: Microscopy	59	40 - 70	%
LYMPHOCYTE Method: Microscopy	34	20 - 40	%
EOSINOPHIL Method: Microscopy	04	1.0 - 6.0	%
MONOCYTE Method: Microscopy	03	2.0 - 10.0	%
BLOOD GROUP AND RH TYPE			
ABO Group	AB		
RH	Positive		

End of the report

Results are to be correlated clinically

Lab Technician / Technologist
Yogita


Dr. Prashant Purwar
 MBBS, DCP
 Consultant Pathologist

• CLINICAL CORRELATION IS ESSENTIAL FOR FINAL DIAGNOSIS. • IF THE TESTS RESULTS ARE UNEXPECTED PLEASE CONTACT THE LABORATORY. • ALL THE CONGENITAL ANOMALIES IN THE FETUS MAY NOT BE DIAGNOSED IN ULTRASONOGRAPHY. • THIS REPORT IS NOT VALID FOR MEDICOLEGAL PURPOSE.

Licensee : Bharti Medicare Pvt. Ltd. The Apollo Clinic, C-70, Major Sudesh Kumar Marg, Opp. Madhav Park, Near Main Market, Rajouri Garden, New Delhi-110 027
 Phone : (011) 2591 8222 / 8333 / 8444, 9811061009, E-mail : rajourigarden@theapolloclinic.com, Website : www.apolloclinicrajourigarden.com

MSME UAM NO. : DL11E0021531

Patient Name : Mr. Ravinder Singh
UHID/MR No. : FRAJ.0000243446
Visit Date : 09-03-2024 08:42
Sample Collected on : 09-03-2024 09:00
Ref Doctor : SELF
Emp/Auth/TPA ID : 4654655
Sponsor Name : MEDIWHEELS HEALTH CARE

Age / Gender : 34Y/Male
OP Visit No : FRAJOPV119001
Reported on : 10-03-2024 11:56
Specimen : Plasma(Fluoride)
Pres Doctor: :

DEPARTMENT OF LABORATORY MEDICINE

TEST NAME	RESULT	BIOLOGICAL REFERENCE INTERVALS	UNITS
GLUCOSE - (FASTING)			
GLUCOSE - (FASTING) Method: (GOD-POD).	88	70 - 110	mg/dL
GLUCOSE - (POST PRANDIAL)			
GLUCOSE - (POST PRANDIAL) Method: (GOD-POD)	102	70-140	mg/dl
GLYCOSYLATED HEMOGLOBIN (HBA1C)			
GLYCOSYLATED HEMOGLOBIN (HBA1C) - WHOLE BLOOD Method: BORONATE AFFINITY	5.3	4.2 - 6.0	%
LIPID PROFILE TEST (PACKAGE)			
CHOLESTEROL Method: CHOD - PAP	181	Desirable < 200 Borderline High : 200-239 High : > 240	mg/dl
Triglyceride Method: GPO-PAP	211*	50-200	mg/dl
HDL Method: DIRECT	61.1*	30 - 50	mg/dl
LDL Method: DIRECT	77.7	60 - 100	mg/dl
VLDL Method: Calculated	42.2*	<40	mg/dl
CHOLESTEROL / HDL RATIO Method: Calculated.	2.9	0 - 4.5	

End of the report

Results are to be correlated clinically

Lab Technician / Technologist
Yogita

Dr. Prashant Purwar
MBBS, DCP
Consultant Pathologist

• CLINICAL CORRELATION IS ESSENTIAL FOR FINAL DIAGNOSIS. • IF THE TESTS RESULTS ARE UNEXPECTED PLEASE CONTACT THE LABORATORY.
• ALL THE CONGENITAL ANAMOLIES IN THE FETUS MAY NOT BE DIAGNOSED IN ULTRASONOGRAPHY. • THIS REPORT IS NOT VALID FOR MEDICOLEGAL PURPOSE.

Licensee : Bharti Medicare Pvt. Ltd. The Apollo Clinic, C-70, Major Sudesh Kumar Marg, Opp. Madhav Park, Near Main Market, Rajouri Garden, New Delhi-110 027
Phone : (011) 2591 8222 / 8333 / 8444, 9811061009, E-mail : rajourigarden@theapolloclicin.com, Website : www.apolloclicinrajourigarden.com

MSME UAM NO. : DL11E0021531

Patient Name : Mr. Ravinder Singh
UHID/MR No. : FRAJ.0000243446
Visit Date : 09-03-2024 08:42
Sample Collected on : 09-03-2024 09:00
Ref Doctor : SELF
Emp/Auth/TPA ID : 4654655
Sponsor Name : MEDIWHEELS HEALTH CARE

Age / Gender : 34Y/Male
OP Visit No : FRAJOPV119001
Reported on : 10-03-2024 11:57
Specimen : Serum
Pres Doctor: :


DEPARTMENT OF LABORATORY MEDICINE

TEST NAME	RESULT	BIOLOGICAL REFERENCE INTERVALS	UNITS
LIVER FUNCTION TEST (PACKAGE)			
BILIRUBIN - TOTAL. Method: Jendrassik	0.59	0.1 - 1.3	mg/dl
Bilirubin (Direct)-Serum Method: Diazo.	0.12	0 - 0.3	mg/dl
A/G Method: Calculated	1.4	1.0 - 2.0	
BILIRUBIN - INDIRECT. Method: Calculated.	0.47	<1.1	
SGOT /AST Method: IFCC (With P5P)	73.7*	0 - 35	U/L
SGPT/ALT Method: IFCC (With P5P)	98.9*	0 - 45	U/L
ALKALINE PHOSPHATE Method: AMP BUFFER	108.1	30 - 117	U/L
GGT. Method: SZA Z	49.8	10 - 50	U/L
TOTAL PROTEIN Method: Biuret	7.1	5.8-8.0	g/dl
ALBUMIN Method: BCG	4.2	3.7-5.2	g/dl
GLOBULIN Method: Calculated	2.9	2.5 - 3.5	mg/dL
Thyroid Profile 2(Free T4, Free T3 And TSH)			
Serum FT3	4.0	3.2 - 5.9	pmol/l
Serum FT4	14.8	10.6 - 21.0	pmol/l
Serum TSH	2.5	0.38 - 5.0	uIU/ml

End of the report

Results are to be correlated clinically

Lab Technician / Technologist
Yogita


Dr. Prashant Purwar
MBBS, DCP
Consultant Pathologist

• CLINICAL CORRELATION IS ESSENTIAL FOR FINAL DIAGNOSIS. • IF THE TESTS RESULTS ARE UNEXPECTED PLEASE CONTACT THE LABORATORY.
 • ALL THE CONGENITAL ANOMOLIES IN THE FETUS MAY NOT BE DIAGNOSED IN ULTRASONOGRAPHY. • THIS REPORT IS NOT VALID FOR MEDICOLEGAL PURPOSE.

Licensee : Bharti Medicare Pvt. Ltd. The Apollo Clinic, C-70, Major Sudesh Kumar Marg, Opp. Madhav Park, Near Main Market, Rajouri Garden, New Delhi-110 027
 Phone : (011) 2591 8222 / 8333 / 8444, 9811061009, E-mail : rajourigarden@theapolloclinic.com, Website : www.apolloclinicrajourigarden.com

MSME UAM NO. : DL11E0021531

Patient Name : Mr. Ravinder Singh
 UHID/MR No. : FRAJ.0000243446
 Visit Date : 09-03-2024 08:42
 Sample Collected on : 09-03-2024 09:00
 Ref Doctor : SELF
 Emp/Auth/TPA ID : 4654655
 Sponsor Name : MEDIWHEELS HEALTH CARE

Age / Gender : 34Y/Male
 OP Visit No : FRAJOPV119001
 Reported on : 10-03-2024 11:57
 Specimen : Serum
 Pres Doctor: :

DEPARTMENT OF LABORATORY MEDICINE

TEST NAME	RESULT	BIOLOGICAL REFERENCE INTERVALS	UNITS
KFT - RENAL PROFILE-SERUM			
UREA Method: Urease	24.1	10-50	mg/dl
Creatinine Method: Jaffe	0.76	0.5 - 1.3	mg/dl
Uric Acid Method: Uricase	3.9	3.5 - 7.2	mg/dl
Sodium(Na) Method: ISE	142.0	136 - 142	mmol/L
Potassium(K) Method: ISE	4.5	3.8 - 5.0	mmol/L
Chloride(Cl) Method: ISE	101.9	95 - 103	mmol/L
Calcium. Method: OCPC	9.7	9.2 - 11.0	mg/dl
Phosphorus Method: Molybdate UV	3.1	2.3 - 4.7	mg/dl

End of the report

Results are to be correlated clinically

Lab Technician / Technologist
Yogita

Dr. Prashant Purwar
MBBS, DCP
Consultant Pathologist

• CLINICAL CORRELATION IS ESSENTIAL FOR FINAL DIAGNOSIS. • IF THE TESTS RESULTS ARE UNEXPECTED PLEASE CONTACT THE LABORATORY.
 • ALL THE CONGENITAL ANOMALIES IN THE FETUS MAY NOT BE DIAGNOSED IN ULTRASONOGRAPHY. • THIS REPORT IS NOT VALID FOR MEDICOLEGAL PURPOSE.

Licensee : Bharti Medicare Pvt. Ltd. The Apollo Clinic, C-70, Major Sudesh Kumar Marg, Opp. Madhav Park, Near Main Market, Rajouri Garden, New Delhi-110 027
 Phone : (011) 2591 8222 / 8333 / 8444, 9811061009, E-mail : rajourigarden@theapolloclinic.com, Website : www.apolloclinicrajourigarden.com

MSME UAM NO. : DL11E0021531

Patient Name : Mr. Ravinder Singh
 UHID/MR No. : FRAJ.0000243446
 Visit Date : 09-03-2024 08:42
 Sample Collected on : 09-03-2024 09:00
 Ref Doctor : SELF
 Emp/Auth/TPA ID : 4654655
 Sponsor Name : MEDIWHEELS HEALTH CARE

Age / Gender : 34Y/Male
 OP Visit No : FRAJOPV119001
 Reported on : 09-03-2024 15:17
 Specimen : Urine
 Pres Doctor: :

DEPARTMENT OF LABORATORY MEDICINE

URINE ROUTINE EXAMINATION

URINE EXAMINATION TEST REPORT

Test Name	Observed Value	Unit	Reference Range
Urine R/M Examination			
Quantity	30	ml.	
Colour	Pale Yellow		Pale Yellow
Transparency	Clear		Clear
Urine Specific Gravity	1.020		1.005 - 1.030
Dipstick pH	6.0		5.5 - 7.5
Chemical Examination			
Protein	Nil		Nil
Dipstick/Heat & acetic acid			
Sugar	Nil		Nil
Dipstick/Benedicts reagent			
Microscopic Examination			
Pus Cells	0-1	/HPF	1-2
RBC'S	Nil	/HPF	Nil
Casts	Nil	/HPF	Nil
Crystals	Nil		Nil
Epithelial Cells	Occasional	/HPF	1-2
Bacteria	Nil	/HPF	Nil

End of the report

Results are to be correlated clinically

Lab Technician / Technologist
 Dr_Prashant

Dr. Prashant Purwar
 MBBS, DCP
 Consultant Pathologist

• CLINICAL CORRELATION IS ESSENTIAL FOR FINAL DIAGNOSIS. • IF THE TESTS RESULTS ARE UNEXPECTED PLEASE CONTACT THE LABORATORY.
 • ALL THE CONGENITAL ANAMOLIES IN THE FETUS MAY NOT BE DIAGNOSED IN ULTRASONOGRAPHY. • THIS REPORT IS NOT VALID FOR MEDICOLEGAL PURPOSE.

Licensee : Bharti Medicare Pvt. Ltd. The Apollo Clinic, C-70, Major Sudesh Kumar Marg, Opp. Madhav Park, Near Main Market, Rajouri Garden, New Delhi-110 027
 Phone : (011) 2591 8222 / 8333 / 8444, 9811061009, E-mail : rajourigarden@theapolloclicin.com, Website : www.apolloclicinrajourigarden.com

MSME UAM NO. : DL11E0021531