



Where Healing & Care Comes Naturally

APEX SUPERSPECIALITY HOSPITALS

A Superspeciality Hospital



CASHLESS FACILITY

L. T. Road, Besides Punjab & Sind Bank, Babhai Naka,
Borivali (W), Mumbai 400091.
email: info@apexhospitals.in | www.apexgroupofhospitals.com

visit website
googlemap



Tele.: 022 - 2898 6677 / 46 / 47 / 48

INTERVENTIONAL CARDIOLOGIST

Dr. Hemant Khemani
Mon to Fri: 10:00 am to 11:00 am
Dr. Rajiv Sharma
Mon to Fri: on appointment

CARDIAC SURGEON

Dr. Shridhar Padagati
Mon to Sat: 08:00 pm to 09:00 pm
Dr. Sagar Kedare
Mon to Sat: 08:00 pm to 09:00 pm

GENERAL PHYSICIAN

Dr. Chirag Shah
Mon to Sat: 11:30 am to 01:00 pm
Dr. Shreya Mehta
Mon to Sat: 01:00 pm to 03:00 pm
Dr. Priyank Jain
Mon to Sat: 01:00 pm to 03:00 pm

CHEST PHYSICIAN

Dr. Parthiv Shah
Wed & Sat: 09:00 am to 10:30 am
Dr. Kinjal Modi
Mon & Thurs: 01:00 pm to 03:00 pm

REPLACEMENT SURGEON AND SPORT INJURIES

Dr. Amit Munde
Mon to Sun: 05:00 pm to 07:00 pm
Dr. Vividh Makwana
Mon to Sat: 11:00 am to 12:00 pm
Dr. Bhavin Doshi
Mon to Sat: 09:00 pm to 10:00 pm
Dr. Arpit Dave
Mon to Sat: 05:00 pm to 07:00 pm
Dr. Deepak Bhaskar
Mon to Sat: on appointment
Dr. Raunak Shah
Mon to Sat: on appointment
Dr. Sandip Vyas
Mon to Sat: 05:30 pm to 07:30 pm

MEDICAL GASTROENTEROLOGIST, HEPATOLOGIST, ENDOSCOPIST

Dr. Darshil Shah
Mon to Fri: 09:00 am to 10:00 am
06:00 pm to 07:00 pm
Dr. Siddhesh Rane
Mon to Sat: on appointment

LAPROSCOPIC SURGEON

Dr. Aditi Agarwal
Mon to Sat: 05:00 pm to 07:00 pm
Dr. Amol Patil
Mon to Sat: 05:00 pm to 07:00 pm
Dr. Geeta Ghag
Mon to Sat: 06:00 pm to 07:00 pm

DIABETIC FOOT SURGEON

Dr. Shrikant Bhojraj
Mon to Sat: 02:00 pm to 04:00 pm

LAPROSCOPIC GYNAECOLOGIST

Dr. Hemashri Pate
Mon to Sat: 05:00 pm to 07:00 pm
Dr. Rashmi Padwalkar
Mon, Wed: on appointment

NEPHROLOGIST

Dr. Amit Jain
Mon to Sat: 10:00 am to 11:00 am
Dr. Ankit Mody
Mon, Wed & Fri: 05:00 pm to 07:00 pm
Dr. Umesh Khanna
Mon to Sat: 08:00 pm to 09:00 pm
Dr. Akash Shingada
Mon to Sat: 08:00 pm to 09:00 pm
Dr. Paras Deshiya
Mon to Sat: on appointment

URO SURGEON

Dr. Saket Sathe
Mon to Sat: on appointment
Dr. Rushabh Daga
Mon to Sat: on appointment
Dr. Aniket Shirke
Mon to Sat: on appointment

NEUROLOGIST

Dr. Mehoob Basale
Saturday: 02:00 pm to 04:00 pm
Mon to Fri: on appointment
Dr. Gaurav Kusundara
Mon to Wed: 08:30 am to 09:30 pm

Sandhya soni 354 r/f

40-

No any active complain

No fever, cold, cough

Kluo - MAD

Sx - MAD

Lmp - 25/1/24, regular

OLE

G.C Mod / AFcb

PK - 76/m

SPO₂ - 98%

Temp - AFcb

BP - 90/60 mmHg

SLE

(+) - S₁₂

(+) - Conscious oriented

R) - AEBE e

PIA - SOFT INT

ENT Examination

E - No any deformity

Noted

N - No deviation

symmetrical

No discharge

T - No any APThy

Ulcer

No any deformity

Ophulmo -

blurring far vision

NEUROSURGEON

Dr. Darpan Thakare
Tues & Thurs: 03:00 pm to 04:00 pm
Dr. Sameer Parikh
Tues & Thurs: 03:00 pm to 04:00 pm
Dr. Vivek Patel
Mon, Wed & Fri: 07:00 pm to 08:00 pm

HAEMATOLOGIST

Dr. Shraddha Thakkar
Tue, Wed & Fri: 03:00 pm to 04:00 pm

MEDICAL ONCOLOGIST

Dr. Ashish Joshi
Thurs: 09:00 am to 10:00 am
Dr. Pradip Kendre
Tues: 09:00 am to 10:00 am

ONCOSURGEON

Dr. Praveen Kammar
Tues & Thru: 04:00 pm to 06:00 pm
Dr. Yogen Chheda
Mon, Wed & Sat: 05:00 pm to 07:00 pm

OPHTHALMOLOGIST

Dr. Anurag Agarwal
Mon to Sat: 09:00 am to 10:00 am
Dr. Kishor Khade
Mon to Sat: on appointment
Dr. Prasan Mahajan
Mon to Sat: on appointment

PAEDIATRICIAN

Dr. Sunila Nagvekar
Fri: 02:00 pm to 03:00 pm

PAEDIATRIC SURGEON

Dr. Yogendra Sanghavi
Mon to Sat: 11:00 am to 12:00 pm

INTERVENTIONAL VASCULAR SURGEON

Dr. Simit Vora
Tues, Thurs & Sat: 06:00 pm to 08:00 pm
Dr. Virendra Yadav
Mon to Sat: 09:00 pm to 10:00 pm
Dr. Maunil Bhuta
Wed to Fri: 05:00 pm to 07:00 pm
Dr. Kunal Arora
Mon, Wed & Fri: 07:00 pm to 08:00 pm

ENT SPECIALIST

Dr. Sneha Mahajan
Mon to Fri: on appointment
Dr. Rachana Mehta Shroff
Mon to Sat 03:00 pm to 04:00 pm (on appointment)
Dr. Sonal Devangan
Mon to Fri: on appointment

PSYCHIATRIST

Dr. Pratik Surandash
Mon to Sat: 06:00 pm to 07:00 pm
Dr. Payal Sharma Kamat
Tue, Thru & Fri: 09:00 am to 11:00 am

CLINICAL PSYCHOLOGIST

Hemangi Mhapolkar
Sun: 01:00 pm to 04:00 pm

COSMETOLOGIST

Dr. Vikas Verma
Mon to Sat: 06:00 pm to 08:00 pm
Dr. Leena Jain
Tues: 06:00 pm to 08:00 pm
Dr. Sushil Nehete
Wed: 06:00 pm to 08:00 pm
Dr. Pratap Nadar
Thurs: 06:00 pm to 08:00 pm

ANETHESIST

Dr. Sagar Yesale
Mon to Sat: 08:00 am to 04:00 pm

RADIOLOGIST

Dr. Soumii Pandya
Mon to Sat: 06:00 pm to 08:00 pm
Dr. Forum Kothari
Mon to Sat: 06:00 pm to 08:00 pm
Dr. Deep Vora
Mon to Sat: 09:00 pm to 09:30 pm

DIETICIAN

Ms. Sakshi Gupta
Mon to Sat: 08:00 am to 04:00 pm

PHYSIOTHERAPIST

Dr. Manal Alvi
Mon to Sat: 09:00 am to 04:00 pm

(14)



Where Healing & Care Comes Naturally

APEX SUPERSPECIALITY HOSPITALS DIAGNOSTICS



CASHLESS
FACILITY

L. T. Road, Besides Punjab & Sind Bank, Babhai Naka,
Borivali (W), Mumbai 400091.
email: info@apexhospitals.in | www.apexgroupofhospitals.com

visit website
googlemap



Tele.:
022 - 2898 6677 / 46 / 47 / 48

Patient	: Sandhya Soni	UHID	: ASH232404256
Age/Sex	: 35/Female	ID	: OP232405015
Consultant Dr	: PAL DINESH KUMAR	Registered On	: 19-Feb-2024
Referring Dr	: MEDIWHEEL	Reported On	: 19-Feb-2024
Collection Centre	: Apex Hospital		

COMPLETE BLOOD COUNT

Test	Result	Normal Value
HAEMOGLOBIN	L <u>12.5 Gm%</u>	13.5-18.0 Gm%
RBC Count	4.59 Millions/cumm	4.0-6.0 Millions/cumm
PCV	37.2 %	37-47 %
MCV	81.05 Fl	78-100 Fl
MCH	27.23 Pg	27-31 Pg
MCHC	33.60 %	32-35 %
RDW	13.1 %	11-15 %
Total WBC Count	6800 /C.MM	4000-11000 /C.MM
Differential Count		
Neutrophils	63 %	40-75 %
Eosinophils	02 %	01-06 %
Basophils	00 %	00-01 %
Lymphocytes	32 %	20-45 %
Monocytes	03 %	01-10 %
BANDCELLS	00 %	00-03 %
Abnormalities Of WBC	NORMAL	
Abnormalities Of RBC	NORMOCYTIC NORMOCHROMIC	
PLATELET COUNT	247 X 10 ³ /cumm	150-450 X 10 ³ /cumm
PLATELET ON SMEAR	ADEQUATE ON SMEAR	
MPV	10.6 Fl	7.0-11.0 Fl

Remarks : *

Note:- The test result are subject to variations due to technical limitations hence co-relation with clinical findings & other investigations should be done.

Run By
Lab Technician

Checked By
Biochemist

Pathologist
DR.GUJAR NEERAJ VILAS
MD PATHOLOGY



APEX SUPERSPECIALITY HOSPITALS DIAGNOSTICS



CASHLESS
FACILITY

L. T. Road, Besides Punjab & Sind Bank, Babhai Naka,
Borivali (W), Mumbai 400091.
email: info@apexhospitals.in | www.apexgroupofhospitals.com

visit website
googlemap



Tele.:
022 - 2898 6677 / 46 / 47 / 48

Patient	: Sandhya Soni	UHID	: ASH232404256
Age/Sex	: 35/Female	ID	: OP232405015
Consultant Dr	: PAL DINESH KUMAR	Registered On	: 19-Feb-2024
Referring Dr	: MEDIWHEEL	Reported On	: 19-Feb-2024
Collection Centre	: Apex Hospital		

HEMATOLOGY

Test	Result	Normal Value
SR	H <u>38 mm/hr</u>	0 - 10 mm/hr

Remarks : *

Note:- The test result are subject to variations due to technical limitations hence co-relation with clinical findings & other investigations should be done.

Run By
Lab Technician

Checked By
Biochemist


Pathologist
DR.GUJAR NEERAJ VILAS
MD PATHOLOGY



APEX SUPERSPECIALITY HOSPITALS DIAGNOSTICS



CASHLESS
FACILITY

L. T. Road, Besides Punjab & Sind Bank, Babhai Naka,
Borivali (W), Mumbai 400091.
email: info@apexhospitals.in | www.apexgroupofhospitals.com



Tele.:
022 - 2898 6677 / 46 / 47 / 48

Patient	: Sandhya Soni	UHID	: ASH232404256
Age/Sex	: 35/Female	ID	: OP232405015
Consultant Dr	: PAL DINESH KUMAR	Registered On	: 19-Feb-2024
Referring Dr	: MEDIWHEEL	Reported On	: 19-Feb-2024
Collection Centre	: Apex Hospital		

HEMATOLOGY


Test	Result	Normal Value
LOOD GROUP	"A"	
Rh FACTOR	POSITIVE	

Remarks : *

Note:- The test result are subject to variations due to technical limitations hence co-relation with clinical findings & other investigations should be done.

Run By
Lab Technician

Checked By
Biochemist


Pathologist
DR.GUJAR NEERAJ VILAS
MD PATHOLOGY



Where Healing & Care Comes Naturally

APEX SUPERSPECIALITY HOSPITALS DIAGNOSTICS



CASHLESS
FACILITY

L. T. Road, Besides Punjab & Sind Bank, Babhai Naka,
Borivali (W), Mumbai 400091.
email: info@apexhospitals.in | www.apexgroupofhospitals.com

visit website
googlemap



Tele.:
022 - 2898 6677 / 46 / 47 / 48

Patient	: Sandhya Soni	UHID	: ASH232404256
Age/Sex	: 35/Female	ID	: OP232405058
Consultant Dr	: PAL DINESH KUMAR	Registered On	: 20-Feb-2024
Referring Dr	: MEDIWHEEL	Reported On	: 20-Feb-2024
Collection Centre	: Apex Hospital		

RENAL FUNCTION TEST

Test	Result	Normal Value
SERUM CREATININE	0.84 Mg/dl	0.6-1.6 Mg/dl
URIC ACID	4.26 Mg/dl	2.5-7.7 Mg/dl
BLOOD UREA NITROGEN / BUN	11.5 Mg/dl	0-23 Mg/dl

Remarks : *

Note:- The test result are subject to variations due to technical limitations hence co-relation with clinical findings & other investigations should be done.

Run By
Lab Technician

Checked By
Biochemist


Pathologist
DR.GUJAR NEERAJ VILAS
MD PATHOLOGY



APEX SUPERSPECIALITY HOSPITALS DIAGNOSTICS



CASHLESS
FACILITY

L. T. Road, Besides Punjab & Sind Bank, Babhai Naka,
Borivali (W), Mumbai 400091.
email: info@apexhospitals.in | www.apexgroupofhospitals.com

visit website
googlemap



Tele.:
022 - 2898 6677 / 46 / 47 / 48

Patient	: Sandhya Soni	UHID	: ASH232404256
Age/Sex	: 35/Female	ID	: OP232405015
Consultant Dr	: PAL DINESH KUMAR	Registered On	: 19-Feb-2024
Referring Dr	: MEDIWHEEL	Reported On	: 19-Feb-2024
Collection Centre	: Apex Hospital		

FASTING BLOOD SUGAR

Test	Result	Normal Value
BS	80.1 Mg/dl	70-110 Mg/dl
URINE SUGAR	ABSENT	
URINE KETONES	ABSENT	

Remarks : *

Note:- The test result are subject to variations due to technical limitations hence co-relation with clinical findings & other investigations should be done.

Run By
Lab Technician

Checked By
Biochemist


Pathologist
DR.GUJAR NEERAJ VILAS
MD PATHOLOGY



APEX SUPERSPECIALITY HOSPITALS DIAGNOSTICS



CASHLESS
FACILITY

L. T. Road, Besides Punjab & Sind Bank, Babhai Naka,
Borivali (W), Mumbai 400091.
email: info@apexhospitals.in | www.apexgroupofhospitals.com



visit website
googlemap

Tele.:
022 - 2898 6677 / 46 / 47 / 4

Patient	: Sandhya Soni	UHID	: ASH232404256
Age/Sex	: 35/Female	ID	: OP232405015
Consultant Dr	: PAL DINESH KUMAR	Registered On	: 19-Feb-2024
Referring Dr	: MEDIWHEEL	Reported On	: 19-Feb-2024
Collection Centre	: Apex Hospital		

POST LUNCH BLOOD SUGAR

Test	Result	Normal Value
GLUCOSE (2 HOUR AFTER FOOD)	103.8 Mg/dl	70-140 Mg/dl
URINE SUGAR (PP)	SNR	-
URINE KETONE (PP)	SNR	

Remarks : *

Note:- The test result are subject to variations due to technical limitations hence co-relation with clinical findings & other investigations should be done.

Run By
Lab Technician

Checked By
Biochemist


Pathologist
DR.GUJAR NEERAJ VILAS
MD PATHOLOGY



APEX SUPERSPECIALITY HOSPITALS DIAGNOSTICS



L. T. Road, Besides Punjab & Sind Bank, Babhai Naka,
Borivali (W), Mumbai 400091.
email: info@apexhospitals.in | www.apexgroupofhospitals.com



Tele.:
022 - 2898 6677 / 46 / 47 / 48

Patient	: Sandhya Soni	UHID	: ASH232404256
Age/Sex	: 35/Female	ID	: OP232405015
Consultant Dr	: PAL DINESH KUMAR	Registered On	: 19-Feb-2024
Referring Dr	: MEDIWHEEL	Reported On	: 19-Feb-2024
Collection Centre	: Apex Hospital		

LIPID PROFILE

Test	Result	Normal Value
TOTAL CHOLESTEROL	L 145.7 Mg%	150-250 Mg%
TRIGLYCERIDES	63.05 Mg%	35-160 Mg%
HDL CHOLESTEROL	49 Mg%	30-70 Mg%
VLDL CHOLESTEROL	12.61	7-35
LDL CHOLESTEROL	L 84.09 Mg%	108-145 Mg%
TC/HDL CHOL RATIO	L 2.97	3.5-5.0
LDL/HDL RATIO	1.72	1.1-3.9

Remarks : *

Note:- The test result are subject to variations due to technical limitations hence co-relation with clinical findings & other investigations should be done.

Run By
Lab Technician

Checked By
Biochemist


Pathologist
DR.GUJAR NEERAJ VILAS
MD PATHOLOGY



APEX SUPERSPECIALITY HOSPITALS DIAGNOSTICS



CASHLESS
FACILITY

L. T. Road, Besides Punjab & Sind Bank, Babhai Naka,
Borivali (W), Mumbai 400091.
email: info@apexhospitals.in | www.apexgroupofhospitals.com



Tele.:
022 - 2898 6677 / 46 / 47 / 48

Patient	: Sandhya Soni	UHID	: ASH232404256
Age/Sex	: 35/Female	ID	: OP232405058
Consultant Dr	: PAL DINESH KUMAR	Registered On	: 20-Feb-2024
Referring Dr	: MEDIWHEEL	Reported On	: 20-Feb-2024
Collection Centre	: Apex Hospital		

URINE ROUTINE

Test	Result	Normal Value
PHYSICAL EXAMINATION		
QUANTITY	30 MI	MI
COLOUR	PALE YELLOW	
APPEARANCE	SLIDLY HAZY	
DEPOSIT	PRESENT	
REACTION [PH]	ACIDIC	
SPECIFIC GRAVITY	1.005	
CHEMICAL EXAMINATION		
URINE ALBUMIN	TRACE	
SUGAR	ABSENT	
KETONE BODIES	ABSENT	
OCCULT BLOOD	ABSENT	
BILE PIGMENT	ABSENT	
BILE SALT	ABSENT	
MICROSCOPIC EXAMINATION OF CENTRE		
RED BLOOD CELLS	ABSENT /hpf	/hpf
PUS CELLS	18-20 /hpf	/hpf
EPITHELIAL CELLS	20-25 /hpf	/hpf
CASTS	ABSENT	
CRYSTALS	ABSENT	
SPERMATOOZA	ABSENT	
TRICHOMONAS VAGINALIS	ABSENT	
YEAST CELLS	ABSENT	
AMORPHOS DEPOSITS	ABSENT	
BACTERIA	PRESENT SEEN	

Remarks : *

Note:- The test result are subject to variations due to technical limitations hence co-relation with clinical findings & other investigations should be done.

Run By
Lab Technician

Checked By
Biochemist


Pathologist
 DR. GUJAR NEERAJ VILAS
 MD PATHOLOGY



APEX SUPERSPECIALITY HOSPITALS DIAGNOSTICS



CASHLESS
FACILITY

L. T. Road, Besides Punjab & Sind Bank, Babhai Naka,
Borivali (W), Mumbai 400091.
email: info@apexhospitals.in | www.apexgroupofhospitals.com



Tele.:
022 - 2898 6677 / 46 / 47 / 48

Patient	: Sandhya Soni	UHID	: ASH232404256
Age/Sex	: 35/Female	ID	: OP232405015
Consultant Dr	: PAL DINESH KUMAR	Registered On	: 19-Feb-2024
Referring Dr	: MEDIWHEEL	Reported On	: 19-Feb-2024
Collection Centre	: Apex Hospital		

LIVER FUNCTION TEST

Test	Result	Normal Value
TOTAL BILIRUBIN	0.82 Mg/dl	0.1-1.2 Mg/dl
DIRECT BILIRUBIN	0.23 Mg/dl	0.0-0.3 Mg/dl
INDIRECT BILIRUBIN	0.59 Mg/dl	0.1-1.0 Mg/dl
SGOT	19.20 Iu/l	5-40 Iu/l
SGPT	31.41 Iu/l	5-40 Iu/l
SERUM ALKALINE PHOSPHATES	47.60 U/l	25-147 U/l
SERUM PROTEINS TOTAL	6.75 Gm%	6.0-8.2 Gm%
SERUM ALBUMIN	3.97 Gm%	3.0-5.0 Gm%
SERUM GLOBULIN	2.78 Gm%	1.9-3.5 Gm%
ALBUMIN : GLOBULIN RATIO	1.43 Mg/dl	0.9-2.0 Mg/dl
GAMMA GT	13.20 Iu/l	5-45 Iu/l

Remarks : *

Note:- The test result are subject to variations due to technical limitations hence co-relation with clinical findings & other investigations should be done.

Run By
Lab Technician

Checked By
Biochemist


Pathologist
DR.GUJAR NEERAJ VILAS
MD PATHOLOGY

Patient Id : PVD04223-24/67102 Sample ID : 24025222
 Patient : MISS SANDHYA SONI Reg. Date : 19/02/2024
 Age/sex : 35 Yrs/ Female Report Date : 19/02/2024
 Center : APEX SUPERSPECIALITY HOSPITALS Case No. :
 Ref. By : Self



HBA1C-GLYCOSYLATED HAEMOGLOBIN

Test Description	Result	Unit	Biological Reference Range
HbA1c- (EDTA WB)	6.1	%	< 5.6 Non-diabetic 5.7-6.4 Pre-diabetic > 6.5 Diabetic
Estimated Average Glucose (eAG)	128.37	mg/dL	
Method : HPLC-Biorad D10-USA			


INTERPRETATION

1. HbA1c is used for monitoring diabetic control. It reflects the estimated average glucose (eAG).
2. HbA1c has been endorsed by clinical groups & ADA (American Diabetes Association) guidelines 2017, for diagnosis of diabetes using a cut-off point of 6.5%.
3. Trends in HbA1c are a better indicator of diabetic control than a solitary test.
4. Low glycated haemoglobin (below 4%) in a non-diabetic individual are often associated with systemic inflammatory diseases, chronic anaemia (especially severe iron deficiency & haemolytic), chronic renal failure and liver diseases. Clinical correlation suggested.
5. To estimate the eAG from the HbA1C value, the following equation is used: $eAG(mg/dl) = 28.7 \times A1c - 46.7$
6. Interference of Haemoglobinopathies in HbA1c estimation.
 - A. For HbF > 25%, an alternate platform (Fructosamine) is recommended for testing of HbA1c.
 - B. Homozygous hemoglobinopathy is detected, fructosamine is recommended for monitoring diabetic status
 - C. Heterozygous state detected (D10/ Tosho G8 is corrected for HbS and HbC trait).
7. In known diabetic patients, following values can be considered as a tool for monitoring the glycemic control.
 - Excellent Control - 6 to 7 %,
 - Fair to Good Control - 7 to 8 %,
 - Unsatisfactory Control - 8 to 10 %
 - and Poor Control - More than 10 %.

Note : Haemoglobin electrophoresis (HPLC method) is recommended for detecting hemoglobinopathy

-----End Of Report-----

Term & Conditions* Test processed at Pathvision Central Processing Laboratory- Dahisar west Mumbai-68 Individual laboratory investigations are never conclusive but should be used along with other relevant clinical examinations to achieve final diagnosis. Any discrepancy with clinical condition the referring doctor or patient must report in 24hr of sample collection and get test redone. Partial reproduction of this report is not permitted The test report is not valid for Medico-legal purpose.


DR. SANDEEP B. PORWAL
 MBBS MD (Path) Mumbai
 MMC Reg no 2001031640

Patient Id : **PVD04223-24/67102** Sample ID : 24025222
 Patient : MISS SANDHYA SONI Reg. Date : 19/02/2024
 Age/sex : 35 Yrs/ Female Report Date : 19/02/2024
 Center : APEX SUPERSPECIALITY HOSPITALS Case No. :
 Ref. By : Self



IMMUNOASSAY

Test Description	Result	Unit	Biological Reference Range
TOTAL T3 T4 TSH (TFT)			
T3 (Triiodothyronine)	138.40	ng/dl	83-200 For Pregnant females: First Trim: 104.8 - 229.8 2nd Trim: 128.9 - 262.3 Third trim : 135.4 - 261.7
T4 (Thyroxine)	8.24	ug/dL	5.13 - 14.10 For Pregnant females: First Trim : 7.33 - 14.8 Second Trim : 7.93 - 16.1 Third Trim : 6.95 - 15.7
TSH(Thyroid Stimulating Hormone)	2.91	uIU/ml	0.27 - 4.20

Method : ECLIA

INTERPRETATION

TSH	T3 / FT3	T4 / FT4	Suggested Interpretation for the Thyroid Function Tests Pattern
Within Range	Decreased	Within Range	• Isolated Low T3-often seen in elderly & associated Non-Thyroidal illness. In elderly the drop in T3 level can be upto 25%.
Raised	Within Range	Within Range	• Isolated High TSH especially in the range of 4.7 to 15 mIU/ml is commonly associated with Physiological & Biological TSH Variability. • Subclinical Autoimmune Hypothyroidism • Intermittent T4 therapy for hypothyroidism • Recovery phase after Non-Thyroidal illness"
Raised	Decreased	Decreased	• Chronic Autoimmune Thyroiditis • Post thyroidectomy, Post radioiodine • Hypothyroid phase of transient thyroiditis"
Raised or within Range	Raised	Raised or within Range	• Interfering antibodies to thyroid hormones (anti-TPO antibodies) • Intermittent T4 therapy or T4 overdose • Drug interference- Amiodarone, Heparin, Beta blockers, steroids, anti-epileptics"
Decreased	Raised or within Range	Raised or within Range	• Isolated Low TSH -especially in the range of 0.1 to 0.4 often seen in elderly & associated with Non-Thyroidal illness • Subclinical Hyperthyroidism • Thyroxine ingestion"
Decreased	Decreased	Decreased	• Central Hypothyroidism • Non-Thyroidal illness • Recent treatment for Hyperthyroidism (TSH remains suppressed)"
Decreased	Raised	Raised	• Primary Hyperthyroidism (Graves' disease), Multinodular goitre, Toxic nodule • Transient thyroiditis: Postpartum, Silent (lymphocytic), Postviral (granulomatous, subacute, DeQuervain's), Gestational thyrotoxicosis with hyperemesis gravidarum"
Decreased or within Range	Raised	Within Range	• T3 toxicosis • Non-Thyroidal illness

-----End Of Report-----

Term & Conditions* Test processed at Pathvision Central Processing Laboratory- Dahisar west Mumbai-68 Individual laboratory investigations are never conclusive but should be used along with other relevant clinical examinations to achieve final diagnosis. Any discrepancy with clinical condition the referring doctor or patient must report in 24hr of sample collection and get test redone. Partial reproduction of this report is not permitted The test report is not valid for Medico-legal purpose.



DR. SANDEEP B. PORWAL
MBBS MD (Path) Mumbai
MMC Reg no 2001031640

CENTRAL PROCESSING LABORATORY

Grandeur 208/209/210, S.V. Road, Dahisar (East), Mumbai - 400 068

Tel : 3563 7645 • Mob: 86910 17023 / 81042 45961 • www.pathvisiondiagnostics.com

Patient Id : **PVD04223-24/67102** Sample ID : 24025222
Patient : MISS SANDHYA SONI Reg. Date : 19/02/2024
Age/sex : 35 Yrs/ Female Report Date : 20/02/2024
Center : APEX SUPERSPECIALITY HOSPITALS Case No. :
Ref. By : Self 



CYTOLOGY REPORT - PAP SMEAR


Specimen PAP Smear
Microscopic Description Smears show superficial & intermediate cells Background shows few neutrophils. No evidence of dyskeratosis or malignancy

Impression

Negative for Intraepithelial lesion or malignancy

-----End Of Report-----

Term & Conditions* Test processed at Pathvision Central Processing Laboratory- Dahisar west Mumbai-68 Individual laboratory investigations are never conclusive but should be used along with other relevant clinical examinations to achieve final diagnosis. Any discrepancy with clinical condition the referring doctor or patient must report in 24hr of sample collection and get test redone. Partial reproduction of this report is not permitted The test report is not valid for Medico-legal purpose.


DR. SANDEEP B. PORWAL
MBBS MD (Path) Mumbai
MMC Reg no 2001031640



Where Healing & Care Comes Naturally

APEX SUPERSPECIALITY HOSPITALS DIAGNOSTICS



CASHLESS
FACILITY

L. T. Road, Besides Punjab & Sind Bank, Babhai Naka,
Borivali (W), Mumbai 400091.
email: info@apexhospitals.in | www.apexgroupofhospitals.com

visit website
googlemap



Tele.:
022 - 2898 6677 / 46 / 47 / 4

UHID : ASH232404256 ID : OP232405015 Date : 19-Feb-2024
Patient : Sandhya Soni Age/Sex : 35/Female Referred By : MEDIWHEEL
Company : SELF

DIGITAL X-RAY CHEST <PA> VIEW

Atelectatic band is seen in right mid zone.

Rest of the lung fields on both sides show equal translucency and vasculature.

Both costophrenic angles & cardiophrenic angles are clear.

Both the hila are symmetrical in outline and density

Cardiac shadow is unremarkable.

Bony thorax shows preserved architecture.

Thanks for reference.

DR. PANDYA SAUMIL
MD,D.N.B
RADIOLOGIST

Address 1 : Ground Floor, Gokarna CHS Ltd., R. M. Bhattad Road, Opp. Aditya College & Banquet Hall, Near Kora Kendra Ground II, Kalpana Chawala Chowk, Borivali (W), Mumbai - 400 092. | Mob.: 7777 007526 | Tel.: 022 35129379 / 80 / 81 / 82, 28985560 / 61 / 62 / 63 / 64
Address 2 : Ground Floor, Vidisha Building, Junction of S. V. Road and Natakwala Lane, Shimpoli, Opp. H.D.F.C. Bank, Borivali (W), Mumbai - 400 092. | Mob.: 99879 56586 | Tel.: 022 2898 1242 / 46 / 48 | Email : pulsehitech@gmail.com

Patient Name: Mrs Sandhya Soni **F / 35 Yrs**
Ref. by: Apex Super Speciality Hospital/CGHS **Date:** 19-02-2024

SONOGRAPHY OF ABDOMEN AND PELVIS

TECHNIQUE: Real time, B mode, gray scale sonography of the abdominal and pelvic organs was performed with convex and transvaginal transducers.

Note: Suboptimal scan due to excessive bowel gas.

LIVER: The liver is normal in size {14.2 cm}, shape and has smooth margins. The hepatic parenchyma shows bright echotexture without solid or cystic mass lesion or calcification. No evidence of intrahepatic biliary radical dilatation.

PORTAL VEIN: It is normal in caliber.

GALL BLADDER: The gall bladder is well distended. There is no evidence of calculus, wall thickening or pericholecystic collection.

COMMON BILE DUCT: The visualised common bile duct is normal in caliber. No evidence of calculus is seen in the common bile duct. Terminal common bile duct is obscured due to bowel gas artifacts.

PANCREAS: Visualized part of head of pancreas appear normal, body and tail obscured due to bowel gas.

SPLEEN: The spleen measures 10.2 cm and is normal in size and shape. Its echotexture is homogeneous.

KIDNEYS:

Right kidney	Left kidney
10.7 x 4.0 cm	10.7 x 4.2 cm

The kidneys are normal in size and have smooth renal margins. Cortical echotexture is normal. The central echo complex does not show evidence of hydronephrosis. No evidence of hydroureter or calculi, bilaterally.

URINARY BLADDER: The urinary bladder is well distended. It shows uniformly thin walls and sharp mucosa. No evidence of calculus is seen. No evidence of mass or diverticulum is noted.

Address 1 : Ground Floor, Gokarna CHS Ltd., R. M. Bhattad Road, Opp. Aditya College & Banquet Hall, Near Kora Kendra Ground II, Kalpana Chawala Chowk, Borivali (W), Mumbai - 400 092. | Mob.: 7777 007526 | Tel.: 022 35129379 / 80 / 81 / 82, 28985560 / 61 / 62 / 63 / 64
Address 2 : Ground Floor, Vidisha Building, Junction of S. V. Road and Natakawala Lane, Shimpoli, Opp. H.D.F.C. Bank, Borivali (W), Mumbai - 400 092. | Mob.: 99879 56586 | Tel.: 022 2898 1242 / 46 / 48 | Email : pulsehitech@gmail.com

Patient Name: Mrs Sandhya Soni **F / 35 Yrs**

Ref. by: Apex Super Speciality Hospital/CGHS **Date:** 19-02-2024

PELVIS {Patient is not willing for transvaginal scan}:

The uterus is anteverted. It measures 7.6 x 3.3 x 4.3 cm in the longitudinal, antero-posterior and transverse dimensions, respectively. The uterine margins are smooth and do not reveal any contour abnormalities.

The endometrial echo is in the midline and measures 8.7 mm.

Bilateral ovaries are obscured due to gases.

No adnexal mass is seen.

There is no free fluid in the cul-de-sac. There is no obvious evidence of significant lymphadenopathy.

IMPRESSION:


- Grade I fatty infiltration of liver.

Thanks for the reference.

With regards,

Dr. Alok Singhai
Consultant Radiologist

Dr. Bhavesh Gori
Consultant Radiologist



Dr. Akhil Sardesai
Consultant Radiologist

Address 1 : Ground Floor, Gokarna CHS Ltd., R. M. Bhattad Road, Opp. Aditya College & Banquet Hall, Near Kora Kendra Ground II, Kalpana Chawala Chowk, Borivali (W), Mumbai - 400 092. | Mob.: 7777 007526 | Tel.: 022 35129379 / 80 / 81 / 82, 28985560 / 61 / 62 / 63 / 64
Address 2 : Ground Floor, Vidisha Building, Junction of S. V. Road and Natakawala Lane, Shimpoli, Opp. H.D.F.C. Bank, Borivali (W), Mumbai - 400 092. | Mob.: 99879 56586 | Tel.: 022 2898 1242 / 46 / 48 | Email : pulsehitech@gmail.com

Patient Name:	Mrs Sandhya Soni	F / 35 Yrs
Ref. by:	Apex Super Speciality Hospital	Date: 19.02.2024

SONOMAMMOGRAPHY OF BOTH BREASTS

TECHNIQUE: Real time, B mode, gray scale sonography of both the breasts was performed with linear transducer.

FINDINGS:

The breast parenchyma shows fibro glandular and fatty components.

Nipple and subareolar regions appear normal. No abnormal duct dilatation is seen.

No obvious focal mass is seen in both breasts.

Small subcm sized intramammary lymph nodes with fatty hilum are seen in the far lateral aspect of both breasts.

Retro mammary region appears normal.

Few reactive lymph nodes with intact fatty hilum and normal cortical thickness are seen in the axillae bilaterally.

IMPRESSION:

- Small subcm sized intramammary lymph nodes with fatty hilum in the far lateral aspect of both breasts.
- No other significant abnormality noted in both breasts.
- BIRADS 2.

Thanks for the reference.

With regards,

Dr. Alok Singhai
Consultant Radiologist

Dr. Tilak Dedhia
Consultant Radiologist


Dr. Saumya Sanghavi
Consultant Radiologist

UNI-EM
ELECTRONICS COMPLEX
INDORE

TREADMILL TEST REPORT

SANDHYA SONI
 ID : 22247
 DATE : 07/04/2005
 AGE/SIX : 35 / M
 HT/WT : 154 / 80
 REF.B: : CAMP

PROTOCOL : Bruce
 HISTORY :
 INDICATION :
 MEDICATION :

PHASE	TOTAL TIME	STAGE TIME	SPEED Km/Hr	GRADE %	H. R. bpm	B. P. mmHg	RPP x100	ST LEVEL (MM)			METS
								II	V1	V5	
Stage 1	2:55	2:55	2.7	10	178	120 / 70	213	-0.1	-0.1	2.2	4.67
Stage 2	5:55	2:55	4	12	165	120 / 70	198	0.8	-0.7	1.1	7.04
Stage 3	8:55	2:55	5.4	14	178	120 / 70	213	1.9	-0.7	1.6	9.92
PK-EXERCISE	9:10	0:10	6.7	16	173	120 / 70	207	2.7	-1.1	1.7	10.22
RECOVERY	12:15	2:55			122	130 / 70	158	2.4	-0.3	1.3	

RESULTS

EXERCISE DURATION : 9:10
 MAX HEART RATE : 195 bpm
 MAX BLOOD PRESSURE : 130 / 70 mm Hg
 REASON OF TERMINATION :
 BP RESPONSE : *None*
 ARRHYTHMIA : *None*
 H.R. RESPONSE : *None*
 IMPRESSIONS : *None*

MAX WORK LOAD : 10.22 METS
 MAX % of target heart rate 185 bpm
 105 % of target heart rate 185 bpm

Sum - test Negative for NCD

Technician :

UNI-EM

SANDHYA SONI
 I.D. 22247
 Age 35/M
 Date 07/04/2005

RATE 121bpm
 B.P. 130/70

Bruce
 RECOVERY
 TOTAL TIME 12:10
 PHASE TIME 2:50

ST @ 10mm/mV
 80ms PostJ

LINKED MEDIAN

Mag. X 2

V1



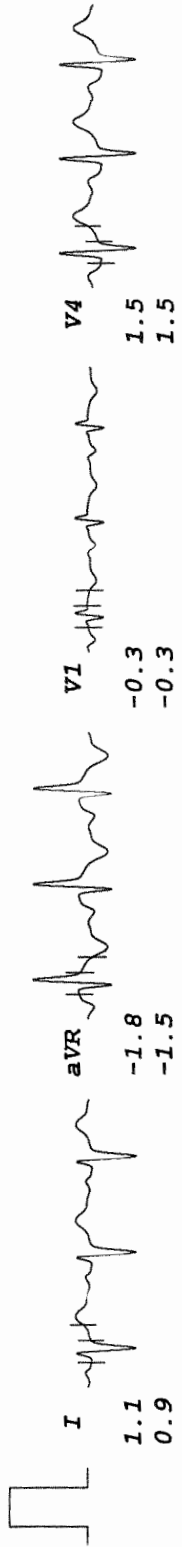

UNI-EM

SANDHYA SONI
 I.D. 22247
 Age 35/M
 Date 07/04/2005

RATE 121bpm
 B.P. 130/70

Bruce
 RECOVERY
 TOTAL TIME 12:10
 PHASE TIME 2:50

ST @ 10mm/mV
 80ms PostJ

LINKED MEDIAN

Mag. X 2

V1



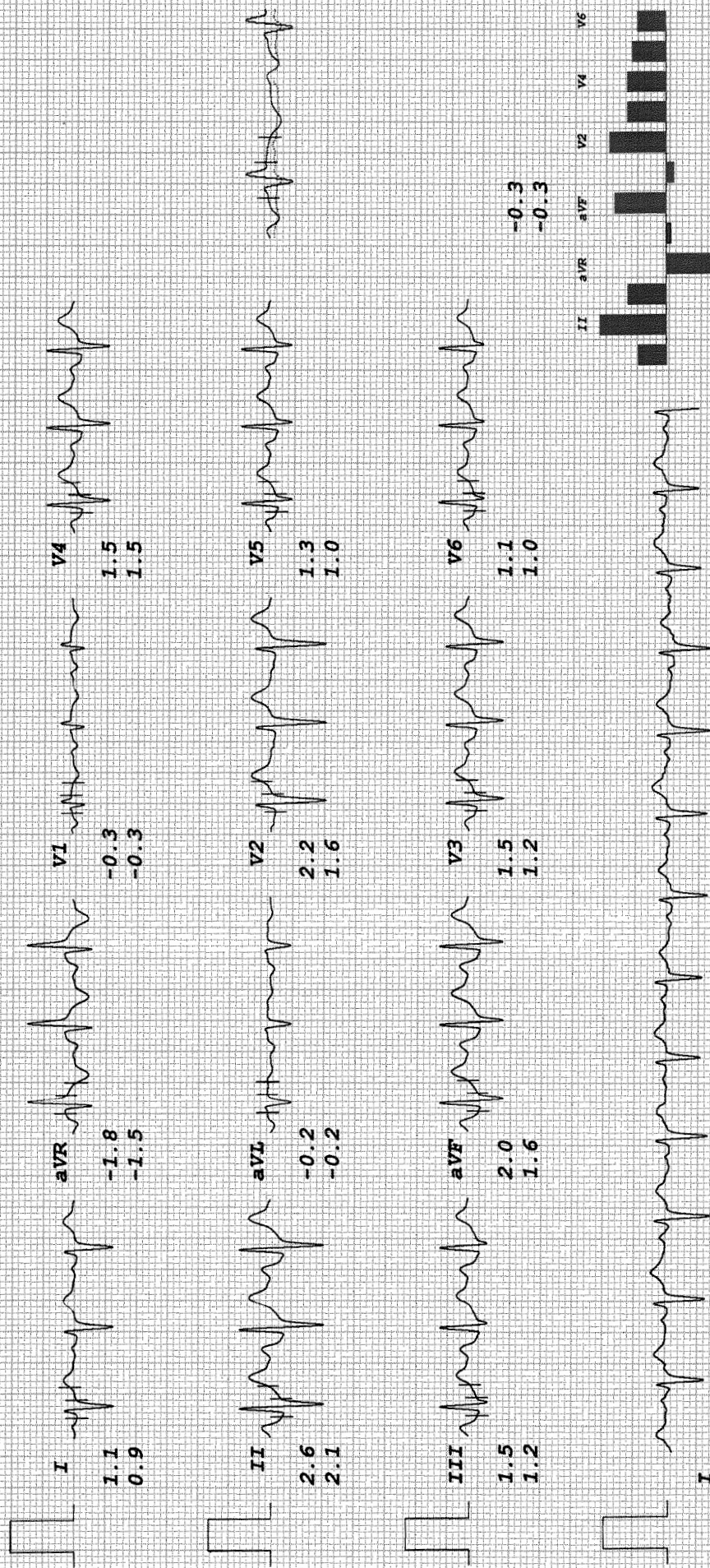

I II III aVR aVL aVF V1 V2 V3 V4 V5 V6

UNI-EM

SANDHYA SONI
 I.D. 22247
 Age 35/M
 Date 07/04/2005

RATE 178bpm
 B.P. 120/70

Bruce
 Stage 1
 TOTAL TIME 2:55
 PHASE TIME 2:55

ST @ 10mm/mv
 80ms PostJ
 Speed 2.7 km/hr
 SLOPE 10 %

LINKED MEDIAN

Mag. X 2

III



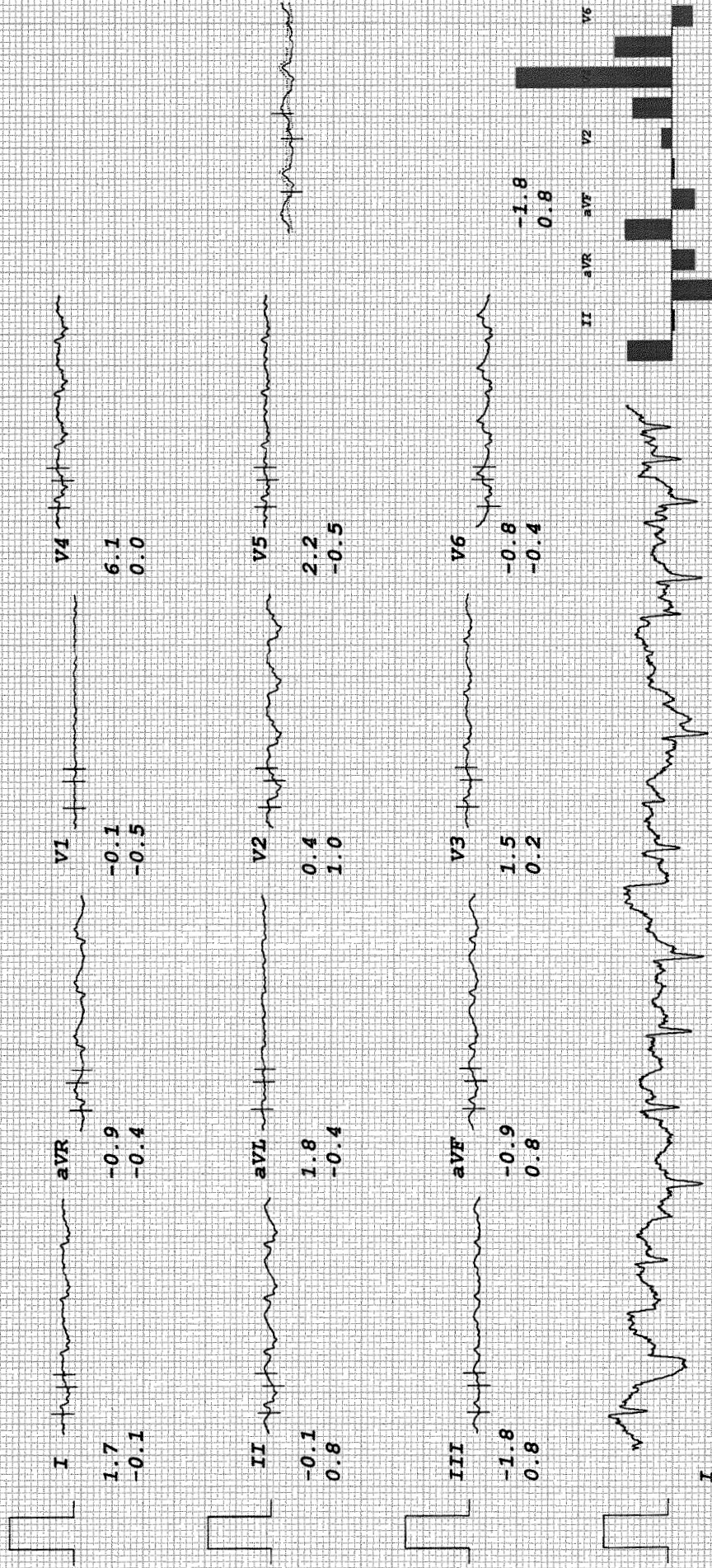

-1.8
0.8



UNI-EM

SANDHYA SONI
 I.D. 22247
 Age 35/M
 Date 07/04/2005

Rate 165bpm
 B.P. 120/70

Bruce
 Stage 2
 TOTAL TIME 5:55
 PHASE TIME 2:55

ST @ 10mm/mV
 80ms PostJ
 Speed 4 km/hr
 SLOPE 12 %

LINKED MEDIAN

Mag. X 2

V1



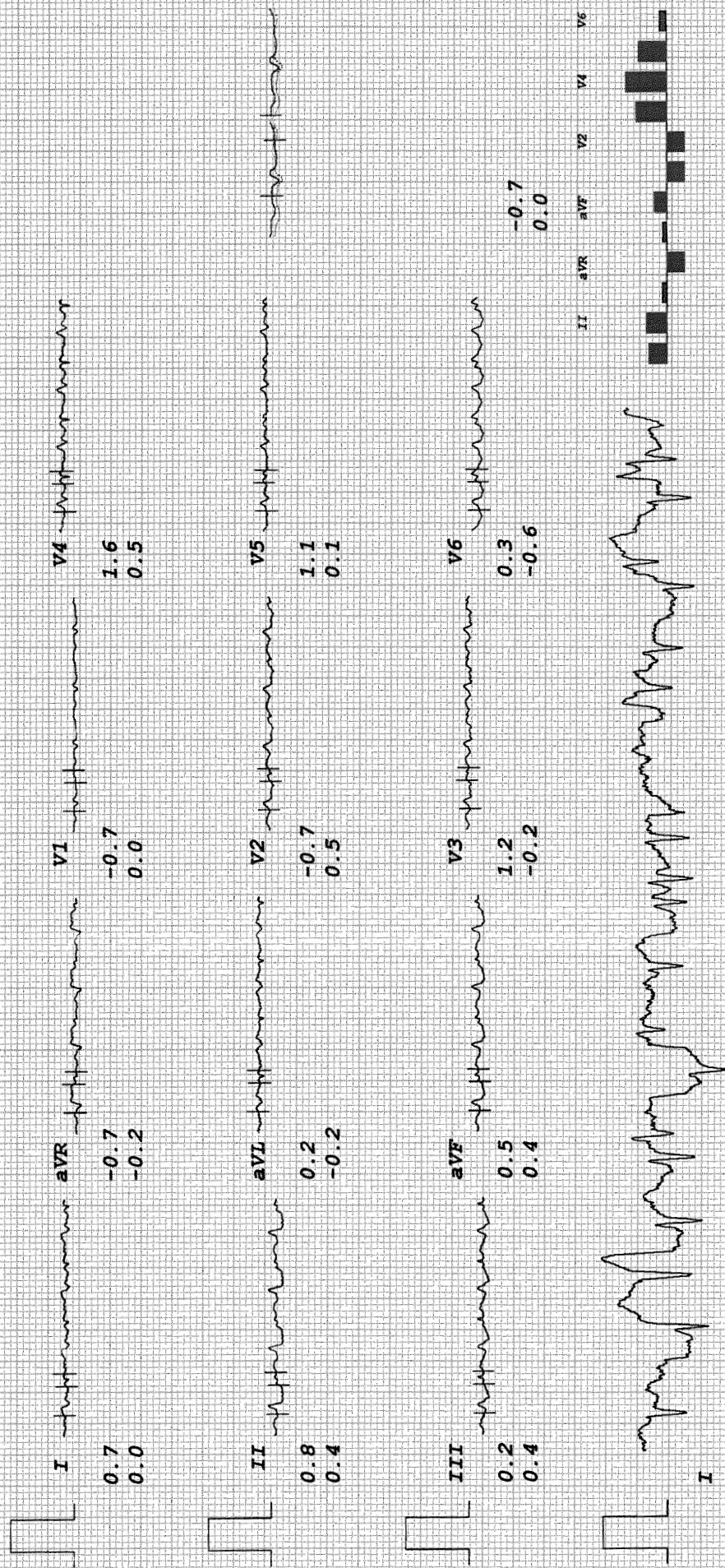

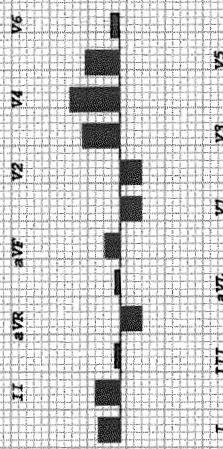

UNI-EM

SANDHYA SONI
 I.D. 22247
 Age 35/M
 Date 07/04/2005

Rate 178bpm
 B.P. 120/70

Bruce
 Stage 3
 TOTAL TIME 8:55
 PHASE TIME 2:55

ST @ 10mm/mV
 80ms PostJ
 Speed 5.4 km/hr
 SLOPE 14 %

LINKED MEDIAN

Mag. X 2

V1



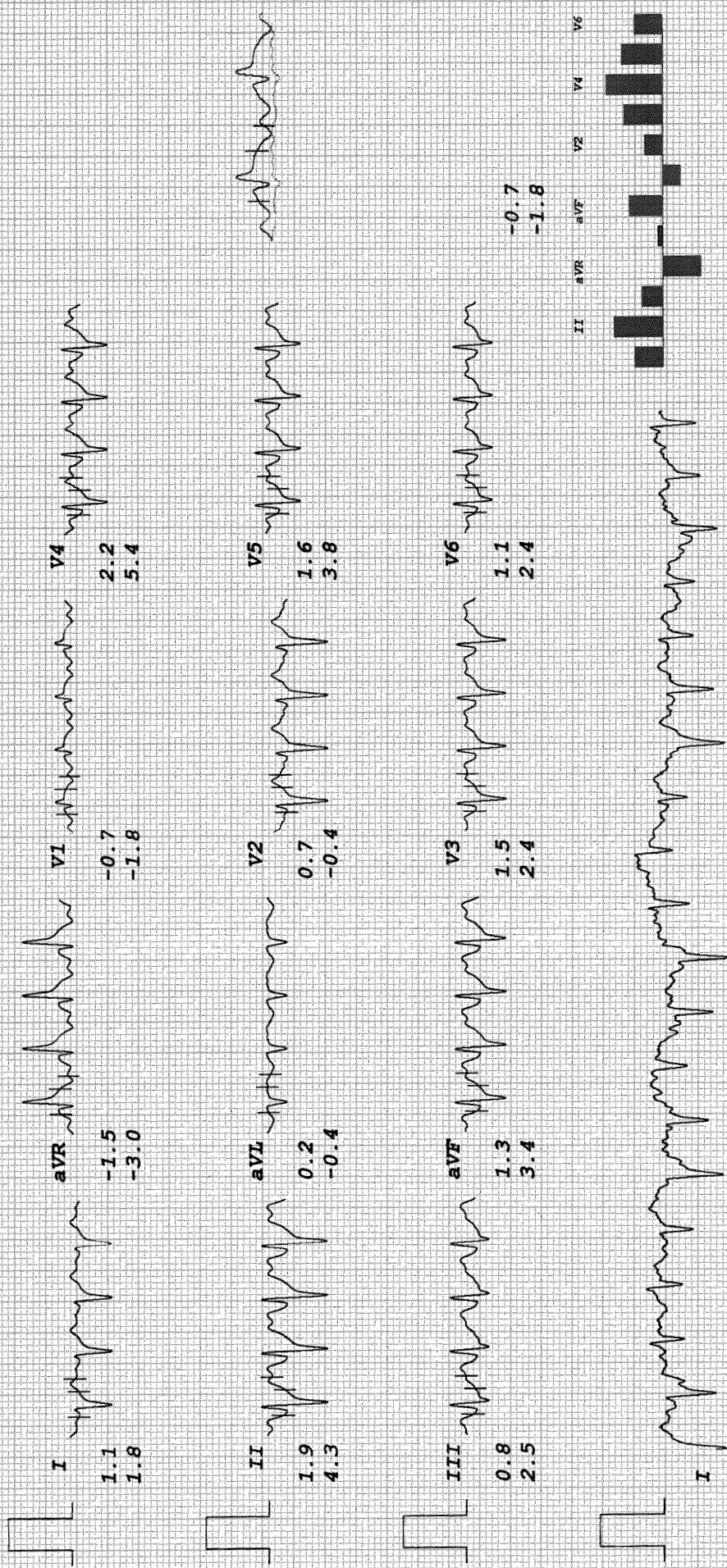

II aVR aVF V2 V4 V6

I III aVL V1 V3 V5

UNI-EM

SANDHYA SONI
 I.D. 22247
 Age 35/M
 Date 07/04/2005

RATE 173bpm
 B.P. 120/70

Bruce
 PK-EXERCISE
 TOTAL TIME 9:10
 PHASE TIME 0:10

ST @ 10mm/mV
 80ms PostJ
 Speed 6.7 km/hr
 SLOPE 16 %

LINKED MEDIAN

Mag. X 2

V1



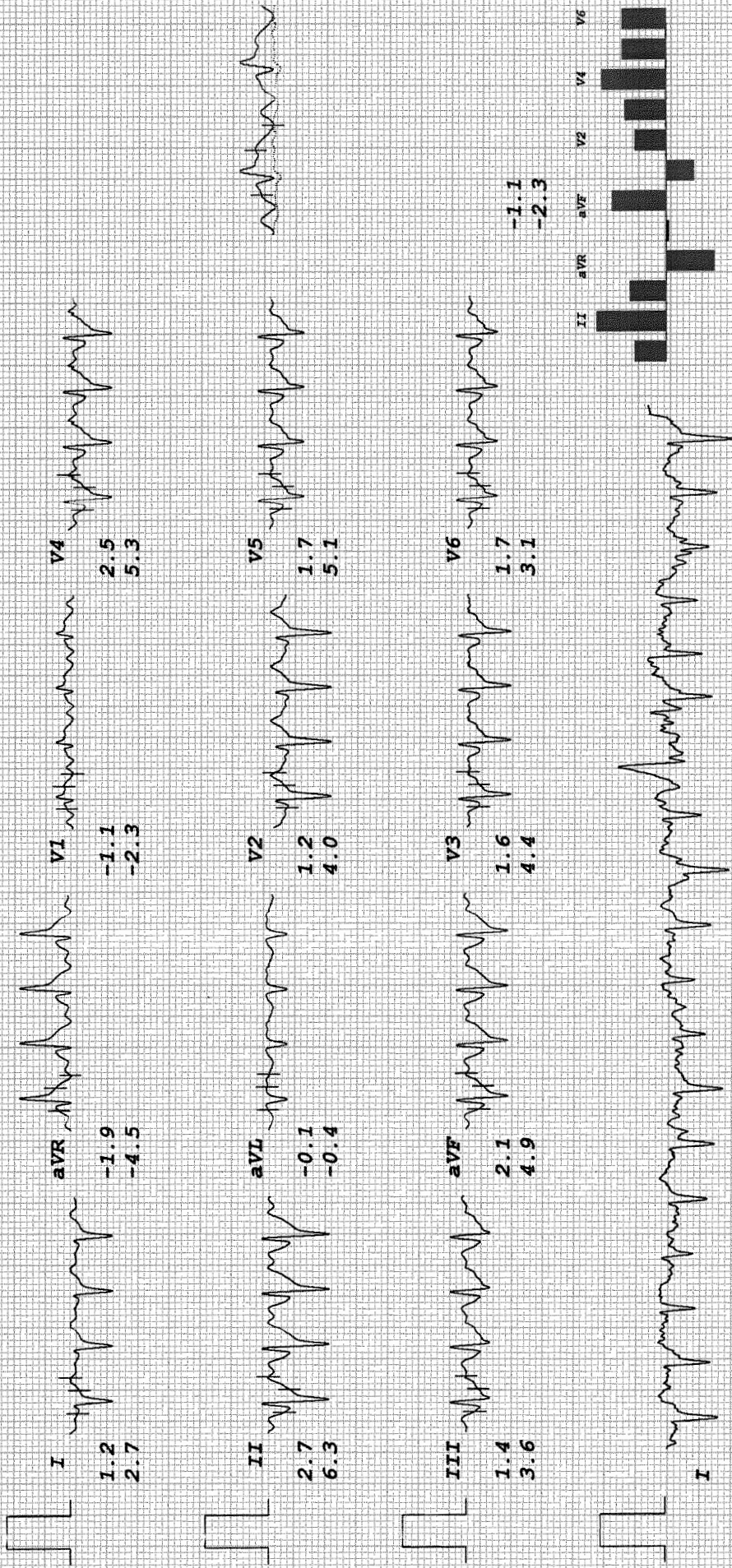

UNI-EM

SANDHYA SONI
I.D. 22247
Age 35/M
Date 07/04/2005

RATE 122bpm
B.P. 130/70

Bruce
RECOVERY
TOTAL TIME 12:15
PHASE TIME 2:55

ST @ 10mm/mV
80ms PostJ

LINKED MEDIAN

Mag. X 2

V1



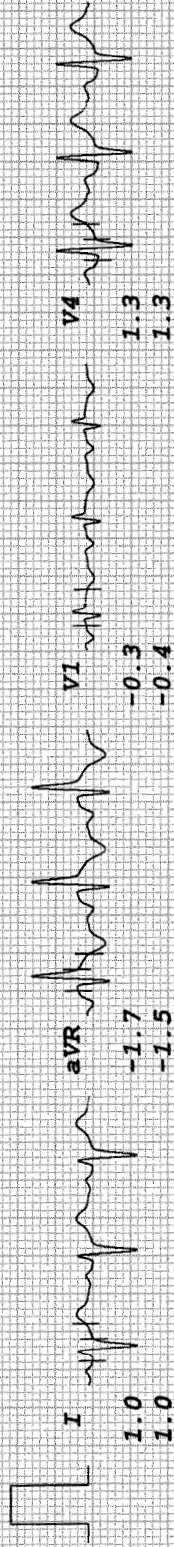

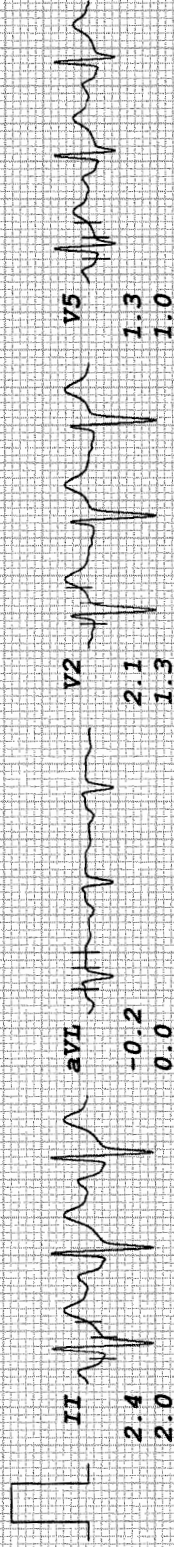

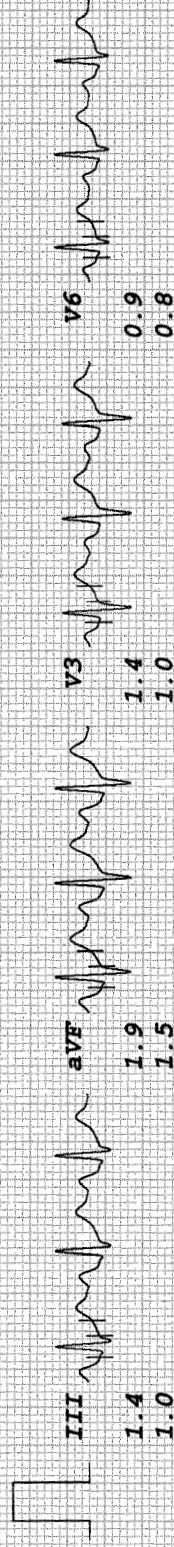

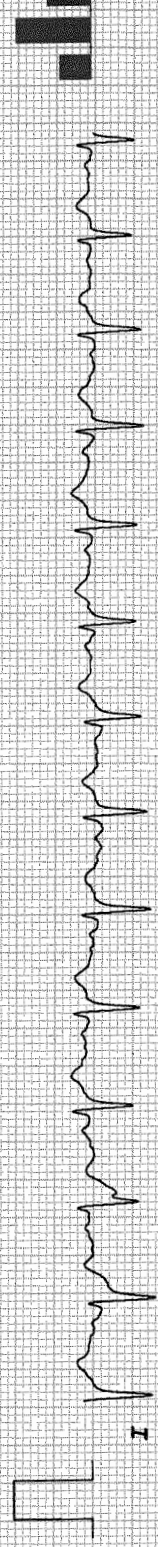

अपेक्स सुपरस्पेशलिटी हॉस्पिटल्स Name Soni Sandhya

Date 14/2/24 Time 9:3

