



CHIEF COMPLAINTS

Package Name: MediWheel Full Body Health Check up-Male Above 40Yrs



SYSTEMIC REVIEW

Cardiovascular system

- Nil Significant

Respiratory system

- Nil Significant

Oral and dental

- Adv: Scaling and polishing. Restoration.

Gastrointestinal system

Appetite - normal; Abdominal pain - no; Dyspepsia - yes; Nature - intermittent; Peptic ulcer - no; Bowel habits - regular; Piles - no

Genitourinary system

- Nil Significant

Central nervous system

Dizziness - no; Concentration - good; Sleep - good

Musculoskeletal system

Spine and joints
Knee (bilateral) - pain

Weight

- stable



Surgical history

Surgical history - Nil

Immunization history

- Precaution Dose



Personal history

Marital status - Married

No. of children - 2
Female - 1
Male - 1
Diet - Non Vegetarian
Alcohol - does not consume alcohol
Smoking - No
Chews tobacco - No
Physical activity - Moderate



Family history

Father - has expired
Aged - 75 yrs
Cause - natural cause
Mother - has expired
Aged - 80 yrs
Cause - natural cause
Brothers - 3
Sisters - 4
Diabetes - mother, sister, brother
Hypertension - sister, brother
Coronary artery disease - none
Cancer - None
CVA - brother

PHYSICAL EXAMINATION



General

Height - 167
Weight - 73
BMI - 26.18
Waist circumference - 94
Hip - 92
Waist/ Hip ratio - 1.02
Pallor - No
Oedema - no
SpO2 - 98% RA



Head and ENT

Nose - Deviation of septum to right
Others - Nose: Bilateral

Package : MediWheel Full Body Health Check up-Male Above 40Yrs

AHC No : APHCAH28260

HIT +, Spur (L) -



Cardiovascular system

Heart rate (Per minute) - 84
Rhythm - Regular
- B.P. Sitting
Systolic(mm of Hg) - 140
Diastolic(mm of Hg) - 80
Heart sounds - S1S2+

Respiratory system

Rate of respiration(per minute) - 20
Breath sounds - Normal vesicular breath sounds



Abdomen

Organomegaly - No
Tenderness - No

Eyes

Eye vision - Normal
Eye vision - BCVA. BE 6/6. N6
Pupil - Normal
Intraocular pressure - 19 mmHg (R), 15 mmHg (L)
Advice for spectacle - Yes

: Mr. PRAKASH CHANDRA SHARMA (53
/M)

UHID : AHLG2.0000026394

Date : 24/09/2024

Package : MediWheel Full Body Health Check up-Male Above 40Yrs

AHC No : APHCAH28260

Executive Summary



1. Overweight (BMI 26.2)
2. Hyperuricemia (7.9 mg/dL)
3. Subclinical Hypothyroid (6.59 uIU/mL)
4. Pre-Diabetic (FBS 149 mg/dL, PPBS 161 mg/dL, HbA1c 6.4%)
5. Hypochromic microcytic Anaemia (Hb 12.9 g/dL)
6. Fatty liver Grade II

Follow-up and Review Plan



Further Investigation
Fibroscan



Scan the QR code
in AskApollo App
to book your
follow-up
appointments and
investigations

Dr. PRABIN KUMAR SAIKIA

AHC Physician / Consultant Internal Medicine

Printed By : HEALTH CHECK REPORT

Dr. Prabin Kumar Saikia
MD (Gen Medicine), FCGP, FICP, PGDHHM
Registration No.-7523, Assam
Consultant Physician, APHC
Apollo Hospitals Guwahati-781005

Note :- The Health Check-up examinations and routine investigations have certain limitations and may not be able to detect all the diseases. Any new or persisting symptoms should be brought to the attention of the Consulting Physician. Additional tests, consultations and follow up may be required in some cases.



Name : Mr. PRAKASH CHANDRA SHARMA Age : 53Yr 7Mth 28Days Gender : Male
 UHID : AHLG2.0000026391 / APHCAH28260 W/BNo/RefNo : AHC
 SIN \ LRN : 125433850 \ 125433851 \ 125433854 \ 125433855 \
 Specimen : Serum
 Ref Doctor : Dr. Prabin Kumar Saikia



Collected on : 24-SEP-2024 09:06:26 AM Received on : 24-SEP-2024 09:58:07 AM Reported on : 24-SEP-2024 11:27:09 AM

MediWheel Full Body Health Check up-Male Above 40Yrs

TEST NAME	RESULT	BIOLOGICAL REFERENCE INTERVALS	UNITS
VLDL CHOLESTEROL - SERUM CALCULATED.	29	Desirable:<30	
AST (SGOT) - SERUM (UV With P5P-IFCC)	21	Healthy Adults:15 - 37	U/L
ALT(SGPT) - SERUM (UV With P5P-IFCC)	35	Healthy Males:-16-63	U/L
PROTEIN, TOTAL - SERUM (Biuret)	7.8	Healthy Adults:6.4-8.3	mg/dl
URIC ACID - SERUM (Modified Uricase)	7.9 *	Healthy Men: 3.5 - 7.2	mg/dL
ALKALINE PHOSPHATASE - SERUM PNPP,AMP Buffer-IFCC	126	Healthy Adults:40-150	U/L
GGTP: GAMMA GLUTAMYL TRANSPEPTIDASE - SERUM (L-gamma-glutamyl-3-carboxy-4-nitranilide)	21	Healthy Men:15 - 85	U/L
BILIRUBIN, TOTAL - SERUM (Modified Doumas Ref. method/Jendrassik & Grof.)	0.9	Healthy Adults:<=1.0	mg/dL
BILIRUBIN CONJUGATED (DIRECT) - SERUM (Jendrassik & Grof)	0.2	Healthy Adults:0.0-0.5	mg/dL
BILIRUBIN UNCONJUGATED-SERUM(Calculated)	0.7	Healthy Adults:0.2-0.7	
CREATININE - SERUM JAFTE METHOD	1.1	Healthy Men: 0.72 - 1.25	mg/dL

CONSULTANTS

Page 1 of 4

DR. T. SARMA, DCP DR. P. GOSWAMI, MD DR. M. SAIKIA, MD(BIOCHEMISTRY) DR. A. VERMA, DCP DR. M. BARMAN, MD
 DR. D.J. LAHON, MD (MICRO) DR. M. SARMA, MD (MICRO) DR. POOJA KESHAN, MD (PATHO) DR. N. MAHANTA, MD (PATHO)

* The results relate to sample tested only. Partial reproduction of reports is prohibited.

Name : Mr. PRAKASH CHANDRA SHARMA Age : 53Yr 7Mth 28Days Gender : Male
UHID : AHLG2.0000026391 / APHCAH28260 W/BNo/RefNo : AHC
SIN \ LRN : 125433850 \ 125433851 \ 125433854 \ 125433855 \
Specimen : Serum
Ref Doctor : Dr. Prabin Kumar Saikia



Collected on : 24-SEP-2024 09:06:26 AM Received on : 24-SEP-2024 09:58:07 AM Reported on : 24-SEP-2024 11:27:09 AM

ALBUMIN - SERUM (Brom Cresol Green)	3.9	Healthy Adults-3.5-5.2	g/dL
GLOBULIN-SERUM(Calculated)	3.9 *	Healthy Adults :1.8 - 3.6	
ALBUMIN:GLOBULIN-SERUM(RATIO)(Calculated)	1 *	0 - 0	
HDL CHOLESTEROL - SERUM / PLASMA (Direct Measurement)	41	Low: <40 High: >=60	mg/dL
TOTAL CHOLESTEROL/HDL CHOLESTEROL RATIO(Calculated)	3.4	Desirable :< 4.5	
LDL CHOLESTEROL - SERUM(DIRECT LDL) (Homogenous Method)	91	Optimal:<100 Near Optimal:100-129 Borderline High:130-159 High:160-189 Very High:>=190	mg/dL
CHOLESTEROL - SERUM (Cholesterol Oxidase)	141	Desirable:<200 Borderline:200 - 240 High Risk:>=240	mg/dL
TRIGLYCERIDES - SERUM (Glycerol Phosphate Oxidase)	145	Normal : <150 Borderline High :150-199 High : 200-499 Very High : >=500	mg/dL

CONSULTANTS

Page 2 of 4

DR. T. SARMA, DCP DR. P. GOSWAMI, MD DR. M. SAIKIA, MD(BIOCHEMISTRY) DR. A. VERMA, DCP DR. M. BARMAN, MD
DR. D.J. LAHON, MD (MICRO) DR. M. SARMA, MD (MICRO) DR. POOJA KESHAN, MD (PATHO) DR. N. MAHANTA, MD (PATHO)

* The results relate to sample tested only. Partial reproduction of reports is prohibited.

Name : Mr. PRAKASH CHANDRA SHARMA Age : 53Yr 7Mth 28Days Gender : Male
UHID : AHLG2.0000026391 / APHCAH28260 W/BNo/RefNo : AHC
SIN \ LRN : 125433850 \ 125433851 \ 125433854 \ 125433855 \
Specimen : 11084916 Serum
Ref Doctor : Dr. Prabin Kumar Saikia



Collected on : 24-SEP-2024 09:06:26 AM Received on : 24-SEP-2024 09:58:07 AM Reported on : 24-SEP-2024 11:27:09 AM

UREA - SERUM

(Enzymatic,Urease-GLDH)

(Urease) 30 >50 years:18-55 mg/dL

GLUCOSE -PLASMA (FASTING)

Hexokinase 149 * Non-Diabetic: <=100 mg/dL

Pre-Diabetic: 100-125

Diabetic: >=126

Healthy Men: <=3.1

PROSTATIC SPECIFIC ANTIGEN (PSA TOTAL)

(Eclia) 0.59 ng/mL

TOTAL T3: TRI IODOTHYRONINE - SERUM

(Eclia) 2.1 Healthy Adults nmol/L

Euthyroid: 1.2-3.1

TOTAL T4: THYROXINE - SERUM

(Eclia) 93 Healthy Adults nmol/L

Euthyroid: 66-181

TSH: THYROID STIMULATING HORMONE -

SERUM 6.56 * Healthy Adults uIU/mL

(Eclia) Euthyroid:0.270 - 4.20

GLUCOSE - PLASMA (POST PRANDIAL)

Hexokinase 161 * Normal: <140 mg/dL

Pre-Diabetic: 140-199

Diabetic :->=200

TOUCHING LIVES

CONSULTANTS

Page 3 of 4

DR. T. SARMA, DCP DR. P. GOSWAMI, MD DR. M. SAIKIA, MD(BIOCHEMISTRY) DR. A. VERMA, DCP DR. M. BARMAN, MD

DR. D.J. LAHON, MD (MICRO) DR. M. SARMA, MD (MICRO) DR. POOJA KESHAN, MD (PATHO) DR. N. MAHANTA, MD (PATHO)

* The results relate to sample tested only. Partial reproduction of reports is prohibited.

Name : Mr. PRAKASH CHANDRA SHARMA Age : 53Yr 7Mth 28Days Gender : Male
UHID : AHLG2.0000026391 / APHCAH28260 W/BNo/RefNo : AHC
SIN \ LRN : 125433850 \ 125433851 \ 125433854 \ 125433855 \
Specimen : 11084916 Serum
Ref Doctor : Dr. Prabin Kumar Saikia



Collected on : 24-SEP-2024 09:06:26 AM Received on : 24-SEP-2024 09:58:07 AM Reported on : 24-SEP-2024 11:27:09 AM

Report Status:Final

* END OF REPORT *



CHECKED BY 1078429
1078550

Printed On : 25-SEP-2024 09:32:27 AM

Dr. MOUSHUMI SAIKIA,
MBBS,MD
REG NO.14979 AMC
CONSULTANT BIOCHEMIST

CONSULTANTS
Page 4 of 4

- DR. T. SARMA, DCP
- DR. P. GOSWAMI, MD
- DR. M. SAIKIA, MD(BIOCHEMISTRY)
- DR. A. VERMA, DCP
- DR. M. BARMAN, MD
- DR. D.J. LAHON, MD (MICRO)
- DR. M. SARMA, MD (MICRO)
- DR. POOJA KESHAN, MD (PATHO)
- DR. N. MAHANTA, MD (PATHO)

* The results relate to sample tested only. Partial reproduction of reports is prohibited.



Name : Mr. PRAKASH CHANDRA SHARMA Age : 53Yr 7Mth 28Days Gender : Male
 UHID : AHLG2.0000026391 / APHCAH28260 W/BN/RefNo : AHC
 SIN \ LRN : 125433852 \ 11084916
 Specimen : Whole blood
 Ref Doctor : Dr. Prabin Kumar Saikia



Collected on : 24-SEP-2024 09:06:26 AM Received on : 24-SEP-2024 09:59:13 AM Reported on : 24-SEP-2024 12:23:44 PM

MediWheel Full Body Health Check up-Male Above 40Yrs

TEST NAME	RESULT	BIOLOGICAL REFERENCE INTERVALS	UNITS
GLYCOSYLATED HEMOGLOBIN (HBA1C) - WHOLE BLOOD	6.4 *	GOAL:<6.5% Prediabetic:5.7-6.4%	%
GLYCOSYLATED HEMOGLOBIN (HbA1C) - WHOLE BLOOD		Diabetic:>6.5% Non-diabetic:<5.7%	
		Uncontrolled-diabetics>8%	
Mean Plasma Glucose (MPG) Estimate:	136.9800		mg/dL

Report Status:Final

* END OF REPORT *

CHECKED BY 1078443
1078546

Ashwin

Printed On : 25-SEP-2024 09:32:44 AM

DR. ASHWIN VERMA, D.C.P
ASSOCIATE CONSULTANT PATHOLOGIST
REGD NO. 5340 AMC

CONSULTANTS

Page 1 of 1

DR. T SARMA, DCP DR. P GOSWAMI, MD DR. M SAIKIA, MD(BIOCHEMISTRY) DR. A VERMA, DCP DR. M. BARMAN, MD

DR. D.J. LAHON, MD (MICRO) DR. M. SARMA, MD (MICRO) DR. POOJA KESHAN, MD (PATHO) DR. N. MAHANTA, MD (PATHO)

* The results relate to sample tested only. Partial reproduction of reports is prohibited.

Name : Mr. PRAKASH CHANDRA SHARMA Age : 53Yr 7Mth 28Days Gender : Male
 UHID : AHLG2.0000026391 / APHCAH28260 W/BNo/RefNo : AHC
 SIN ILRN : 125433849 \ 125433848 \ 11084916
 Specimen : Urine
 Ref Doctor : Dr. Prabin Kumar Saikia



Collected on : 24-SEP-2024 09:06:26 AM Received on : 24-SEP-2024 12:46:43 PM Reported on : 24-SEP-2024 01:19:59 PM

MediWheel Full Body Health Check up-Male Above 40Yrs

TEST NAME	RESULT	BIOLOGICAL REFERENCE INTERVALS	UNITS
HEMOGRAM(CBC+ESR+RECTIC+PS)			
Hemoglobin	12.9 *	13.0 - 18.0	g/dl
RBC COUNT	5.17	4.5 - 5.5	Million/ul
MCV	77.8 *	82.0 - 92.0	fl
MCH	25.0 *	26.0 - 32.0	pg
MCHC	32.1	31.0 - 36.0	g/dl
RDW-CV	13.8	11.6 - 14	%
RETICULOCYTE COUNT	2.29	Healthy Adult -:0.5-2.5%	%
Platelet Count	100 *	150 - 400	10 ³ /mm ³
TLC/WBC Count	7.26	4.0 - 11.0	10 ³ /mm ³
ERYTHROCYTE SEDIMENTATION RATE (ESR)	21 *	0 - 10	mm/1st hr
Differential Count			
Neutrophils	68.9	45 - 75	%
Lymphocytes	26.3	20 - 40	%
Eosinophils	1.5	1 - 6	%
Monocytes	3.2	2 - 10	%
Basophils	0.1	0 - 2	%
PERIPHERAL SMEAR			
RBC:	Normocytic normochromic blood picture is seen. Few microcytes are seen.		
WBC:	Total and Differential counts are within normal limits		
Platelets:	Mild thrombocytopenia is seen.		
Hemoparasites	No hemoparasites		
PACKED CELL VOLUME [PCV]	40.2	40 - 50	%

CONSULTANTS

Page 1 of 2

DR. T. SARMA, DCP DR. P. GOSWAMI, MD DR. M. SAIKIA, MD(BIOCHEMISTRY) DR. A. VERMA, DCP DR. M. BARMAN, MD

DR. D.J. LAHON, MD (MICRO) DR. M. SARMA, MD (MICRO) DR. POOJA KESHAN, MD (PATHO) DR. N. MAHANTA, MD (PATHO)

* The results relate to sample tested only. Partial reproduction of reports is prohibited.



MC-3480

Name : Mr. PRAKASH CHANDRA SHARMA Age : 53Yr 7Mth 28Days Gender : Male
UHID : AHLG2.0000026391 / APHCAH28260 W/BN/RefNo : AHC
SIN \LRN : 125433849 \ 125433848 \ 11084916
Specimen : Urine
Ref Doctor : Dr. Prabin Kumar Saikia



Collected on : 24-SEP-2024 09:06:26 AM Received on : 24-SEP-2024 12:46:43 PM Reported on : 24-SEP-2024 01:19:59 PM

URINE- BENCE JONES PROTEINS	Negative	Negative
URINE SUGAR	Nil	
URINE ROUTINE (CUE)		
Color,:	Pale yellow	Pale Yellow/amber
Transparency:	Clear	Clear
Specific Gravity(Strip Method)	1.025	1.016 - 1.026
pH(Strip Method+ Ph Paper)	5.0	4.6 - 8
Glucose:(Benedicts+Strip Method)	Nil	Negative
Protein :(Strip+Heat Method)	Nil	Negative
DEPOSITS:(Microscopy)		
RBC	Not seen	Upto 3 Cells/hpf
WBC/Pus Cells	1-2 /HPF	Upto to 5 Cells/hpf
Squamous epithelial cells	0-1 /HPF	Up to 20
Casts:(Microscopy)	Not Detected	Absent /lpf
Crystals:	Not Detected	Absent /lpf
Nitrite	Negative	Negative
Report Status:Final		

* END OF REPORT *

CHECKED BY : 1078444

Pooja Keshan

Printed On : 25-SEP-2024 09:33:09 AM

Dr.Pooja Keshan MBBS,MD
Reg No 21460 AMC

CONSULTANTS

DR. T. SARMA, DCP DR. P. GOSWAMI, MD DR. M. SAIKIA, MD(BIOCHEMISTRY) DR. A. VERMA, DCP DR. M. BARMAN, MD

DR. D.J. LAHON, MD (MICRO) DR. M. SARMA, MD (MICRO) DR. POOJA KESHAN, MD (PATHO) DR. N. MAHANTA, MD (PATHO)

* The results relate to sample tested only. Partial reproduction of reports is prohibited.

Mr. PRAKASH CHANDRA SHARMA Age : 53Yr 7Mth 28Days Gender : Male
AHLG2.0000026391 / APHCAH28260 W/BNo/RefNo : AHC
NLRN : 125433853 \ 11084916
Specimen : Blood
Ref Doctor : Dr. Prabin Kumar Saikia



Collected on : 24-SEP-2024 09:06:26 AM Received on : 24-SEP-2024 11:11:13 AM Reported on : 24-SEP-2024 11:45:13 AM

TEST NAME	RESULT
BLOOD GROUPING AND TYPING	
ABO Group:	AB
Rh (D) Type:	POSITIVE
Report Status: Final	

* END OF REPORT *



CHECKED BY : 1078548

Printed On : 24-SEP-2024 11:46:12 AM

CONSULTANTS
DR. DEEPA BHUYAN
MOIC, BLOOD BANK

* The results relate to sample tested only. Partial reproduction of reports is prohibited.

DEPARTMENT OF RADIOLOGY & IMAGING

• Division of Colour Doppler & Ultrasonography

Patient ID:	AHLG2.0000026391	Patient Name:	SARMA PRAKASH CHANDRA
Age:	53 Years	Sex:	M
Accession Number:	17002.124251617	Modality:	DX
Referring Physician:	Prabin Kumar Saikia	Study:	X-RAY CHEST PA
Study Date:	24-Sep-2024		

CHEST PA VIEW

- No active parenchymal lesion is seen in the lung fields.
- Hilar shadows are normal.
- Cardiac size is normal.
- Hemidiaphragms are normal. CP angles are normal.
- Bony thorax is intact.

Utpal Das

Dr. Utpal Das, MD (Radiodiagnosis)
Senior Consultant Radiologist
Reg No-13621 (AMC)
Date: 24-Sep-2024 13:57:08

S Hazarika, MD R. Baruah, DMRD P. Hatimota, MD R. Sarmah, MD A. Agarwal, MD M. Gohain, MD, S. Choudhury, MD Zohaib Hussain MD DNB
Discrepancy or transcription error if detected should be sent for correction

Patient ID:	000026391	Patient Name:	SARMA PRAKASH CHANDRA
Age:	53	Sex:	M
Accession Number:		Modality:	US
Referring Physician:	DR P KR SAIKIA	Study:	W/A
Study Date:	24-Sep-2024		

USG OF WHOLE ABDOMEN

LIVER

The liver is normal in size with increased parenchymal echotexture. No focal lesion is seen. The intrahepatic portal and hepatic venous system are normal. The intrahepatic bile ducts are not dilated.

GALL BLADDER

The gall bladder is normally distended and shows smooth contour. There is no obvious echoreflexive calculus in the gall-bladder. GB wall thickness is within normal limit.

CBD

The CBD is normal in course and calibre. No obvious luminal pathology in visualized portion.

SPLEEN

The spleen is normal in size and echotexture. No focal lesion is noted.

PANCREAS

The pancreas is normal in size and echotexture. No focal lesion is seen. Pancreatic duct is not dilated.

KIDNEYS

Both the kidneys are normal in size, shape, position and echotexture. Cortico-medullary differentiation is maintained. No evidence of calculi or calyceal dilatation on either side. Ureters are not dilated.

Right kidney measures – 91 mm Left kidney measures – 94 mm

URINARY BLADDER

The urinary bladder is partially distended. No intraluminal calculus or mass is seen.

PROSTATE

The prostate gland is normal in size. It weighs about 15 gms.

SEMINAL VESICLE

Both the seminal vesicles appear normal.

No ascites is seen.

Impression:

- **Grade II hepatic steatosis.**
- **No other significant abnormality is noted.**



Dr. Utpal Das, MD (Radiodiagnosis)
Senior Consultant Radiologist
Reg No-13621 (AMC)

Date: 24-Sep-2024 10:34:32

S Hazarika, MD R. Baruah, DMRD P. Hatimota, MD R. Sarmah, MD A. Agarwal, MD M. Gohain, MD, S. Choudhury, MD Zohaib Hussain MD DNB
Discrepancy or transcription error if detected should be sent for correction

APOLLO HOSPITALS GHY
RG BARUAH ROAD
GUWAHATI

Station
Telephone:

EXERCISE STRESS TEST REPORT

Patient Name: MR. PRAKASH CHANDRA SARMA
Patient ID: 20437
Height:
Weight:

DOB: 09.05.1971
Age: 53yrs
Gender: Male
Race: Indian

Study Date: 24.09.2024
Test Type: --
Protocol: BRUCE

Referring Physician: --
Attending Physician: --
Technician: --

Medications:

--

Medical History:

--

Reason for Exercise Test:

--

Exercise Test Summary

Phase Name	Stage Name	Time in Stage	Speed (km/h)	Grade (%)	HR (bpm)	BP (mmHg)	Comment
PRETEST	SUPINE	00:57	0.00	0.00	58	124/80	
	STANDING	00:41	0.00	0.00	70	124/80	
	WARM-UP	00:07	1.00	0.00	71		
EXERCISE	STAGE 1	03:00	2.70	10.00	111	140/80	
	STAGE 2	03:00	4.00	12.00	136	150/80	
	STAGE 3	01:02	5.50	14.00	146	160/80	
RECOVERY		03:06	0.00	0.00	93	140/80	

The patient exercised according to the BRUCE for 7:01 min:s, achieving a work level of Max. METS: 10.20. The resting heart rate of 59 bpm rose to a maximal heart rate of 146 bpm. This value represents 87% of the maximal, age-predicted heart rate. The resting blood pressure of 124/80 mmHg, rose to a maximum blood pressure of 160/80 mmHg. The exercise test was stopped due to Target heart rate achieved.

Interpretation

Summary: Resting ECG: normal.

Functional Capacity: normal.

HR Response to Exercise: appropriate.

BP Response to Exercise: normal resting BP - appropriate response.

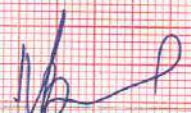
Overall impression: Normal stress test.

Conclusions

TMT IS NEGATIVE FOR INDUCIBLE MYOCARDIAL ISCHAEMIA.

Physician

Technician


DR. MOITREYEE BARUAH
MBBS, PGDCC
Jr. Consultant Cardiologist
Apollo Hospitals, Guwahati
Unit: International Hospital

Patient Details : Mr. PRAKASH CHANDRA SHARMA | Male | 53Yr 7Mth 28Days

UHID : AHLG2.0000026391 **Patient Location:** AHC

Patient Identifier: APHCAH28258



DRN : 100184301

Completed on : 24-SEP-2024 09:40

Ref Doctor : Dr. Prabin Kumar Saikia

ECG

IMPRESSION .:

ECG TRACING IS WITHIN NORMAL LIMITS

--- END OF THE REPORT ---

DR. MOITREYEE BARUAH
MBBS, PGDCC
Jr. Consultant Cardiologist
Apollo Hospitals, Guwahati
Unit: International Hospital