



ਭਾਰਤ ਸਰਕਾਰ

Government of India

ਰਾਜਕੁਮਾਰ ਗੁਪਤਾ

Rajkumar Gupta



ਜਨਮ ਦਾ ਸਾਲ / Year of Birth: 1993

ਸੁਰਤ / Male



4089 8698 5030

ਆਧਾਰ - ਆਮ ਆਦਮੀ ਦਾ ਅਧਿਕਾਰ



नाम राज कुमार गुप्ता
 Name Raj Kumar Gupta
 कर्मचारी कुट क्र. 126956
 E.C. No.

जारीकर्ता प्राधिकारी, क्षेत्रीय प्रबंधक (का.क्षे.)
 Issuing Authority, Regional Manager (VR)

Raj Kumar Gupta
 धारक के हस्ताक्षर
 Signature of Holder



Age / Gender: 28/Male
Patient ID: CDCA0055652223
Patient Name: Mr.RAJKUMAR GUPTA

Date and Time: 11th Jun 22 11:36 AM



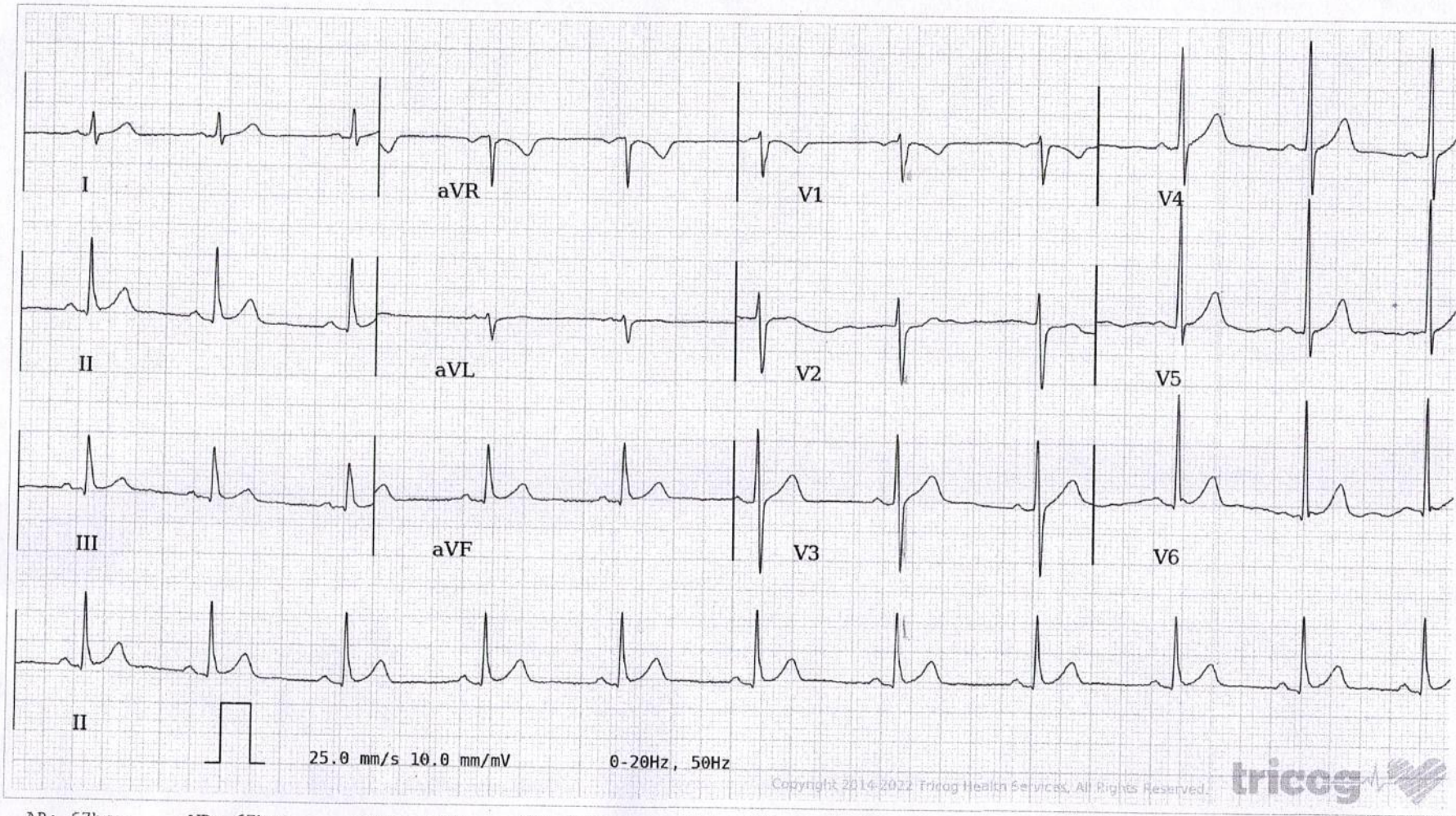

AR: 67bpm VR: 67bpm QRSD: 84ms QT: 358ms QTc: 378ms PRI: 154ms P-R-T: 53° 72° 56°

ECG Within Normal Limits: Sinus Rhythm, Normal Axis. Please correlate clinically.

AUTHORIZED BY

Dr. Charit
MD, DM: Cardiology

63382

REPORTED BY

Dr. Bharati R

72470

Disclaimer: Analysis in this report is based on ECG alone and should only be used as an adjunct to clinical history, symptoms and results of other invasive and non-invasive tests and must be interpreted by a qualified physician.