



भारत सरकार

Government of India



Issue Date: 03/09/2013



ज्योति भाटिया

Jyoti Bhatia

जन्म तिथि / DOB : 07/08/1967

महिला / Female



5873 1381 8047

मेरा आधार, मेरी पहचान

PANTRY

ADMINISTRATION



GPS Map Camera

Noida, Uttar Pradesh, India
D-3, Sector 51, Noida, Uttar Pradesh 201307, India
Lat 28.578749°
Long 77.371102°
14/08/23 08:55 AM GMT +05:30





ONEPLUS LAB <onepluslabnoida@gmail.com>

Your Apollo order has been confirmed



noreply@apolloclinics.info <noreply@apolloclinics.info>

12 August 202

To: onepluslabnoida@gmail.com
 Cc: rahul.raai@apolloclinic.com, pritam.padyal@apolloclinic.com, syamsunder.m@apollohl.com, corporate@apolloclinic.com, deepak.gaddam@apolloclinic.com, rani.g@apolloclinic.com, devendra.singh@apolloclinic.com, apsara.bagchi@apollohl.com, dilip.b@apolloclinic.com

Greetings from Apollo!

Respected Sir/Madam,

Please find corporate HC appointment details scheduled for **14-08-2023** at your **ONE PLUS LAB-Noida** Center.

Points to note:-

- Collect photocopy of employee ID proof if health check is through an employer.
- Collect photocopy of personal ID proof if health check is for insurance.
- Collect MER as per package details & that company's format (already shared).
- By 12 noon of appointment date, share Work order number & visit status (Show/No show).
- Upload reports in Adhutam portal as per specifications given earlier.

Appointment Booking Details

Corporate/TPA	Agreement Name	Package name	Package Inclusions	Customer Name	Gender	Relation	DOB/Age	Emp. ID	Email ID	Mobile No	Date of Appointment	Appt Time	Ref No/ UHID	HC Center Name	HC Loc
ARCOFEMI HEALTHCARE LIMITED	ARCOFEMI MEDIWHEEL - FULL	ARCOFEMI MEDIWHEEL - FULL	Ophthal by General Physician, BMI, Package Consultation - ENT, Dietician consultation, Renal Function Test, ECG, Package Gynaecological Consultation, Glucose - Serum / Plasma (Fasting), Lipid Profile (all Parameters), Ultrasound - Whole Abdomen, Consultation - Dental, Blood Grouping And Typing (Abo And Rh), THYROID PROFILE - I(T3, T4 AND TSH), Glycosylated Hemoglobin (HbA1C) - Whole Blood, HEMOGRAM (CBC+ESR), LIVER FUNCTION TEST (PACKAGE), Fitness by General Physician, LBC PAP SMEAR, GGTP: Gamma Glutamyl Transpeptidase - Serum, Urine Routine (CUE), DIET CONSULTATION, LIVER FUNCTION TEST (LFT), BLOOD GROUP ABO AND RH FACTOR, Doctor, COMPLETE URINE EXAMINATION, GAMMA GLUTAMYL TRANSFERASE (GGT), HbA1c, GLYCATED HEMOGLOBIN, THYROID PROFILE (TOTAL T3, TOTAL T4, TSH), LIPID PROFILE, GLUCOSE, FASTING, BODY MASS INDEX (BMI), PERIPHERAL SMEAR, LBC PAP TEST- PAPSURE, HEMOGRAM + PERIPHERAL SMEAR, RENAL PROFILE/RENAL FUNCTION TEST (RFT/KFT)	Jyoti bhatia	female	Self	56	N/A	wellness@mediwheel.in	8368234651	2023-08-14	09:00	AHCN-39412082301000	ONE PLUS LAB- Noida	Noic



Please login to AHCN Portal for more details.

AHCN Login Url : [Click on Link](#)

Regards,
 Team Clinic Operations
 Apollo Health and Lifestyle Ltd.,

07/08/1967.

MER- MEDICAL EXAMINATION REPORT

Date of Examination	14/08/2023		
NAME	Jyoti BHADIA.		
AGE	56	Gender	female.
HEIGHT(cm)	167	167	WEIGHT (kg) 70 78.
B.P.	124/78		
ECG	Normal sinus rhythm		
X Ray	N.A		
Vision Checkup	N-10 6/8 N-10 6/8 N.A.D.		
ENT / Audiometry Checkup	N.A.D		
Present Ailments	Telma 20 last - 3 yrs. HTN		
Details of Past ailments (If Any)	— Same. —		
Comments / Advice : She /He is Physically Fit	She is physically fit		



Jyoti Bhadia

Signature of Candidate

Date: 14/08/2023

Place: Noida

DR. SARWAT FATMA
M.B.B.S, D.N.B. (PATHOLOGY)
REG. NO. DMC 59363
CONSULTANT PATHOLOGIST

Signature with Stamp of Medical Examiner

CERTIFICATE OF MEDICAL FITNESS

This is to certify that I have conducted the clinical examination

Of (Name) Jyoti Bhatia on (Date) 14/08/2023

After reviewing the medical history and on clinical examination it has been found that he/she is

	Tick
<ul style="list-style-type: none"> • Medically Fit 	✓
<ul style="list-style-type: none"> • Fit with restrictions/recommendations <p>Though following restrictions have been revealed, in my opinion, these are not impediments to the job.</p> <p>1.....</p> <p>2.....</p> <p>3.....</p> <p>However the employee should follow the advice/medication that has been communicated to him/her.</p> <p>Review after _____</p>	✓
<ul style="list-style-type: none"> • Currently Unfit. <p>Review after _____ Recommended _____</p>	✓
<ul style="list-style-type: none"> • Unfit 	✓
<ul style="list-style-type: none"> ❖ Physically Challenge Status (Yes/NO) <u>✓</u> ○ If Yes, Need Details Description _____ 	✓



DR. SARWAT FATMA
M.B.B.S, D.N.B. (PATHOLOGY)
REG. NO. DMC 59383
CONSULTANT PATHOLOGIST

Dr. _____
 Medical Officer
 Clinic Name & Address

Jyoti Bhatia



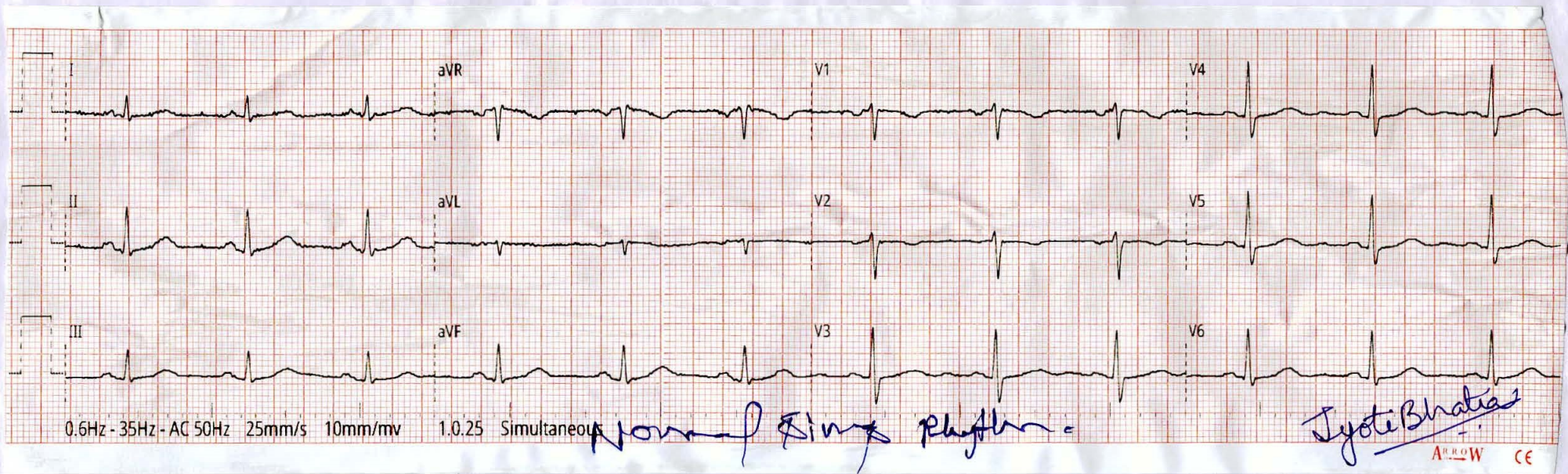

FIFTY ONE PLUS LAB ECG report

ID	: 20230814085925	HR	: 73 bpm
Name	: Jyoti Bhatia	PR	: 144 ms
Gender	: Female	QRS	: 84 ms
Age	: 56/F	QT/QTc	: 388/411 ms
Dept		P/QRS/T	: 57/73/71°
Bed No:		RV5/SV1	: 0.873/0.473 mv
		RV5+SV1	: 1.346 mv

14/08/2023



DR. RIZWANUR RAHMANN
M.B.B.S, MD (Gen. Med.)
Regn. No.: DMC-17343
Consultant Cardiologist



H-56, Sector 51, Noida, U.P. 201301

Patient ID R25854
Name Mrs. JYOTI BHATIA
Age and Sex 56 Yrs./ Female

Date 14/08/2023
Ref. TPA APOLLO
Ref. Insurer APOLLO

CBC 1

HAEMOGLOBIN (Hb)	11.9	gm/dl	11.5 - 16.5
TOTAL LEUCOCYTE COUNT (TLC)	6,410	/cumm	4000 - 11000 Adult 4000 - 11000 /cumm Child 6000 - 13500 /cumm Infants 6000 - 18000 /cumm New Born 10000 - 25000 /cumm
DIFFERENTIAL LEUCOCYTE COUNT (DLC)			
NEUTROPHIL	50	%	40 - 75
LYMPHOCYTE	41	%	20 - 45
EOSINOPHIL	4	%	01 - 06
MONOCYTE	5	%	02 - 10
BASOPHIL	0	%	0 - 0
ERYTHROCYTE SED.RATE (WIN)	18	mm/1st hr.	0 - 20
R B C COUNT	4.70	Millions/cmm	3.8 - 4.8
P.C.V / HAEMATOCRIT	37.8	%	35 - 45
M C V	80.5	fl.	80 - 100
M C H	25.3	Picogram	27.0 - 31.0
M C H C	31.4	gm/dl	30.0 - 36.0
PLATELET COUNT	3.07	Lakh/cmm	1.50 - 4.50

DR. SARWAT FATMA
M.B.B.S, D.N.B. (PATHOLOGY)
REG.NO. DMC 59363
CONSULTANT PATHOLOGIST





H-56, Sector 51, Noida, U.P. 201301

Patient ID R25854
Name Mrs. JYOTI BHATIA
Age and Sex 56 Yrs./ Female

Date 14/08/2023
Ref. TPA APOLLO
Ref. Insurer APOLLO

Test Name	Obtained Value	Unit	Normal Value
LIPID PROFILE			
TRIGLYCERIDES	169.6	mg/dL	60 - 165
TOTAL CHOLESTEROL	146.2	mg/dL	125 - 200
H D L CHOLESTEROL DIRECT	37.11	mg/dL	30 - 70
V L D L	33.92	mg/dL	10 - 35
L D L CHOLESTEROL DIRECT	75.17	mg/dL	63.0 - 150.0
TOTAL CHOLESTEROL/HDL RATIO	3.94		0.0 - 5.8
LDL / HDL CHOLESTEROL RATIO	2.026		0.00 - 3.55

DR. SARWAT FATMA
M.B.B.S, D.N.B. (PATHOLOGY)
REG.NO. DMC 59363
CONSULTANT PATHOLOGIST





H-56, Sector 51, Noida, U.P. 201301

Patient ID R25854
Name Mrs. JYOTI BHATIA
Age and Sex 56 Yrs./ Female

Date 14/08/2023
Ref. TPA APOLLO
Ref. Insurer APOLLO

Test Name	Obtained Value	Unit	Normal Value
<u>LIVER FUNCTION TEST (LFT)</u>			
BILIRUBIN TOTAL	0.58	mg/dl	0.1 - 1.2
CONJUGATED (D. Bilirubin)	0.21	mg/dl	0 - 0.3
UNCONJUGATED (I.D.Bilirubin)	0.37	mg/dl	0 - 0.9
SGOT	34.3	IU/L	0 - 40
SGPT	27.1	IU/L	0.0 - 40.0
ALKALINE PHOSPHATASE	40.6	U/L	35.0 - 104.0
TOTAL PROTEIN	7.11	gm/dl	6.0 - 8.3
ALBUMIN	4.00	gm/dl	3.2 - 5.0
GLOBULIN	3.11	gm/dl	2.3 - 3.5
A/G RATIO	1.286		0 - 3.5
GAMMA GT	20.8	IU/L	6.0 - 42.0

DR. SARWAT FATMA
M.B.B.S, D.N.B. (PATHOLOGY)
REG.NO. DMC 59363
CONSULTANT PATHOLOGIST







H-56, Sector 51, Noida, U.P. 201301

Patient ID R25854
Name Mrs. JYOTI BHATIA
Age and Sex 56 Yrs./ Female

Date 14/08/2023
Ref. TPA APOLLO
Ref. Insurer APOLLO

Test Name	Obtained Value	Unit	Normal Value
<u>BIOCHEMISTRY</u>			
BLOOD SUGAR FASTING	90.18	mg/dl	60 - 100
BLOOD UREA	34.51	mg /dl	15.0 - 45.0
SERUM CREATININE	0.56	mg%/dl	0.4 - 1.4
SERUM URIC ACID	2.74	mg%/dl	2.4 - 5.7
BLOOD UREA NITROGEN (BUN)	16.126	mg%/dl	6.0 - 25.0

DR. SARWAT FATMA
 M.B.B.S, D.N.B. (PATHOLOGY)
 REG.NO. DMC 59363
 CONSULTANT PATHOLOGIST





H-56, Sector 51, Noida, U.P. 201301

Patient ID R25854
Name Mrs. JYOTI BHATIA
Age and Sex 56 Yrs./ Female

Date 14/08/2023
Ref. TPA APOLLO
Ref. Insurer APOLLO

Test Name	Obtained Value	Unit	Normal Value
THYROID PROFILE			
T3	102.6	ng/dl	70 - 204
T4 Chemiluminescence	6.32	ug/dl	5.0 - 12.5
TSH Chemiluminescence	3.658	uIU/ml	

REFERENCE RANGE

PAEDIATRIC AGE GROUP

0-3 DAYS	1-20	ulu/ ml
3-30 DAYS	0.5 - 6.5	ulu/ml
1 MONTH -5 MONTHS	0.5 - 6.0	ulu/ml
6 MONTHS- 18 YEARS	0.5 - 4.5	ulu/ml

<u>ADULTS</u>	0.45 - 4.50	ulu/ml
---------------	-------------	--------

Note: TSH levels are subject to circadian variation, rising several hours before the onset of sleep, reaching peak levels between 11 pm to 6 am. Nadir concentrations are observed during the afternoon. Diurnal variation in TSH level approximates $\pm 50\%$, hence time of the day has influence on the measured serum TSH concentration.









H-56, Sector 51, Noida, U.P. 201301

Patient ID R25854
Name Mrs. JYOTI BHATIA
Age and Sex 56 Yrs./ Female

Date 14/08/2023
Ref. TPA APOLLO
Ref. Insurer APOLLO

Test Name	Obtained Value	Unit	Normal Value
-----------	----------------	------	--------------

Assay performed on enhanced chemi luminescence system (Centaur-Siemens)

Serum T3, T4 & TSH measurements form the three components of Thyroid screening panel, useful in diagnosing various disorders of Thyroid gland function.

1. Primary hypothyroidism is accompanied by depressed serum T3 and T4 values and elevated serum TSH level.
2. Primary hyperthyroidism is accompanied by elevated serum T3 and T4 levels along with depressed TSH values.
3. Normal T4 levels are accompanied by increased T3 in patients with T3 thyrotoxicosis.
4. Slightly elevated T3 levels may be found in pregnancy and estrogen therapy, while depressed levels may be encountered in severe illness, renal failure and during therapy with drugs like propranolol and propyl thiouracil.
5. Although elevated TSH levels are nearly always indicative of primary hypothyroidism, and may be seen in secondary thyrotoxicosis.

DR. SARWAT FATMA
M.B.B.S, D.N.B. (PATHOLOGY)
REG.NO. DMC 59363
CONSULTANT PATHOLOGIST









H-56, Sector 51, Noida, U.P. 201301

Patient ID R25854
Name Mrs. JYOTI BHATIA
Age and Sex 56 Yrs./ Female

Date 14/08/2023
Ref. TPA APOLLO
Ref. Insurer APOLLO

Test Name **Obtained Value** **Unit** **Normal Value**

URINE EXAMINATION TEST

PHYSICAL EXAMINATION

QUANTITY	10	ml.
COLOUR	YELLOW	
TRANSPARENCY	CLEAR	
SPECIFIC GRAVITY	1.005	
PH	5.0	

CHEMICAL EXAMINATION

ALBUMIN	NIL
REDUCING SUGAR	NIL

MICROSCOPIC EXAMINATION

PUS CELLS	2-3	/HPF
RBC'S	NIL	/HPF
CASTS	NIL	
CRYSTALS	NIL	
EPITHELIAL CELLS	2-3	/HPF
BACTERIA	NIL	









H-56, Sector 51, Noida, U.P. 201301

Patient ID R25854
Name Mrs. JYOTI BHATIA
Age and Sex 56 Yrs./ Female

Date 14/08/2023
Ref. TPA APOLLO
Ref. Insurer APOLLO

Test Name	Obtained Value	Unit	Normal Value
OTHERS	NIL		
HBA1C	5.14	%	4.5 - 6.4

INTERPRETATION :-

Normal	-	4.2 - 6.4 %
Good diabetic control	-	6.4 - 6.8 %
Fair control	-	6.8 - 8.2 %
Poor control	-	> 8.2 %

REMARKS:-

The glycosylated hemoglobin assay has been validated as a reliable indicator of mean blood glucose levels for a period of 8-12 week period prior to HBA1C determination. ADA recommends the testing twice a year in patients with stable blood glucose, and quarterly, if treatment changes, or if blood glucose levels are unstable.

DR. SARWAT FATMA
M.B.B.S, D.N.B. (PATHOLOGY)
REG.NO. DMC 59363
CONSULTANT PATHOLOGIST









H-56, Sector 51, Noida, U.P. 201301

Patient ID	R25854	Date	14/08/2023
Name	Mrs. JYOTI BHATIA	Ref. TPA	APOLLO
Age and Sex	56 Yrs./ Female	Ref. Insurer	APOLLO

PAP SMEAR

Adequate cervical smears comprising of sheets of intermediate squamous epithelial cells and few endocervical cell clusters.

Minimal background inflammation is present and epithelial cells are well preserved.

No Trichomonas or candida noted.

No evidence of dysplasia or neoplasia seen in smears examined.

IMPRESSION : CERVICAL SMEAR WITHIN NORMAL LIMITS.

DR. SARWAT FATMA
M.B.B.S, D.N.B. (PATHOLOGY)
REG.NO. DMC 59363
CONSULTANT PATHOLOGIST

- Digital X-ray (Home Visit Facility)
- Treadmill Test (Home Visit Facility)
- PFT
- ECG
- Audiometry



- Dermatologist
- Dentist
- ENT Specialist
- Physiotherapy
- Fitness Center

Physician Consultations

NAME:- Mrs. JYOTI BHATIA

AGE & SEX:- 56 YRS & FEMALE

HEIGHT:- 167 cms

WEIGHT:- 78 kgs

ENT EXAMINATION IS EARS INFLAMATION

DENTAL:-EXAMINATION IS NORMAL STUDY

BLOOD PRESSURE :-124/78 mm/hg






DATE:- 14/08/2023



DR.SARWAT FATMA
M.B.B.S,D.N.B. (PATHOLOGY)
REG.NO. DMC 59363
CONSULTANT PATHOLOGIST



  Pathology(In-Process of NABL accreditation)

-  Digital X-ray (Home Visit Facility)
-  Treadmill Test (Home Visit Facility)
-  PFT
-  ECG
-  Audiometry



-  Dermatologist
-  Dentist
-  ENT Specialist
-  Physiotherapy
-  Fitness Center

58%

2594/2596
146Hz



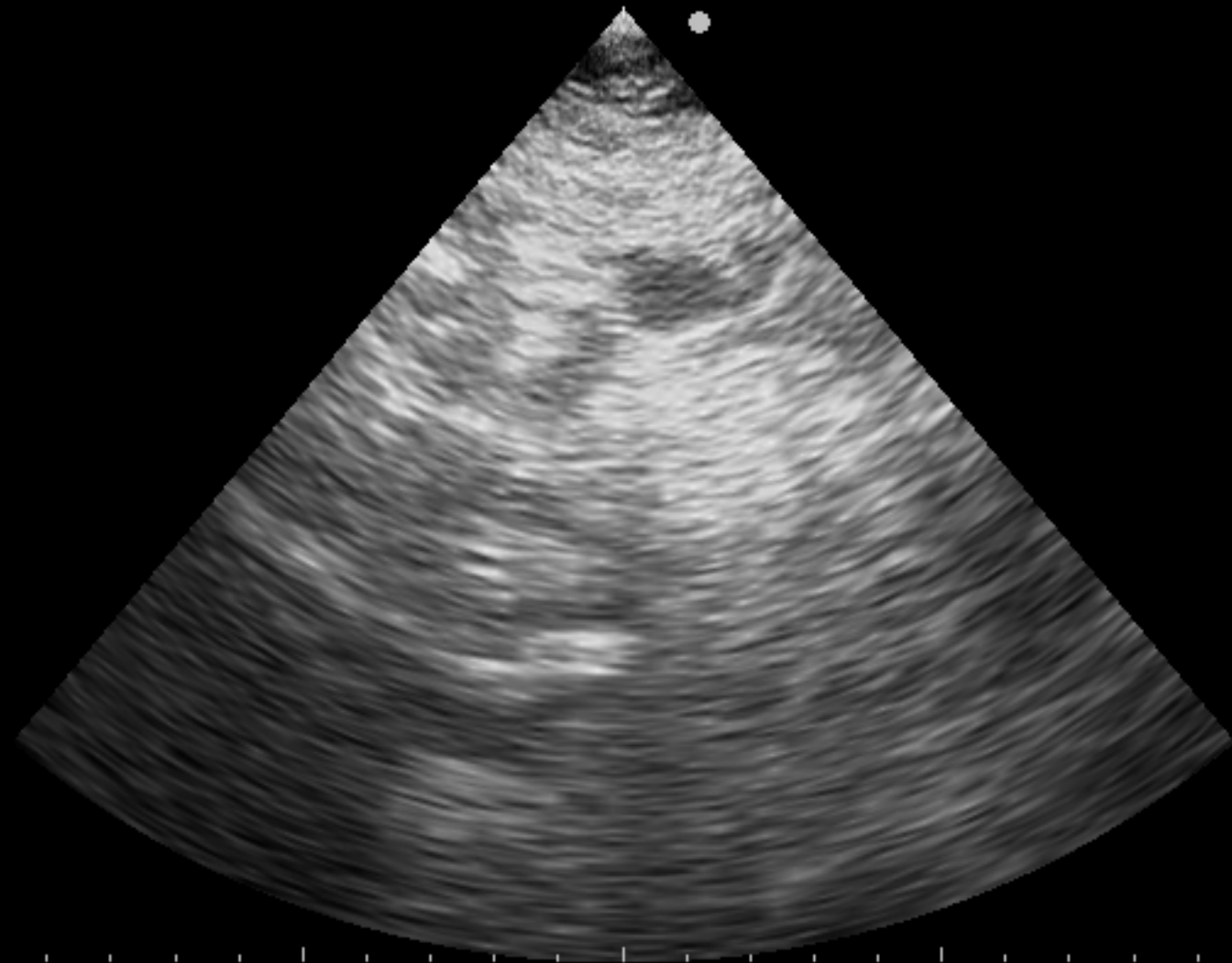

1.82MP R15.0 G64 D51 A1

58%

1100/1104
146Hz



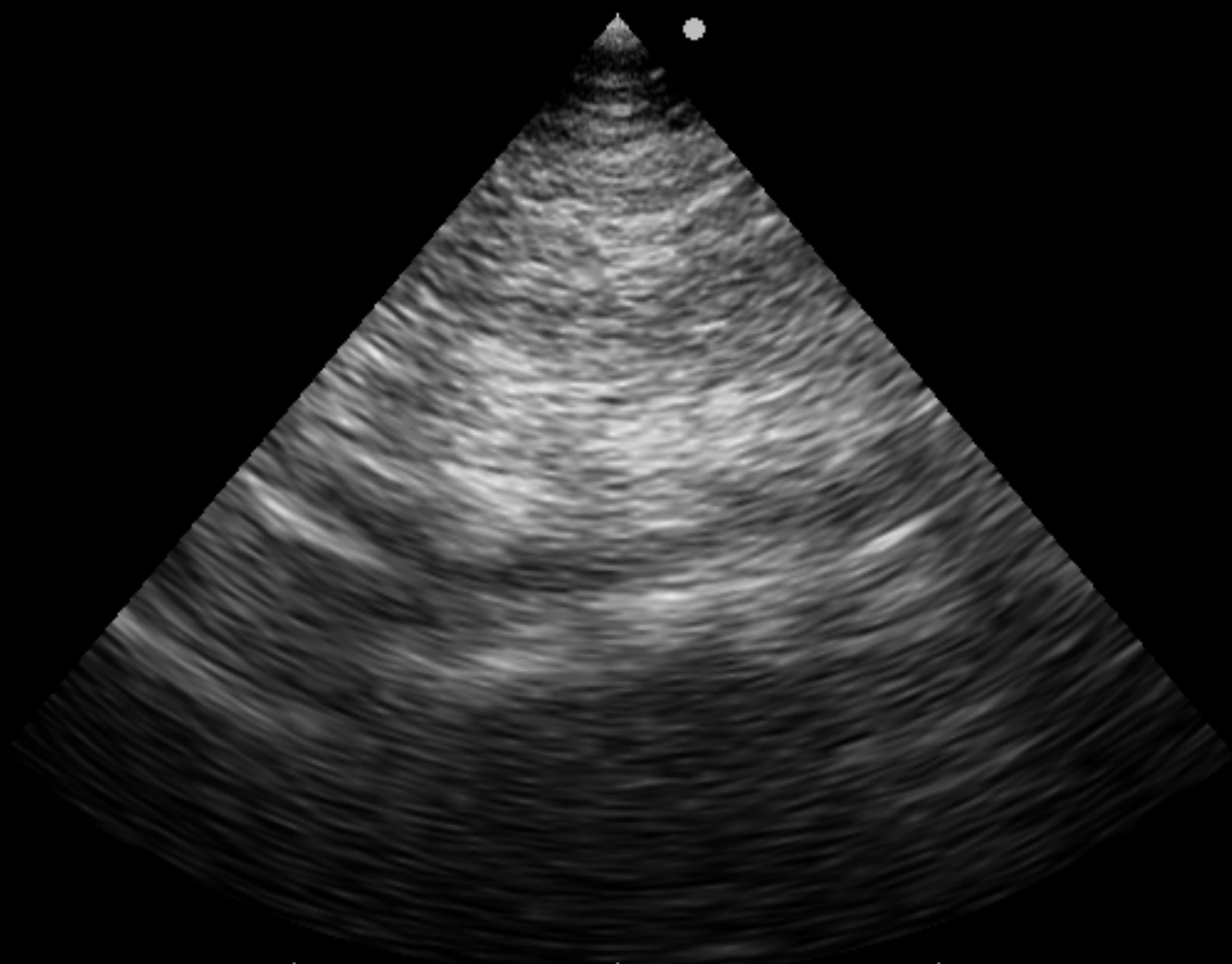

1.82MP R15.0 G57 D51 A1



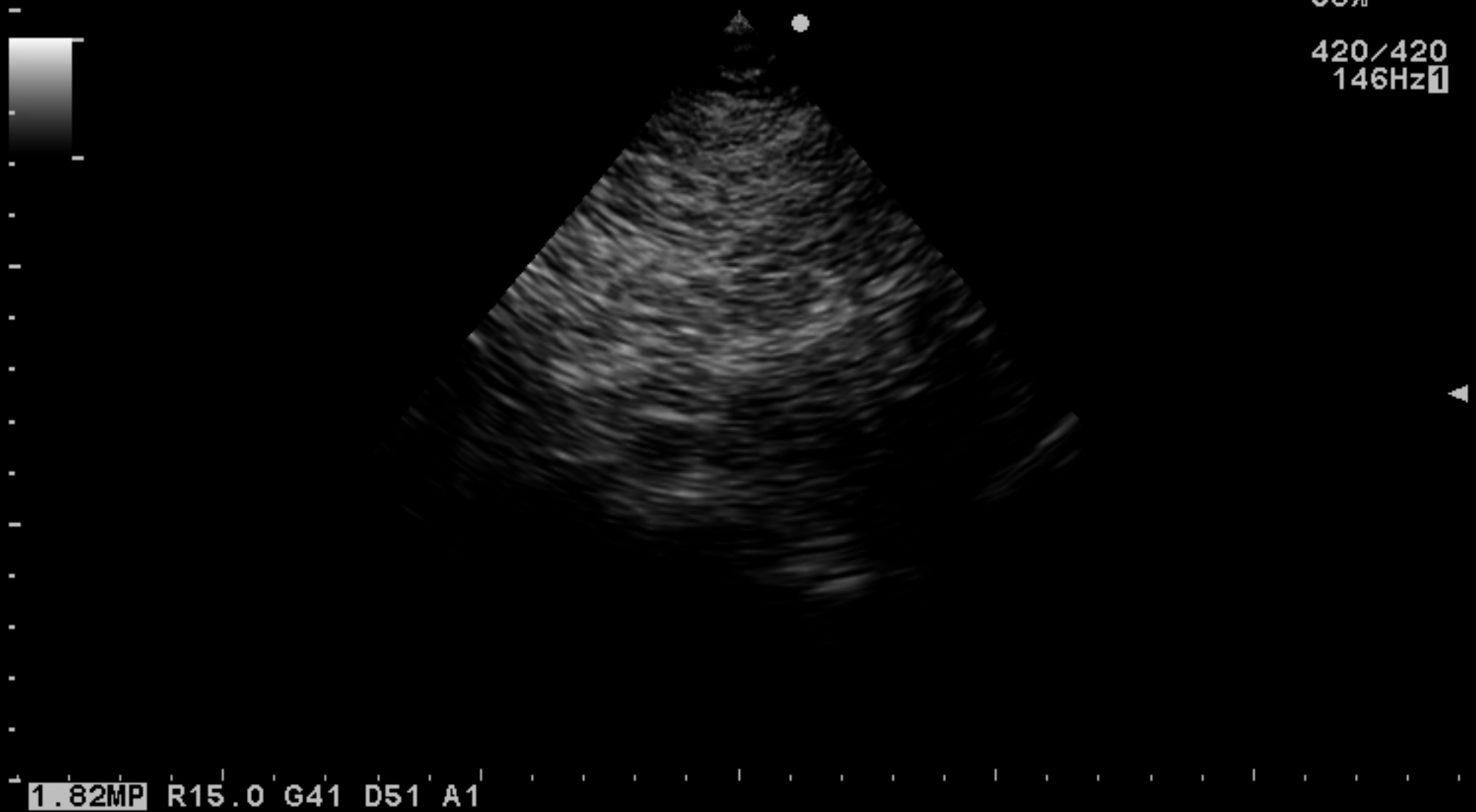

Patient name	Mrs. JYOTI BHATIA	Age / Sex	56 Years / Female
Referred by	ONE PLUS LAB	Visit Date	14 / 08 / 2023

ULTRASOUND WHOLE ABDOMEN REPORT

FINDINGS :

GASEOUS ABDOMEN

Liver is normal in size measuring approx. 14.2 cm **with increased parenchymal echotexture**. No focal lesion is seen. Intra hepatic biliary radicals are normal. Portal vein is normal in course and caliber.

CBD- normal in course and calibre.

Pancreas is normal in size, outline and echotexture. No focal lesion is seen. No evidence of calcification is seen.

Spleen is normal in size measuring approx. 9.4 cm and normal in echotexture. Splenic vein is normal.

Right kidney is normal in size, outline and echogenicity. Corticomedullary differentiation is maintained.

Right kidney measures 8.5 x 4.0 cm.

Left kidney is normal in size, outline and echogenicity. Corticomedullary differentiation is maintained.

Left kidney measures 8.9x4.2 cm.

Urinary bladder- is adequately distended with normal wall thickness.

Uterus -bulky in shape, size and echotexture

ET- 7.1mm

Right Ovary: normal in shape, size and echotexture

Left Ovary: normal in shape, size and echotexture

Bilateral adnexa clear.

IMPRESSION





FATTY LIVER GRADE-I

**ADVISED: CLINICAL
CORRELATION**



Dr. Anu Kaushik, MD.
CONSULTANT RADIOLOGIST

 Pathology(In-Process of NABL accreditation)

-  Digital X-ray (Home Visit Facility)
-  Treadmill Test (Home Visit Facility)
-  PFT
-  ECG
- Audiometry



-  Dermatologist
-  Dentist
-  ENT Specialist
-  Physiotherapy
- Fitness Center