

Name : Mr. TIRKEY MANOJ PARICHIT Age : 42Yr 2Mth 1Days Gender : Male
UHID : AHLG2.0000028323 / APHCAH14370 W/BNo/RefNo : AHC
SIN \ LRN : 120884612 \ 120884613 \ 120884506 \ 120884611
Specimen : Serum
Ref Doctor : Dr. Prabin Kumar Saikia



Collected on : 25-MAR-2023 09:21:52 AM Received on : 25-MAR-2023 01:05:22 PM Reported on : 25-MAR-2023 02:02:04 PM

TEST NAME	RESULT	BIOLOGICAL REFERENCE INTERVALS	UNITS
ALT(SGPT) - SERUM / PLASMA (UV With P5P-IFCC)	52	Healthy Males:16-63 U/L	U/L
ALBUMIN - SERUM (Brom Cresol Green)	4.2	Healthy Adults:3.5-5.2	g/dL
GLOBULIN-SERUM(Calculated)	3.9 *	Healthy Adults :1.8 - 3.6	
ALBUMIN:GLOBULIN-SERUM(RATIO)(Calculated)	1 *	0 - 0	
ALKALINE PHOSPHATASE - SERUM/PLASMA PNPP,AMP Buffer-IFCC	126	Healthy Adults:40-150	U/L
AST (SGOT) - SERUM (UV With P5P-IFCC)	33	Healthy Adults:15 - 37	U/L
BILIRUBIN, TOTAL - SERUM (Modified Doumas Ref. method/Jendrassik & Grof.)	0.5	Healthy Adults:<=1.0	mg/dL
CHOLESTEROL - SERUM / PLASMA (Cholesterol Oxidase)	244 *	Desirable:<200 Borderline:200 - 240 High Risk:>=240	mg/dL
GGTP: GAMMA GLUTAMYL TRANSPEPTIDASE - SERUM (L-gamma-glutamyl-3-carboxy-4-nitranilide)	156 *	Healthy Men:15 - 85	U/L
GLUCOSE -PLASMA (FASTING) (Hexokinase)	281 *	Non-Diabetic: <=100 Pre-Diabetic: 100-125 Diabetic: >=126	mg/dL

CONSULTANTS

Page 1 of 3

DR. I. KALITA, MD

DR. T. SARMA, DCP

DR. P. GOSWAMI, MD

DR. M. SAIKIA, MD(BIOCHEMISTRY)

DR. A. VERMA, DCP

DR. M. BARMAN, MD

DR. D.J. LAHON, MD (MICRO)

DR. M. SARMA, MD (MICRO)

* The results relate to sample tested only. Partial reproduction of reports is prohibited.

(DEPARTMENT OF LABORATORY MEDICINE)
APOLLO PERSONALISED HEALTH CHEK CENTRE
 (A UNIT OF ASSAM HOSPITALS LTD.)



MC-3480

Mr. TIRKEY MANOJ PARICHIT Age : 42Yr 2Mth 1Days Gender : Male
 AHLG2.0000028323 / APHCAH14370 W/BNo/RefNo : AHC
 LRN : 120884612 \ 120884613 \ 120884506 \ 120884611
 Specimen : Serum
 Ref Doctor : Dr. Prabin Kumar Saikia



Collected on : 25-MAR-2023 09:21:52 AM Received on : 25-MAR-2023 01:05:22 PM Reported on : 25-MAR-2023 02:02:04 PM

HDL CHOLESTEROL - SERUM / PLASMA (Direct Measurement)	41	Low: <40 High: >=60 Desirable :< 4.5	mg/dL
TOTAL CHOLESTEROL/HDL CHOLESTEROL RATIO(Calculated)	6.0 *		
LDL CHOLESTEROL - SERUM / PLASMA (DIRECT LDL) (Homogenous Method)	161 *	Optimal:<100 Near Optimal:100-129 Borderline High:130-159 High:160-189 Very High:>=190	mg/dL
PROTEIN, TOTAL - SERUM (Biuret)	8.1	Healthy Adults:6.4-8.3	mg/dl
TRIGLYCERIDES - SERUM (Glycerol Phosphate Oxidase)	356 *	Normal : <150 Borderline High :150-199 High : 200-499 Very High : >=500	mg/dL
UREA - SERUM (Enzymatic,Urease-GLDH) (Urease)	32	<50 years:19-44	mg/dL
URIC ACID - SERUM (Modified Uricase)	6.7	Healthy Men: 3.5 - 7.2	mg/dL
VLDL CHOLESTEROL - SERUM CALCULATED.	71.2 *	Desirable:<30	
BILIRUBIN CONJUGATED (DIRECT) - SERUM			

CONSULTANTS

Page 2 of 3

DR. I. KALITA, MD

DR. T. SARMA, DCP

DR. P. GOSWAMI, MD

DR. M. SAIKIA, MD(BIOCHEMISTRY)

DR. A. VERMA, DCP

DR. M. BARMAN, MD

DR. D.J. LAHON, MD (MICRO)

DR. M. SARMA, MD (MICRO)

* The results relate to sample tested only. Partial reproduction of reports is prohibited.

Mr. TIRKEY MANOJ PARICHIT Age : 42Yr 2Mth 1Days Gender : Male
 AHLG2.0000028323 / APHCAH14370 W/BNo/RefNo : AHC
 N \ LRN : 120884612 \ 120884613 \ 120884506 \ 120884611
 Specimen : Serum 9373013
 Ref Doctor : Dr. Prabin Kumar Saikia



Collected on : 25-MAR-2023 09:21:52 AM Received on : 25-MAR-2023 01:05:22 PM Reported on : 25-MAR-2023 02:02:04 PM

(Jendrassik & Grof)	0.2	Healthy Adults:0.0-0.5	mg/dL
CREATININE - SERUM			
JAFFE METHOD	1.00	Healthy Men: 0.72 - 1.25	mg/dL
PROSTATIC SPECIFIC ANTIGEN (PSA TOTAL)	0.38	Healthy Men: <=2.0	ng/mL
(Eclia)			
TOTAL T3: TRI IODOTHYRONINE - SERUM	1.8	Healthy Adults	nmol/L
(Eclia)		Euthyroid: 1.2-3.1	
TOTAL T4: THYROXINE - SERUM	127	Healthy Adults	nmol/L
(Eclia)		Euthyroid: 66-181	
TSH: THYROID STIMULATING HORMONE - SERUM	4.99 *	Healthy Adults	uIU/mL
(Eclia)		Euthyroid:0.270 - 4.20	
GLUCOSE - PLASMA (POST PRANDIAL)			
(Hexokinase)			
POST PRANDIAL (Hexokinase)	332 *	Normal: <140 Pre-Diabetic: 140-199 Diabetic :->=200	mg/dL

Report Status:Final

KINDLY CORRELATE RESULTS WITH CLINICAL FINDINGS.

GUWAHATI
TOUCHING LIVES

* END OF REPORT *

CHECKED BY 1078452
1078553



Printed On : 26-MAR-2023 12:33:16 PM

DR. TRIDIB SARMA, D.C.P
CONSULTANT PATHOLOGIST

CONSULTANTS

Page 3 of 3

DR. I. KALITA, MD

DR. T. SARMA, DCP

DR. P. GOSWAMI, MD

DR. M. SAIKIA, MD(BIOCHEMISTRY)

DR. A. VERMA, DCP

DR. M. BARMAN, MD

DR. D.J. LAHON, MD (MICRO)

DR. M. SARMA, MD (MICRO)

* The results relate to sample tested only. Partial reproduction of reports is prohibited.

(DEPARTMENT OF LABORATORY MEDICINE)
 APOLLO PERSONALISED HEALTH CHEK CENTRE
 DEPARTMENT OF BIOCHEMISTRY
 (A UNIT OF ASSAM HOSPITALS LTD.)



MC-3480

ISED
CENTRE

Mr. TIRKEY MANOJ PARICHIT
 Age : 42Yr 2Mth 1Days Gender : Male
 AHLG2.0000028323 / APHCAH14370 W/BNo/RefNo : AHC
 N \ LRN : 120884509 \ 9373013
 Specimen : Whole blood
 Ref Doctor : Dr. Prabin Kumar Saikia

Collected on : 25-MAR-2023 09:21:52 AM Received on : 25-MAR-2023 09:58:44 AM Reported on : 25-MAR-2023 11:04:20 AM

TEST NAME	RESULT	BIOLOGICAL REFERENCE INTERVALS	UNITS
GLYCOSYLATED HEMOGLOBIN (HBA1C) - WHOLE BLOOD	12.6 *	GOAL:<6.5% Prediabetic:5.7-6.4%	%
GLYCOSYLATED HEMOGLOBIN (HbA1C) - WHOLE BLOOD		Diabetic:>6.5% Non-diabetic:<5.7%	
		Uncontrolled-diabetics>8%	
Mean Plasma Glucose (MPG) Estimate:	314.9200		mg/dL
Methodology Type	Ion Exchange High Performance Liquid Chromatography		

Report Status:Final
 KINDLY CORRELATE RESULTS WITH CLINICAL FINDINGS.

* END OF REPORT *



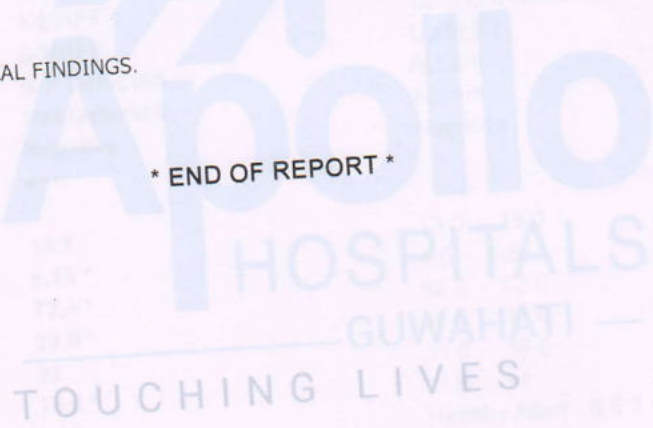

CHECKED BY 1078450
 1078550

Printed On : 26-MAR-2023 12:34:07 PM

DR. MOUSHUMI SAIKIA, MD
 REDG NO. 14979 AMC
 CONSULTANT BIOCHEM

CONSULTANTS
 Page 1 of 1

- DR. I. KALITA, MD
- DR. T. SARMA, DCP
- DR. P. GOSWAMI, MD
- DR. M. SAIKIA, MD(BIOCHEMISTRY)
- DR. A. VERMA, DCP
- DR. M. BARMAN, MD
- DR. D.J. LAHON, MD (MICRO)
- DR. M. SARMA, MD (MICRO)

* The results relate to sample tested only. Partial reproduction of reports is prohibited.

Mr. TIRKEY MANOJ PARICHIT Age 42Yr 2Mth 1Days Gender Male
 AHLG2.0000028323 / APHCAH14370 W/BNo/RefNo AHC
 IRLN : 120884507 \ 120884508 \ 9373013
 Specimen : Urine
 Ref Doctor : Dr. Prabin Kumar Saikia



Collected on : 25-MAR-2023 09:21:52 AM Received on : 25-MAR-2023 11:24:29 AM Reported on : 25-MAR-2023 01:22:43 PM

TEST NAME	RESULT	BIOLOGICAL REFERENCE INTERVALS	UNITS
URINE- BENCE JONES PROTEINS	Negative	Negative	
URINE ROUTINE (CUE)			
Color,:	Pale yellow	Pale Yellow/amber	
Transparency:	Clear	Clear	
Specific Gravity(Strip Method)	1.015 *	1.016 - 1.026	
pH(Strip Method+ Ph Paper)	6.0	4.6 - 8	
Glucose:(Benedicts+Strip Method)	3+	Negative	
Protein :(Strip+Heat Method)	Negative	Negative	
DEPOSITS:(Microscopy)			
RBC	Not Detected.	Upto 3 Cells/hpf	
WBC/Pus Cells	1-2/HPF	Upto to 5 Cells/hpf	
Squamous epithelial cells	0-1/HPF	Up to 20	
Casts:(Microscopy)	Not Detected	Absent	/lpf
Crystals:	Not Detected	Absent	/lpf
Nitrite	Negative	Negative	
URINE SUGAR	+++		
HEMOGRAM(CBC+ESR+RECTIC+PS)			
Hemoglobin	14.7	13.0 - 18.0	g/dl
RBC COUNT	6.15 *	4.5 - 5.5	Million/ul
MCV	72.4 *	82.0 - 92.0	fl
MCH	23.9 *	26.0 - 32.0	pg
MCHC	33	31.0 - 36.0	g/dl
RDW-CV	14.6 *	11.6 - 14	%
RETICULOCYTE COUNT	1.98	Healthy Adult :-0.5-2.5%	%
Platelet Count	150	150 - 400	10 ³ /mm ³

CONSULTANTS

DR. I. KALITA, MD

DR. T. SARMA, DCP

Page 1 of 2

DR. P. GOSWAMI, MD

DR. M. SAIKIA, MD(BIOCHEMISTRY)

DR. A. VERMA, DCP

DR. M. BARMAN, MD

DR. D.J. LAHON, MD (MICRO)

DR. M. SARMA, MD (MICRO)

* The results relate to sample tested only. Partial reproduction of reports is prohibited.

**(DEPARTMENT OF LABORATORY MEDICINE)
 APOLLO PERSONALISED HEALTH CHECK CENTRE
 DEPARTMENT OF HAEMATOLOGY & CLINICAL PATHOLOGY**



MC-3480

Mr. TIRKEY MANOJ PARICHIT Age 42Yr 2Mth 1Days Gender Male
 AHLG2.0000028323 / APHCAH14370 W/BNo/RefNo : AHC
 ILRN : 120884507 \ 120884508 \ 9373013
 Specimen : Urine
 Ref Doctor : Dr. Prabin Kumar Saikia

Collected on : 25-MAR-2023 09:21:52 AM Received on : 25-MAR-2023 11:24:29 AM Reported on : 25-MAR-2023 01:22:43 PM

TLC/WBC Count	5.83	4.0 - 11.0	10 ⁹ /mm ³
ERYTHROCYTE SEDIMENTATION RATE (ESR)	8	0 - 10	mm/1st hr
Differential Count			%
Neutrophils	60.3	45 - 75	%
Lymphocytes	37.4	20 - 40	%
Eosinophils	0.3 *	1 - 6	%
Monocytes	1.7 *	2 - 10	%
Basophils	0.3	0 - 2	%

PERIPHERAL SMEAR
 RBC: Microcytic normochromic. No haemoparasites seen.
 WBC: Series appears to be normal. No immature cell seen.
 Platelets: Platelets are adequate in number and normal in morphology.
 PACKED CELL VOLUME [PCV] 44.5 40 - 50 %
 Report Status: Final

KINDLY CORRELATE RESULTS WITH CLINICAL FINDINGS.
 * END OF REPORT *



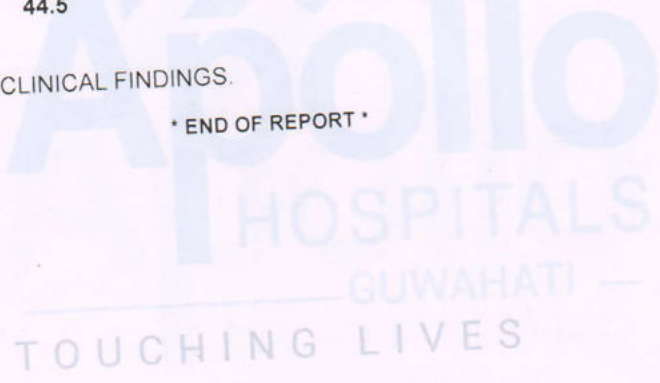

CHECKED BY : 1078435
 Printed On : 26-MAR-2023 12:34:38 PM

DR. ASHWIN VERMA, D.C.P
 ASSOCIATE CONSULTANT PATHOLOGIST
 REGD NO. 5340 AMC

- CONSULTANTS**
- DR. I. KALITA, MD DR. T. SARMA, DCP DR. P. GOSWAMI, MD DR. M. SAIKIA, MD(BIOCHEMISTRY)
 DR. A. VERMA, DCP DR. M. BARMAN, MD DR. D.J. LAHON, MD (MICRO) DR. M. SARMA, MD (MICRO)

HEALTH CHECK CENTRE

Mr. TIRKEY MANOJ PARICHIT
AHLG2.0000028323 / APHCAH14370
ALRN : 120884510 \ 9373013
Specimen : Blood
Ref Doctor : Dr. Prabin Kumar Saikia

Age : 42Yr 2Mth 1Days Gender : Male
W/BNo/RefNo : AHC



Collected on : 25-MAR-2023 09:21:52 AM Received on : 25-MAR-2023 12:30:22 PM Reported on : 25-MAR-2023 12:31:11 PM

RESULT

TEST NAME

BLOOD GROUPING AND TYPING

ABO Group:
Rh (D) Type:
Report Status:Final

**O
NEGATIVE**

KINDLY CORRELATE RESULTS WITH CLINICAL FINDINGS.

* END OF REPORT *



CHECKED BY : 1078548

First Report Printed On : 25-MAR-2023 12:31:18 PM
Printed On : 25-MAR-2023 12:32:32 PM

CONSULTANTS
DR. DEEPA BHUYAN
MOIC, BLOOD BANK

* The results relate to sample tested only. Partial reproduction of reports is prohibited.

Block-H, Subham Buildwell Complex, R.G.B Road, Guwahati-781 005
Phone: 0361 7135005, 2347700

Phone: 0361 7135005, 2347700

APOLLO HOSPITALS GHY
RG BARUAH ROAD
GUWAHATI

Station
Telephone:

EXERCISE STRESS TEST REPORT

Patient Name: MR. TIRKEY MANOJ PARICHIT,
Patient ID: 96274
Height:
Weight:

DOB: 24.01.1981
Age: 42yrs
Gender: Male
Race: Indian

Study Date: 25.03.2023
Test Type: --
Protocol: BRUCE

Referring Physician: --
Attending Physician: --
Technician: --

Medications:

--

Medical History:

--

Reason for Exercise Test:

--

Exercise Test Summary

Phase Name	Stage Name	Time in Stage	Speed (km/h)	Grade (%)	HR (bpm)	BP (mmHg)	Comment
PRETEST	SUPINE	00:28	0.00	0.00	70	130/80	
	STANDING	00:29	0.00	0.00	106		
	WARM-UP	00:08	1.00	0.00	102		
EXERCISE	STAGE 1	03:00	2.70	10.00	118	130/80	
	STAGE 2	03:00	4.00	12.00	141	150/80	
	STAGE 3	03:00	5.50	14.00	155	170/90	
	STAGE 4	00:01	5.50	14.00	155		
RECOVERY		03:03	0.00	0.00	107	130/80	

The patient exercised according to the BRUCE for 9:00 min:s, achieving a work level of Max. METS: 10.20. The resting heart rate of 75 bpm rose to a maximal heart rate of 157 bpm. This value represents 88 % of the maximal, age-predicted heart rate. The resting blood pressure of 130/80 mmHg, rose to a maximum blood pressure of 170/90 mmHg. The exercise test was stopped due to Target heart rate achieved.

Interpretation

Summary: Resting ECG: normal.

Functional Capacity: normal.

HR Response to Exercise: appropriate.

BP Response to Exercise: normal resting BP - appropriate response.

Chest Pain: none.

Arrhythmias: ventricular premature beats.

ST Changes: none.

Overall impression: Normal stress test.

Conclusions

TMT IS NEGATIVE FOR INDUCIBLE MYOCARDIAL ISCHEAMIA.

Patient ID:	0000028323	Patient Name:	TIRKEY MANOJ PARICHIT
Age:	42 Years	Sex:	M
Accession Number:		Modality:	US
Study Date:	25-Mar-2023	Study:	W/A
Referring Physician:	DR. P KR SAIKIA		

USG OF WHOLE ABDOMEN

LIVER

The liver is mildly enlarged in size with bright parenchymal echotexture. No focal lesion is seen. The intrahepatic portal and hepatic venous system are normal. The intrahepatic bile ducts are not dilated.

GALL BLADDER

The gall bladder is normally distended and shows smooth contour. There is no obvious echoreflexive calculus in the gall-bladder. GB wall thickness is within normal limit.

CBD

The CBD is normal in course and calibre. No obvious luminal pathology in visualized portion.

SPLEEN

The spleen is normal in size and echotexture. No focal lesion is noted.

PANCREAS

The pancreas is normal in size and echotexture. No focal lesion is seen. Pancreatic duct is not dilated.

KIDNEYS

Both the kidneys are normal in size, shape, position and echotexture. Cortico-medullary differentiation is maintained. No evidence of calculi or calyceal dilatation on either side. Ureters are not dilated.

Right kidney measures – 104 mm Left kidney measures – 105 mm

URINARY BLADDER

The urinary bladder is normal in capacity and contour. The wall is not thickened. No intraluminal calculus or mass is seen.

PROSTATE

The prostate gland is normal in size. It weighs about 12 gms.

SEMINAL VESICLE

Both the seminal vesicles appear normal.

No ascites or lymphadenopathy is seen.

Impression:

- Mild hepatomegaly with grade – I fatty infiltration
- Rest of organs imaged are within normal limits.



Date: 25-Mar-2023 10:00:06

S Hazarika, MD R. Baruah, DMRD P. Hatimota, MD R. Sarmah, MD A. Agarwal, MD S Boruah, MD M. Gohain, MD, S. Choudhury, MD
Discrepancy or transcription error if detected should be sent for correction

Patient Details : Mr. TIRKEY MANOJ PARICHIT | Male | 42Yr 2Mth 1Days

UHID : AHLG2.0000028323

Patient Location: AHC

Patient Identifier: APHCAH14370



DRN : 100049293

Completed on : 25-MAR-2023 10:47

Ref Doctor : Dr. Prabin Kumar Saikia

ECC

Impression

LEFTWARD AXIS

--- END OF THE REPORT ---

DR MÖITREYEE BARUAH
MBBS, PGDCC

Jr. Consultant Cardiologist
Apollo Hospitals, Guwahati
Unit: International Hospital

DEPARTMENT OF RADIOLOGY & IMAGING

- Division of Colour Doppler & Ultrasonography

Patient ID:	AHLG20000028323	Patient Name:	TIRKEY MANOJ PARICHIT
Age:	42 Years	Sex:	M
Accession Number:	2532023104247518	Modality:	DX
Study Date:	25-Mar-2023	Study:	Chest PA
Referring Physician:	Dr.PRABIN KUMAR SAIKIA		

CHEST PA VIEW

- No active parenchymal lesion is seen in the lung fields.
- Hilar shadows are normal.
- Cardiac size is normal.
- Hemidiaphragms are normal. CP angles are normal.
- Bony thorax is intact.

Sarmah

Date: 25-Mar-2023 11:56:24

S Hazarika, MD R. Baruah, DMRD P. Hatimota, MD R. Sarmah, MD A. Agarwal, MD S Boruah, MD M. Gohain, MD, S. Choudhury, MD
Discrepancy or transcription error if detected should be sent for correction