



**SHRI DASHABHUJA
X-RAY CLINIC**

Digital X-Ray (CR System) Available
OPG Facility Available

GANGAVATARANA, Ground Floor, Plot
No. 7, S. No. 42 A/1A/2F, Dashbhujia
Ganesh Colony, Near Dashbhujia
Ganesh Temple, Next to Mankar Dosa
Center, Karve Road, Pune. 411038.
Clinic : 2546 8187, 8308839383
Res : 2422 1359, 9822041859

Dr. LALIT P. PATHAK

M. D. Radiologist
Reg. No. 52382

Timing : 9.00 a.m. To 1.30 p.m.
4.30 p.m. To 8.30 p.m.
SUNDAY CLOSED

NAME: MR MUKESH KUMAR.

DATE: 24 7 2021.

REF BY: DR VIVEK NADKARNI.

X RAY CHEST PA VIEW.

Both the domes of the diaphragm are clear & at normal position.
The heart, the aorta, the mediastinum & the pulmonary vasculature
reveal no abnormality.
Lungs show no acute or active parenchymal pathology.
Pleural sinuses are clear on both sides.
There is no evidence of any hilar or mediastinal lymphadenopathy.
No pathology is evident in the thoracic bony cage &
the soft tissues.

CONCLUSION: NORMAL X RAY CHEST PA VIEW.

Dr. (Mrs.) Sangeeta V. Nadkarni
Consultant Pathologist (MD Path.)
Reg. No. 53839
Karve Road, Kothrud, Pune,
Ground Floor, Next to Mankar Kisan,
Karve Road, Kothrud, Pune-411038
Tel.: 8983777793 / 9763593646

CBCT, OPG & PORTABLE X-RAY FACILITY AVAILABLE

(P.T.O)

R

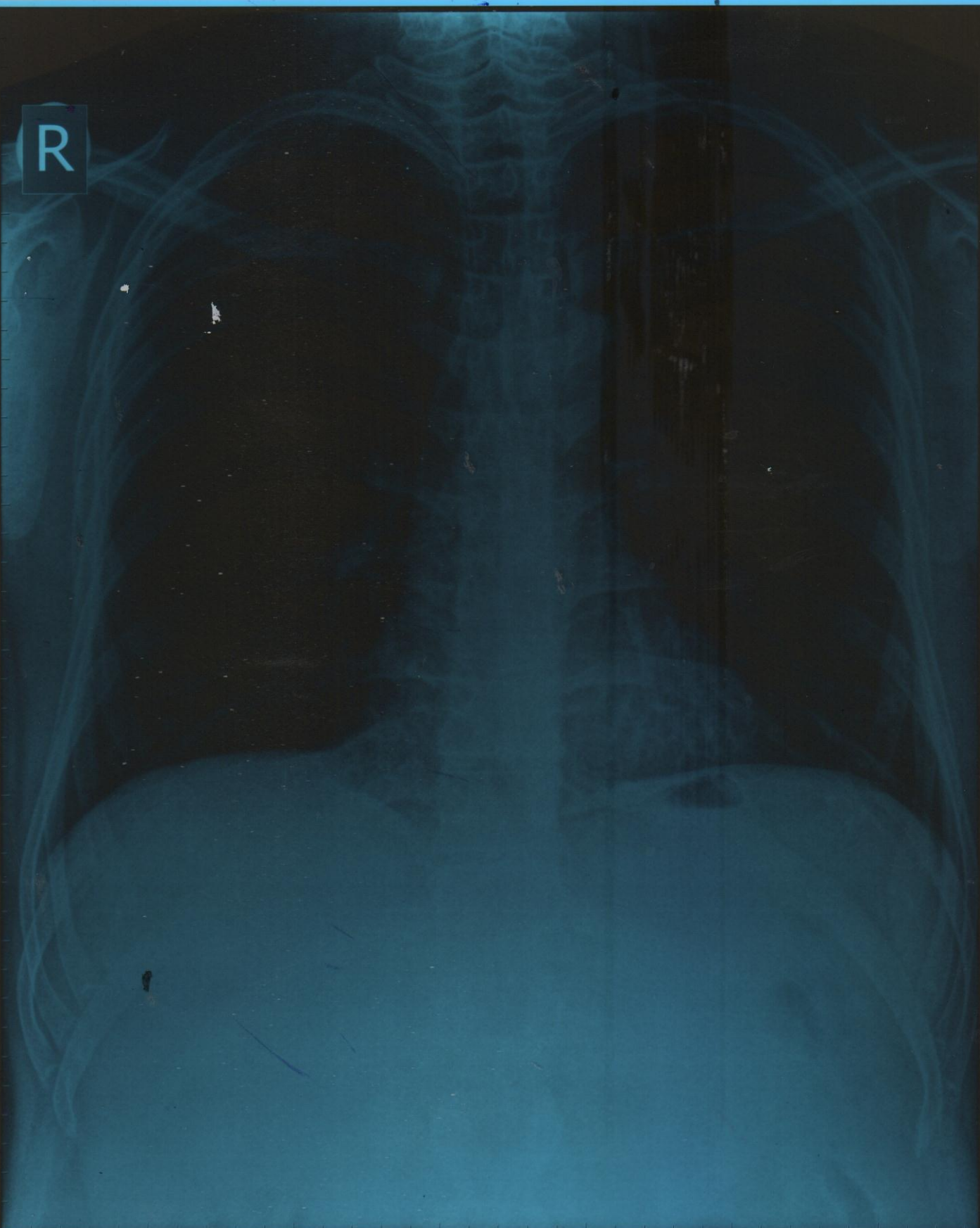

MUKESH KUMAR Male / 35 YRS

Chest PA

24/07/2021 12:46:31 PM

SHRI DASHABHUJA X-RAY CLINIC. PUNE. 020-25468187.