

HEALTH CHECKUP REPORT

Patient Name: JIGNESH PATEL
Age/Gender: 36/M
Reg. No: 383618
Package: MEDIWHEEL

DATE: 17/09/2022

COMPLAINTS (IF ANY):

- Asymptomatic

HISTORY OF HEALTH STATUS:

- hypertension

PRESENT MEDICATIONS:

- tab. Telmikind amh (1-0-0)(3 years)

HYPERSENSITIVITY TO ANY DRUG: No

PERSONAL HISTORY:

- Bowel : Regular
- Micturition : Normal
- Sleep : Adequate
- Appetite : Adequate

Diet : Veg
Habits : No
Physical Activity/Exercise: GYm

HISTORY OF ILLNESS (WITH PAST MEDICATIONS): No

FAMILY HISTORY:

- Mother : _ S/P PTCA

VITAL SIGNS:

- Height : 178 cms
- Weight : 87 Kgs

Pulse : 74/min.
B.P: 140/93mmHg

FOR OFFICE USE ONLY



PHYSICIAN CONSULTATION:

1) Clinical Impression

- Essential HT
- LVH in ECG

2) Recommendations

- Life style change as advised
- Healthy life style

(Dr. Rashmi Chovatia)

OPHTHALMO CONSULTATION:

RE

LE

Best corrected visual acuity

6/6

6/6

(Dr. Jignesh Shah)

DENTAL CONSULTATION:

Adv:

- Cleaning

(Dr. Parvin Chandarana)

Please take regular medicine as prescribed by the Doctor. (If given)

FOR OFFICE USE ONLY



Patient ID 317943
Patient Name Mr. JIGNESH PATEL
Gender/Age Female/36
Ref Doctor

Dt : 17/09/2022

FOR OFFICE USE ONLY

| Rx | Drug Name | Generic Name | Morning | Afternoon | Evening | Night | Duration |
|------|-----------------------|------------------------------------|---------|-----------|---------|-------|------------|
| Tab. | TELMIKIND AMH oral | TELMISAR+AMLODI+HY DROCHLOROTHI | 1 | 0 | 0 | 0 | Continue |
| Tab. | B-FOLCIN | FOLIC ACID | 1 | 0 | 0 | 0 | 3 Month(s) |

Dr. Rashmi Chovatia

4



| | |
|---------------------------------------|---------------------------------------|
| Reg. No : CIMS/A/2022/383618 | Visit No : HC/170922/7 [HCV] |
| Patient Name : MR. JIGNESHKUMAR PATEL | Age(Y-M-D)/Sex : 36 Y 3 M 1 D. / Male |
| Referring Doctor : Dr. CIMS DOCTOR | Doctor : |
| Ward/Room : | Bed : |

ORD/170922/427 Lab No : 2022141632 LSN : 918984 (Whole Blood) Sample Quality : Normal
 Collection Time : 17/09/2022 8:50:12 Arrival : 17/09/2022 9:08:12 Validation Time : 17/09/2022 11:46:18AM

FOR PATHOLOGY REPORTS ONLY

| | Result | Unit | Reference Range |
|---|--|----------|----------------------|
| CBC With ESR | | | |
| TOTAL COUNT | | | |
| Hemoglobin <i>(SLS Hemoglobin Detection method)</i> | 13.5 | g/dl | 13.5 - 18.0 g/dl |
| Total RBC Count <i>(Hydro Dynamic Focusing Method)</i> | 4.41 | mill/Cmm | 4.7 - 6.0 mill/Cmm |
| HCT <i>(Hydro Dynamic Focusing Method)</i> | 39.8 | % | 42 - 52 % |
| Total WBC Count <i>(Flow Cytometry)</i> | 5430 | /Cmm | 4000 - 10500 /Cmm |
| Platelet Count <i>(Hydro Dynamic Focusing Method)</i> | 275000 | /Cmm | 150000 - 450000 /Cmm |
| DIFFERENTIAL COUNT (by Flow Cytometry) | | | |
| Polymorphs | 52 | % | 40 - 70 % |
| Lymphocytes | 39 | % | 22 - 45 % |
| Eosinophils | 02 | % | 01 - 04 % |
| Monocytes | 07 | % | 01 - 06 % |
| Basophils | 00 | % | 00 - 01 % |
| Immature Granulocytes | 00 | % | 0 - 2 % |
| Smear Study | RBCs are Normochromic & Normocytic. Platelets are adequate in number. Malarial Parasites are not seen. No Premature cells are seen. | | |
| BLOOD INDICES (by Calculated Method) | | | |
| M.C.V | 90.2 | fl | 78 - 100 fl |
| M.C.H | 30.6 | pg | 27 - 31 pg |
| M.C.H.C | 33.9 | gm/dl | 32 - 36 gm/dl |
| RDW-CV | 12.1 | % | 11.5 - 14.0 % |

ESR (Red Cell Aggregation)



Dr. Shreya Patel
MD(Path)
Consultant Pathologist

Dr. Manisha Shah
MD (Path & Bact)
Consultant Pathologist
Reg. No. : G-15496

Dr. Jitendra Nayak
MD (Path)
Consultant Pathologist
Reg. No. : G-14786

Print By : ankita.rainout



| | |
|---------------------------------------|---------------------------------------|
| Reg. No : CIMS/A/2022/383618 | VisitNo : HC/170922/7 [HCV] |
| Patient Name : MR. JIGNESHKUMAR PATEL | Age(Y-M-D)/Sex : 36 Y 3 M 1 D. / Male |
| Referring Doctor : Dr. CIMS DOCTOR | Doctor : |
| Ward/Room : | Bed : |

ORD/170922/427 Lab No : 2022141632 LSN : 918984 (Whole Blood) Sample Quality : Normal
 Collection Time : 17/09/2022 8:50:12 Arrival : 17/09/2022 9:08:12 Validation Time : 17/09/2022 11:46:18AM

After One Hour 14 mm 0 - 10 mm

Blood Group Rh
 ABO
 Rh

"AB"
 POSITIVE

HbA1c (Glycosylated Haemoglobin)

TEST

HbA1c (Glyoco Hb)
 (Immuno Turbidimetric)

5.65

%

4.8-5.9% Normal

5.9-7.0% Good diabetic control

7.0-10.0% Fair diabetic control

>10.0% Poor diabetic control

Mean Plasma Glucose

123.7

mg/dL

80 - 140 mg/dL

*** END OF REPORT ***


 Dr. Shreya Patel
 MD(Path)

Consultant Pathologist

Dr. Manisha Shah
 MD (Path & Bact)
 Consultant Pathologist
 Reg. No. : G-15496

Dr. Jitendra Nayak
 MD (Path)
 Consultant Pathologist
 Reg. No. : G-14786

Print By : ankita.raibut



FOR PATHOLOGY REPORTS ONLY

| | |
|---------------------------------------|---------------------------------------|
| Reg. No : CIMS/A/2022/383618 | VisitNo : HC/170922/7 [HCV] |
| Patient Name : MR. JIGNESHKUMAR PATEL | Age(Y-M-D)/Sex : 36 Y 3 M 1 D. / Male |
| Referring Doctor : Dr. CIMS DOCTOR | Doctor |
| Ward/Room : | Bed |

ORD/170922/427 Lab No : 2022141633 LSN : 918984 (SERUM) Sample Quality : Normal
 Collection Time : 17/09/2022 8:50:12 Arrival : 17/09/2022 9:08:12 Validation Time : 17/09/2022 11:56:51AM

Liver Function Test

| | Result | Unit | Reference Range |
|--|--------|-------|-------------------|
| Alkaline Phosphatase (PNPP, AMP Buffer Method, Colorimetric) | 85.3 | U/L | 40 - 129 U/L |
| Billirubin | | | |
| Total Billirubin (Diazospecial Iazonium Iron with Blank) | 0.62 | mg/dL | 0.0 - 1.0 mg/dL |
| Direct Billirubin (Diazo, (Evelyn Malloy) with Blank) | 0.19 | mg/dL | 0.0 - 0.2 mg/dL |
| Indirect Billirubin (Calculated from Total and Direct Billirubin) | 0.4 | mg/dL | 0.0 - 0.8 mg/dL |
| SGPT (ALT) (IFCC without pyridoxal phosphate) | 21.5 | U/L | 0 - 41 U/L |
| SGOT (AST) (IFCC without pyridoxal 5 phosphate) | 17.8 | U/L | 0 - 40 U/L |
| Total Protein | | | |
| Total Proteins (Biuret Method) | 7.54 | gm/dl | 6.4 - 8.3 gm/dl |
| Albumin (Bromocresol Green Colorimetric) | 4.39 | gm/dl | 3.97 - 4.95 gm/dl |
| Globulin | 3.15 | gm/dl | 2.2 - 3.5 gm/dl |
| A/G Ratio | 1.39 | | 0.9 - 2.1 |

FOR PATHOLOGY REPORTS ON

Jan

Dr. Manisha Shah
MD (Path & Bact)
Consultant Pathologist
Reg. No. : G-15496

Dr. Jitendra Nayak
MD (Path)
Consultant Pathologist
Reg. No. : G-14786

Print By : ankita.raiput



| | |
|---------------------------------------|---------------------------------------|
| Reg. No : CIMS/A/2022/383618 | VisitNo : HC/170922/7 [HCV] |
| Patient Name : MR. JIGNESHKUMAR PATEL | Age(Y-M-D)/Sex : 36 Y 3 M 1 D. / Male |
| Referring Doctor : Dr. CIMS DOCTOR | Doctor : |
| Ward/Room : | Bed : |

ORD/170922/427 Lab No : 2022141633 LSN : 918984 (SERUM) Sample Quality : Normal
 Collection Time : 17/09/2022 8:50:12 Arrival : 17/09/2022 9:08:12 Validation Time : 17/09/2022 11:56:50AM

FOR PATHOLOGY REPORTS ONLY

| | Result | Unit | Reference Range |
|---|--------|---------------|------------------------|
| Creatinine (Buffered Jaffe Reaction Kinetic Compensated) | 0.86 | mg/dL | 0.7 - 1.2 mg/dL |
| Estimated GFR | 146.12 | mL/min/1.73m2 | 59 - 137 mL/min/1.73m2 |
| Fasting Glucose (Hexokinase) | 100.9 | mg/dL | 70 - 100 mg/dL |
| Thyroid Function Test | | | |
| TOTAL T3 (T3) * (Electrochemiluminescence Assay) | 0.96 | ng/ml | 0.846 - 2.02 ng/ml |
| TOTAL T4 (T4) * (Electrochemiluminescence Assay) | 7.64 | µg/dl | 5.13 - 14.06 µg/dl |
| TSH (Electrochemiluminescence Assay) | 2.52 | µIU/ml | 0.27 - 4.20 µIU/ml |
| Uric Acid (Uricase Colorimetric Enzymatic) | 6.8 | mg/dL | 3.4 - 7.0 mg/dL |

*** END OF REPORT ***

Jan

Dr. Manisha Shah
MD (Path & Bact)
Consultant Pathologist
Reg. No. : G-15496

Dr. Jitendra Nayak
MD (Path)
Consultant Pathologist
Reg. No. : G-14786

Print By : ankita.raibut





| | |
|---------------------------------------|---------------------------------------|
| Reg. No : CIMS/A/2022/383618 | VisitNo : HC/170922/7 [HCV] |
| Patient Name : MR. JIGNESHKUMAR PATEL | Age(Y-M-D)/Sex : 36 Y 3 M 1 D. / Male |
| Referring Doctor : Dr. CIMS DOCTOR | Doctor : |
| Ward/Room : | Bed : |

ORD/170922/427 Lab No : 2022141634 LSN : 918984 (SERUM) Sample Quality : Normal
 Collection Time : 17/09/2022 8:45:12 Arrival : 17/09/2022 9:10:12 Validation Time : 17/09/2022 11:58:44AM

FOR PATHOLOGY REPORTS ONLY

| | <u>Result</u> | <u>Unit</u> | <u>Reference Range</u> |
|--------------------------|---------------|-------------|------------------------|
| BUN * (Ureas with UV) | 6.9 | mg/dL | 6 - 20 mg/dL |

*** END OF REPORT ***

Ju

Dr. Manisha Shah
MD (Path & Bact)
Consultant Pathologist
Reg. No. : G-15496

Dr. Jitendra Nayak
MD (Path)
Consultant Pathologist
Reg. No. : G-14786

Print By : ankita.raiput



| | |
|---------------------------------------|---------------------------------------|
| Reg. No : CIMS/A/2022/383618 | Visit No : HC/170922/7 [HCV] |
| Patient Name : MR. JIGNESHKUMAR PATEL | Age(Y-M-D)/Sex : 36 Y 3 M 1 D. / Male |
| Referring Doctor : Dr. CIMS DOCTOR | Doctor : |
| Ward/Room : | Bed : |

ORD/170922/427 Lab No : 2022141633 LSN : 918984 (SERUM) Sample Quality : Normal
 Collection : 17/09/2022 8:50:12AM Arrival: 17/09/2022 9:09:51 Validation Time 17/09/2022 11:25:07

| Lipid Profile (With Direct LDL) | | | |
|---|---------------|-------------|--|
| | <u>Result</u> | <u>Unit</u> | <u>Reference Range</u> |
| Type of Sample | : Fasting | | |
| Cholesterol <i>(Enzymatic/Colorimetric, Cholesterol Oxidase, Esterase, Peroxidase Gen. 2)</i> | : 202.1 | mg/dL | Less than 160 mg/dl Excellent Less than 200 mg/dl Desirable 200-239 mg/dl Borderline High 240 mg/dl & over High |
| Triglyceride <i>(Enzymatic Colorimetric without Glycerol Blank without Serum Blank)</i> | : 123.9 | mg/dL | Less than 150 mg/dl Normal 150 - 199 mg/dl Borderline High 200-499 mg/dl High 500 mg/dl or greater Very High |
| H D L Cholesterol <i>(Direct Mearuse Homogenous Technique. Modified Enzymatic Colorimetric Gen. 3)</i> | : 39.4 | mg/dL | Less than 40 mg/dl Low 60 mg/dl or above Excellent |
| L D L Cholesterol (DIRECT) <i>(Homogenous Enzymatic colorimetric Assay)</i> | : 151.6 | mg/dL | Less than 80 mg/dl Excellent Less than 100 mg/dl Optimal 100 - 129 mg/dl Near or above optimal 130 - 159 mg/dl Borderline High 160 - 189 mg/dl High 190 mg/dl & above Very High |
| VLDL Cholesterol <i>(Calculated)</i> | : 24.78 | mg/dL | 15 - 30 mg% |
| Cholesterol/HDL Ratio <i>(Calculated)</i> | : 5.13 | | Normal upto 4.5 |

FOR PATOLOGICAL PURPOSES

Jan

Dr. Manisha Shah
MD (Path & Bact)
Consultant Pathologist
Reg. No. : G-15496

Dr. Jitendra Nayak
MD (Path)
Print By: ankita.rajput
Consultant Pathologist
Reg. No. : G-14786

Print Date/Time: 17/09/2022 12:58:15PM





| | |
|---------------------------------------|---------------------------------------|
| Reg. No : CIMS/A/2022/383618 | VisitNo : HC/170922/7 [HCV] |
| Patient Name : MR. JIGNESHKUMAR PATEL | Age(Y-M-D)/Sex : 36 Y 3 M 1 D. / Male |
| Referring Doctor : Dr. CIMS DOCTOR | Doctor : |
| Ward/Room : | Bed : |

ORD/170922/427 Lab No : 2022141633 LSN : 918984 (SERUM) Sample Quality : Normal
 Collection : 17/09/2022 8:50:12AM Arrival: 17/09/2022 9:09:51 Validation Time: 17/09/2022 11:25:07

LDL/HDL Ratio : 3.85 Less than 3.5
 (Calculated)

Remarks :
 *** END OF REPORT ***

FOR PATHOLOGY REPORTS

Jur

170922/427

Dr. Manisha Shah
 MD (Path & Bact)
 Consultant Pathologist
 Reg. No. : G-15496

Dr. Jitendra Nayak
 MD (Path)
 Print By: ankita.rajput
 Consultant Pathologist
 Reg. No. : G-14786

Print Date/Time: 17/09/2022 12:58:16PM


| | |
|---------------------------------------|---------------------------------------|
| Reg. No : CIMS/A/2022/383618 | VisitNo : HC/170922/7 [HCV] |
| Patient Name : MR. JIGNESHKUMAR PATEL | Age(Y-M-D)/Sex : 36 Y 3 M 1 D. / Male |
| Referring Doctor : Dr. CIMS DOCTOR | Doctor |
| Ward/Room : | Bed |

ORD/170922/427 Lab No : 2022141671 LSN : 918984 (Urine) Sample Quality : Normal
 Collection Time : 17/09/2022 9:50:05 Arrival : 17/09/2022 9:50:05 Validation Time : 17/09/2022 10:45:43AM

FOR PATHOLOGY REPORTS ONLY

| | Result | Unit | Reference Range |
|-------------------------------------|-------------|---------|-----------------|
| Urine R & M | | | |
| PHYSICAL EXAMINATION | | | |
| Quantity | 20 cc | | |
| Colour | Pale Yellow | | |
| Transparency | Clear | | |
| Reaction (QDS-10 Strip) | 6.0 | | |
| Sp. Gravity (QDS-10 Strip) | 1.015 | | 1.005 - 1.035 |
| CHEMICAL EXAMINATION | | | |
| U. Albumin (QDS-10 Strip/Manual) | Nil | | |
| U. Glucose (QDS-10 Strip/Manual) | Nil | | |
| U. Acetone (QDS-10 Strip/Manual) | Present (+) | | |
| BS/BP (QDS-10 Strip/Manual) | Absent | | |
| MICROSCOPIC EXAMINATION | | | |
| Pus Cell | Occasional | /H.P.F. | /H.P.F. |
| Red Blood Cell | Nil | /H.P.F. | /H.P.F. |
| Epithelial Cell | 1-2 | /H.P.F. | /H.P.F. |
| Cast | Not Seen | | |
| Crystals | Not Seen | | |
| Amorphous | Absent | | |
| Monilia | Absent | | |
| *** END OF REPORT *** | | | |



Dr. Shreya Patel
 MD(Path)
 Consultant Pathologist

Dr. Manisha Shah
 MD (Path & Bact)
 Consultant Pathologist
 Reg. No. : G-15496

Dr. Jitendra Nayak
 MD (Path)
 Consultant Pathologist
 Reg. No. : G-14786

Print By : ankita.rainuf





FOR ECHO / TMT REPORTS ONLY

ECHO Report

Dt : 17/09/2022

Patient Details

Patient ID 317943
Name Mr. JIGNESH PATEL
Age 36 Years
Gender Female
Blood Group
Referral Doctor

ECHO Identification Detail

Doctor Incharge Dr. VIPUL KAPOOR

Clinical Status Of Patient

ECHO Code RP

- Finding Description**
1. Normal cardiac chambers dimension.
 2. Normal LV systolic function, LVEF: 60 %.
 3. No RWMA.
 4. Normal LV diastolic function.
 5. All cardiac valves are structurally normal.
 6. Mild MR, Mild TR, Trivial PR, Trivial AR.
 7. No PAH, RVSP: 32 mmHg.
 8. Normal RV systolic function.
 9. No clot/vegetation/pericardial effusion.

Dr. VIPUL KAPOOR





| | |
|--------------------------------|------------------|
| Patient's Name : JIGNESH PATEL | Age, Sex : 36Y/M |
| Reg. No. (IP/OP): HC-383618 | Date : 7/09/2022 |
| Referred By Dr. : CIMS | |

Plain Skiagram of Chest PA Standing View:
(Serial No-5155)

Both lung fields appear normal.

No evidence of pleural effusion or pneumothorax is seen on either side.

Mediastinal shadow appears normal.

Heart size and aorta appear normal.

Domes of diaphragm appear normal.

Bones under view appears normal.

Kindly correlate clinically.

DR KIRTAN SHAH M.D., D.M.R.E
CONS. RADIOLOGIST

DR DEEPA SHAH M.D., D.M.R.E
CONS. RADIOLOGIST

DR UMA MEHTA D.M.R.D. F.R.C.R
CONS. RADIOLOGIST

DR NIMISH SHARMA D.M.R.D. (D.N.B.)
CONS. RADIOLOGIST

DR RAVINA CHAUHAN M.D. RADIODIAG.
CONS. RADIOLOGIST

DR YASH PATEL M.D., D.N.B.
CONS. RADIOLOGIST

DR SUNALI DESAI MD, DNB, DM, FRCR
CONS. RADIOLOGIST NEURORADIOLOGIST

Note: This is only a radiological impression and not the final diagnosis. All diagnostic modalities have their own limitations. Therefore radiological modality report should be interpreted in correlation with clinical and pathological findings.

FOR RADIOLOGY REPORTS ONLY



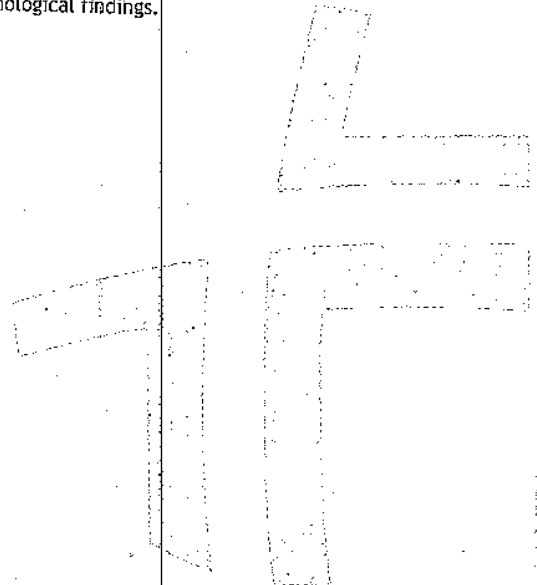

| | |
|--------------------------------|-------------------|
| Patient's Name : JIGNESH PATEL | Age, Sex : 36Y/M |
| Reg. No. (IP/OP): HC-383618 | Date : 17/09/2022 |
| Referred By Dr. : CIMS | |

USG OF ABDOMEN & PELVIS

LIVER: Liver shows bright echotexture and is normal in size. S/O Fatty liver (Grade-I). Presence of app. 27x18x19mm size well-defined hypoechoic lesion is seen in segment VII of right lobe of liver peripherally, likely hemangioma. No evidence of any other focal SOL or dilatation of IHBR seen. Porta hepatis appear normal.

GALLBLADDER: Gallbladder is contracted.

PANCREAS: Visualised pancreas appeared normal in size and echotexture. No focal lesion, mass or pancreatitis.

SPLEEN: Spleen appears normal in size and echotexture.

PARAAORTIC REGION: Aorta grossly appeared normal. No paraaortic lymphnodes seen.

KIDNEYS: Both kidneys appear normal in size, shape and in position. Cortex and collecting system of both kidneys appeared normal. No evidence of calculus or obstructive uropathy on either side.
Right kidney: 131x47mm. Left kidney: 116x50mm.

URINARY BLADDER: Bladder appeared normal. No calculus or mass lesion is seen.

PROSTATE: Prostate appears normal in size and echotexture.
 Size of prostate: 31x35x41mm. Volume: 23cc.

No evidence of free fluid or collection is seen in peritoneal spaces.
 Normal small bowel peristalsis noted.

COMMENTS: Appearance suggests

- > Fatty liver (Grade-I).
- > Hypoechoic lesion in segment VII, likely hemangioma.

Kindly correlate clinically.

DR KIRTAN SHAH M.D., D.M.R.E. CONS. RADIOLOGIST
 DR DEEPA SHAH M.D., D.M.R.E. CONS. RADIOLOGIST
 DR UMA MEHTA D.M.R.D. F.R.C.R D.M.R.D. (D.N.B.) CONS. RADIOLOGIST
 DR NIMISH SHARMA D.M.R.D. (D.N.B.) CONS. RADIOLOGIST
 DR RAVINA CHAUHAN M.D. RADIODIAG. CONS. RADIOLOGIST
 DR YASH PATEL M.D., D.N.B. CONS. RADIOLOGIST
 DR SUNALI DESAI MD, DNB, DM, FRCR CONS. RADIOLOGIST NEURORADIOLOGIST

Note: This is only a radiological impression and not the final diagnosis. All diagnostic modalities have their own limitations. Therefore radiological modality report should be interpreted in correlation with clinical and pathological findings.

FOR RADIOLOGY REPORTS ONLY



Rate 71 Age not entered, assumed to be 50 years old for purpose of ECG interpretation
 Sinus rhythm..... normal P axis, V-rate 50-99
 PR 148 Abnormal R-wave progression, early transition..... QRS area > 0 in V2
 QRS 87
 QT 381
 QTc 414

--AXIS--
 P 47
 QRS 66
 T 32

LVI

- OTHERWISE NORMAL ECG -

Unconfirmed Diagnosis

Name : MR. JIGNESH PATI
 Reg No : CIMS/A/2022/3836
 DoB/Sex 16/06/1986 /



Dev: Speed: 25 mm/sec Limb: 10 mm/mV Chest: 10.0 mm/mV

P 50.0 50-150 Hz W PH100B PCL P9

JUN 16 11:11 AM