

DAKSH HOSPITAL

396 - 397, Gandhi Nagar, Scheme No. 8, ALWAR -301001

Ref. No.

Date.....

MEDICAL EXAMINATION REPORT

Mediwheel (BOB)

Name: Mr. Vikas Khandelwal Age: 35 yrs Sex: Male Date: 23/12/2023

General Physical ExaminationHeight : 166 cm
Pulse : 78 /mt
Respiration : 18 /mtWeight : 85 kg
BP : 110/70 mm/hg
BMI : 30.8 kg/m²Systemic Exam:- NORMALDental Check up :- NORMALEye check-up :- NORMALSkin Check up:- NORMALENT Check up:- NORMALImpression:- * BMI.
* fatty liver grade IIRecommendation:- 1) Life style modification - Faith / Prad / Feet / Prad - Avoid
2) wt Reduction, diet - 5 Km foot walk
3)Dr. Mukesh Kumar Gupta
MD Gen. Medicine
Reg. No 5423/16262डॉ० मुकेश गुप्ता
M.D.F.C.C.S.
फिजिशियन एवं मधुमेह रोग विशेषज्ञ
दक्ष हॉस्पिटल, अलवर
रजि० नं०-5423/16262

Results

Run Date 23/12/2023 09:56:49 AM

Operator DAKSH

Last Name

Sample ID 5

First Name MR VIKAS KHANDELWAL

Department

Gender Male Age

Physician DR. MUKESH GUPTA M.D

Patient ID AUTO_PID18447

Type Man

Date of birth

Sample comments

			Range
RBC	4.97	10 ⁶ /μL	3.80 - 5.50
HGB	14.9	g/dL	13.0 - 17.0
HCT	45.8	%	39.0 - 52.0
MCV	92.2	μm ³	76.0 - 100.0
MCH	30.1	pg	26.0 - 34.0
MCHC	32.6	g/dL	32.0 - 35.0
RDW-CV	16.7	h %	11.0 - 16.0
RDW-SD	59.4	H μm ³	37.0 - 49.0



			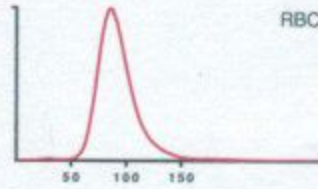 Range
PLT	383	10 ³ /μL	150 - 450
PCT	0.38	%	0.15 - 0.40
MPV	9.9	μm ³	8.0 - 11.0
PDW	16.1	μm ³	11.0 - 22.0
P-LCC	122	10 ³ /μL	44 - 140
P-LCR	31.9	%	18.0 - 50.0



			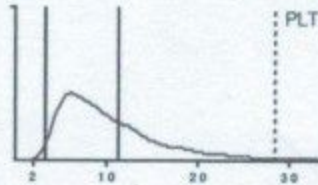 Range		Range
WBC	8.30	10 ³ /μL	3.50 - 10.00		
	#	Range	%	Range	
NEU	5.30	1.60 - 7.00	64.1	40.0 - 75.0	
LYM	2.52	1.00 - 3.00	30.6	20.0 - 45.0	
MON	0.21	0.20 - 0.80	2.6	2.0 - 10.0	
EOS	0.14	0.00 - 0.50	1.7	1.0 - 6.0	
BAS	0.08	0.00 - 0.15	1.0	0.0 - 1.0	
LIC	0.05	0.00 - 0.10	0.6	0.0 - 1.0	



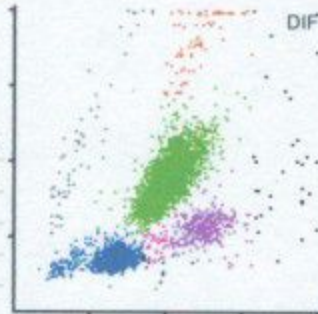

Signature

Dr. R.S. GUPTA
MD (Pathology) (MAHE)
RMC No. 7924/19778

Date :-23/12/2023

Name :- MR.VIKAS KHANDELWAL

Age & Sex :- 35Yrs/ male

Refd. :- Dr Mukesh Gupta M.D.

	TEST NAME	RESULT	REFERENCE RANGE	
	ESR	15	00 -20 mm/hrs	
	Blood Group & Rh Factor	O ⁺ POSITIVE		
	HbA1C	4.7	4 - 5.6%	
	Blood Sugar (F)	88.2	< 70 - 100 mg/dl	
	Blood Sugar (PP)	106.4	< 140 mg/dl	
	Urine Sugar (F)	NIL	-	
	Urine Sugar (PP)	NIL	-	
LIVER	S.Bilirubin Total	1.0	0.30 - 1.20 mg/dl	
	S.Bilirubin Direct	0.3	0.10 - 0.30 mg/dl	
	S.Bilirubin Indirect	0.7	0.30 - 0.90 mg/dl	
	S.G.O.T.	59 ✓	> 37 u/l	
	S.G.P.T.	75 ✓	> 40 u/l	
	S.Alk. Phosp.	199	80 - 306 u/l	
	G.G.T.	29	5 -40 u/l	
	Total Protein	6.7	6.5 - 8.5 gm/dl	
	Albumin	3.6	3.8 - 5.4 gm/dl	
	Globulin	3.1	2.3 - 3.5 gm/dl	
	A/G Ratio	1.1	-	
AST/ALT Ratio	0.7	-		
KIDNEY	Blood Urea	36.4	15 -45 mg/dl	
	S.Creatinine	1.1	0.60 - 1.30 mg/dl	
	BUN	18	6 -24 mg/dl	
	S.Uric Acid	5.0	M 3.1 - 7.0, F 2.5 - 5.6 mg/dl	
	BUN/Creatinine Ratio	16.3	-	
LIPID PROFILE	Total Cholesterol	150	Up to 200 mg/dl	
	S.HDL	44	30 - 70 mg/dl	
	S.LDL	82	Up to 170 mg/dl	
	S.VLDL	24	5.0 - 40 mg/dl	
	S. Triglycerides	120	Up to 170 mg/dl	
	LDL/HDL Ratio	1.8	-	
	Total Cholesterol/ HDL Ratio	3.4	-	
THYROID	T3	84.3	40 - 181 ng/dl	
	T4	7.2	4.6 - 10.5 µg/dl	
	TSH	2.30	0.30 - 5.0 mIU/l	
URINE EXAMINATION			<i>Microscopic Examination:</i>	
General/Chemical Examination:	Colour	Pale Yellow	RBC	Absent
	Reaction	Acidic	WBC	0 - 1
	Specific Gravity	QNS	Epithelial Cells	Absent
	Appearance	Clear	Cast	Absent
	Albumin	Nil	Crystal	Absent
	Sugar	Nil	Spermatozoa	Absent
			Amorphous Sediments	Absent
		Other	Absent	
X-RAY CHEST	NORMAL STUDY			
STOOL EXAMINATION			<i>Microscopic Examination:</i>	
General/Chemical Examination:			RBC	NIL
	Colour	BRONISH	WBC	NIL
	Consistency	SOLID	Ova & Parasites	NIL

Dr. R.S. GUPTA
MD (Pathology) (MAHE)
Doctor
RMC No. 9524/19778

TECHNOLOGIST

All investigation have their own limitations regarding the sensitivity & specificity of individual assay procedures, isolated laboratory investigations never confirm the final diagnosis of the disease. They only help in arriving at a diagnosis in conjunction with clinical presentation and other related investigations. Report is not valid for medico-legal purpose subject to ALWAR jurisdiction only.



दक्ष हॉस्पिटल

396, गाँधी नगर स्कीम नं.8, अलवर (राज०) ☎ 0144-2703340

Sonography / 2D Echo Cardiography / Doppler Report

Name: MR. VIKAS /M/35 YRS

Date: 23-Dec-23

BOB HEALTH CHECK UP

U.S.G. OF ABDOMEN & PELVIS

LIVER

Liver is **15.9 cm vertically** with **increase echogenicty**. Intra hepatic billiary radicals are not dilated.
No evidence of focal or diffuse lesion.

GALL BLADDER

Gall bladder is normally contracted, lumen appear clear.

PANCREAS

Pancreas is normal in size, shape & echo-texture.

SPLEEN

9.7 cm in size with normal shape & echo- texture.

BOTH KIDENY

Both kidney normal shape, size & echo texture. CMD maintained

PROSTATE is normal shape, size & echo texture..

URINARY BLADDER is **well distended**, visualized lumen appear clear.

Impression:- Grade II fatty liver

Please correlate clinically. USG accuracy is 95 % due to technical limitations as well as inaccuracies inherent in the laboratory and statistical analysis biological process.

This report is not valid for medico-legal cases.


Dr. Mahesh Kumar Gupta
SONOLOGIST
Physician & Sonologist
RM 5423/16262



"भ्रूण लिंग परीक्षण की शिकायत
104 टोल फ्री सेवा पर भी की
जा सकती है"

भ्रूण लिंग परीक्षण की शिकायत 104 टोल फ्री सेवा पर भी की जा सकती है।



दक्ष हॉस्पिटल

396, गाँधी नगर स्कीम नं.8, अलवर (राज०) ☎ 0144-2703340

Sonography / 2D Echo Cardiography / Doppler Report

2D/ ECHO REPORT

Name: - Mr Vikas

Age: - 35 Yrs

Date: - 23-Dec-23

Reg. No.: - Alw/2009/04
BOB health checkup

PROCEDURES:

M-MODE/2D/DOPPLER/COLOR/CONTRAST B.A.S. M²

MEASUREMENT:			DOPPLER:			
AOD	25	(20- 37mm)	NORMAL	NORMAL (cm/sec.)		
LA	29	(19- 40mm)	MV 0.5	(0.8- 1.3)	MR	No
AVO	18	(12- 25mm)	AV 1.4	(1.2- 1.8)	AR	No
RVDd.	15.5	(03- 09mm)	TV 0.6	(0.3- 0.8)	TR	No
			PV 0.8	(0.7- 1.1)	PR	No
LVDd	51	(37- 56mm)	MITRAL VALVE-			
LVDs	29.7	(22- 40mm)	AML	Normal		
IVS d	9	(06- 12mm)	PML	Normal		
IVS s	13.6		AORTIC VALVE			
PWd	4.5	(05- 10mm)	Normal			
LV FUNCTION			TV & PV are normal.			
M- E- S Separation	<0.9cm					
Minor	24.42%					
LV Ejection Fraction	72%	65 +/- 12%				

LV WALL MOTION: NO RWMA
ALL CARDIAC CHAMBERS ARE NORMAL
ALL VALVES ARE NORMAL
NO CLOT, VEGETATION, PERICARDIAL EFFUSION

FINAL DIAGNOSIS: NORMAL STUDY

Adv: - Follow up/ review at higher center for confirmation

Note:- Please Correlate clinically. Due to technical limitations as well as inaccuracies inherent in the laboratory and statistical analysis of biological process. Diagnostic accuracy of ECHO is up to 95% only.
Report is not valid for medico-legal purpose.

DR. MUKESH GUPTA
PHYSICIAN
Dr. Mukesh Kumar Gupta
Physician & Sonologist
RM 5423/16262



"भ्रूण लिंग परीक्षण की शिकायत
104 टोल फ्री सेवा पर भी की
जा सकती है"

भ्रूण लिंग परीक्षण की शिकायत 104 टोल फ्री सेवा पर भी की जा सकती है।

R

