

HEALTH CHECK UP

Name : Ritu Singh

Date : 10/02/2024

Age : 33/F

Sex : Male / Female

Marital status : Married / Single

PERSONAL HISTORY

Habits : Smoking / Tobacco & Snuff / Alcohol No

Drug allergy if any :

Medical : / No

Surgical :

Height 167 cm Weight 41 Kg. BP 126/80 Pulse

Vision : Rt. 136 Lt. 136 With Spectacles Rt. Lt.

Colour Vision : Normal / Abnormal Near Vision M/G BC

FAMILY HISTORY

Father Mother Siblings

CVS : Heart Sound Normal Murmurs Absent Thrills Absent

RS : Rate /mt Breath sounds Normal Adventitious Absent

ABDOMEN : Tenderness Absent Rigidity Absent Bowel sound Normal

Liver NAD Kidney NAD Hernia Absent

CNS : Cranial Nerves NAD Sensory System NAD Motor System NAD

ENT NAD

Remarks

Dr. Bharti Jeswani
MBBS

Dr. Seema Kale
MBBS, MD

Dr. S. K. Suri
MBBS

Dr. Meenakshi
MBBS

HOME SAMPLE COLLECTION FACILITY AVAILABLE

NAME: MS RITU SINGH
REF

AGE: 33 / Sex / F
DATE 10/02/2024

ECHO ADULT (COLOUR DOPPLER)

DIMENSIONS			NORMAL	DIMENSIONS			NORMAL
Ao (ed)	27.0 mm		(1.5 cm/m ²)	IVS (Ed)	08.0 mm		(0.6-1.2cm)
LA (es)	29.0 mm		(1.5 cm/m ²)	LVPW (Ed)	08.0 mm		(.6-1.1cm)
RVID (ed)	Normal		(0.9cm/m ²)	EF	60.0 %		(0.62-0.85)
LVID (ed)	42.0 mm		(2.6-3.4 cm/m ²)	FS	30.0		
LVID (es)	27.0 mm						

MORPHOLOGICAL DATA

Mitral Valve Normal

Interatrial Septum Normal

Aortic Valve Normal

Interventricular Septum Normal

Tricuspid Valve Normal

Pulmonary Artery Normal

Pulmonary Valve Normal

Aorta Normal

Right Ventricle Normal

Right Atrium Normal

Left Ventricle Normal

Left Atrium Normal

Pericardium Normal

Colour Doppler TRACE TR, NO PAH, IVC NORMAL, LV DIASTOLIC FUNCTION NORMAL.

Wall motion Normal

IMPRESSION : NORMAL STUDY


DR SEEMA KALE MD
SEN. (PHYSICIAN)

• CLINICAL CORRELATION IS ESSENTIAL FOR FINAL DIAGNOSIS. • IF THE TESTS RESULTS ARE UNEXPECTED PLEASE CONTACT THE LABORATORY.
• ALL THE CONGENITAL ANAMOLIES IN THE FETUS MAY NOT BE DIAGNOSED IN ULTRASONOGRAPHY. • THIS REPORT IS NOT VALID FOR MEDICOLEGAL PURPOSE.

Licensee : Bharti Medicare Pvt. Ltd. The Apollo Clinic, C-70, Major Sudesh Kumar Marg, Opp. Madhav Park, Near Main Market, Rajouri Garden, New Delhi-110 027
Phone : (011) 2591 8222 / 8333 / 8444, 9811061009, E-mail : rajourigarden@theapolloclinic.com, Website : www.apolloclinicrajourigarden.com

MSME UAM NO. : DI 11E0021521



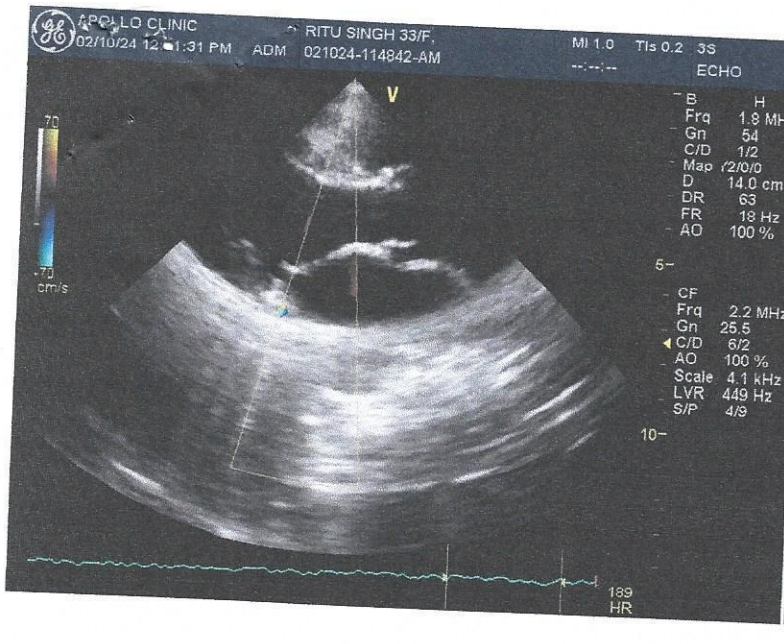

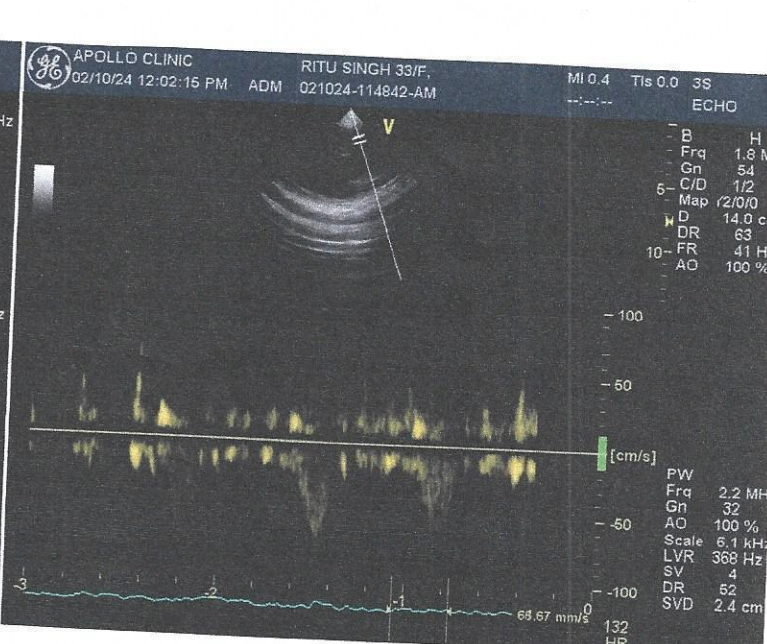

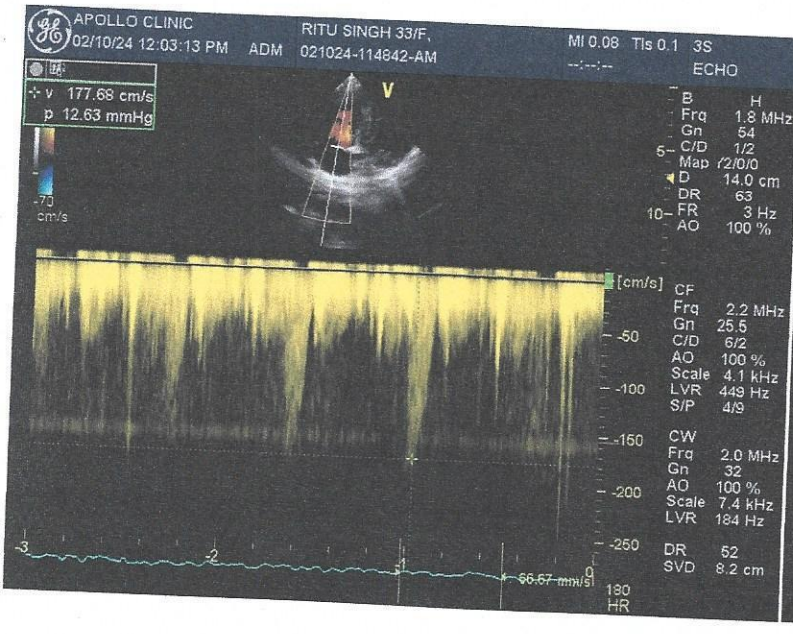

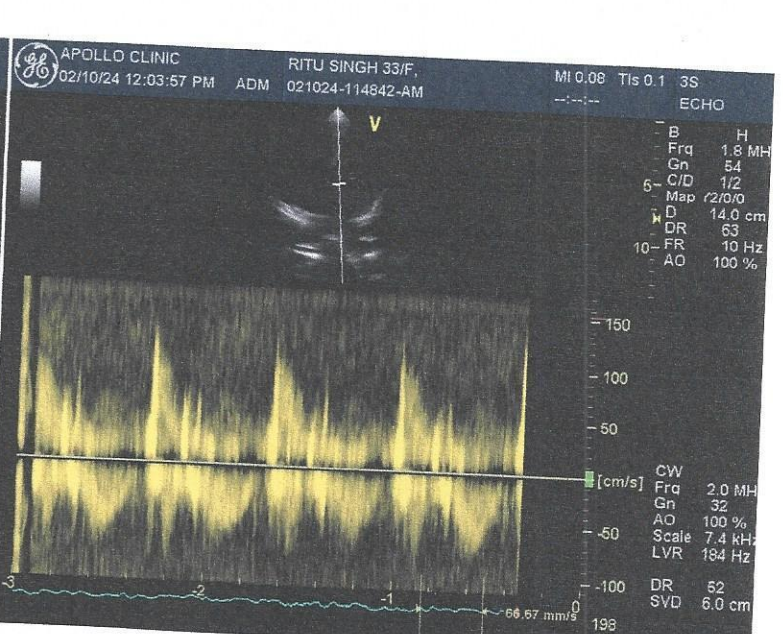

10-Feb-2024 01:00:59 ritu singh
33 Years Female

PageWriter 300pi

Rate 61 . NORMAL SINUS RHYTHM, RATE 61 normal P axis
PR 137 PR, rate & rhythm
QRSD 87
QT 351
QTc 353

--Axis--
P 61
QRS 66
T 57



NORMAL ECG

Unconfirmed diagnosis.



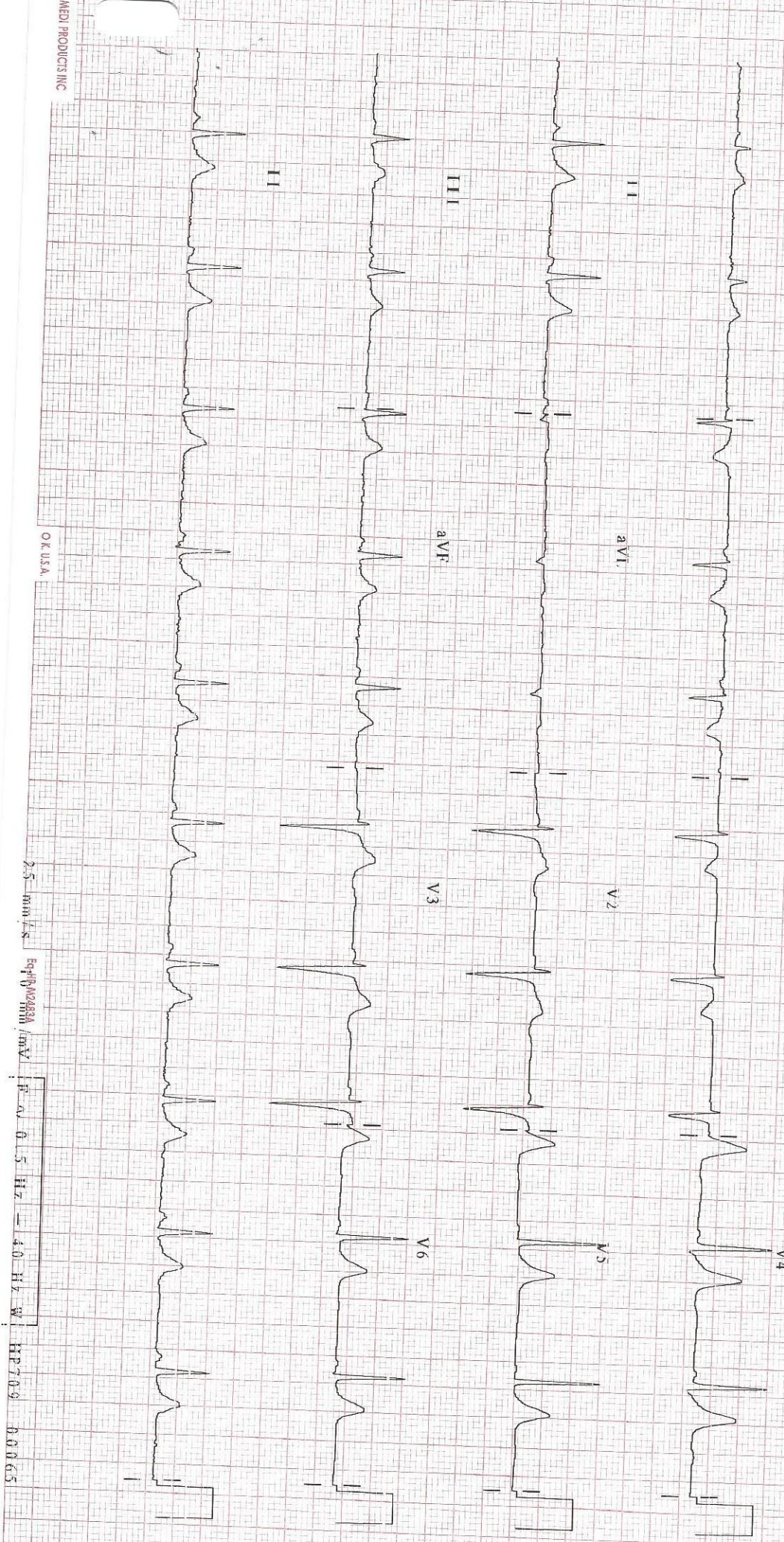

MEDI PRODUCTS INC

OK USA

2.5 mm/s

Eq-R0A0483A

mm/mV

P

AV

0.5

Hz

4.0

Hz

W

HP709

00005

Patient Name : Mrs. Ritu Singh
UHID/MR No. : FRAJ.0000241994
Visit Date : 10-02-2024 09:30
Sample Collected on : 10-02-2024 09:51
Ref Doctor : SELF
Emp/Auth/TPA ID : 432434
Sponsor Name : MEDIWHEELS HEALTH CARE

Age / Gender : 33Y/Female
OP Visit No : FRAJOPV117549
Reported on : 10-02-2024 13:29
Specimen : Whole Blood (Edta)
Pres Doctor: :

DEPARTMENT OF LABORATORY MEDICINE

TEST NAME	RESULT	BIOLOGICAL REFERENCE INTERVALS	UNITS
COMPLETE BLOOD COUNT			
Hb (Haemoglobin) Method: Non Cyanide	11.1	11 - 15	gm/dl
PCV/Haematocrit Method: RBC pulse height detect	33.5*	36 - 46	%
ESR Method: Westergren's Method	10	0 - 20	mm/1st Hr
TLC Method: DC Detection Method	5100	4000 - 10000	/cumm.
RBC COUNT Method: DC Detection Method	3.9	3.8 - 4.8	Million/cmm
PLATELET COUNT Method: DC Detection Method	1.87	1.5 - 4.1	lakh/cumm.
MCV Method: Derived	85.9	77 - 98	fl
MCH Method: Derived	28.5	27 - 32	pg
MCHC Method: Derived	33.2	31.5 - 34.5	gm/dl
NEUTROPHIL Method: Microscopy	57	40 - 70	%
LYMPHOCYTE Method: Microscopy	35	20 - 40	%
EOSINOPHIL Method: Microscopy	06	1.0 - 6.0	%
MONOCYTE Method: Microscopy	02	2.0 - 10.0	%
BLOOD GROUP AND RH TYPE			
ABO Group	A		
RH	Negative		

End of the report

Results are to be correlated clinically

Lab Technician / Technologist
Yogita

Dr. Prashant Purwar
MBBS, DCP
Consultant Pathologist

• CLINICAL CORRELATION IS ESSENTIAL FOR FINAL DIAGNOSIS. • IF THE TESTS RESULTS ARE UNEXPECTED PLEASE CONTACT THE LABORATORY.
 • ALL THE CONGENITAL ANOMALIES IN THE FETUS MAY NOT BE DIAGNOSED IN ULTRASONOGRAPHY. • THIS REPORT IS NOT VALID FOR MEDICOLEGAL PURPOSE.

Patient Name : Mrs. Ritu Singh
UHID/MR No. : FRAJ.0000241994
Visit Date : 10-02-2024 09:30
Sample Collected on : 10-02-2024 09:51
Ref Doctor : SELF
Emp/Auth/TPA ID : 432434
Sponsor Name : MEDIWHEELS HEALTH CARE

Age / Gender : 33Y/Female
OP Visit No : FRAJOPV117549
Reported on : 10-02-2024 15:47
Specimen : Whole Blood (Edta)
Pres Doctor:

DEPARTMENT OF LABORATORY MEDICINE

TEST NAME	RESULT	BIOLOGICAL REFERENCE INTERVALS	UNITS
GLUCOSE - (FASTING)			
GLUCOSE - (FASTING) Method: (GOD-POD)	92	70 - 110	mg/dL
GLUCOSE - (POST PRANDIAL)			
GLUCOSE - (POST PRANDIAL) Method: (GOD-POD)	104	70-140	mg/dl
GLYCOSYLATED HEMOGLOBIN (HBA1C)			
GLYCOSYLATED HEMOGLOBIN (HBA1C) - WHOLE BLOOD Method: BORONATE AFFINITY	5.1	4.2 - 6.0	%
LIPID PROFILE TEST (PACKAGE)			
CHOLESTEROL Method: CHOD - PAP	195	Desirable < 200 Borderline High : 200-239 High : > 240	mg/dl
Triglyceride Method: GPO-PAP	83	50-200	mg/dl
HDL Method: DIRECT	60.1	30 - 70	mg/dl
LDL Method: DIRECT	118.3*	60 - 100	mg/dl
VLDL Method: Calculated	16.6	<40	mg/dl
CHOLESTEROL / HDL RATIO Method: Calculated.	3.2	0 - 4.5	
Thyroid Profile 2(Free T4, Free T3 And TSH)			
Serum FT3	3.9	3.2 - 5.9	pmol/l
Serum FT4	13.8	10.6 - 21.0	pmol/l
Serum TSH	1.4	0.38 - 5.0	uIU/ml

End of the report

Results are to be correlated clinically

Lab Technician / Technologist
Yogita

Dr. Prashant Purwar
MBBS, DCP

Consultant Pathologist

• CLINICAL CORRELATION IS ESSENTIAL FOR FINAL DIAGNOSIS. • IF THE TESTS RESULTS ARE UNEXPECTED PLEASE CONTACT THE LABORATORY.
 • ALL THE CONGENITAL ANAMOLIES IN THE FETUS MAY NOT BE DIAGNOSED IN ULTRASONOGRAPHY. • THIS REPORT IS NOT VALID FOR MEDICOLEGAL PURPOSE.

Licensee : Bharti Medicare Pvt. Ltd., The Apollo Clinic, C-70, Major Sudesh Kumar Marg, Opp. Madhav Park, Near Main Market, Rajouri Garden, New Delhi-110 027
 Phone : (011) 2591 8222 / 8333 / 8444, 9811061009, E-mail : rajourigarden@theapolloclicnic.com, Website : www.apolloclinicrajourigarden.com

Patient Name : Mrs. Ritu Singh
UHID/MR No. : FRAJ.0000241994
Visit Date : 10-02-2024 09:30
Sample Collected on : 10-02-2024 09:51
Ref Doctor : SELF
Emp/Auth/TPA ID : 432434
Sponsor Name : MEDIWHEELS HEALTH CARE

Age / Gender : 33Y/Female
OP Visit No : FRAJOPV117549
Reported on : 10-02-2024 15:48
Specimen : Serum
Pres Doctor: :

DEPARTMENT OF LABORATORY MEDICINE

TEST NAME	RESULT	BIOLOGICAL REFERENCE INTERVALS	UNITS
LIVER FUNCTION TEST (PACKAGE)			
BILIRUBIN - TOTAL Method: Jendrassik	0.45	0.1 - 1.3	mg/dl
Bilirubin (Direct)-Serum Method: Diazo.	0.12	0 - 0.3	mg/dl
A/G Method: Calculated	1.4	1.0 - 2.0	
BILIRUBIN - INDIRECT. Method: Calculated.	0.33	<1.1	
SGOT /AST Method: IFCC (With P5P)	32.6	0 - 35	U/L
SGPT/ALT Method: IFCC (With P5P)	35.7	0 - 45	U/L
ALKALINE PHOSPHATE Method: AMP BUFFER	59.1	30 - 117	U/L
GGT. Method: SZAZ	11.8	10 - 50	U/L
TOTAL PROTEIN Method: Biuret	7.7	5.8-8.0	g/dl
ALBUMIN Method: BCG	4.6	3.7-5.2	g/dl
GLOBULIN Method: Calculated	3.1	2.5 - 3.5	mg/dL

End of the report

Results are to be correlated clinically

Lab Technician / Technologist
Yogita

Dr. Prashant Purwar
MBBS, DCP
Consultant Pathologist

• CLINICAL CORRELATION IS ESSENTIAL FOR FINAL DIAGNOSIS. • IF THE TESTS RESULTS ARE UNEXPECTED PLEASE CONTACT THE LABORATORY.
 • ALL THE CONGENITAL ANAMOLIES IN THE FETUS MAY NOT BE DIAGNOSED IN ULTRASONOGRAPHY. • THIS REPORT IS NOT VALID FOR MEDICOLEGAL PURPOSE.

Licensed : Bharti Medicare Pvt. Ltd. The Apollo Clinic, C-70, Major Sudesh Kumar Marg, Opp. Madhav Park, Near Main Market, Rajouri Garden, New Delhi-110 027
 Phone : (011) 2591 8222 / 8333 / 8444, 9811061009, E-mail : rajourigarden@theapolloclicin.com, Website : www.apolloclicinrajourigarden.com

Patient Name : Mrs. Ritu Singh
UHID/MR No. : FRAJ.0000241994
Visit Date : 10-02-2024 09:30
Sample Collected on : 10-02-2024 09:51
Ref Doctor : SELF
Emp/Auth/TPA ID : 432434
Sponsor Name : MEDIWHEELS HEALTH CARE

Age / Gender : 33Y/Female
OP Visit No : FRAJOPV117549
Reported on : 10-02-2024 15:48
Specimen : Serum
Pres Doctor: :


DEPARTMENT OF LABORATORY MEDICINE

TEST NAME	RESULT	BIOLOGICAL REFERENCE INTERVALS	UNITS
KFT - RENAL PROFILE-SERUM			
UREA Method: Urease	15.7	10-50	mg/dl
Creatinine Method: Jaffe	0.97	0.5 - 1.3	mg/dl
Uric Acid Method: Uricase	2.9	2.6 - 6	mg/dl
Sodium(Na) Method: ISE	141.1	136 - 142	mmol/L
Potassium(K) Method: ISE	4.2	3.8 - 5.0	mmol/L
Chloride(Cl) Method: ISE	101.9	95 - 103	mmol/L
Calcium Method: OCP	9.5	9.2 - 11.0	mg/dl
Phosphorus Method: Molybdate UV	3.3	2.3 - 4.7	mg/dl

End of the report

Results are to be correlated clinically

Lab Technician / Technologist
Yogita


Dr. Prashant Purwar
MBBS, DCP
Consultant Pathologist

• CLINICAL CORRELATION IS ESSENTIAL FOR FINAL DIAGNOSIS. • IF THE TESTS RESULTS ARE UNEXPECTED PLEASE CONTACT THE LABORATORY.
 • ALL THE CONGENITAL ANAMOLIES IN THE FETUS MAY NOT BE DIAGNOSED IN ULTRASONOGRAPHY. • THIS REPORT IS NOT VALID FOR MEDICOLEGAL PURPOSE.

Licensee : Bharti Medicare Pvt. Ltd. The Apollo Clinic, C-70, Major Sudesh Kumar Marg, Opp. Madhav Park, Near Main Market, Rajouri Garden, New Delhi-110 027
 Phone : (011) 2591 8222 / 8333 / 8444, 9811061009, E-mail : rajourigarden@theapolloclinic.com, Website : www.apolloclinicrajourigarden.com

Patient Name : Mrs. Ritu Singh
UHID/MR No. : FRAJ.0000241994
Visit Date : 10-02-2024 09:30
Sample Collected on : 10-02-2024 09:51
Ref Doctor : SELF
Emp/Auth/TPA ID : 432434
Sponsor Name : MEDIWHEELS HEALTH CARE

Age / Gender : 33Y/Female
OP Visit No : FRAJOPV117549
Reported on : 10-02-2024 15:20
Specimen : Urine
Pres Doctor: :

DEPARTMENT OF LABORATORY MEDICINE

URINE ROUTINE EXAMINATION


URINE EXAMINATION TEST REPORT

Test Name	Observed Value	Unit	Reference Range
Urine R/M Examination			
Quantity	30	ml.	
Colour	Pale Yellow		Pale Yellow
Transparency	Clear		Clear
Urine Specific Gravity	1.020		1.005 - 1.030
Dipstick			
pH	6.0		5.5 - 7.5
Dipstick / pH paper			
Chemical Examination			
Protein	Nil		Nil
Dipstick/Heat & acetic acid			Nil
Sugar	Nil		Nil
Dipstick/Benedicts reagent			Nil
Microscopic Examination			
Pus Cells	1-2		1-2
RBC'S	Nil	/HPF	Nil
Casts	Nil	/HPF	Nil
Crystals	Nil	/HPF	Nil
Epithelial Cells	1-2		1-2
Bacteria	Nil	/HPF	Nil

End of the report

Results are to be correlated clinically

Lab Technician / Technologist
 Dr_Prashant


 Dr. Prashant Purwar
 MBBS, DCP
 Consultant Pathologist

• CLINICAL CORRELATION IS ESSENTIAL FOR FINAL DIAGNOSIS. • IF THE TESTS RESULTS ARE UNEXPECTED PLEASE CONTACT THE LABORATORY.
 • ALL THE CONGENITAL ANOMOLIES IN THE FETUS MAY NOT BE DIAGNOSED IN ULTRASONOGRAPHY. • THIS REPORT IS NOT VALID FOR MEDICOLEGAL PURPOSE.

Licensee : Bharti Medicare Pvt. Ltd. The Apollo Clinic, C-70, Major Sudesh Kumar Marg, Opp. Madhav Park, Near Main Market, Rajouri Garden, New Delhi-110 027.
 Phone : (011) 2591 8222 / 8333 / 8444, 9811061009, E-mail : rajourigarden@theapolloclinic.com, Website : www.apolloclinicrajourigarden.com

MSME UAM NO : DI 1150021524

Patient Name	: Mrs. Ritu Singh	MR No	: FRAJ.0000241994
Age/Sex	: 33 Y/F	Visit No	: FRAJOPV117549
Pres Doctor	:	Bill Date	:10-02-2024 09:33
Ref.by	: SELF	Report Date	: 10-02-2024 10:55

X-RAY CHEST PA VIEW

- Both lungs fields do not show any active parenchymal lesion.
- Both costophrenic angles are normal.
- B/L hila appear normal in size & density.
- Both domes of diaphragm are normal.
- Cardiac silhouette appears normal.
- Visualised soft tissues and bony cage appear normal.

IMPRESSION:- NORMAL STUDY.

To be correlate clinically.

Dr. Manish Kumar
Consultant Radiologist.