



NAME	MRS SARITA SHARMA	AGE	51 Y/F
REFD. BY.	HEALTH CHECK UP	DATE	23.02.23

**Ultrasound Examination of Breasts:**

US examination of both breasts was performed using a high frequency probe.

On US both breasts show the normal appearances of adult breasts.  
Normal echogenic adipose tissue is seen. The glandular elements are normal.  
The fibrous tissue stroma is well defined.  
No evidence of any SOL or abnormal calcification seen.  
No evidence of any abscess seen.  
Areolar and axillary regions are normal.

**NORMAL STUDY.**

Regards.

**Dr Mukesh Koshal MD (Rad-diag)**  
Regn. No. DMC 10407

**Facilities Available**

- Multispeciality Hospital - 24 Hours Emergency - X-Ray/ ECG/ Ultrasound/ CT Scan - Dental - Fully Equipped Operation Theatre  
- Fully Functional Lab - 24/7 Casualty/ ICU-Nursery 24/7 Pharmacy - Labour Room - All Speciality OPD - Laproscopic Surgery -  
ECHO - Plastic Surgery



<b>NAME</b>	<b>MRS SARITA SHARMA</b>	<b>AGE</b>	<b>51 Y/F</b>
<b>REFD. BY.</b>	<b>HEALTH CHECK UP</b>	<b>DATE</b>	<b>23.02.23</b>

### Ultrasound Examination of Whole Abdomen & Pelvis :

**Liver:** Liver shows normal parenchymal echotexture. No focal SOL is seen in liver. IHBR & portal radicles are normal.

**Gallbladder:** Gallbladder shows normal anechoic pattern. No evidence of cholecystitis or cholelithiasis seen. Common bile duct is normal in course & caliber.

**Pancreas:** Pancreas shows normal size & echotexture.

**Spleen:** Spleen shows normal size, outline & echotexture.

**Kidneys:** Kidneys show normal size, shape, position & echotexture. No calculus, hydronephrosis or SOL is seen in kidneys. Cortico- medullary differentiation and cortical thickness is normal on both sides.

No supra- renal mass seen.

Great abdominal vessels are normal.

Domes of diaphragm are seen to move normally & synchronously in respiration. No infra- or supradiaphragmatic collection seen.

No ascites or pericardial effusion seen.

No para aortic lymph nodes seen.

**Urinary bladder:** Urinary bladder shows normal anechoic pattern. No calculus, SOL or diverticulum seen.

**Uterus:** Uterus & adnexa are normal.

Regards.

**Dr Mukesh Koshal MD. ( Rad- diag)**

Regn. No. DMC 10407

### Facilities Available

R

SARITA 51 Y/F P-1181756  
RADIO HEART CARE 1218. HIRMAN 01147 PH 2011196

CHEST PA 23 Feb/2023 11:06 AM





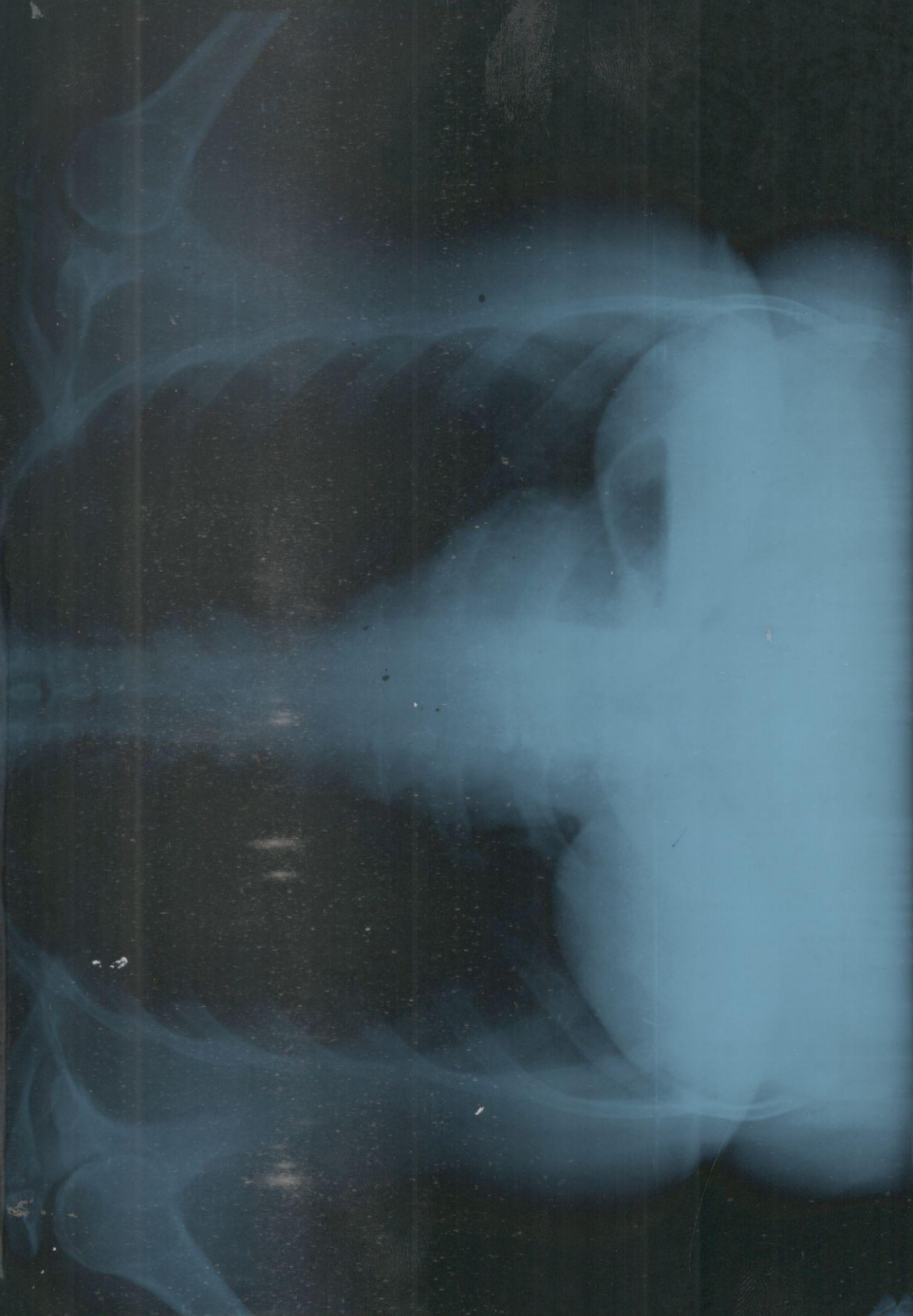

UHID	PT181756	LAB No.	XRY2209937
Name	Mrs. SARITA	Regn. No.	GEN2239762
Age / Sex	51 Yrs / F	Receiving Dt/Time	23/Feb/2023 11:06
		Reporting Dt/Time	23/Feb/2023 11:28 AM



**XRAY**

CHEST (PA)

Both lung fields are normal.

Cp angles are clear.

Hila are normal...

Heart size appears within normal limits.

Soft tissue shadows and bony thorax are normal.

Advised....please correlate clinically.

\*\*\*\*\* END OF REPORT \*\*\*\*\*

*(Signature)*  
 DR. K.K. SINHA  
 M.B.B.S., D.M.R.D.  
 SENIOR CONSULTANT  
 Reg. No. 25437 (DMC)

DR. RAJESH MALHOTRA  
 MBBS, MD (RADIOLOGY)  
 CONSULTANT RADIOLOGY  
 Reg.No.DMC9299

DR. T. K VOHRA  
 MD (RADIODIAGNOSIS)  
 SENIOR CONSULTANT  
 Reg. No. 3272 (DMC)

DR. MUKESH KOSHAL  
 MBBS, MD (RADIOLOGY)  
 CONSULTANT RADIOLOGY  
 Reg.No.DMC10407

**Facilities Available**

- Multispeciality Hospital - 24 Hours Emergency - X-Ray/ ECG/ Ultrasound/ CT Scan - Dental - Fully Equipped Operation Theatre
- Fully Functional Lab - 24/7 Casualty/ ICU-Nursery 24/7 Pharmacy - Labour Room - All Speciality OPD - Laproscopic Surgery
- ECHO - Plastic Surgery