

Patient's name : SAVITAKUMARI  
Referred by : Self  
Date : 12/02/2022  
Patient's Id : SZ152

Age/Sex : 33 Years/Female  
Reg. No : 7185  
Mobile : 8588059297  
Ref ID. :

**Fitness Certificate**

GENERAL EXAMINATION

Height (cms) : 153

Weight (kgs) : 53.6

Blood Pressure : 124/80 mmHg

Pulse : 87/Min

No Clubbing/Cynosis/Pallor/Pedel Oedem

Systemic Examination:

Cardio vascular System - S1,S2 Normal, No Murmur

Respiratory system - AEBE

Central Nervous System - No FND

Abdomen - Soft, Non Tender, No Organomegaly

----- End of Report -----

This is an electronically authenticated report.

Note:((LL-Very Low, L-Low, HH-Very High)

Approved On : 14/02/2022 13:48:00

Generated On : 14/02/2022 13:56



Dr Jinen M Shah  
DNB (Medicine) FCCS (USA)





*[Handwritten signature]*

Dr. Jindan M. Shah  
DMD (Medicine) FCCS (USA)  
Reg. No. G-20893



Patient's name : SAVITAKUMARI  
 Referred by : Self  
 Date : 12/02/2022  
 Patient's Id : SZ152

Age/Sex : 33 Years/Female  
 Reg. No : 7185  
 Mobile : 8588059297  
 Ref ID. :

## HEMOGRAM REPORT

Performed on 5-Part Fully Auto Hematology Analyzer SIEMENS ADVIA 2120i)

Test	Result	Unit	Biological Reference Interval
Sample Type:	EDTA		
Haemoglobin:	13.0	gm/dl.	12.5 - 16.0
Total WBC Count:	9500	/microlitre	4000 - 10500
Platelets Count:	373000	/microlitre	1,50,000 - 4,50,000
Differential Count:			
Neutrophils:	65	%	40-80
Lymphocytes:	32	%	20-40
Eosinophils:	02	%	Upto 6
Monocytes:	01	%	2-10
Basophils:	00	%	<1-2
RBC indices:			
RBC Count:	4.77	*10 <sup>6</sup> /microL	3.8 - 4.8
HCT:	40.4	%	36 - 46
MCV:	84.7	fL	83 - 101
MCH:	27.3	pg	27-32
MCHC:	32.2	%	31.5-34.5
RDW:	12.7	%	11.6 - 14.0
Erythrocytes Sedimentation Rate(ESR): (By AUTO ESR-10, USA)			
ESR 1st Hr:	02	mm	2 - 20 mm in 1Hr.
Thick Smear Preparation:			
Haemoparasite:	Malarial parasites are not seen.		
Peripheral Smear Examination:			
RBCs:	Normocytic & Normochromic.		
Platelet:	Platelet adequate & normal on smear.		

This is an electronically authenticated report.  
 Note:((LL-Very Low, L-Low, HH-Very High)

*J. Panchal*  
 Dr. Jaimin Panchal  
 MBBS,MD(Pathology)

Patient's name : SAVITAKUMARI  
Referred by : Self  
Date : 12/02/2022  
Patient's Id : SZ152

Age/Sex : 33 Years/Female  
Reg. No : 7185  
Mobile : 8588059297  
Ref ID. :

Approved On : 12/02/2022 17:56:00  
Generated On : 12/02/2022 18:05



Patient's name : SAVITAKUMARI  
Referred by : Self  
Date : 12/02/2022  
Patient's Id : SZ152

Age/Sex : 33 Years/Female  
Reg. No : 7185  
Mobile : 8588059297  
Ref ID. :

### BLOOD GLUCOSE LEVEL

Test	Result	Unit	Biological Reference Interval
Sample Type:	Flouride		
Fasting Blood Glucose (Hexokinase) Collection Time:	91.3	mg/dl	70-110
Collection Time:			
Post Prandial Blood Glucose (2 Hrs) (Hexokinase)	97.8	mg/dl	80-140

Tests Performed on Fully Auto DRY Chemistry Analyzer VITROS-250

Dr. Jaimin Panchal

MBBS, MD(Pathology)



End of Report

This is an electronically authenticated report.  
Note: (LL-Very Low, L-Low, HH-Very High)

Approved On : 12/02/2022 18:26:00  
Generated On : 14/02/2022 13:03

Patient's name : SAVITAKUMARI  
 Referred by : Self  
 Date : 12/02/2022  
 Patient's Id : SZ152

Age/Sex : 33 Years/Female  
 Reg. No : 7185  
 Mobile : 8588059297  
 Ref ID. :

## LIPID PROFILE

(Performed on Semi Auto Chemistry Analyzer BeneSphera)

Test	Result	Unit	Biological Reference Interval
Sample Type: Fasting Serum			
<b>S.Cholesterol</b> (Oxidase Peroxidase)	186	mg/dL	< 200 Desirable 200-239 Boderline High > 240 High
<b>S.HDLC (Direct)</b> (Phosphotungsstic Acid)	41.0	mg/dL	< 40 Low > 60 High
<b>S.Triglyceride</b> (GPO-POD)	91.7	mg/dL	< 150 mg/dl Normal 150-199 Boderline High 200-499 High > 500 Very High
<b>S.VLDL</b> (Calculated)	18.34	mg/dL	10-40 Normal
<b>S.LDLC</b> (Calculated)	126.66	mg/dL	< 100 Optimal 100-129 Near to above optimal 130-159 Boderline high 160-189 High >190 Very High
<b>S.Cholesterol / HDLC Ratio</b> (Calculated)	4.54		< 4 Normal 4-6 Borderline 6-8 Risklevel > 8 High Risk
<b>S.LDLC / HDLC Ratio</b> (Calculated)	3.09		< 3 Normal 3-4 Borderline 4-6 Risk Level > 6 High Risk
<b>Cholesterol / HDLC Ratio</b> (Calculated)	4.54		< 3.5 Normal
<b>Triglyceride / HDLC Ratio</b> (Calculated)	2.24		< 2 Normal > 4 Risk Level > 6 High Risk
<b>Non HDLC</b> (Calculated)	145		< 130 Normal 130 - 159 Near Normal 160 - 189 Borderline 190 - 219 Risklevel > 220 High Risk



*J. Panchal*  
 Dr. Jaimin Panchal  
 MBBS, MD(Pathology)

This is an electronically authenticated report.  
 Note: (LL-Very Low, L-Low, HH-Very High)

Approved On : 12/02/2022 17:56:00  
 Generated On : 12/02/2022 18:05

Patient's name : SAVITAKUMARI  
Referred by : Self  
Date : 12/02/2022  
Patient's Id : SZ152

Age/Sex : 33 Years/Female  
Reg. No : 7185  
Mobile : 8588059297  
Ref ID. :

**LIVER FUNCTION TEST**

(Performed on Fully Auto DRY Chemistry Analyzer VITROS-250)

Test	Result	Unit	Biological Reference Interval
Sample Type: Serum			
<b>S.Bilirubin</b>			
Total Bilirubin (Azobilirubin)	0.59	mg/dl	0 - 1.2
Conjugated Bilirubin (Dual Wavelength spectrophotometric)	0.10	mg/dl	0 - 0.4
Unconjugated Bilirubin (Dual Wavelength spectrophotometric)	0.49	mg/dl	0.0 - 1.1
<b>S.G.P.T. (ALT)</b> (Kinetic with Pyridoxal 5-Phosphate)	18.4	IU/L	0 - 49
<b>S.G.O.T. (AST)</b> (Kinetic with Pyridoxal 5-Phosphate)	22.7	IU/L	Up to 46
<b>S.ALP</b> (Alkaline Phosphatase) (4-Nitrophenyl phosphate)	229.1	U/L	64 - 306
<b>S.Protein</b>			
Total Protein (Biuret)	7.27	gm/dl	6.3 - 8.2
Albumin (BCG)	4.79	gm/dl	3.5 - 5.2
Globulin (Calculated)	2.48	gm/dl	1.9 - 3.5
Albumin Globulin Ratio	1.93		
<b>S.GammaGT</b> (L-Gamma Glutamyl 4-Nitroanalido)	28.4	IU/L	12-43



*J.P. Panchal*

Dr. Jaimin Panchal

MBBS,MD(Pathology)

This is an electronically authenticated report.  
Note:((LL-Very Low, L-Low, HH-Very High)

Approved On : 12/02/2022 17:56:00  
Generated On : 12/02/2022 18:05

Patient's name : SAVITAKUMARI  
Referred by : Self  
Date : 12/02/2022  
Patient's Id : SZ152

Age/Sex : 33 Years/Female  
Reg. No : 7185  
Mobile : 8588059297  
Ref ID. :

**BLOOD GROUP**

Sample Type: EDTA  
ABO Group : "O"  
Rh Type : Positive

**RENAL FUNCTION TEST**

(Performed on Fully Auto DRY Chemistry Analyzer VITROS-250)

Test	Result	Unit	Biological Reference Interval
Sample Type: Serum			
<b>S.Urea</b> (Urease with indicator dye)	14.50	mg/dl	Male: 19.6-43.6 Female: 15.2-37.0
<b>S.Creatinine</b> (Enzymatic)	0.55	mg/dL	0.55 - 1.30
<b>S.Uric Acid</b> (Uricase)	3.71	mg/dL	Male: 3.5-8.5 Female: 2.5-6.2

**SERUM LDH LEVEL**

Test	Result	Unit	Biological Reference Interval
Sample Type:	Serum		
<b>LDH Activity</b> ( Lactate Dehydrogenase ): Pyruvate to lactate Kinetic Method	162.80	U/L	120 - 246

# Tests Performed on Fully Auto DRY Chemistry Analyzer VITROS-250



*J. Panchal*

Dr. Jaimin Panchal  
MBBS, MD(Pathology)

This is an electronically authenticated report.  
Note:((LL-Very Low, L-Low, HH-Very High)

Approved On : 12/02/2022 17:56:00  
Generated On : 12/02/2022 18:05



Patient's name : SAVITAKUMARI  
Referred by : Self  
Date : 12/02/2022  
Patient's Id : SZ152

Age/Sex : 33 Years/Female  
Reg. No : 7185  
Mobile : 8588059297  
Ref ID. :

**GLYCOSYLATED HAEMOGLOBIN (HbA1C) ESTIMATION**

Test	Result	Unit	Biological Reference Interval
Sample Type: EDTA			
Glycosylated Haemoglobin (HbA1C)	5.60	%	Pre-Diabetic (Adult): 5.7 - 6.4 Diabetic (Adult): >6.5 Therapeutic goal for glycemic control: <7.0
Mean Blood Glucose Level (An average of 2 -3 Months)	114.02		

Method : HPLC on D-10, Bio-Rad,USA

**INTERPRETATION:**

- \* Blood sample can be drawn at any time. Fasting is not required.
- \* Reflects average blood sugar levels for the 2 to 3 months period before the test.
- \* Provides information for evaluating diabetic treatment modalities and tracks control of blood glucose of particular value in diabetic children, diabetics in whom the renal threshold for glucose is abnormal, unstable insulin dependent diabetics where blood sugars vary markedly from day to day.
- \* High value in poorly controlled DM and moves towards normal in patients with optimal control.



*J. Panchal*

Dr. Jaimin Panchal  
MBBS, MD(Pathology)

This is an electronically authenticated report.  
Note:((LL-Very Low, L-Low, HH-Very High)

Approved On : 12/02/2022 17:56:00  
Generated On : 12/02/2022 18:05

Patient's name : SAVITAKUMARI  
Referred by : Self  
Date : 12/02/2022  
Patient's Id : SZ152

Age/Sex : 33 Years/Female  
Reg. No : 7185  
Mobile : 8588059297  
Ref ID. :

### THYROID FUNCTION TEST

(by CLIA on SIEMENS ADVIA Centaur XP)

Test	Result	Unit	Biological Reference Interval
Sample Type: Serum			
S.T3 (Total Triiodothyronine by CLIA)	1.22	ng/mL	1 - 23 Months: 1.17 - 2.39 2 - 12 Years: 1.05 - 2.07 13 - 20 Years: 0.86 - 1.92 Adult: 0.6 - 1.81
S.T4 (Total Thyroxine by CLIA)	10.50	mcg/dL	3.2 - 12.6
S.TSH (Thyroid Stimulating Hormone by CLIA)	1.612	microU/mL	0 - 12 Yrs: 0.77 - 5.64 12-19 Yrs: 0.75-3.69 19-100 Yrs: 0.35 -5.50



Dr. Jaimin Panchal  
MBBS, MD (Pathology)

This is an electronically authenticated report.  
Note: (LL-Very Low, L-Low, HH-Very High)

Approved On : 12/02/2022 17:56:00  
Generated On : 12/02/2022 18:06

Patient's name : SAVITAKUMARI  
Referred by : Self  
Date : 12/02/2022  
Patient's Id : SZ152

Age/Sex : 33 Years/Female  
Reg. No : 7185  
Mobile : 8588059297  
Ref ID. :

**URINE ROUTINE ANALYSIS**

Sample Type: Fresh Urine

**Physical Examination**

(Naked Eye Observation)

	Result	Biological Ref. Value
Amount	20 ml	>10 ml
Colour	Pale Yellow	Pale Yellow
Appearance	Clear	Clear

**Chemical Examination**

pH (Dip stick )	5	4.5-8.0
Specific Gravity (Bromothymol Blue)	1.005	1.002-1.030
Albumin (Tetrabromophenol)	Absent	Absent
Glucose (Specific Glucose Oxidase/Peroxidase)	Absent	Absent
Bilirubin (Azo coupling reaction)	Absent	Absent
Acetone (Sodium Nitroprusside Reaction)	Absent	Absent
Urobilinogen (Modified Ehrlich Reaction)	Absent	Absent
Nitrites (Diazotization Reaction)	Absent	Absent

**Microscopic Examination**

(After centrifugation at 1500 RPM for 10min./hpf)

Pus Cells(WBCs)	1 - 2	Absent
Red Blood Cells(RBCs)	Occasional	Absent
Epithelial cells	Occasional	
T.Vaginials	Absent	Absent
Spermatozoa	Absent	Absent
Casts	Absent	Absent
Crystals	Absent	Absent
Amorphous Material	Absent	Absent



*J. Panchal*

Dr. Jaimin Panchal

MBBS,MD(Pathology)

This is an electronically authenticated report.  
Note:((LL-Very Low, L-Low, HH-Very High)

Approved On : 12/02/2022 17:56:00  
Generated On : 12/02/2022 18:06

Patient's name : SAVITAKUMARI  
Referred by : Self  
Date : 12/02/2022  
Patient's Id : SZ152

Age/Sex : 33 Years/Female  
Reg. No : 7185  
Mobile : 8588059297  
Ref ID. :

**Electrocardiogram**

**Findings**

Normal Sinus Rhythm.

Within Normal Limit.

----- End of Report -----



Dr Jinen M Shah  
DNB (Medicine) FCCS (USA)

This is an electronically authenticated report.  
Note:((LL-Very Low, L-Low, HH-Very High)

Approved On : 14/02/2022 8:57:00 AM  
Generated On : 14/02/2022 09:21



Savita  
Kumari  
39  
33 years  
153 cm / 54 kg  
Female

HR 87/min  
Axis: P 36°  
Intervals: RR 692 ms, QRS 49°, T 2°  
P 114 ms, PR 114 ms, QRS 70 ms, QT 428 ms, QTc 516 ms (Bazett)  
P (I1) 0.10 mV, S (V1) -0.46 mV, R (V5) 0.99 mV, Sokol. 1.68 mV



25 mm/s  
10 mm/mV  
SCHILLER  
0.05-25 Hz F50 SSF 585 12.02.2022 12:36:48  
CURVOIS HEALTHCARE  
BI-107m/rev 1.04 P

<b>Patient's name</b> : SAVITAKUMARI	<b>Age/Sex</b> : 33 Years/Female
<b>Referred by</b> : Self	<b>Reg. No</b> : 7185
<b>Date</b> : 12/02/2022	<b>Mobile</b> : 8588059297
<b>Patient's Id</b> : SZ152	<b>Ref ID.</b> :

**2D Echo Colour Doppler**

**OBSERVATION:**

2 D Echo and color flow studies were done in long and short axis, apical and Sub coastal views.

1. Normal LV size. No RWMA at rest.
2. Normal RV and RA. No Concentric LVH.
3. All Four valves are structurally normal.
4. Good LV systolic function. LVEF = 60%.
5. Normal LV Compliance.
6. Trivial TR. Mild MR. No AR.
7. No PAH.
8. Intact IAS and IVS.
9. No Clot, No Vegetation.
10. No pericardial effusion.

**CONCLUSION**

1. Normal LV size with Good LV systolic function.
2. No Concentric LVH . Normal LV Compliance
3. Trivial TR with No PAH. Mild MR. No AR
4. No RWMA at rest.

**This echo doesn't rule out any kind of congenital cardiac anomalies.**

----- End of Report -----

This is an electronically authenticated report.  
Note:(LL-Very Low, L-Low, HH-Very High)

  
Dr Jinen M Shah  
DNB (Medicine)FCCS (USA)

Approved On : 14/02/2022 8:57:00 AM  
Generated On : 14/02/2022 09:21



Patient's name : SAVITAKUMARI  
Referred by : Self  
Date : 12/02/2022  
Patient's Id : SZ152

Age/Sex : 33 Years/Female  
Reg. No : 7185  
Mobile : 8588059297  
Ref ID. :

**X RAY CHEST PA**

Both lung fields appear clear.

No evidence of any active infiltrations or consolidation.

Cardiac size appears within normal limits.

Both costo-phrenic angles appear free of fluid.

Both domes of diaphragm appear normal.

**COMMENT: No significant abnormality is detected.**

----- End of Report -----

*atulpatel*

**Dr. Atul Patel**

MD Radio-Dignosis

This is an electronically authenticated report.

Note:((LL-Very Low, L-Low, HH-Very High)

Approved On : 12/02/2022 5:30:00 PM

Generated On : 12/02/2022 17:30



Patient's name : SAVITAKUMARI  
Referred by : Self  
Date : 12/02/2022  
Patient's Id : SZ152

Age/Sex : 33 Years/Female  
Reg. No : 7185  
Mobile : 8588059297  
Ref ID. :

**USG ABDOMEN**

Liver appears normal in size , show homogenous parenchymal echo. No evidence of focal solid or cystic lesion seen. No evidence of dilatation of intra-hepatic biliary or portal radicals. PV is normal in caliber.

Gall bladder is normally distended. No evidence of calculus or mass seen. Gall bladder wall thickness appears normal.

Pancreas Visualized portion appears normal in size and echopattern. No evidence of focal lesions.

Spleen appears normal in size & echopattern. No evidence of focal lesions.

Both kidney are normal in size, shape and position. C.M. differentiation on both sides is maintained. No evidence of hydronephrosis, calculus or solid mass seen.

Urinary bladder contour is normal, no calculus or wall thickening seen.

Uterus show small fibroid with calcification. End.echo is 8 mm.  
No adnexal mass is seen.

No evidence of free fluid in peritoneal cavity.  
No evidence of para-aortic lymph adenopathy.  
No evidence of dilated small bowel loops,

**COMMENTS :**

Uterus show small fibroid with calcification. End.echo is 8 mm.

----- End of Report -----

*Atul Patel*

**Dr. Atul Patel**

MD Radio-Dignosis

This is an electronically authenticated report.  
Note:((LL-Very Low, L-Low, HH-Very High)

Approved On : 12/02/2022 5:31:00 PM  
Generated On : 12/02/2022 17:31





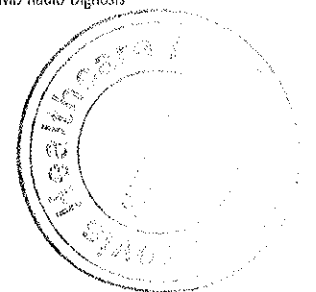

**Patient's name** : SAVITAKUMARI  
**Referred by** : Self  
**Date** : 12/02/2022  
**Patient's Id** : SZ152

**Age/Sex** : 33 Years/Female  
**Reg. No** : 7185  
**Mobile** : 8588059297  
**Ref ID.** :

## Eye Check - Up

### RIGHT EYE

SP: -0.50  
CY: -0.50  
AX: 159

### LEFT EYE

SP: -0.50  
CY: -0.50  
AX: 10

	<b>Without Glasses</b>	<b>With Glasses</b>
<b>Right Eye</b>	6/5	N.A
<b>Left Eye</b>	6/5	N.A

**Near Vision:** Right Eye -N/6, Left Eye - N/6

**Fundus Examination:** Within Normal Limits.

**Colour Vision:** Normal

**Comments:** Normal

Dr.Kejal Patel  
MB,DO(Ophth)

Approved On : 14/02/2022 9:04:00 AM  
Generated On : 14/02/2022 09:21

CLIENT NAME: - SAVITA KUMARI.

AGE:- 33Y/ F

DATE:-12/02/2022.

## AUDIOGRAM



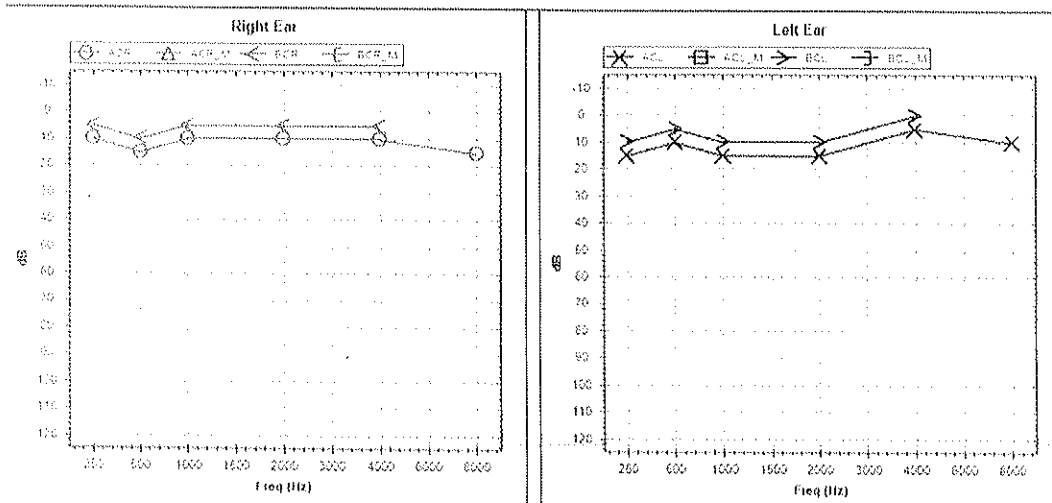

EAR	MODE	Air Conduction		Bone Conduction		Colour Code	Threshold In dB	RIGHT	LEFT
		Masked	UnMasked	Masked	UnMasked				
RIGHT		□	X	□	>	Blue	AIR CONDUCTION	10.5	11
LEFT		Δ	O	□	<	Red	BONE CONDUCTION		
NO RESPONSE. Add ↓ below the respective symbols							SPEECH		

Comments:- Bilateral Hearing Sensitivity Within Normal Limits.

