

Name : Mr. K HARINATH REDDY Address : blr Plan : ARCOFEMI MEDIWHEEL MALE AHC CREDIT PAN INDIA OP AGREEMENT	Age : 32 Y Sex : M	UHID :CBAS.0000091228  OP Number :CBASOPV99272 Bill No :CBAS-OCR-60401 Date : 17.01.2024 08:03
---	---	--

Sno	Service Type/ServiceName	Department
1	ARCOFEMI - MEDIWHEEL - FULL BODY ANNUAL PLUS MALE - 2D ECHO - PAN INDIA - FY2324	
✓ 1	GAMMA GLUTAMYL TRANSFERASE (GGT)	
✓ 2	2D ECHO	
✓ 3	LIVER FUNCTION TEST (LFT)	
✓ 4	GLUCOSE, FASTING	
✓ 5	HEMOGRAM + PERIPHERAL SMEAR	
✓ 6	DIET CONSULTATION	
✓ 7	COMPLETE URINE EXAMINATION	
✓ 8	URINE GLUCOSE (POST PRANDIAL)	
✓ 9	PERIPHERAL SMEAR	
✓ 10	ECG	
✓ 11	RENAL PROFILE/RENAL FUNCTION TEST (RFT/KFT)	
✓ 12	DENTAL CONSULTATION	
✓ 13	GLUCOSE, POST PRANDIAL (PP), 2 HOURS (POST MEAL)	
✓ 14	URINE GLUCOSE (FASTING)	
✓ 15	HbA1c, GLYCATED HEMOGLOBIN	
✓ 16	X-RAY CHEST PA	
✓ 17	ENT CONSULTATION	
✓ 18	FITNESS BY GENERAL PHYSICIAN	
✓ 19	BLOOD GROUP ABO AND RH FACTOR	
✓ 20	LIPID PROFILE	
✓ 21	BODY MASS INDEX (BMI)	
✓ 22	OPHTHAL BY GENERAL PHYSICIAN	
✓ 23	ULTRASOUND - WHOLE ABDOMEN R5	
✓ 24	THYROID PROFILE (TOTAL T3, TOTAL T4, TSH)	

Dental → (10)
 physio → (8)

HT → 169cm
 WT → 69.4kg
 HIP → 80cm
 WID → 89cm
 B.P → 110/75
 PR → 61

ECHOCARDIOGRAPHY REPORT

Name: MR HARINATH REDDY Age: 32 YEARS

GENDER: MALE

Consultant: Dr.VISHAL KUMAR.H. Date : 17/01/2024

Findings

2D Echo cardiography

Chambers

- Left Ventricle: Normal, No RWMA'S,
- Left Atrium: Normal
- Right Ventricle: Normal
- Right Atrium: Normal

Septa

- IVS: Intact
- IAS: Intact

Valves

- Mitral Valve: AML DOMING
- Tricuspid Valve: Normal
- Aortic Valve: Tricuspid, Normal Mobility
- Pulmonary Valve: Normal

Great Vessels

- Aorta: Normal
- Pulmonary Artery: Normal

Pericardium: Normal

Doppler echocardiography

Mitral Valve	E	0.78	m/sec	A	0.42	m/sec	TRIVAL MR
Tricuspid Valve	E	0.46	m/sec	A	0.28	m/sec	No TR
Aortic Valve	Vmax	1.06	m/sec				NO AR
Pulmonary Valve	Vmax	0.86	m/sec				No PR
astolic Dysfunction							

P	Parameter	Observed Value	Normal Range	
A	Aorta	2.9	2.6-3.6	cm
LI	left Atrium	3.1	2.7-3.8	cm
A	Aortic Cusp Separation	1.5	1.4-1.7	cm
II	IVS - Diastole	0.8	0.9-1.1	cm
L	left Ventricle-Diastole	4.3	4.2-5.9	cm
P	Posterior wall-Diastole	0.9	0.9-1.1	cm
I	IVS-Systole	1.1	1.3-1.5	cm
LL	left Ventricle-Systole	2.6	2.1-4.0	cm
P	Posterior wall-Systole	1.1	1.3-1.5	cm
E	Ejection Fraction	60	≥ 50	%
F	Fractional shortening	30	≥ 20	%
R	Right Ventricle	2.4	2.0-3.3	cm

Impression

- Normal Sized Cardiac Chambers
- No RWMA,S
- normal LV and RV Systolic Function, LVEF 60%
- Normal valves
- No Pericardial Effusion/Vegetation/Clot
- **GRADE 1 LVDD**

DR. VISHAL KUMAR .H
CLINICAL CARDIOLOGIST

Date: IST: 2024-01-17 09:27:08
Personal Details
UHID: 01P3FGAT6RZ0Q8N
PatientID: 88999
Name: MR K HARINATH R
Age: 32
Gender: Male
Mobile: 55427668646473

Pre-Existing Medical-
Conditions

Vitals

Measurements
HR: 58 BPM
PR: 136 ms
PD: 119 ms
QRS: 91 ms
QRS Axis: 21 deg
QT/QTc: 395/388 ms

Interpretation

Normal sinus rhythm
Normal axis

Author:
je
Dr. Yogesh
MD, DNB, I
Reg No- K

This trace is generated by Kardioscreens: Cloud-Connected, Portable, Digital, 6-12 Lead Scalable ECG Platform from MEDRIX

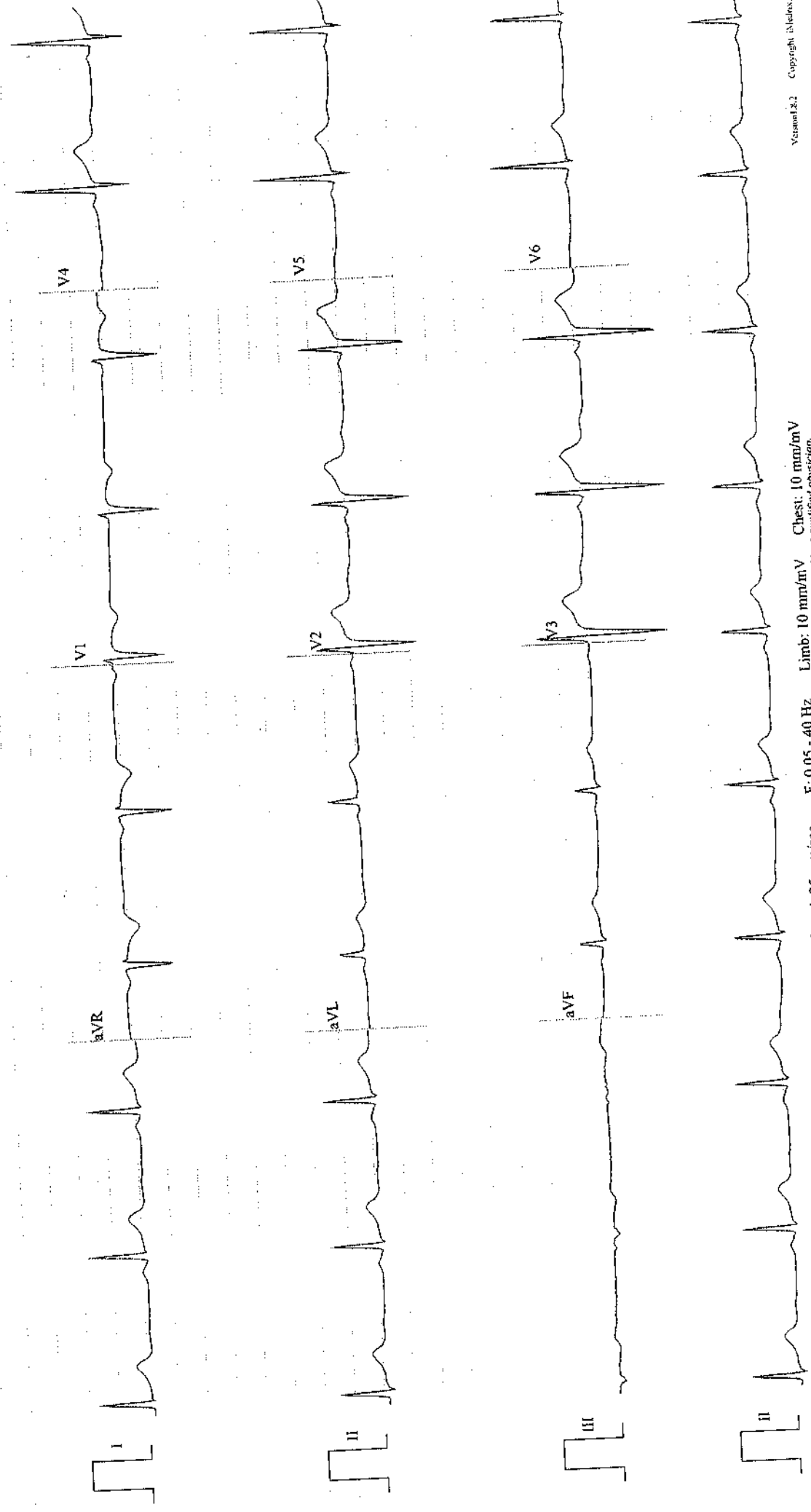

Speed: 25 mm/sec F: 0.05 - 40 Hz Limb: 10 mm/mV Chest: 10 mm/mV
This trace is generated by Kardioscreens: Cloud-Connected, Portable, Digital, 6-12 Lead Scalable ECG Platform from MEDRIX

Mr. Harinath Reddy 32 yrs,

17/1/24

Admitting 2000kcal High protein. HT > 169mm

low fat diet wt -> 69.4kg

IBW -> 65-70kg

Asst: Processed foods, carbonated drinks, alcohol, junkies, nuts, etc.

* Raji, wheat, rice, broken wheat, millets.

- eggs -> 1-2/day

- Non-veg -> white fish

oil consumption -> 150g
ultra

legumes, ground.

* cut fruits

* Dry fruits -> a handful

* water 2.5-3 lit

* other fruits, Soya, Yogurt, Coconut water, honey, milk, etc.

Dr. K. Srinivas

Mr. Maninath Reddy 32/07 91228 12/1/24

EYE CHECK UP REPORT

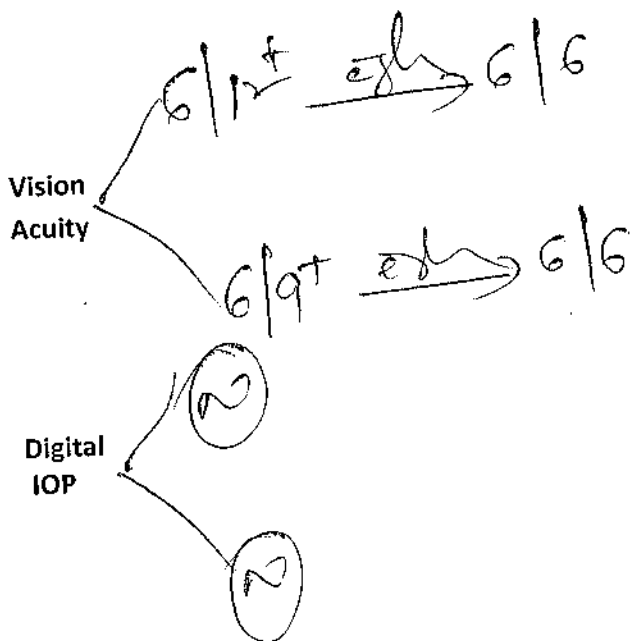

• Fundus: Normal @ study

• Ant. Segment :- normal

• Media: Normal

• Pupil: normal

BC 0.50, 90° 6/6, NG.

KHG



Mediwheel
Health Insurance Solutions

**011-
41195959**

Dear MR. K HARINATH REDDY ,

We have received your booking request for the following health checkup, please upload HRM Letter as soon as possible.

Upload HRM Letter

Booking Date : 01-01-2024

User Package Name : Mediwheel Full Body
Health Checkup Male
Below 40

Hospital Package Name : Mediwheel Full Body
Annual Plus

Health Check Code : PKG10000366

Name of Diagnostic/Hospital : Apollo Clinic -
Basavanagudi

Address of Diagnostic/Hospital : Apollo Clinic, # 99, Bull
Temple Road , Next to
Ramakrishna mutt,
Basavanagudi - 560019

Appointment Date : 17-01-2024

Preferred Time : 8:00am-9:00pm

Member Information

Booked Member Name	Age	Gender
MR. K HARINATH REDDY	32 year	Male



Booked Member Name	Age	Gender
MR. K HARINATH REDDY	32 year	Male

We will get back to you with confirmation update shortly. Please find the package details as attached for your reference.

Tests included in this Package

- Bmi Check
- Ent Consultation
- Dietician Consultation
- Thyroid Profile
- ESR
- Blood Glucose (Fasting)
- General Physician Consultation
- TMT OR 2D ECHO
- Blood Group
- Blood Glucose (Post Prandial)
- Chest X-ray
- ECG
- USG Whole Abdomen
- Eye Check-up consultation
- Urine Sugar Fasting
- Urine Sugar PP
- Dental Consultation
- Urine analysis
- CBC
- HbA1c
- Lipid Profile
- Kidney Profile
- Liver profile



భారత విశిష్ట గుర్తింపు ప్రాధికార సంస్థ

భారత ప్రభుత్వం

Unique Identification Authority of India
Government of India

రిజిస్ట్రేషన్/ Enrolment No.: 2052/31716/36464

To

కనికలబండ హరినాథ్ రెడ్డి

Kanikalabanda Harinath Reddy

S/O Kanikalabanda Govinda Reddy

2-11

M BEEREPALLI

M BEEREPALLI

Maluguru

Maluguru

Ananthapur Andhra Pradesh - 515212

9590279272

Download Date: 05/11/2017

Generation Date: 04/10/2017

Signature Not Verified
Recently updated
Mobile Verification
Authenticity of AADHAAR
1000-7011 0000-75 18
101



మీ ఆధార్ సంఖ్య / Your Aadhaar No. :

5254 6242 9088

నా ఆధార్, నా గుర్తింపు



భారత ప్రభుత్వం
Government of India



కనికలబండ హరినాథ్ రెడ్డి

Kanikalabanda Harinath Reddy

పుట్టిన తేదీ/DOB: 10/05/1991

పురుషుడు/ MALE

5254 6242 9088



నా ఆధార్, నా గుర్తింపు



Government of India



సమాచారం

- ఆధార్ గుర్తింపుకు ధృవీకరణ, బాధ్యతానికే కాదు.
- గుర్తింపుకు ధృవీకరణ ఆన్‌లైన్ అథెంటికేషన్ ద్వారా పొందవచ్చు.
- ఇది ఎలక్ట్రానిక్ పద్ధతిలో వ్రాయబడిన లేఖ.

INFORMATION

- Aadhaar is a proof of identity, not of citizenship.
- To establish identity, authenticate online.
- This is electronically generated letter.

- ఆధార్ దేశమంతటా ఆమోదించబడుతుంది.
- ఆధార్ భవిష్యత్తులో ప్రభుత్వ మరియు ప్రభుత్వేతర సేవలు అందచేయడంలో సహాయ పడుతుంది.
- Aadhaar is valid throughout the country.
- Aadhaar will be helpful in availing Government and Non-Government services in future.



భారత విశిష్ట గుర్తింపు ప్రాధికార సంస్థ
Unique Identification Authority of India

Address:

S/O Kanikalabanda Govinda Reddy, 2-11, M BEEREPALLI, M BEEREPALLI, Maluguru, Ananthapur, Andhra Pradesh - 515212

విరునామా:

S/O కనికలబండ గోవింద రెడ్డి, 2-11, ఎం బీరేపల్లి, ఎం బీరేపల్లి, మలుగురు, అనంతపూర్, ఆంధ్ర ప్రదేశ్ - 515212

5254 6242 9088



Customer Pending Tests
dental,ent,fitness by gp pending

Patient Name : Mr. K HARINATH REDDY

Age/Gender : 32 Y/M

UHID/MR No. : CBAS.0000091228

OP Visit No : CBASOPV99272

Sample Collected on :

Reported on : 17-01-2024 12:36

LRN# : RAD2209655

Specimen :

Ref Doctor : SELF

Emp/Auth/TPA ID : 319042

DEPARTMENT OF RADIOLOGY

ULTRASOUND - WHOLE ABDOMEN

Liver: appears normal in size (13.8 cm) and appears normal in echotexture. No focal lesion is seen. Portal vein and Common Bile Duct appear normal. No dilatation of the intrahepatic biliary radicals.

Gall bladder is well distended. No evidence of calculus. Wall thickness appears normal. No evidence of periGB collection. No evidence of focal lesion is seen.

Spleen appears normal. No focal lesion seen. Splenic vein appears normal.

Pancreas appears normal in echo-pattern. No focal/mass lesion/calcification. No evidence of peripancreatic free fluid or collection. Pancreatic duct appears normal.

Right kidney appear normal in size 8.9x1.5 cm, shape and echopattern. Cortical thickness and Cortico-medullary differentiation are maintained.

Left kidney appear normal in size 8.7x12 cm, shape and echopattern. Cortical thickness and Cortico-medullary differentiation are maintained.

Urinary Bladder is well distended and appears normal. No evidence of any wall thickening or abnormality. No evidence of any intrinsic or extrinsic bladder abnormality detected.

Prostate is normal in size (volume 14 cc) and echo texture.

- No thickened or tender bowel loops. No mass lesion. No ascites / pleural effusion.

IMPRESSION:-

No significant abnormality detected.

Suggested clinical correlation.

(The sonography findings should always be considered in correlation with the clinical and other investigation finding where applicable.) It is only a professional opinion, Not valid for medico legal purpose.



Dr. V K PRNAV VENKATESH



Patient Name : Mr. K HARINATH REDDY

Age/Gender : 32 Y/M

MBBS,MD
Radiology

Patient Name : Mr. K HARINATH REDDY

Age/Gender : 32 Y/M

UHID/MR No. : CBAS.0000091228

OP Visit No : CBASOPV99272

Sample Collected on :

Reported on : 17-01-2024 17:04

LRN# : RAD2209655

Specimen :

Ref Doctor : SELF

Emp/Auth/TPA ID : 319042

DEPARTMENT OF RADIOLOGY

X-RAY CHEST PA

Both lungs fields appears normal and shows normal bronchovascular markings.

Bilateral hila appears normal.

Cardiac silhouette appears normal.


Both costophrenic and cardiophrenic angles are clear.

Both diaphragms are normal in position and contour.

Thoracic wall and soft tissues appear normal.

IMPRESSION:

No obvious abnormality seen in the present study.



Dr. V K PRANAV VENKATESH
MBBS,MD
Radiology