



MC-3480

Name : Mrs. PREETI SARMA Age : 49Yr 4Mth 19Days Gender : Female
UHID : AHLG2.0000026392 / APHCAH12454 W/BNo/RefNo : AHC
SIN \ LRN : 120493719 \ 120493718 \ 120494164 \ 9218937
Specimen : Serum
Ref Doctor : DR. PRABIN KUMAR SAIKIA



Collected on : 27-JAN-2023 09:09:05 AM Received on : 27-JAN-2023 02:39:24 PM Reported on : 27-JAN-2023 03:32:34 PM

MediWheel Full Body Health Check up-Female Above 40Yrs

TEST NAME	RESULT	BIOLOGICAL REFERENCE INTERVALS	UNITS
ALT(SGPT) - SERUM / PLASMA (UV With P5P-IFCC)	51	Healthy Females:14-59 U/L	U/L
ALBUMIN - SERUM (Brom Cresol Green)	3.9	Healthy Adults-3.5-5.2	g/dL
GLOBULIN-SERUM(Calculated)	4.4 *	Healthy Adults: 1.8 - 3.6	
ALBUMIN:GLOBULIN-SERUM(RATIO)(Calculated)	0.9 *	Healthy Adults : 3.4 - 5.0 G/dl	
ALKALINE PHOSPHATASE - SERUM/PLASMA PNPP,AMP Buffer-IFCC	144	Healthy Adults:40-150	U/L
AST (SGOT) - SERUM (UV With P5P-IFCC)	34	Healthy Adults:15 - 37	U/L
BILIRUBIN, TOTAL - SERUM (Modified Doumas Ref. method/Jendrassik & Grof.)	1.6 *	Healthy Adults:<=1.0	mg/dL
CHOLESTEROL - SERUM / PLASMA (Cholesterol Oxidase)	149	Desirable:<200 Borderline:200 - 240 High Risk:>=240	mg/dL
GGTP: GAMMA GLUTAMYL TRANSPEPTIDASE - SERUM (L-gamma-glutamyl-3-carboxy-4-nitranilide)	32	Healthy Women:5 - 55	U/L
GLUCOSE -PLASMA (FASTING) (Hexokinase)	82	Non-Diabetic: <=100	mg/dL

CONSULTANTS

Page 1 of 3

DR. I. KALITA, MD

DR. T. SARMA, DCP

DR. P. GOSWAMI, MD

DR. M. SAIKIA, MD(BIOCHEMISTRY)

DR. A. VERMA, DCP

DR. M. BARMAN, MD

DR. D.J. LAHON, MD (MICRO)

DR. M. SARMA, MD (MICRO)

* The results relate to sample tested only. Partial reproduction of reports is prohibited.



MC-3480

Name : Mrs. PREETI SARMA
UHID : AHLG2.0000026392 / APHCAH12454
SIN \ LRN : 120493719 \ 120493718 \ 120494164 \ 9218937
Specimen : Serum
Ref Doctor : DR. PRABIN KUMAR SAIKIA

Age : 49Yr 4Mth 19Days Gender : Female
W/BN/RefNo : AHC



Collected on : 27-JAN-2023 09:09:05 AM Received on : 27-JAN-2023 02:39:24 PM Reported on : 27-JAN-2023 03:32:34 PM

HDL CHOLESTEROL - SERUM / PLASMA (Direct Measurement)	68 *	Pre-Diabetic: 100-125 Diabetic: >=126 Low: <40 High: >=60 Desirable :< 4.5	mg/dL
TOTAL CHOLESTEROL/HDL CHOLESTEROL RATIO(Calculated)	2.2		
LDL CHOLESTEROL - SERUM / PLASMA (DIRECT LDL) (Homogenous Method)	81	Optimal:<100 Near Optimal:100-129 Borderline High:130-159 High:160-189 Very High:>=190	mg/dL
PROTEIN, TOTAL - SERUM (Biuret)	8.3	Healthy Adults:6.4-8.3	mg/dl
TRIGLYCERIDES - SERUM (Glycerol Phosphate Oxidase)	52	Normal : <150 Borderline High :150-199 High : 200-499 Very High : >=500	mg/dL
UREA - SERUM (Enzymatic,Urease-GLDH) (Urease)	25	<50 years:15-40	mg/dL
URIC ACID - SERUM (Modified Uricase)	4.0	Healthy Women:2.6 - 6.0	mg/dL
VLDL CHOLESTEROL - SERUM			

CONSULTANTS

Page 2 of 3

DR. I. KALITA, MD

DR. T. SARMA, DCP

DR. P. GOSWAMI, MD

DR. M. SAIKIA, MD(BIOCHEMISTRY)

DR. A. VERMA, DCP

DR. M. BARMAN, MD

DR. D.J. LAHON, MD (MICRO)

DR. M. SARMA, MD (MICRO)

* The results relate to sample tested only. Partial reproduction of reports is prohibited.



MC-3480

Name : Mrs. PREETI SARMA
 UHID : AHLG2.0000026392 / APHCAH12454
 SIN \ LRN : 120493719 \ 120493718 \ 120494164 \ 9218937
 Specimen : Serum
 Ref Doctor : DR. PRABIN KUMAR SAIKIA

Age : 49Yr 4Mth 19Days Gender : Female
 W/BNo/RefNo : AHC



Collected on : 27-JAN-2023 09:09:05 AM Received on : 27-JAN-2023 02:39:24 PM Reported on : 27-JAN-2023 03:32:34 PM

TEST NAME	RESULT	REFERENCE RANGE	UNIT
CALCULATED.			
BILIRUBIN CONJUGATED (DIRECT) - SERUM (Jendrassik & Grof)	10	Desirable:<30	
CREATININE - SERUM JAFJE METHOD	0.4	Healthy Adults:0.0-0.5	mg/dL
TOTAL T3: TRI IODOTHYRONINE - SERUM (Eclia)	0.57	Healthy Women: 0.57 - 1.11	mg/dL
TOTAL T4: THYROXINE - SERUM (Eclia)	1.5	Healthy Adults Euthyroid:1.3-3.1	nmol/L
TSH: THYROID STIMULATING HORMONE - SERUM (Eclia)	100	Healthy Adults Euthyroid: 66-181	nmol/L
GLUCOSE - PLASMA (POST PRANDIAL) (Hexokinase)	2.96	Healthy Adults Euthyroid: 0.270-4.20	uIU/mL
POST PRANDIAL (Hexokinase)	108	Normal: <140 Pre-Diabetic: 140-199 Diabetic :->=200	mg/dL

Report Status:Final

KINDLY CORRELATE RESULTS WITH CLINICAL FINDINGS.

GUWAHATI
TOUCHING LIVES

* END OF REPORT *

CHECKED BY 1078428
1078701

First Report Printed On : 28-JAN-2023 08:23:36 AM
Printed On : 30-JAN-2023 09:41:24 AM

Indrajit Kalita

DR. INDRAJIT KALITA, MD
REDG NO:12852-AMC
CONSULTANT PATHOLOGY

CONSULTANTS

Page 3 of 3

DR. I. KALITA, MD DR. T. SARMA, DCP DR. P. GOSWAMI, MD DR. M. SAIKIA, MD(BIOCHEMISTRY)
 DR. A. VERMA, DCP DR. M. BARMAN, MD DR. D.J. LAHON, MD (MICRO) DR. M. SARMA, MD (MICRO)

* The results relate to sample tested only. Partial reproduction of reports is prohibited.



MC-3480

Name : Mrs. PREETI SARMA
UHID : AHLG2.0000026392 / APHCAH12454 Age : 49Yr 4Mth 19Days Gender : Female
SIN \ LRN : 120493720 \ 9218937 W/BN/RefNo : AHC
Specimen : Whole blood
Ref Doctor : DR. PRABIN KUMAR SAIKIA



Collected on : 27-JAN-2023 09:09:05 AM Received on : 27-JAN-2023 10:04:36 AM Reported on : 27-JAN-2023 11:20:36 AM

MediWheel Full Body Health Check up-Female Above 40Yrs

TEST NAME

RESULT

BIOLOGICAL REFERENCE INTERVALS

UNITS

GLYCOSYLATED HEMOGLOBIN (HBA1C) - WHOLE BLOOD
GLYCOSYLATED HEMOGLOBIN (HbA1C) - WHOLE BLOOD

5.4

GOAL:<6.5% Prediabetic:5.7-6.4%
Diabetic:>6.5% Non-diabetic:<5.7%
Uncontrolled-diabetics>8%

%

Mean Plasma Glucose (MPG) Estimate:
Methodology Type

108.2800

mg/dL

Ion Exchange High Performance Liquid Chromatography

Report Status:Final

KINDLY CORRELATE RESULTS WITH CLINICAL FINDINGS.

* END OF REPORT *



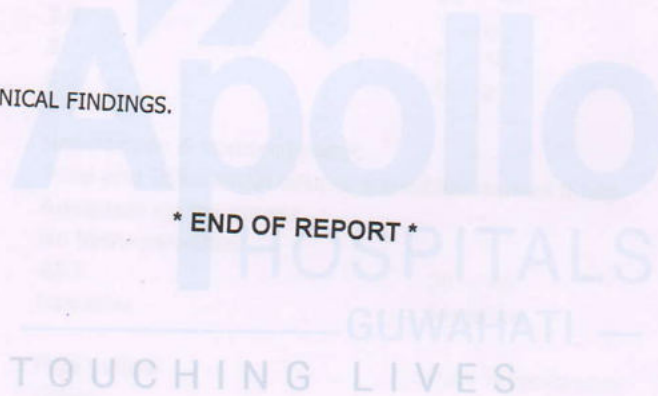

CHECKED BY 1078450
1078550

First Report Printed On : 28-JAN-2023 08:23:57 AM
Printed On : 30-JAN-2023 09:41:49 AM

Dr. Moushumi Saikia

DR. MOUSHUMI SAIKIA, MD
REDG NO. 14979 AMC
CONSULTANT BIOCHEM

CONSULTANTS

Page 1 of 1

DR. I. KALITA, MD

DR. T. SARMA, DCP

DR. P. GOSWAMI, MD

DR. M. SAIKIA, MD(BIOCHEMISTRY)

DR. A. VERMA, DCP

DR. M. BARMAN, MD

DR. D.J. LAHON, MD (MICRO)

DR. M. SARMA, MD (MICRO)

* The results relate to sample tested only. Partial reproduction of reports is prohibited.



MC-3480

Name : Mrs. PREETI SARMA

UHID : AHLG2.0000026392 / APHCAH12454

Age : 49Yr 4Mth 19Days

Gender : Fe

SIN ILRN : 120493721 \ 120494163 \ 9218937

W/BNo/RefNo : AHC

Specimen : Urine

Ref Doctor : DR. PRABIN KUMAR SAIKIA



Collected on : 27-JAN-2023 09:09:05 AM

Received on : 27-JAN-2023 12:35:07 PM

Reported on : 27-JAN-2023 12:59:35 PM

MediWheel Full Body Health Check up-Female Above 40Yrs

TEST NAME	RESULT	BIOLOGICAL REFERENCE INTERVALS	UNITS
HEMOGRAM(CBC+ESR+RECTIC+PS)			
Hemoglobin	13.5		
RBC COUNT	5.7 *	12.0 - 15.0	g/dl
MCV	75.8 *	3.8 - 4.8	Million/ul
MCH	23.7 *	82.0 - 92.0	fl
MCHC	31.3	26.0 - 32.0	pg
RDW-CV	18.9 *	31.0 - 36.0	g/dl
RETICULOCYTE COUNT	1.06	11.6 - 14	%
Platelet Count	166	Healthy Adult -:0.5-2.5%	%
ERYTHROCYTE SEDIMENTATION RATE (ESR)	6	150 - 400	10 ³ /mm ³
Differential Count		0 - 20	mm/1st hr
Neutrophils	73.9 *		
Lymphocytes	20.1	40 - 70	%
Eosinophils	2.4	20 - 40	%
Monocytes	3	1 - 6	%
Basophils	0.6	2 - 10	%
PERIPHERAL SMEAR		0 - 2	%
RBC:			
WBC:			
Platelets:			
Hemoparasites			
PACKED CELL VOLUME [PCV]	43.2	36 - 46	%
URINE- BENCE JONES PROTEINS	Negative	Negative	
URINE ROUTINE (CUE)			
Color,:	Pale yellow	Pale Yellow/amber	
Transparency:	Clear	Clear	
Specific Gravity(Strip Method)	1.010 *	1.016 - 1.026	
pH(Strip Method+ Ph Paper)	6.0	4.6 - 8	

Normocytic & normochromic
Total and Differential counts are within normal limits
Adequate on the smear
No hemoparasites

CONSULTANTS

Page 1 of 2

DR. I. KALITA, MD

DR. T. SARMA, DCP

DR. P. GOSWAMI, MD

DR. M. SAIKIA, MD(BIOCHEMISTRY)

DR. A. VERMA, DCP

DR. M. BARMAN, MD

DR. D.J. LAHON, MD (MICRO)

DR. M. SARMA, MD (MICRO)

* The results relate to sample tested only. Partial reproduction of reports is prohibited.



MC-3480

Name : Mrs. PREETI SARMA
 UHID : AHLG2.0000026392 / APHCAH12454 Age : 49Yr 4Mth 19Days Gender : Female
 SIN ILRN : 120493721 \ 120494163 \ 9218937 W/BNo/RefNo : AHC
 Specimen : Urine
 Ref Doctor : DR. PRABIN KUMAR SAIKIA



Collected on : 27-JAN-2023 09:09:05 AM Received on : 27-JAN-2023 12:35:07 PM Reported on : 27-JAN-2023 12:59:35 PM

MediWheel Full Body Health Check up-Female Above 40Yrs

TEST NAME	RESULT	BIOLOGICAL REFERENCE INTERVALS	UNITS
HEMOGRAM(CBC+ESR+RECTIC+PS)			
Hemoglobin	13.5	12.0 - 15.0	g/dl
RBC COUNT	5.7 *	3.8 - 4.8	Million/ul
MCV	75.8 *	82.0 - 92.0	fl
MCH	23.7 *	26.0 - 32.0	pg
MCHC	31.3	31.0 - 36.0	g/dl
RDW-CV	18.9 *	11.6 - 14	%
RETICULOCYTE COUNT	1.06	Healthy Adult -:0.5-2.5%	%
Platelet Count	166	150 - 400	10 ³ /mm ³
ERYTHROCYTE SEDIMENTATION RATE (ESR)	6	0 - 20	mm/1st hr
Differential Count			
Neutrophils	73.9 *		
Lymphocytes	20.1	40 - 70	%
Eosinophils	2.4	20 - 40	%
Monocytes	3	1 - 6	%
Basophils	0.6	2 - 10	%
PERIPHERAL SMEAR			
RBC:	Normocytic & normochromic		
WBC:	Total and Differential counts are within normal limits		
Platelets:	Adequate on the smear		
Hemoparasites	No hemoparasites		
PACKED CELL VOLUME [PCV]	43.2	36 - 46	%
URINE- BENCE JONES PROTEINS	Negative	Negative	%
URINE ROUTINE (CUE)			
Color,:	Pale yellow	Pale Yellow/amber	
Transparency:	Clear	Clear	
Specific Gravity(Strip Method)	1.010 *	1.016 - 1.026	
pH(Strip Method+ Ph Paper)	6.0	4.6 - 8	

CONSULTANTS

Page 1 of 2

DR. I. KALITA, MD DR. T. SARMA, DCP DR. P. GOSWAMI, MD DR. M. SAIKIA, MD(BIOCHEMISTRY)
 DR. A. VERMA, DCP DR. M. BARMAN, MD DR. D.J. LAHON, MD (MICRO) DR. M. SARMA, MD (MICRO)

* The results relate to sample tested only. Partial reproduction of reports is prohibited.

Name : Mrs. PREETI SARMA Age : 49Yr 4Mth 19Days Gender : Female
 UHID : AHLG2.0000026392 / APHCAH12454 W/BN/RefNo : AHC
 SIN \LRN : 120493721 \ 120494163 \ 9218937
 Specimen : Urine
 Ref Doctor : DR. PRABIN KUMAR SAIKIA



Collected on : 27-JAN-2023 09:09:05 AM Received on : 27-JAN-2023 12:35:07 PM Reported on : 27-JAN-2023 12:59:35 PM

Glucose:(Benedicts+Strip Method)	Negative	Negative	
Protein :(Strip+Heat Method)	Negative	Negative	
DEPOSITS:(Microscopy)			
RBC	Not Detected.	Upto 3 Cells/hpf	
WBC/Pus Cells	1-2/HPF	Upto to 5 Cells/hpf	
Squamous epithelial cells	0-2/HPF	Up to 20	
Casts:(Microscopy)	Not Detected	Absent	/lpf
Crystals:	Not Detected	Absent	/lpf
Nitrite	Negative	Negative	
URINE SUGAR	Not Detected.		
Report Status:Final			

KINDLY CORRELATE RESULTS WITH CLINICAL FINDINGS.

* END OF REPORT *



CHECKED BY : 1078435

First Report Printed On : 28-JAN-2023 08:24:23 AM
 Printed On : 30-JAN-2023 09:42:12 AM

DR. INDRAJIT KALITA, MD
 REDG NO:12852-AMC
 CONSULTANT PATHOLOGY

CONSULTANTS

Page 2 of 2

DR. I. KALITA, MD DR. T. SARMA, DCP DR. P. GOSWAMI, MD DR. M. SAIKIA, MD(BIOCHEMISTRY)

DR. A. VERMA, DCP DR. M. BARMAN, MD DR. D.J. LAHON, MD (MICRO) DR. M. SARMA, MD (MICRO)

* The results relate to sample tested only. Partial reproduction of reports is prohibited.



MC-3480

Name : Mrs. PREETI SARMA

UHID : AHLG2.0000026392 / APHCAH12454

Age : 49Yr 4Mth 19Days

Gender : Fem

SIN \LRN : 120494162 \ 9218937

W/BN/RefNo : AHC

Specimen : Blood

Ref Doctor : DR. PRABIN KUMAR SAIKIA



Collected on : 27-JAN-2023 09:09:05 AM

Received on : 27-JAN-2023 10:21:34 AM

Reported on : 27-JAN-2023 10:35:07 AM

MediWheel Full Body Health Check up-Female Above 40Yrs

TEST NAME

RESULT

BLOOD GROUPING AND TYPING

ABO Group:

B

Rh (D) Type:

POSITIVE

Report Status:Final

KINDLY CORRELATE RESULTS WITH CLINICAL FINDINGS.

* END OF REPORT *



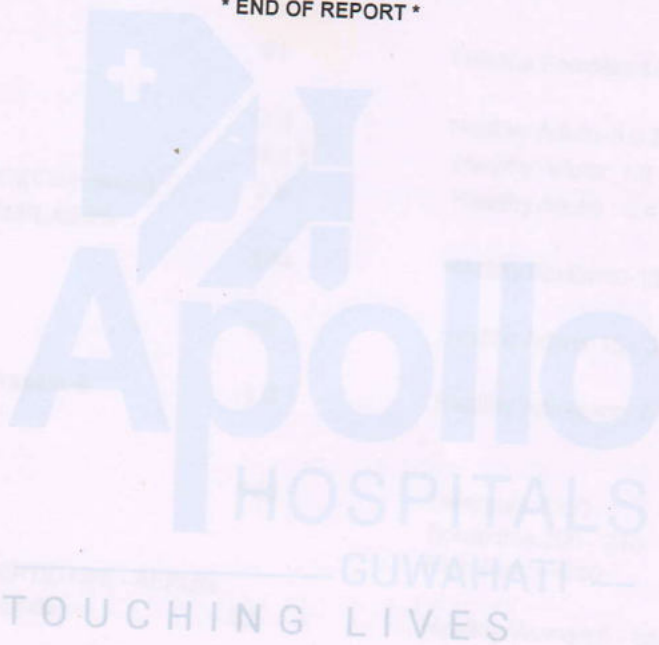

CHECKED BY : 1078548

First Report Printed On : 27-JAN-2023 10:36:27 AM

Printed On : 30-JAN-2023 09:42:58 AM

CONSULTANTS

DR. I. KALITA, MD

DR. T. SARMA, DCP

Page 1 of 1

DR. P. GOSWAMI, MD

DR. M. SAIKIA, MD(BIOCHEMISTRY)

DR. A. VERMA, DCP

DR. M. BARMAN, MD

DR. D.J. LAHON, MD (MICRO)

DR. M. SARMA, MD (MICRO)

* The results relate to sample tested only. Partial reproduction of reports is prohibited.

Patient ID:	0000026392	Patient Name:	PREETI SARMA
Age:	51 Years	Sex:	F
Accession Number:		Modality:	US
Study Date:	27-Jan-2023	Study:	W/ABD
Referring Physician:	DR P K SAIKIA		

USG OF WHOLE ABDOMEN

LIVER

The liver is normal in size with bright parenchymal echotexture. No focal lesion is seen. The intrahepatic portal and hepatic venous system are normal. The intrahepatic bile ducts are not dilated.

GALL BLADDER

The gall bladder is normally distended and shows wall thickening. Multiple intraluminal calculi and sludge arte seen, the largest measuring 20 mm.

CBD

The CBD is normal in course and calibre. No obvious luminal pathology in visualized portion.

SPLEEN

The spleen is normal in size and echotexture. No focal lesion is noted.

PANCREAS

The pancreas is normal in size and echotexture. No focal lesion is seen. Pancreatic duct is not dilated.

KIDNEYS

Both the kidneys are normal in size, shape, position and echotexture. Cortico-medullary differentiation is maintained. No evidence of calculi or calyceal dilatation on either side. Ureters are not dilated.

Right kidney measures – 107 mm Left kidney measures – 115 mm

URINARY BLADDER

The urinary bladder is normal in capacity and contour. The wall is not thickened. No intraluminal calculus or mass is seen.

UTERUS

The uterus is post menopausal.

ADNEXAE

No solid or cystic adnexal mass lesion is seen.

No ascites or lymphadenopathy is seen.

Impression:

- **Cholelithiasis with gall bladder wall thickening**
- **Grade – I hepatic steatosis**

Sarmah

Date: 27-Jan-2023 11:11:32

APOLLO HOSPITALS GUWAHATI

Unit : International Hospital
(A unit of Assam Hospitals Ltd.)

DEPARTMENT OF RADIOLOGY & IMAGING

Division of Colour Doppler & Ultrasonography

Patient ID:	AHLG20000026392	Patient Name:	MRS PREETI SARMA
Age:	51 Years	Sex:	F
Accession Number:		Modality:	MG
Study Date:	27-Jan-2023	Study:	Bilateral sonomammography
Referring Physician:	DR. P KR SAIKIA, MD		

Examination: Bilateral digital sonomammography.

HISTORY: Routine check up.

PROTOCOL: Bilateral digital mammography has been performed in the cranio-caudal (CC) and medio-lateral oblique (MLO) projection with complimentary ultrasound.

Findings:

The breasts reveal mixed fatty and fibroglandular parenchyma. No evidence of any spiculated lesions seen on either side.

Both breasts: On USG correlation, no discernable mass lesion or calcification seen.

No axillary lymphadenopathy is seen.

REMARKS:

- BOTH BREASTS: BIRADS category 1 (normal study)**

BIRADS CATEGORY: (0 = Requires additional evaluation, 1 = Negative, 2 = Benign findings, 3 = Probably benign findings, 4 = Suspicious abnormality, 5 = Highly suggestive of malignancy).

PLEASE NOTE. Not all breast abnormalities show up on mammography. The false negative rate of mammography is approximately 10%. The management of a palpable abnormality must be based on clinical grounds. If you detect a lump or any other change in your breast before your next screening mammogram, consult your doctor immediately.

Date: 27-Jan-2023 14:05:14

S Hazarika, MD R. Baruah, DMRD P. Hatimota, MD R. Sarmah, MD A. Agarwal, MD S Boruah, MD M. Gohain, MD, S. Choudhury, MD
Discrepancy or transcription error if detected should be sent for correction

APOLLO HOSPITALS GUWAHATI

Unit : International Hospital
(A unit of Assam Hospitals Ltd.)



DEPARTMENT OF RADIOLOGY & IMAGING

Division of Colour Doppler & Ultrasonography

Patient ID:	AHLG20000026392	Patient Name:	PREETI SARMA
Age:	51 Years	Sex:	F
Accession Number:	27120239475637	Modality:	DX
Study Date:	27-Jan-2023	Study:	Chest PA
Referring Physician:	Dr.PRABIN KUMAR SAIKIA		

CHEST PA VIEW

- No active parenchymal lesion is seen in the lung fields.
- Hilar shadows are normal.
- Cardiac size is normal. Aorta is unfolded.
- Hemidiaphragms are normal. CP angles are normal.
- Bony thorax is intact.

Sarmah

Date: 27-Jan-2023 10:55:43

S Hazarika, MD R. Baruah, DMRD P. Hatimota, MD R. Sarmah, MD A. Agarwal, MD S Boruah, MD M. Gohain, MD, S. Choudhury, MD
Discrepancy or transcription error if detected should be sent for correction

ALS GHY
OAD

Station
Telephone:

EXERCISE STRESS TEST REPORT

Name: MRS PREETI SARMA,
ID: 08600

DOB: 13.08.1973
Age: 49yrs
Gender: Female
Race: Indian

Referring Physician: --
Attending Physician: --
Technician: --

Study Date: 27.01.2023
Test Type: --
Protocol: BRUCE

Medications:
--

Medical History:
--

Reason for Exercise Test:
--

Exercise Test Summary

Phase Name	Stage Name	Time in Stage	Speed (km/h)	Grade (%)	HR (bpm)	BP (mmHg)	Comment
PRETEST	SUPINE	05:29	0.00	0.00	67	120/80	
	STANDING	00:08	0.00	0.00	68		
	HYPERV.	00:02	0.00	0.00	68		
EXERCISE	WARM-UP	00:17	1.50	0.00	75		
	STAGE 1	03:00	2.70	10.00	116	120/80	
	STAGE 2	03:00	4.00	12.00	121	130/80	
	STAGE 3	01:03	5.50	14.00	146	150/86	
RECOVERY		04:04	0.00	0.00	75	120/80	

The patient exercised according to the BRUCE for 7:02 min:s, achieving a work level of Max. METS: 10.20. The resting heart rate of 67 bpm rose to a maximal heart rate of 146 bpm. This value represents 85% of the maximal, age-predicted heart rate. The resting blood pressure of 120/80 mmHg, rose to a maximum blood pressure of 150/86 mmHg. The exercise test was stopped due to Target heart rate achieved.

Interpretation

Summary: Functional Capacity: normal.
HR Response to Exercise: appropriate.
BP Response to Exercise: normal resting BP - appropriate response.
Chest Pain: none.
Arrhythmias: none.

Conclusions

TMT IS NEGATIVE FOR INDUCIBLE MYOCARDIAL ISCHAEMIA

(non specific ST-T changes at baseline → peak)

Physician

[Signature]
Dr. Preeti Sarma
Cardiologist
Apollo Hospitals
Unit: International Hospital

Technician

Patient Details : Mrs. PREETI SARMA | Female | 49Yr 4Mth 19Days

UHID : AHLG2.0000026392 Patient Location: AHC

Patient Identifier: APHCAH12454



DRN : 100013517

Completed on : 27-JAN-2023 09:54

Ref Doctor : Dr. Prabin Kumar Saikia

ECG

Impression

ST-T CHANGES IN INFERIOR AND ANTERO-LATERAL LEADS

— END OF THE REPORT —

DR. MOHAMED BARUAH
MEDICAL OFFICER
J. Coors Hospital
Hospital