



Shreeji Multispeciality Hospital

Inspiring better health...

Shreeji Occupational Centre Shreeji Pathology Laboratory

112F, Tower-A, Senate Square, Opp. Gangotri Apartment, Vuda Char rasta, Gotri, Vadodara-390021.
M.: 9157022510, Email : shreejihospital19@yahoo.com, smh31082015@gmail.com

NAME <i>Rabi Ranjan Chafatra</i>	DATE <i>02/10/2021</i>
	SR. NO. SEX. <i>M.</i> AGE <i>34</i> HEIGHT <i>168 cm.</i> WEIGHT <i>79.10 kg</i>

HISTORY

Present History : *NO*
 Past Illness History : *NO* Diabetes/Hypertension/Tuberculosis/Asthma/Epilepsy *NO*
 Past Occupational History : *NO*
 Family History : *NO*
 Personal History : *NO*
 Addiction : *NO* Tobacco/Gutkha/Smoking/Alcohol *NO*

GENERAL EXAMINATION

T.P.R. : *7/78/24* B.P. : *126/80* mm Hg
 Pallor/Icterus/Cyanosis/Varicosity/Lymph Nodes/Thyroid/Oedema/NVE/Other : *normal.*

SYSTEMIC EXAMINATION

R.S. : *normal*
 C.V.S. : *normal*
 C.N.S. : *normal*
 A.S. : *normal*
 Musculo-skelet System : *normal.*

E.N.T. Ex. <i>normal</i>	ACUITY OF VISION		
		RT EYE	LT EYE
Dental Ex. <i>normal</i>	Without Glass	DISTANT	6/ <i>6</i>
		Near	6/ <i>6</i>
Skin Ex. <i>normal</i>	With Glass	DISTANT	6/ <i>6</i>
		Near	6/ <i>6</i>
Psychic Ex. <i>normal</i>	COLOUR BLINDNESS <i>normal</i>		

REMARK *NO*

ADVICE *nil*

The Worker is **FIT/UNFIT** for the assigned job.



Dr. Prish P. Vaidya
 MD, PGDCC
 Associate Consultant-Cardiology
 Reg.No. G-50510

MD G-50510, CIH



ଭାରତ ସରକାର

Government of India

ରବି ରଞ୍ଜନ ମହାପାତ୍ର

Rabi Ranjan Mohapatra

ଜନ୍ମ ତାରିଖ /DOB: 02/06/1987

ପୁରୁଷ/ MALE



4111 2232 7665

ମୋ ଆଧାର, ମୋ ସରିଚୟ



Y 660
 34 Yrs/M
 Kg / Ht- cms
 History:
 Medication:

iCure Heart Care
 402, Epsilon Tower, Race Course Road, Vadodara
 Date: 02/10/2021
 Time: 10:03 AM
 Ref By: Dr Yogesh Patel
 Protocol: M. Bruce

Summary

Stage	Stg Time min:sec	Speed km/h	Grade %	METs	HR bpm	BP mmHg	RPP	PVCs
Pre Ex				1	84	120/80	101	
Standing				1	86	120/80	103	
Hyp Vent				1	92	120/80	110	
Supine				1	89	120/80	107	
S1	03:00			1	99	120/80	119	
S2	03:00	2.7	05.0	4.2	105	120/80	126	
S3	03:00	2.7	10.0	4.8	117	130/90	152	
S4	03:00	4.0	12.0	6.9	127	130/90	165	
S5	03:00	5.4	14.0	9.5	145	140/100	203	
Peak Ex	01:37	6.7	16.0	12.1	164	150/100	246	
Post Ex 1	00:01	6.7	16.0	12.1	163	150/100	244	
Finish		6.7	16.0	12.1	146	150/100	219	1

Findings: Exercise Time : 16:37 mins
 Max HR attained : 163 bpm 87 % of Target 186 bpm
 Max BP : 150/100mmHg
 Max Workload attained : 12.1 METs (Good Effort Tolerance)
 Reason for Test Termination: Patient Completed Test

No significant ST segment changes noted during exercise or recovery stages.
 No Angina / Arrhythmia / S3 / Murmur
 Final Impression : Test is negative for inducible ischaemia.



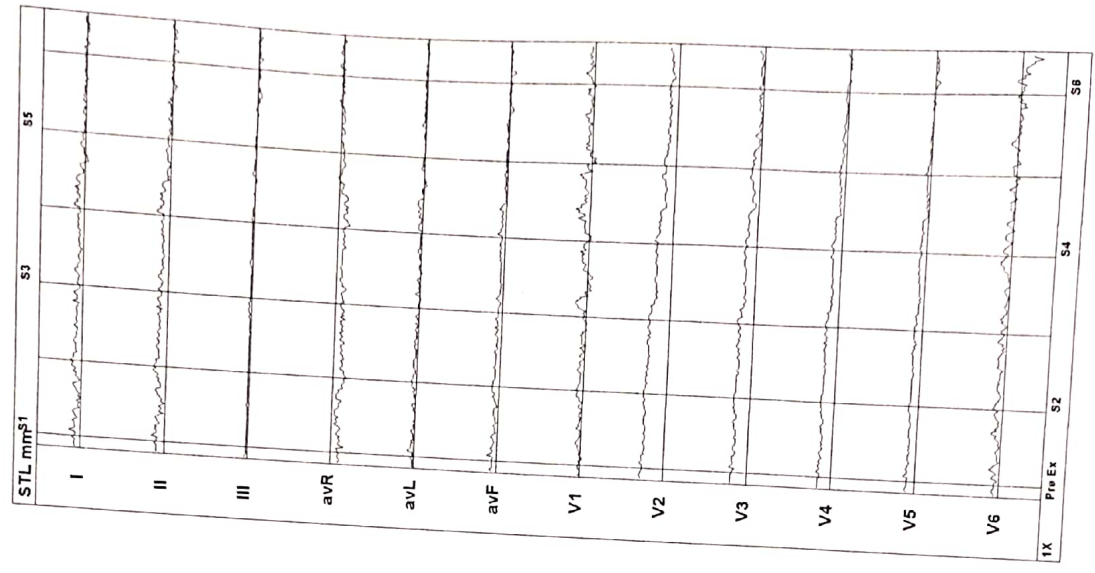

Dr. Krish P. Vaidya
 MD, PGICCC
 Associate Consultant-Cardiology
 Reg.No.G-50510
 Dr Krish Vaidya
 Reg No- 501055



iCure Heart Care

402, Epsilon Tower, Race Course Road, Vadodara

Y 680
RABI RANJAN MOHAPATRA
 34 Yrs/ M Kg/ Ht- cms Ref.No.:
 Date: 02/10/2021 Time: 10:03 AM
 Post J: 71 mS

Speed: -- kmh Hr: 85
 Grade: -- % Mels: 1
 Protocol: M. Bruce BP: 120/80 mmHg Curr Time: 00:08
 Target Hr: 45 % of 186
 Ex Time: -- min:sec
 Filter: 0.1 - 100 Hz Gain: 10 mm/mV
 BLC: On Sweep: 25 mm/S
 NotchOn Median Sweep 25 mm/S

Linked Medians
Pre Ex





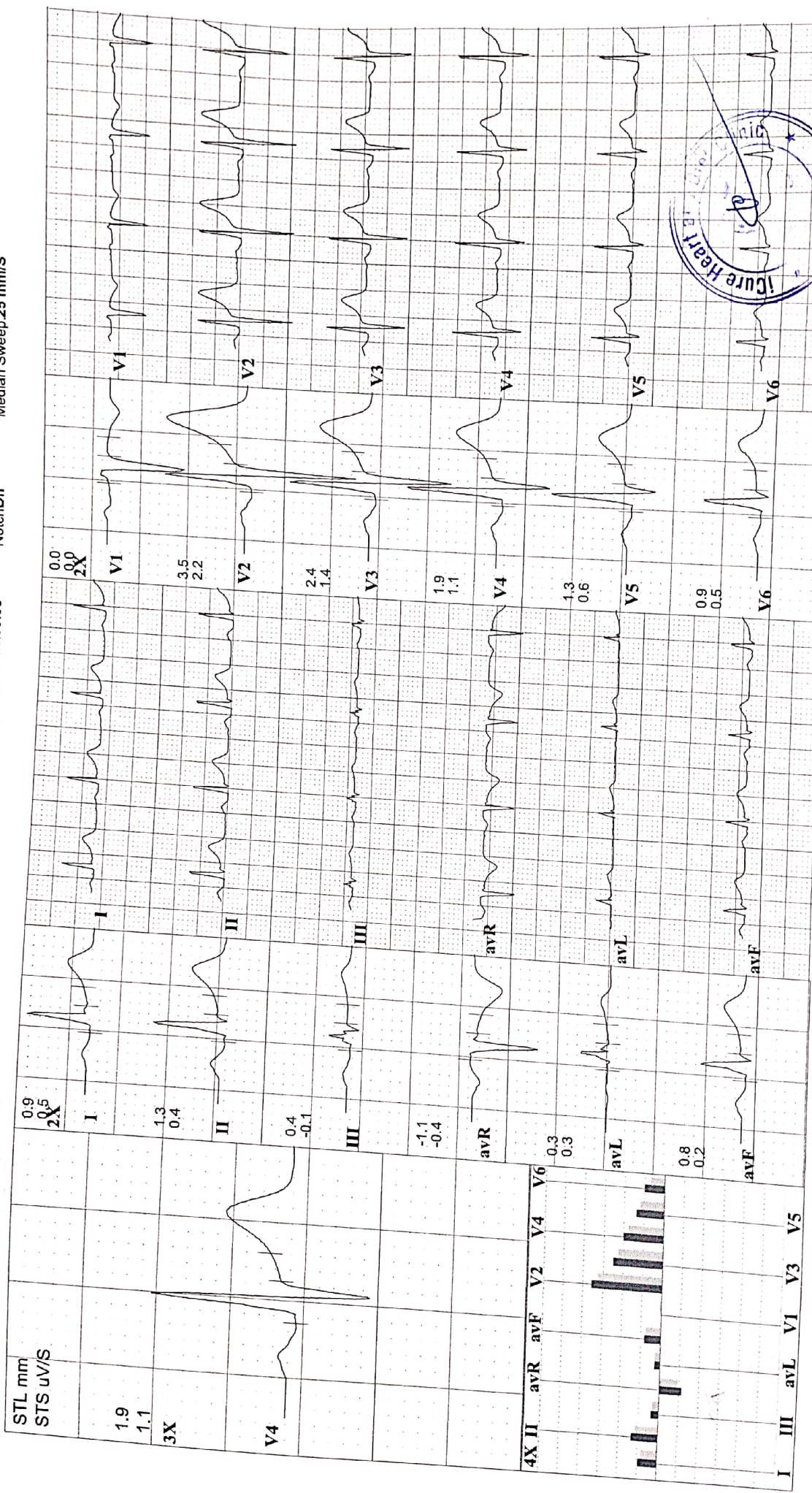

iCure Heart Care

402, Epsilon Tower, Race Course Road, Vadodara

TrueST 3.00

Y 680
34 Yrs/M
Date: 02/10/2021 Time: 10:03 AM

Speed: — kmh Hr: 99
Grade: — % Mets: 1
Protocol: M. Bruce BP: 120/80 mmHg Curr Time: 03:19

Target Hr: 53 % of 186
Ex Time: 03:00
Filter: 0.1 - 100 Hz
BLC: On
NotchOn

10 mm/mV
25 mm/S
Median Sweep: 25 mm/S

Linked Medians
S1

Post J: 75 mS





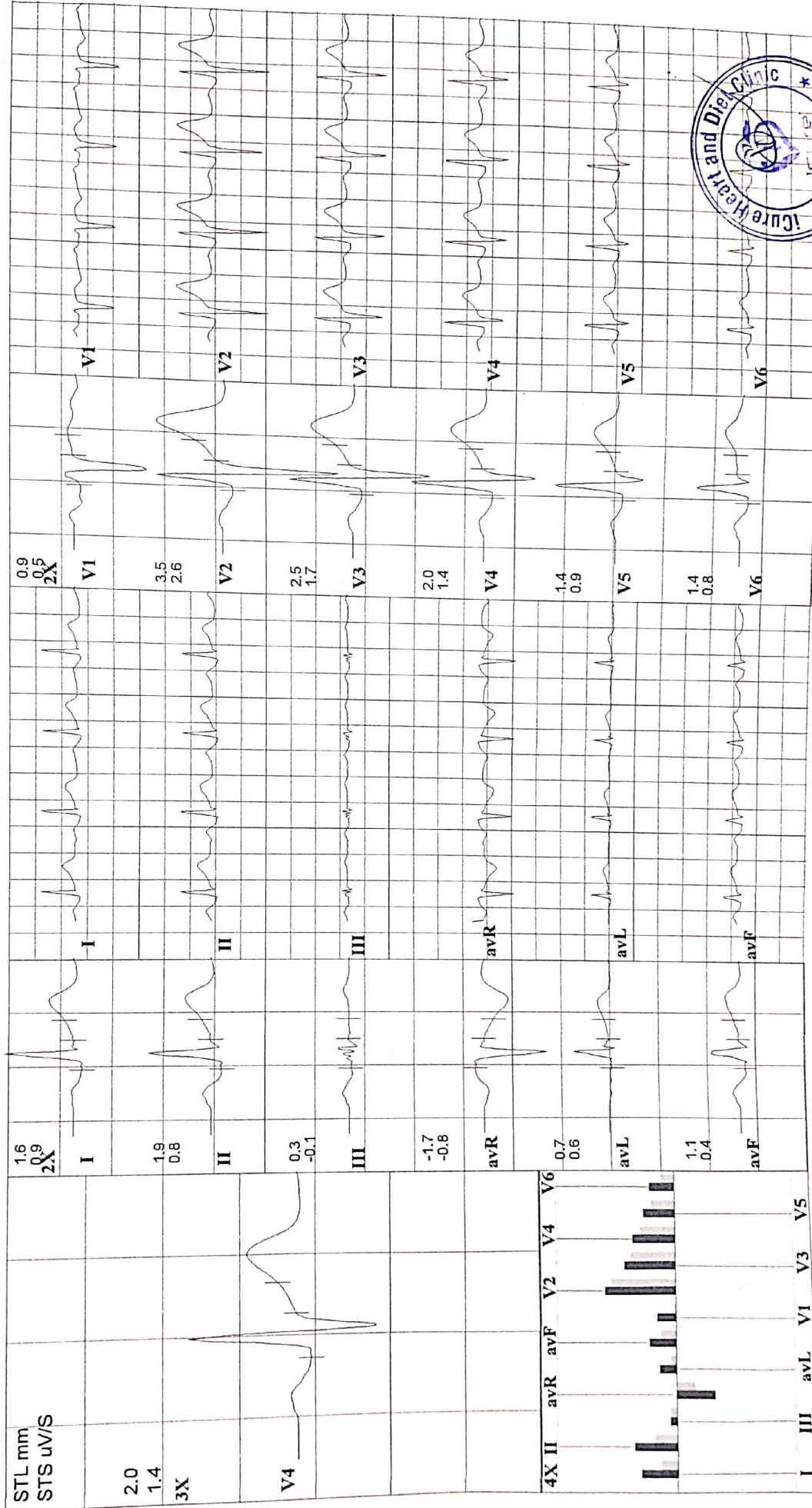

iCure Heart Care

402, Epsilon Tower, Race Course Road, Vadodara

Y 680
34 Yrs/ M
Date: 02/10/2021 Time: 10:03 AM
Post J: 72 mS

Speed: 2.7 kmh Hr: 105
Grade: 5% Mels: 4.2
Protocol: M. Bruce BP: 120/80 mmHg Curr Time: 06:19

Target Hr: 56% of 186
Ex Time: 06:00
Filter: 0.1 - 100 Hz
BLC: On
Notch: On

Gain: 10 mm/mV
Sweep: 25 mm/S
Median Sweep: 25 mm/S

Linked Medians
S2





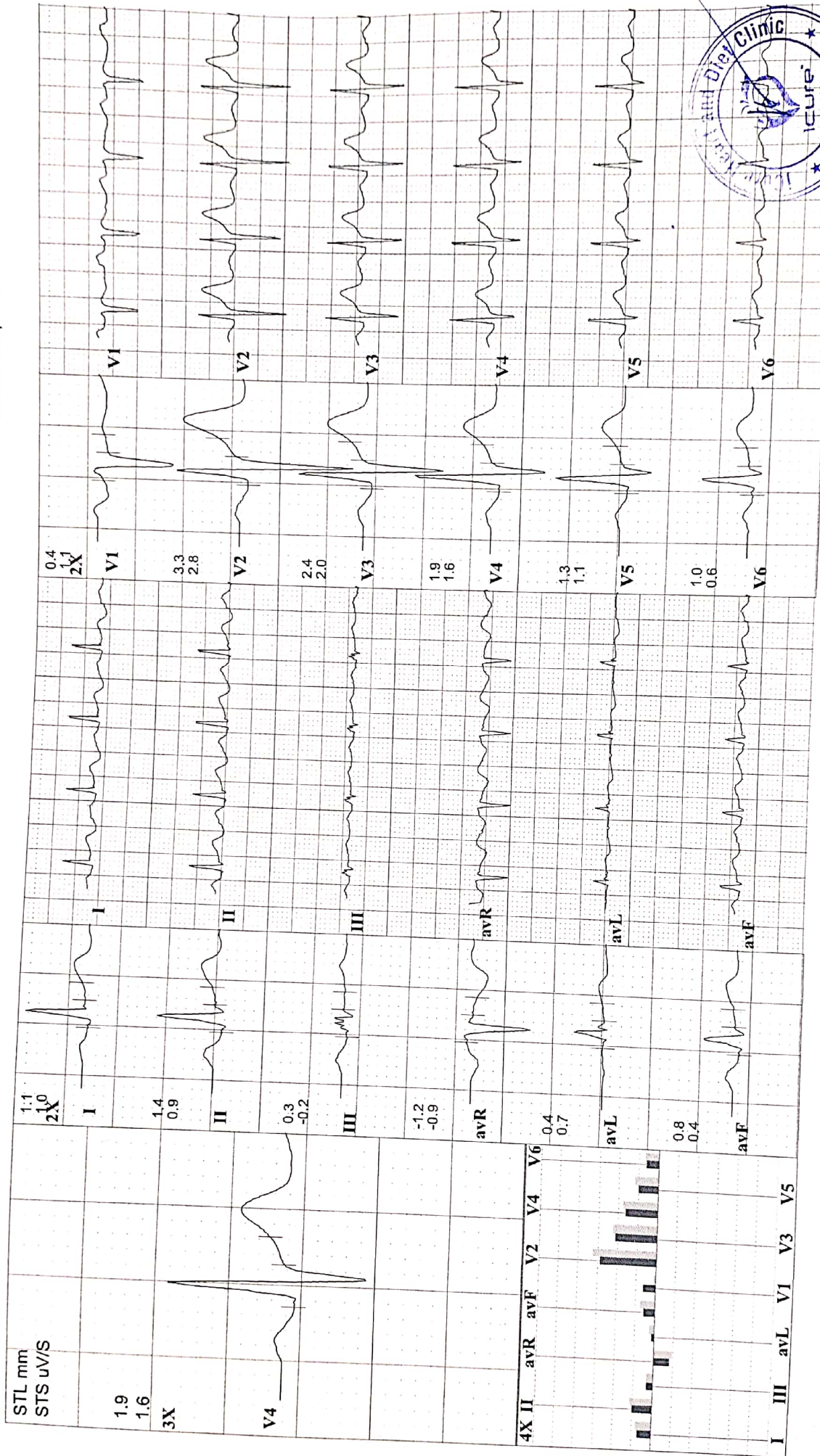

iCure Heart Care

402, Epsilon Tower, Race Course Road, Vadodara

Linked Medians
S3

10 mm/mV
25 mm/S
Median Sweep 25 mm/S

Gain:
Sweep:

Filter: 0.1 - 100 Hz
BLC: On
Notch: On

Speed: 2.7 km/h
Grade: 10 %
Protocol: M. Bruce

Hi: 117
Met: 4.8
BP: 130/90 mmHg
Curr Time: 09:19

Target Hr: 62 % of 186
Ex Time: 09:00

Post J: 71 mS

Y 680
34 Yrs/M
Date: 02/10/2021 Time: 10:03 AM
RABI RANJAN MOHAPATRA
Kg / Ht- cms
Ref.No.:





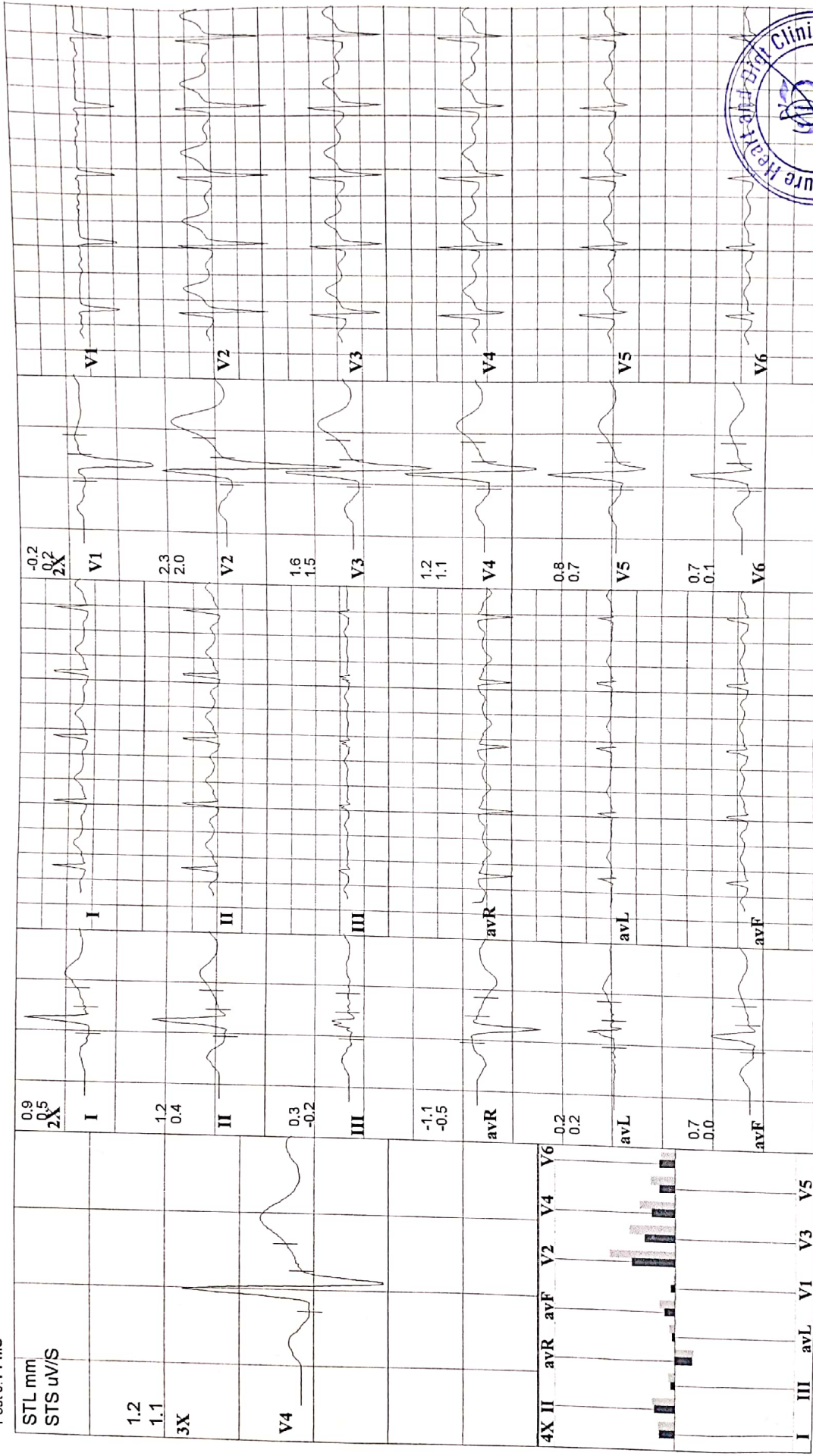

iCure Heart Care

402, Epsilon Tower, Race Course Road, Vadodara

Y 680
 34 Yrs/ M
 Date: 02/10/2021 Time: 10:03 AM
 Post J: 67 mS

RABI RANJAN MOHAPATRA
 Kg / Ht- cms Ref.No.:
 Speed: 4 kmh Hr: 127
 Grade: 12 % Mets: 6.9
 Protocol: M. Bruce BP: 130/90 mmHg Curr Time: 12:19

Target Hr: 68 % of 186
 Filter: 0.1 - 100 Hz Gain: 10 mm/mV
 BLC: On Sweep: 25 mm/S
 Median Sweep: 25 mm/S

Linked Medians

S4



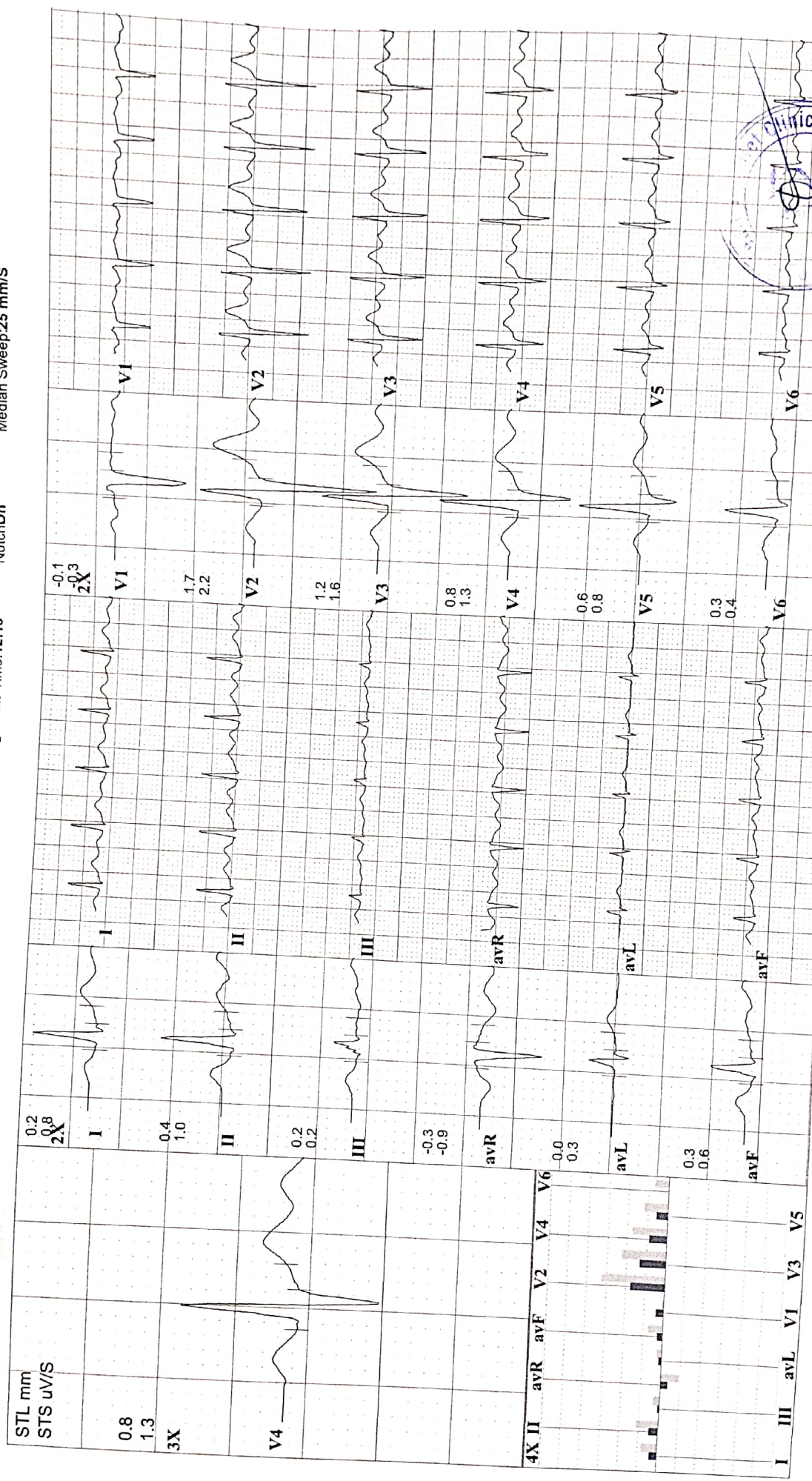

iCure Heart Care

402, Epsilon Tower, Race Course Road, Vadodara

Y 680
34 Yrs/ M
Date: 02/10/2021 Time: 10:03 AM
Post J: 64 mS

Speed: 5.4 kmh Hr: 145
Grade: 14% Meis: 9.5
Protocol: M. Bruce BP: 140/100 mmHg Curr Time: 15:19

Target Hr: 77 % of 186
Filter: 0.1 - 100 Hz
Gain: 10 mm/mV
Sweep: 25 mm/S
Median Sweep: 25 mm/S

Linked Medians

S5



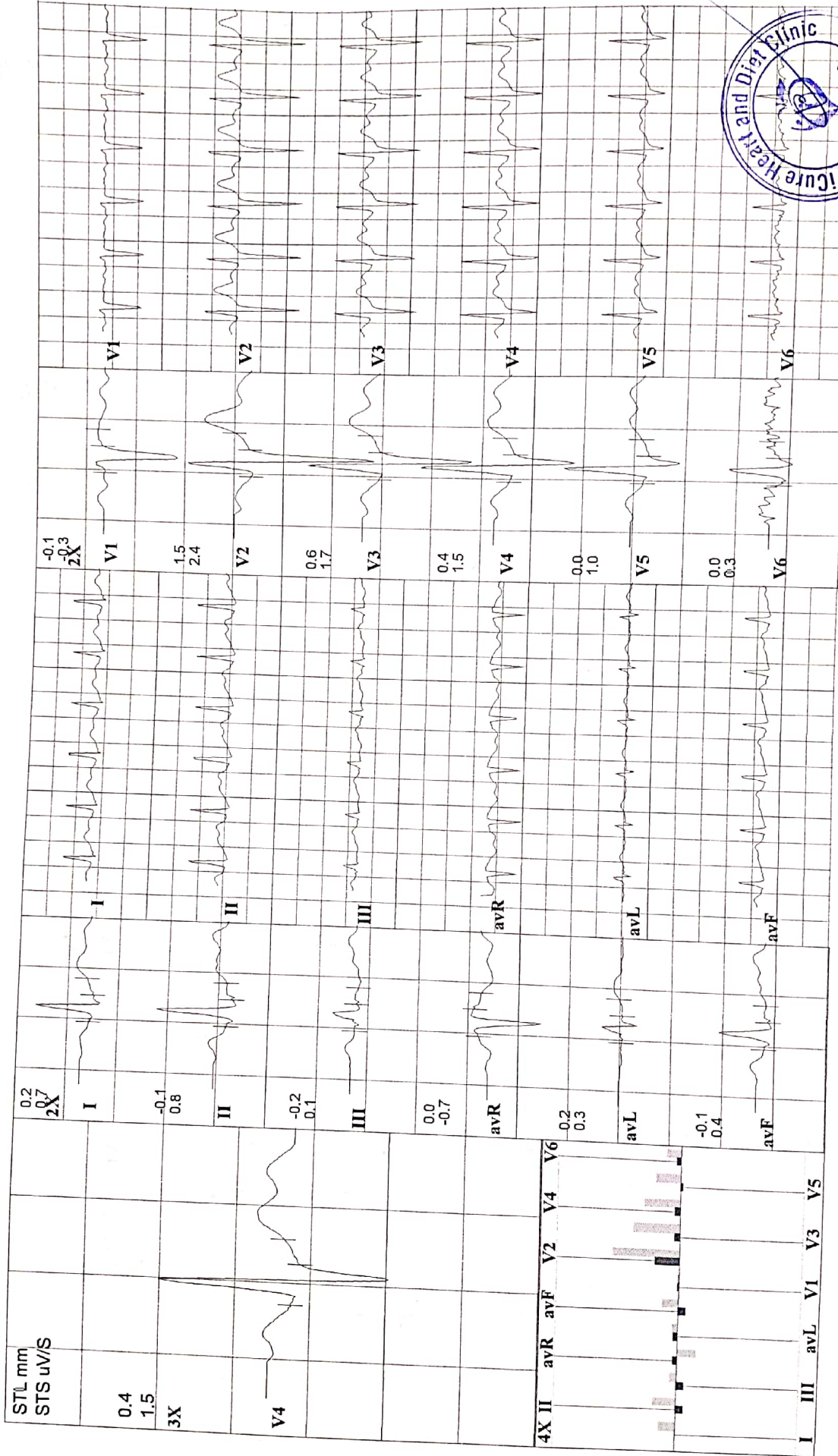

iCure Heart Care

402, Epsilon Tower, Race Course Road, Vadodara

Y 680
 34 Yrs/M
 Date: 02/10/2021 Time: 10:03 AM
 Post J: 60 ms

Speed: 6.7 kmh Hr: 164
 Grade: 16 % Mets: 12.1
 Protocol: M. Bruce BP: 150/100 mmHg Curr Time: 16:56

Target Hr: 88 % of 186
 Filter: 0.1 - 100 Hz Gain: 10 mm/mV
 Ex Time: 16:37 Sweep: 25 mm/S
 Median Sweep: 25 mm/S

Linked Medians
Peak Ex





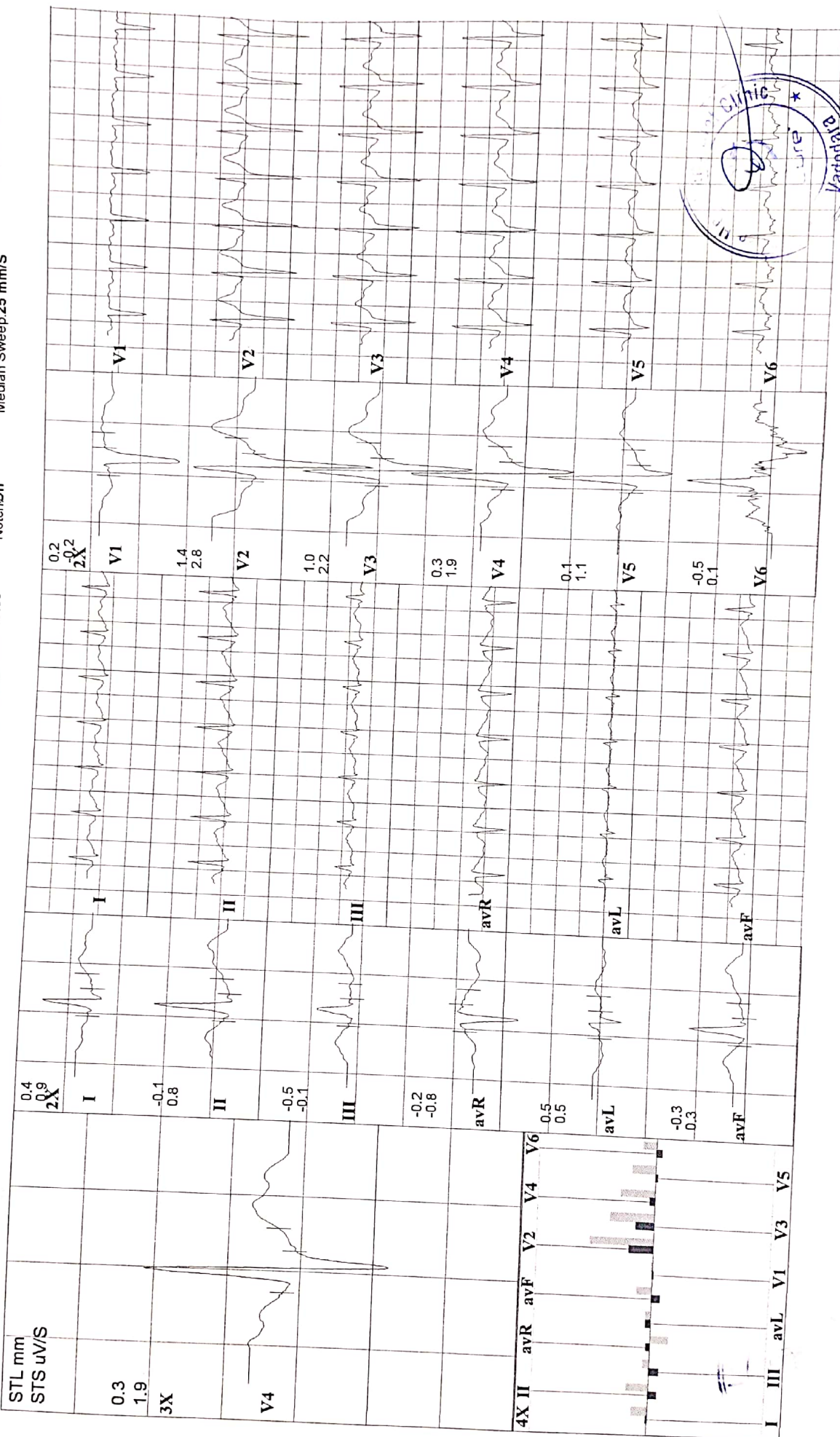

iCure Heart Care

402, Epsilon Tower, Race Course Road, Vadodara

Y 680
 34 Yrs/M
 Date: 02/10/2021 Time: 10:03 AM
 Post J.60 mS

Speed: 6.7 kmh Hr: 163
 Grade: 16 % Mets: 12.1
 Protocol: M. Bruce BP: 150/100 mmHg Cur Time: 17:07

Target Hr: 87 % of 186
 Ex Time: 16:37
 Filter: 0.1 - 100 Hz Gain: 10 mm/mV
 BLC: On Sweep: 25 mm/s
 NotchOn Median Sweep 25 mm/s



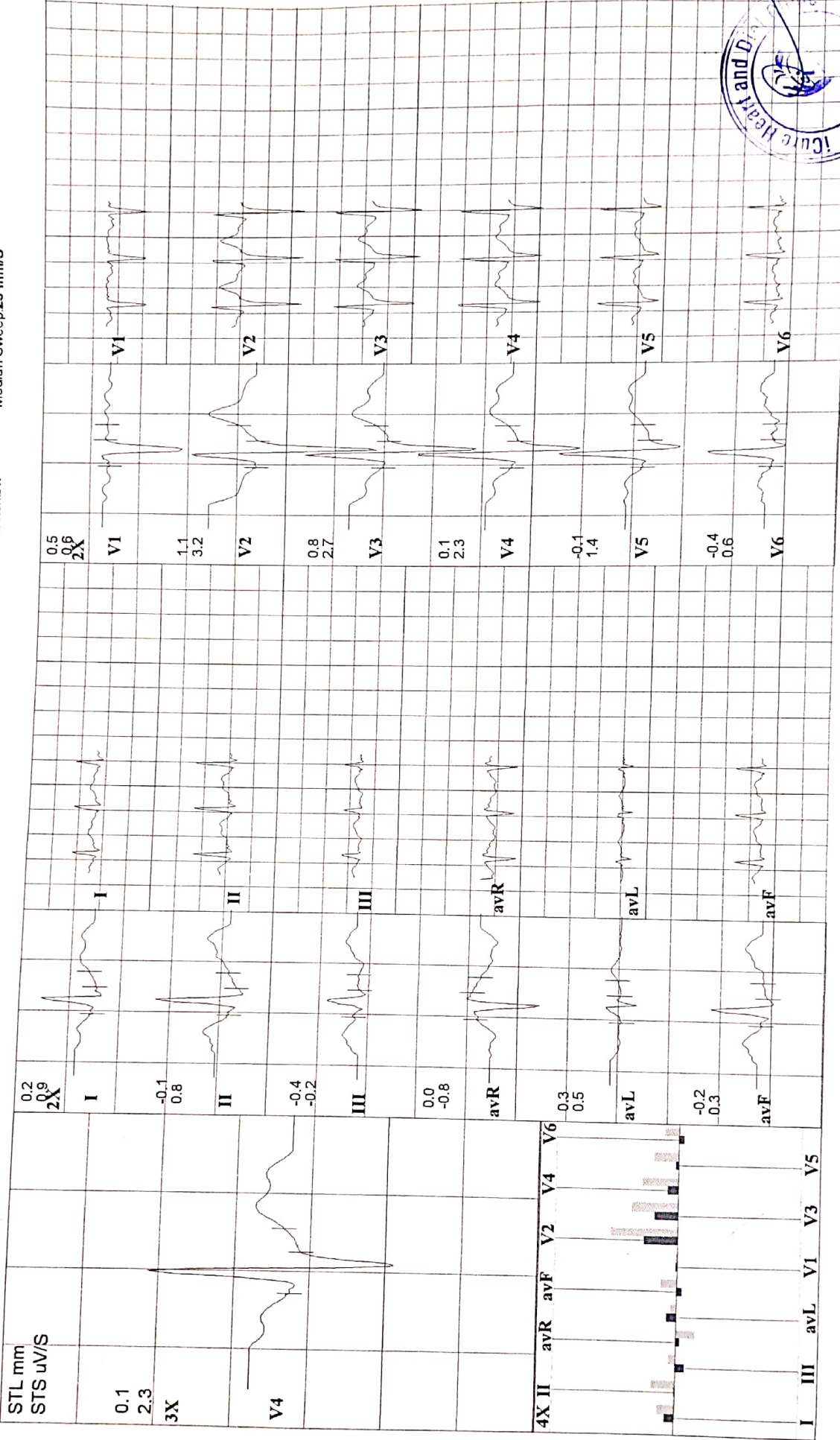

Y 680
34 Yrs/M
Date: 02/10/2021 Time: 10:03 AM
Post J: 60 mS

RABI RANJANMOHAPATRA
Kg / Ht- cms Ref.No.:
Date: 02/10/2021 Time: 10:03 AM

iCure Heart Care
402, Epsilon Tower, Race Course Road, Vadodara

Speed: — kmh Hr: 89
Grade: — % Mets: 1
Protocol: M. Bruce BP: 120/80 mmHg Curr Time: 00:12

Target Hr: 47 % of 186
Filter: 0.1 - 100 Hz Gain: 10 mm/mV
Sweep: 25 mm/s
Median Sweep: 25 mm/s

Linked Medians
Pre Ex
Standing





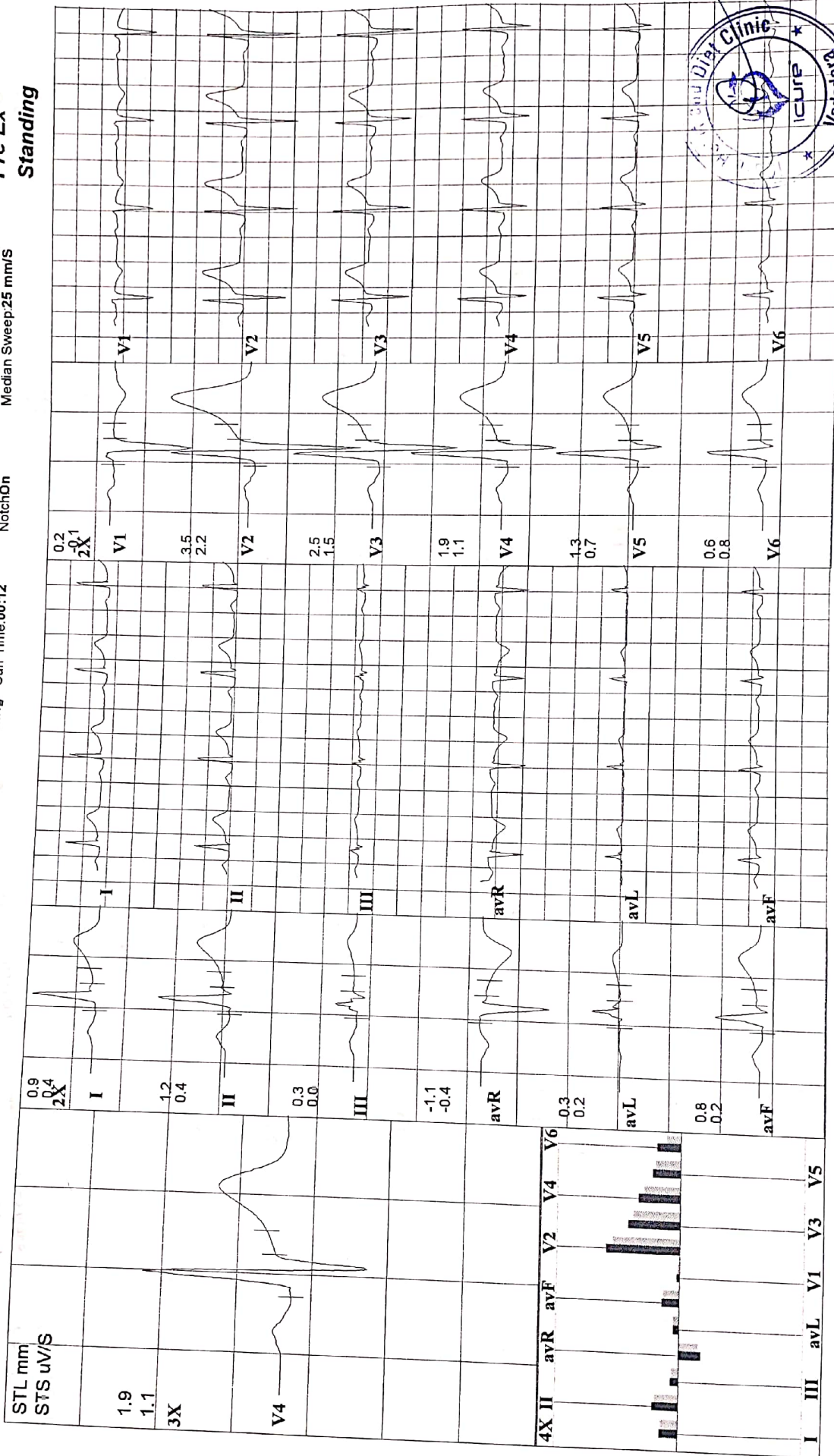

iCure Heart Care

402, Epsilon Tower, Race Course Road, Vadodara

TrueST 3.00

RABI RANJAN MOHAPATRA

34 Yrs/M Kg / Ht- cms

Date: 02/10/2021 Time: 10:03 AM

Post J: 75 mS

Speed: — kmh Hr: 89

Grade: — % Mets: 1

Protocol: M. Bruce BP: 120/80 mmHg

Target Hr: 47 % of 186 Filter: 0.1 - 100 Hz Gain: 10 mm/mV

Ex Time: — min:sec BLC: On Sweep: 25 mm/S

Median Sweep: 25 mm/S

Linked Medians
Pre Ex
Hyp Vent



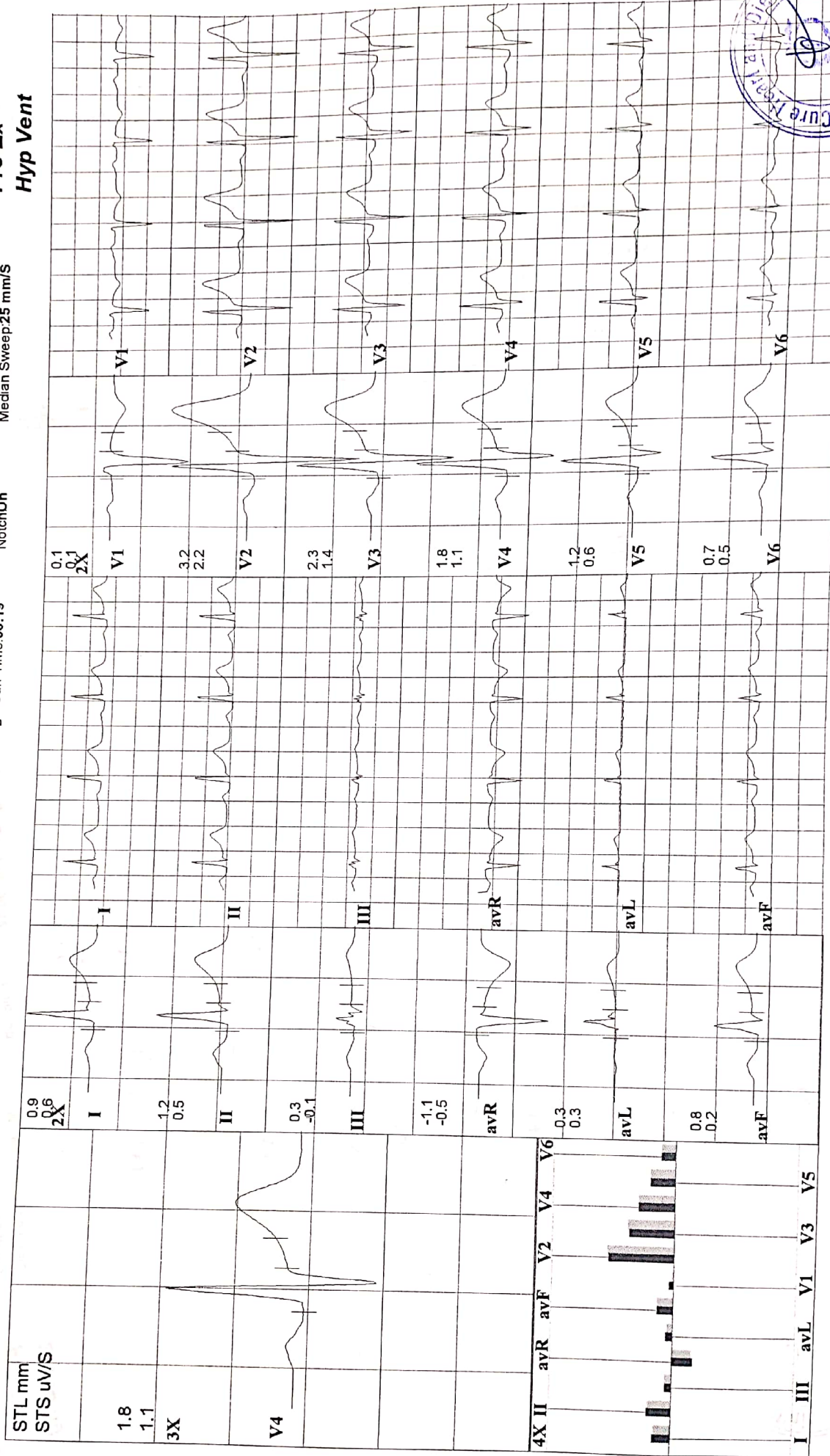

iCure Heart Care

402, Epsilon Tower, Race Course Road, Vadodara

Y 680
 34 Yrs/ M
 Date: 02/10/2021 Time: 10:03 AM
 Post J: 73 mS

RABI RANJAN MOHAPATRA
 Kg/ Ht- cms Ref.No.:

Speed: -- kmh Hr: 89
 Grade: -- % Mets: 1
 Protocol: M. Bruce BP: 120/80 mmHg Curr Time: 00:19

Linked Medians
Pre Ex
Supine

10 mm/mV
 25 mm/s
 Median Sweep: 25 mm/s

Filter: 0.1 - 100 Hz Gain:
 Sweep:
 BLC: On NotchOn



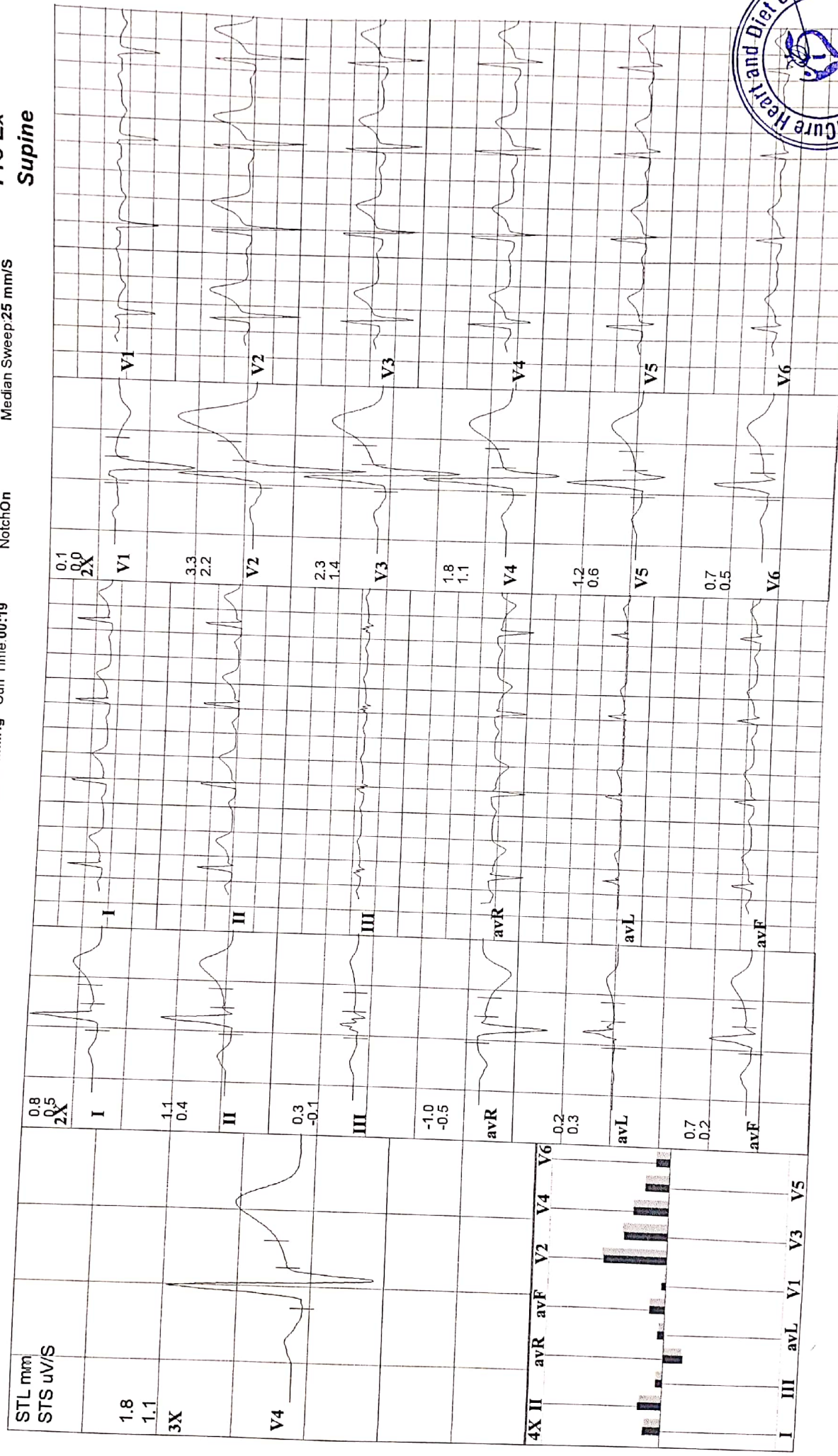

PARAMOUNT DIAGNOSTIC & RESEARCH CENTRE

(A Unit of Paramount Charity Trust)

Radiology ■ Pathology ■ Histopathology ■ Molecular Biology



TEST REPORT

Reg. No : 2110100071
 Name : RAJI RAJAN MOHAPATRA
 Age/Sex : 34 Years / Male
 Ref. By :
 Client : ICure Heart & Diet Clinic

Reg. Date : 02-Oct-2021
 Collected On : 02-Oct-2021 12:43
 Approved On : 02-Oct-2021 14:06
 Printed On : 02-Oct-2021 16:00
 Sample Type : Urine

Parameter	Method Name	Result	Unit	Biological Reference Interval
-----------	-------------	--------	------	-------------------------------

URINE ROUTINE EXAMINATION

Physical Examination

Sample		Fasting		
Colour		Pale Yellow		
Appearance		Clear		
pH	Dipstick	6.0		4.6 - 8.0
Sp. Gravity	Dipstick	1.010		1.005 - 1.030

Chemical Examination

Protein Urine	Dipstick	Nil		Nil
Urine Glucose	Dipstick	Nil		Nil
Ketone Bodies	Dipstick	Nil		Nil
Bilirubin	Dipstick	Nil		Nil
Urobilinogen	Dipstick	Nil		Trace
Blood	Dipstick	Trace		Nil
Nitrite	Dipstick	Nil		Nil
Leucocytes	Dipstick	Nil		Nil

Microscopic Examination

Pus Cells		1-2	/hpf	0-5
Red Cells		2-3	/hpf	0-2
Epithelial Cells		1-2	/hpf	0-2
Crystals		Absent		Absent
Casts		Absent		Absent
Bacteria		Absent		Absent

----- End Of Report -----



Note: (LL= Very low, L-Low, H-High, HH-Very High,# =Outsource)

This is an electronically authenticated report.

Page 11 of 11
 Test done from collected sample

Reviewed By: RATIKA

Hiral

Approved by: DR HIRAL PATEL
 M.D.Pathology



RADIOLOGY



RADIOLOGY



PATHOLOGY/MICROBIOLOGY



HISTO/IHC/FLOW CYTO



MOLECULAR/CYTOGENETICS

irs 64 Slice Cardiac CT Scan / MRI / Pathology facility with extra emergency charge for emergency patients. AMBULANCE SERVICE AVAILABLE
 Paramount Complex, Gotri Road, Race Course, Vadodara. Ph.: 2395772, 2397438, 6646333, 6545666

Scanned with CamScanner

PARAMOUNT DIAGNOSTIC & RESEARCH CENTRE

(A Unit of Paramount Charity Trust)

Radiology ■ Pathology ■ Histopathology ■ Molecular Biology



TEST REPORT

Reg. No : 2110100071
 Name : RAÐI RAJAN MOHAPATRA
 Age/Sex : 34 Years / Male
 Ref. By :
 Client : ICure Heart & Diet Clinic

Reg. Date : 02-Oct-2021
 Collected On : 02-Oct-2021 12:43
 Approved On : 02-Oct-2021 14:34
 Printed On : 02-Oct-2021 16:00
 Sample Type : Serum

Parameter	Method Name	Result	Unit	Biological Reference Interval
THYROID FUNCTION TEST				
T3 (Triiodothyronine)	Enhanced Chemiluminescence	1.41	ng/mL	0.970 - 1.69
T4 (Thyroxine)	Enhanced Chemiluminescence	7.82	µg/dL	5.53-11.0
TSH	Chemiluminescence	4.31	µIU/ml	0.465 - 4.68

----- End Of Report -----



Note: (LL= Very low, L-Low, H-High, HH-Very High, # =Outsource) This is an electronically authenticated report.

Page 10 of 11
 Test done from collected sample

Reviewed By : RATIKA

Hiral Patel

Approved by: DR HIRAL PATEL
 M.D.Pathology



RADIOLOGY



RADIOLOGY



PATHOLOGY/MICROBIOLOGY



HISTO/IHC/FLOW CYTO



MOLECULAR/CYTOGENETICS

ours 64 Slice Cardiac CT Scan / MRI / Pathology facility with extra emergency charge for emergency patients. AMBULANCE SERVICE AVAILABLE
 Paramount Complex, Gotri Road, Race Course, Vadodara. Ph.: 2395772, 2397438, 6646333, 6545666
 City Branch : Opp. Brahman Sabha Hall, Pratap Road, Dandiabazar, Vadodara. Ph: 666 22222

Scanned with CamScanner


Heart & General Clinic

iCure Heart & Diet Clinic, 402, Epsilon tower, opp Pasha bhai park, Race course, Vadodara

NAME : RAJIRANJAN MOHAPATRA	AGE: 34 Y/M	DATE : 02/10/2021
-----------------------------	-------------	-------------------

ULTRASOUND WHOLE ABDOMEN

(Screening Only)

Liver is normal in size and shows normal parenchymal reflectivity. No focal lesion is seen. Hepatic veins appear normal. There is no evidence of any dilated intra hepatic biliary radicals.

Portal Vein appears normal in diameter. **Common Bile Duct** is of normal diameter.

Gallbladder is distended with normal wall thickness. There is no evidence of gallstones. No evidence of peri-cholecystic fluid or probe tenderness.

Pancreas is normal in size and shows homogenous reflectivity. There is no evidence of any calcification or ductal dilatation.

Spleen is normal size and shows a homogenous echotexture. There is no evidence of any focal lesion.

Both Kidneys are normal in position and size. They show normal cortical reflectivity and cortico-medullary distinction. Right kidney measures 105x50mm. Left kidney measures 110x57mm. There is no evidence of renal calculi, hydronephrosis or mass seen.

Bladder is well distended and shows normal wall thickness. No evidence of intra-luminal mass or calculi.

Prostate gland is normal in size. It has smooth outlines and normal reflectivity.

There is no evidence of ascites.

No evidence of any gross bowel mass seen.

No evidence of any aorto-caval or mesenteric root lymphadenopathy.

Appendix cannot be imaged. No mass or collection in right iliac fossa.

CONCLUSION: No sonographic abnormality is seen.



DR. MEHUL PRAJAPATI
CONSULTANT RADIOLOGIST




Heart & General Clinic

iCure Heart & Diet Clinic, 402, Epsilon tower, opp Pasha bhai park, Race course, Vadodara

NAME : RANJAN MOHAPATRA	AGE : 34 Y/M	DATE : 02/10/2021
-------------------------	--------------	-------------------

X RAY CHEST (PA)

OBSERVATIONS:

Both the lung fields and apices appear clear.

Both the hilar shadow appears normal.

Cardiac silhouette appears normal.

Both the costophrenic sinuses are clear.

Mediastinal and tracheal shadows are normal.

Both the domes of diaphragm are normal.

Visualized rib cage and clavicle are normal.

COMMENTS:

- **No significant abnormality is seen.**



**DR. MEHUL PRAJAPATI
CONSULTANT RADIOLOGIST**



PARAMOUNT DIAGNOSTIC & RESEARCH CENTRE

(A Unit of Paramount Charity Trust)

Radiology ■ Pathology ■ Histopathology ■ Molecular Biology



TEST REPORT

Reg. No : 2110100071
 Name : RAJ RAJAN MOHAPATRA
 Age/Sex : 34 Years / Male
 Ref. By :
 Client : ICure Heart & Diet Clinic

Reg. Date : 02-Oct-2021
 Collected On : 02-Oct-2021 12:43
 Approved On : 02-Oct-2021 14:53
 Printed On : 02-Oct-2021 16:00
 Sample Type : Serum

Test	Method name	Result	Unit	Biological Reference Interval
Uric Acid	Uricase, Colorimetric	6.00	mg/dL	3.6 - 7.2

----- End Of Report -----



Note: (LL= Very low, L-Low, H-High, HH-Very High, #=Outsource)

This is an electronically authenticated report.

Page 1 of 1 from collected sample

Reviewed By: RATIKA

Hiral Patel

Approved by: DR HIRAL PATEL
 M.D.Pathology



RADIOLOGY



RADIOLOGY



PATHOLOGY/MICROBIOLOGY



HISTO/IHC/FLOW CYTO



MOLECULAR/CYTOGENETICS

64 Slice Cardiac CT Scan / MRI / Pathology facility with extra emergency charge for emergency patients. AMBULANCE SERVICE
 Paramount Complex, Gotri Road, Race Course, Vadodara. Ph.: 2395772
 City Branch : Opp. Brahman Sabha Hall, Pratao Road, Dandia

PARAMOUNT DIAGNOSTIC & RESEARCH CENTRE

(A Unit of Paramount Charity Trust)

Radiology ■ Pathology ■ Histopathology ■ Molecular Biology



TEST REPORT

Reg. No : 2110100071
 Name : RAJ RAJAN MOHAPATRA
 Age/Sex : 34 Years / Male
 Ref. By :
 Client : ICure Heart & Diet Clinic

Reg. Date : 02-Oct-2021
 Collected On : 02-Oct-2021 12:43
 Approved On : 02-Oct-2021 15:28
 Printed On : 02-Oct-2021 16:00
 Sample Type : EDTA

Parameter	Method Name	Result	Unit	Biological Reference Interval
-----------	-------------	--------	------	-------------------------------

HEMOGLOBIN A1 C ESTIMATION

SPECIMEN: BLOOD EDTA

Hb A1C

Capillary Electrophoresis
 Technique

5.2

% of Total Hb

For Screening:
 Diabetes:>6.5%
 Pre-
 Diabetes:5.7%-6.4%
 Non-Diabetes:<5.7%

For Diabetic Patient:
 Poor Control:>7.0%
 Good Control:6.0-7.0%

Mean Blood Glucose

Calculated

107.82

mg/dL

----- End Of Report -----

Note: (LL= Very low, L-Low, H-High, HH-Very High,# =Outsource)

This is an electronically authenticated report.



Test done from collected sample



Reviewed By: SANDHYA



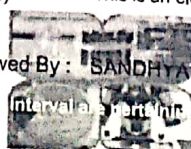

PATHOLOGY/MICROBIOLOGY



Approved by:
 HISTO/IHC/FLOW CYTO

DR HIRAJI
 M.D.Pathology
 MOLECULAR/CYTOGENETICS

PARAMOUNT DIAGNOSTIC & RESEARCH CENTRE

(A Unit of Paramount Charity Trust)

Radiology ■ Pathology ■ Histopathology ■ Molecular Biology



TEST REPORT

Reg. No : 2110100071
 Name : RAJ RAJAN MOHAPATRA
 Age/Sex : 34 Years / Male
 Ref. By :
 Client : ICure Heart & Diet Clinic

Reg. Date : 02-Oct-2021
 Collected On : 02-Oct-2021 12:43
 Approved On : 02-Oct-2021 14:53
 Printed On : 02-Oct-2021 16:00
 Sample Type : Serum

Parameter	Method Name	Result	Unit	Biological Reference Interval
-----------	-------------	--------	------	-------------------------------

CLINICAL BIOCHEMISTRY

UREA	Urease end point reaction	34.00	mg/dL	19.0 - 43.0
BUN	Calculated	15.89	mg/dL	7 - 18

----- End Of Report -----



Note: (LL= Very low, L-Low, H-High, HH-Very High,# =Outsource)

This is an electronically authenticated report.

Page 7 of 11

Test done from collected sample

Reviewed By : SANDHYA

Hiral Patel

Approved by: DR HIRAL PATEL
 M.D.Pathology



RADIOLOGY



RADIOLOGY



PATHOLOGY/MICROBIOLOGY



HISTO/IHC/FLOW CYTO



MOLECULAR/CYTOGENETICS

ours 64 Slice Cardiac CT Scan / MRI / Pathology facility with extra emergency charge for emergency patients. AMBULANCE SERVICE AVAILABLE
 Paramount Complex, Gotri Road, Race Course, Vadodara. Ph.: 2395772, 2397438. 6646333 6545555
 City Branch : Opp. Brahman Sabha Hall, Pratao Road, Dandi

Scanned with CamScanner

PARAMOUNT DIAGNOSTIC & RESEARCH CENTRE

(A Unit of Paramount Charity Trust)

Radiology ■ Pathology ■ Histopathology ■ Molecular Biology



TEST REPORT

Reg. No	: 2110100071	Reg. Date	: 02-Oct-2021
Name	: RAJ RAJAN MOHAPATRA	Collected On	: 02-Oct-2021 12:43
Age/Sex	: 34 Years / Male	Approved On	: 02-Oct-2021 14:04
Ref. By	:	Printed On	: 02-Oct-2021 16:00
Client	: ICure Heart & Diet Clinic	Sample Type	: Serum

Parameter	Method Name	Result
-----------	-------------	--------

BLOOD GROUP & RH

Specimen: EDTA and Serum; Method: Haemagglutination

ABO	Gel Card	'A'
Rh (D)		Positive

----- End Of Report -----



Note: (LL= Very low, L-Low, H-High, HH-Very High,# =Outsource) This is an electronically authenticated report.

Page 2 of 11
Test done from collected sample

Reviewed By: SHRASTI

Approved by: DR HIRAL PATEL
M.D.Pathology



RADIOLOGY



RADIOLOGY



PATHOLOGY/MICROBIOLOGY



HISTO/IHC/FLOW CYTO



MOLECULAR/CYTOGENETICS

24 hours 64 Slice Cardiac CT Scan / MRI / Pathology facility with extra emergency charge for emergency patients. AMBULANCE SERVICE AVAILABLE

Paramount Complex, Gotri Road, Race Course, Vadodara. Ph.: 2395772, 2397438, 6646333, 6545666
City Branch : Opp. Brahman Sabha Hall, Pratap Road, Dandiabazar, Vadodara. Ph.: 0265-2423233, 6450102, 6647222

Scanned with CamScanner

PARAMOUNT DIAGNOSTIC & RESEARCH CENTRE

(A Unit of Paramount Charity Trust)

Radiology ■ Pathology ■ Histopathology ■ Molecular Biology



TEST REPORT

Reg. No : 2110100071
 Name : RAJ RAJAN MOHAPATRA
 Age/Sex : 34 Years / Male
 Ref. By :
 Client : ICure Heart & Diet Clinic

Reg. Date : 02-Oct-2021
 Collected On : 02-Oct-2021 12:43
 Approved On : 02-Oct-2021 15:49
 Printed On : 02-Oct-2021 16:00

Parameter	Method Name	Result	Unit	Reference Interval
Fasting Blood Sugar (FBS)	Glucose Oxidase-Peroxidase	93.3	mg/dL	74 - 106
Urine Glucose -F	Dipstick	Nil		NIL
Urine Acetone -F	Dipstick	Nil		NIL
Post Prandial Blood Sugar (PPBS)	Glucose Oxidase-Peroxidase	105.7	mg/dL	Normal: < 140 Prediabetes: 140-199 Diabetes: >= 200
Urine Glucose- PP	Dipstick	S.N.R		NIL
Urine Acetone- PP	Dipstick	S.N.R		NIL

Criteria for the diagnosis of diabetes as per American diabetes association .

1. HbA1c >= 6.5*

Or

2. Fasting plasma glucose >=126 gm/dL. Fasting is defined as no caloric intake at least for 8 hrs.

Or

3. Two hour plasma glucose >= 200mg/dL during an oral glucose tolerance test by using a glucose load containing equivalent of 75 gm (anhydrous) glucose dissolved in water.

Or

4. In a patient with classic symptoms of hyperglycemia or hyperglycemic crisis, a random plasma glucose >= 200 mg/dL.

*In the absence of unequivocal hyperglycemia, criteria 1-3 should be confirmed by repeat testing.

American diabetes association. Standards of medical care in diabetes 2011. Diabetes care 2011;34:S11.

----- End Of Report -----



*Note: (LL= Very low, L-Low, H-High, HH-Very High)

This is an electronically authenticated report.

Page 3 of 11
 Test done from collected sample

Reviewed By : RATIKA

Hiral Patel

Approved by: DR HIRAL PATEL
 M.D.Pathology



RADIOLOGY



RADIOLOGY



PATHOLOGY/MICROBIOLOGY



HISTO/IHC/FLOW CYTO



MOLECULAR/CYTOGENETICS

24 hours 64 Slice Cardiac CT Scan / MRI / Pathology facility with extra emergency charge for emergency patients. AMBULANCE SERVICE AVAILABLE
 Paramount Complex, Gotri Road, Race Course, Vadodara. Ph.: 2395772, 2397433, 6646333, 6545666
 City Branch : Opp. Brahman Sabha Hall, Pratap Road, Dandiabazar, Vadodara. Ph.: 0265-2423233, 6450102, 6647222

PARAMOUNT DIAGNOSTIC & RESEARCH CENTRE

(A Unit of Paramount Charity Trust)

Radiology ■ Pathology ■ Histopathology ■ Molecular Biology



TEST REPORT

Reg. No : 2110100071
 Name : RAJ RAJAN MOHAPATRA
 Age/Sex : 34 Years / Male
 Ref. By :
 Client : ICure Heart & Diet Clinic

Reg. Date : 02-Oct-2021
 Collected On : 02-Oct-2021 12:43
 Approved On : 02-Oct-2021 14:53
 Printed On : 02-Oct-2021 16:00
 Sample Type : Serum

Parameter	Method Name	Result	Unit	Biological Reference Interval
-----------	-------------	--------	------	-------------------------------

CLINICAL BIOCHEMISTRY

Creatinine	Enzymatic & IFCC- IDMS Reference Standardized	0.69	mg/dL	0.6 - 1.3
EGFR	Calculated	140	ml/min/1.73 m ²	> 60

----- End Of Report -----



Note: (LL= Very low, L-Low, H-High, HH-Very High,# =Outsource)

This is an electronically authenticated report.

Page 6 of 11
 Test done from collected sample

Reviewed By : SANDHYA

Hiral Patel

Approved by: DR HIRAL PATEL
 M.D.Pathology



RADIOLOGY



RADIOLOGY



PATHOLOGY/MICROBIOLOGY



HISTO/IHC/FLOW CYTO



MOLECULAR/CYTOGENETICS

ours 64 Slice Cardiac CT Scan / MRI / Pathology facility with extra emergency charge for emergency patients. AMBULANCE SERVICE AVAILABLE
 Paramount Complex, Gotri Road, Race Course, Vadodara. Ph.: 2395772, 2397438, 6646333, 6545666
 City Branch : Opp. Brahman Sabha Hall, Pratao Road, Dandiabazar, Vadodara. Ph. : 2395772, 2397438, 6646333, 6545666

Scanned with CamScanner



TEST REPORT

Reg. No : 2110100071
 Name : RAJ RAJAN MOHAPATRA
 Age/Sex : 34 Years / Male
 Ref. By :
 Client : ICure Heart & Diet Clinic

Reg. Date : 02-Oct-2021
 Collected On : 02-Oct-2021 12:43
 Approved On : 02-Oct-2021 15:53
 Printed On : 02-Oct-2021 16:00
 Sample Type : EDTA

Parameter	Method Name	Result	Unit	Biological Reference Interval
-----------	-------------	--------	------	-------------------------------

COMPLETE BLOOD COUNT (CBC)

Hb Indices				
Hemoglobin	Photometric measurement	L 12.9	g/dL	13.0 - 17.0
RBC Count	Electrical Impedance	4.50	million/cmm	4.5 - 5.5
Hematocrit	Calculated	L 39.1	%	40 - 54
MCV	Derived from RBC Histogram	86.9	fL	83 - 101
MCH	Calculated	28.7	Pg	27 - 32
MCHC	Calculated	33.0	g/dL	31.5 - 34.5
RDW - SD	Derived from RBC Histogram	43.3	fL	35.1 - 48.9
WBC Count	Electrical Impedance	5800	/cmm	4000 - 10000
Platelets				
Platelet Count	Electrical Impedance	276000	/cmm	150000 - 410000
W.B.C. Differential Count				
Neutrophils (%)	Microscopy	48.3	%	38 - 70
Lymphocytes (%)	Microscopy	40.5	%	20 - 45
Eosinophils (%)	Microscopy	2.6	%	1 - 6
Monocytes (%)	Microscopy	8.4	%	0 - 11
Basophils (%)	Microscopy	0.2	%	0 - 1
Neutrophils (Abs)	Calculated	2800	/cmm	1800 - 7000
Lymphocytes (Abs)	Calculated	2300	/cmm	1000 - 4800
Eosinophils (Abs)	Calculated	200	/cmm	upto 450
Monocytes (Abs)	Calculated	500	/cmm	upto 800
Basophils (Abs)	Calculated	0	/cmm	upto 100
Erythrocyte Sedimentation Rate				
ESR (After 1 hour)	Modified Westergren Method	H 28	mm/hr	0 - 14

----- End Of Report -----



Note: (LL= Very low, L-Low, H-High, HH-Very High, # =Outsource)

This is an electronically authenticated report.



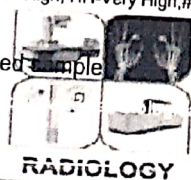

PARAMOUNT DIAGNOSTIC & RESEARCH CENTRE

(A Unit of Paramount Charity Trust)

Radiology ■ Pathology ■ Histopathology ■ Molecular Biology



TEST REPORT

Reg. No : 2110100071
 Name : RABI RAJAN MOHAPATRA
 Age/Sex : 34 Years / Male
 Ref. By :
 Client : ICure Heart & Diet Clinic

Reg. Date : 02-Oct-2021
 Collected On : 02-Oct-2021 12:43
 Approved On : 02-Oct-2021 14:52
 Printed On : 02-Oct-2021 16:00
 Sample Type : Serum

Parameter	Method Name	Result	Unit	Biological Reference Interval
LIPID PROFILE				
Triglyceride	Enzymatic Reaction With Glycerol Kinase	92.1	mg/dL	Normal : < 150.0 Borderline : 150-199 High : 200-499 Very High : > 500.0
Cholesterol	Cholesterol Oxidase	172	mg/dL	Desirable : < 200.0 Borderline High : 200-239 High : > 240.0
HDL Cholesterol	Direct Measure PTA/MgCl2 L	34.6	mg/dL	Major risk factor for heart disease < 40 Normal 40-59 considered protective against heart disease >= 60
LDL CHOLESTEROL	Calculated	H 118.98	mg/dL	Optimal : < 100.0 Near / above optimal : 100-129 Borderline High : 130-159 High : 160-189 Very High : >190.0
VLDL	Calculated	18.42	mg/dL	
Cholesterol /HDL Ratio	Calculated	4.97		15 - 35
LDL / HDL RATIO	Calculated	3.44		0 - 5.0 0 - 3.5

End Of Report



Note: (LL= Very low, L-Low, H-High, HH-Very High,# =Outsource)

This is an electronically authenticated report.



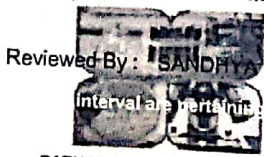

PARAMOUNT DIAGNOSTIC & RESEARCH CENTRE

(A Unit of Paramount Charity Trust)

Radiology ■ Pathology ■ Histopathology ■ Molecular Biology



TEST REPORT

Reg. No : 2110100071
 Name : RABJI RAJAN MOHAPATRA
 Age/Sex : 34 Years / Male
 Ref. By :
 Client : ICure Heart & Diet Clinic

Reg. Date : 02-Oct-2021
 Collected On : 02-Oct-2021 12:43
 Approved On : 02-Oct-2021 14:52
 Printed On : 02-Oct-2021 16:00
 Sample Type : Serum

Parameter	Method Name	Result	Unit	Biological Reference Interval
LIVER FUNCTION TEST				
Total Bilirubin	Spectrophotometric	0.42	mg/dL	0.1 - 1.2
Conjugated Bilirubin	Spectrophotometric	0.05	mg/dL	0.0 - 0.3
Unconjugated Bilirubin	Spectrophotometric	0.37	mg/dL	0.0 - 1.1
SGPT	UV with P5P-IFCC	26	U/L	< 50
SGOT	UV with P5P	26	U/L	15 - 46
Alkaline Phosphatase	PNPP-AMP Buffer-IFCC	78	U/L	30 - 116
Total Protein	Biurate, endpoint	7.22	g/dL	6.4 - 8.2
S.Albumin	Bromocresol Green	3.91	g/dL	3.5 - 5.0
Globulin	Calculated	3.31		2.3 - 3.5
A/G Ratio	Calculated	1.18		0.8 - 2.0
GGT	Szasz method	28	U/L	12 - 58

----- End Of Report -----



Note: (LL= Very low, L-Low, H-High, HH-Very High, # =Outsource)

This is an electronically authenticated report.

Page 5 of 11

Test done from collected sample

Reviewed By: RATIKA

Hiral Patel

Approved by: DR HIRAL PATEL
 M.D.Pathology



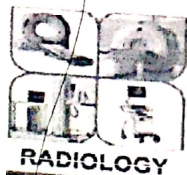

RADIOLOGY



RADIOLOGY



PATHOLOGY/MICROBIOLOGY



HISTO/HC/FLOW CYTO



MOLECULAR/CYTOGENETICS

hours 64 Slice Cardiac CT Scan / MRI / Pathology facility with extra emergency charge for emergency patients. AMBULANCE SERVICE AVAILABLE
 Paramount Complex, Gotri Road, Race Course, Vadodara. Ph.: 2395772, 2397438. 6646333 55A5555
 City Branch : Oop. Brahman Sabha Hall, Pratap Road, Vadodara.

Scanned with CamScanner

PARAMOUNT DIAGNOSTIC & RESEARCH CENTRE

(A Unit of Paramount Charity Trust)

Radiology ■ Pathology ■ Histopathology ■ Molecular Biology



TEST REPORT

Reg. No : 2110100071
 Name : RAJI RAJAN MOHAPATRA
 Age/Sex : 34 Years / Male
 Ref. By :
 Client : ICure Heart & Diet Clinic

Reg. Date : 02-Oct-2021
 Collected On : 02-Oct-2021 12:43
 Approved On : 02-Oct-2021 14:34
 Printed On : 02-Oct-2021 16:00
 Sample Type : Serum

Parameter	Method Name	Result	Unit	Biological Reference Interval
-----------	-------------	--------	------	-------------------------------

THYROID FUNCTION TEST

T3 (Triiodothyronine)	Enhanced Chemiluminescence	1.41	ng/mL	0.970 - 1.69
T4 (Thyroxine)	Enhanced Chemiluminescence	7.82	µg/dL	5.53-11.0
TSH	Chemiluminescence	4.31	µIU/ml	0.465 - 4.68

----- End Of Report -----



Note: (LL= Very low, L-Low, H-High, HH-Very High, # =Outsource)

This is an electronically authenticated report.

Page 10 of 11
 Test done from collected sample

Reviewed By : RATIKA

Hiral

Approved by: DR HIRAL PATEL
 M.D.Pathology



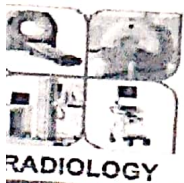

RADIOLOGY



RADIOLOGY



PATHOLOGY/MICROBIOLOGY



HISTO/IHC/FLOW CYTO



MOLECULAR/CYTOGENETICS

64 Slice Cardiac CT Scan / MRI / Pathology facility with extra emergency charge for emergency patients. AMBULANCE SERVICE AVAILABLE
 Paramount Complex, Gotri Road, Race Course, Vadodra. Ph: 2222222
 City Branch : Opp. Brahmin Temple, Vadodra. Ph: 2222222

Scanned with CamScanner