

Patient Name	: Mr. ANIL KUMAR IMMADI	Age	: 37 Y/M
UHID	: CKON.0000418557	OP Visit No	: CKONOPV610920
Reported By:	: Dr. RAMU ANKAM	Conducted Date	: 15-10-2023 08:13
Referred By	: SELF		

### ECG REPORT


#### Observation :-

1. Normal Sinus Rhythm.
2. Heart rate is 89 beats per minutes.
3. No pathological Q wave or S-T,T changes seen.
4. Normal P,Q,R,S,T waves and axis.
5. No evidence of chamber, hypertrophy or enlargement seen.

#### Impression:

Normal Sinus Rhythm.

----- END OF THE REPORT -----



Dr. RAMU ANKAM

---

#### Apollo Health and Lifestyle Limited

(CIN - U85110TG2000PLC046089) Regd. Office: 7-1-617/A, 7<sup>th</sup> Floor, Imperial Towers, Ameerpet, Hyderabad-500016, Telangana.

#### APOLLO CLINICS NETWORK

Andhra Pradesh: **Tirupati** (Sankarambadi Circle) **Vizag** (Seethamma Peta)

Telangana: **Hyderabad** (AS Rao Nagar | Chanda Nagar | Jubilee Hills | Kondapur | Nallakunta | Nizampet | SR Nagar | Vanasthalipuram)

Online appointments: [www.apolloedoc.in](http://www.apolloedoc.in) | Online reports: <https://phr.apolloclinic.com> | [www.apolloclinic.com](http://www.apolloclinic.com)

TO BOOK AN APPOINTMENT



**1860 500 7788**



AGE: 37  
 Measurement Results:  
 QRS : 104 ms  
 QT/QTcB : 350 / 427 ms  
 PR : 130 ms  
 P : 84 ms  
 RR/PP : 672 / 670 ms  
 P/QRS/T : 40 / 40 / 25 degrees  
 QTc/QTcBD : 36 / 44 ms  
 Sokolow NK : 1.8 mV  
 NK : 12

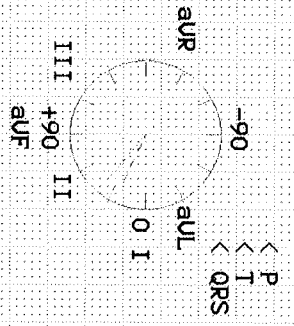

Interpretation:  
 RSR' pattern  
 probably normal ECG

Unconfirmed report.

*Handwritten signature*

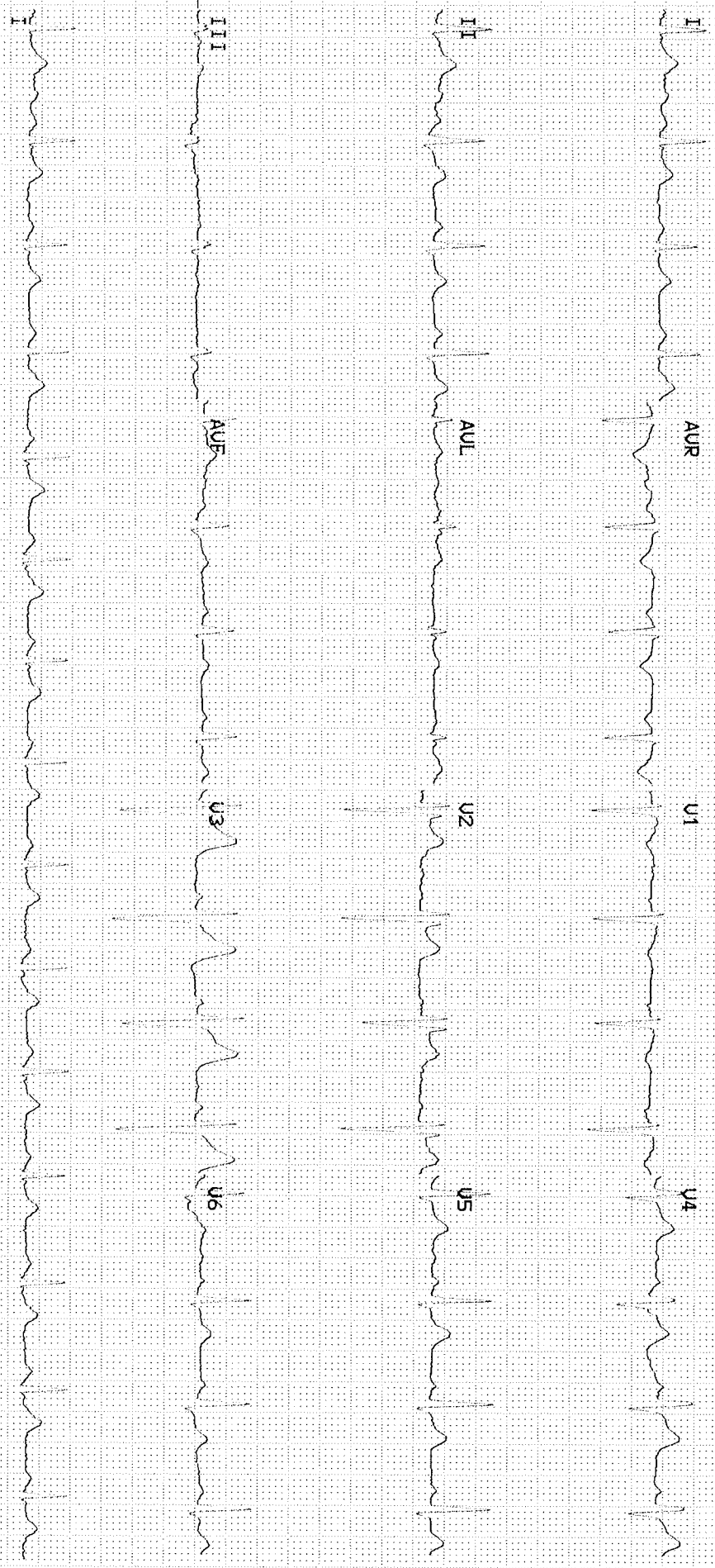

Patient Name	: Mr. ANIL KUMAR IMMADI	Age	: 37 Y/M
UHID	: CKON.0000418557	OP Visit No	: CKONOPV610920
Conducted By:	: Dr. RAMU ANKAM	Conducted Date	: 14-10-2023 16:51
Referred By	: SELF		

**2D-ECHO WITH COLOUR DOPPLER**

Dimensions:

Ao (ed)	3.3 CM
LA (es)	3.5 CM
LVID (ed)	4.6 CM
LVID (es)	2.4 CM
IVS (Ed)	1.1 CM
LVPW (Ed)	1.1 CM
EF	65.00%
%ED	35.00%

MITRAL VALVE : NORMAL

AML NORMAL

PML NORMAL

AORTIC VALVE NORMAL

TRICUSPID VALVE NORMAL

RIGHT VENTRICLE NORMAL

INTER ATRIAL SEPTUM INTACT

INTER VENTRICULAR SEPTUM INTACT

AORTA NORMAL

RIGHT ATRIUM NORMAL

LEFT ATRIUM NORMAL

Pulmonary Valve NORMAL

PERICARDIUM NORMAL

LEFT VENTRICLE:

NO REGIONAL WALL MOTION ABNORMALITY

COLOUR AND DOPPLER STUDIES

PV: 0.8 m/s

AV: 1.1 m/s

A: 0.9 m/s

RV: 0.6 m/s

**Apollo Health and Lifestyle Limited**

(CIN - U85110TG2000PLC046089) Regd. Office: 7-1-617/A, 7<sup>th</sup> Floor, Imperial Towers, Ameerpet, Hyderabad-500016, Telangana.

**APOLLO CLINICS NETWORK**

**Andhra Pradesh: Tirupati** (Sankarambadi Circle) **Vizag** (Seethamma Peta)

**Telangana: Hyderabad** (AS Rao Nagar | Chanda Nagar | Jubilee Hills | Kondapur | Nallakunta | Nizampet | SR Nagar | Vanasthalipuram)


Online appointments: [www.apolloedoc.in](http://www.apolloedoc.in) | Online reports: <https://phr.apolloclinic.com> | [www.apolloclinic.com](http://www.apolloclinic.com)

TO BOOK AN APPOINTMENT



**1860 500 7788**

IMPRESSION:-  
NORMAL CHAMBERS  
NO BWMA  
GOOD LV/ RV SYSTOLIC FUNCTION  
NO MR/ TR/ PAH  
NO CLOT/ NO PE



Dr. RAMU  
ANKAM

---

**Apollo Health and Lifestyle Limited**

(CIN - U85110TG2000PLC046089) Regd. Office: 7-1-617/A, 7<sup>th</sup> Floor, Imperial Towers, Ameerpet, Hyderabad-500016, Telangana.

**APOLLO CLINICS NETWORK**

**Andhra Pradesh: Tirupati** (Sankarambadi Circle) **Vizag** (Seethamma Peta)

**Telangana: Hyderabad** (AS Rao Nagar | Chanda Nagar | Jubilee Hills | Kondapur | Nallakunta | Nizampet | SR Nagar | Vanasthalipuram)

Online appointments: [www.apolloedoc.in](http://www.apolloedoc.in) | Online reports: <https://phr.apolloclinic.com> | [www.apolloclinic.com](http://www.apolloclinic.com)

TO BOOK AN APPOINTMENT



**1860 500 7788**

Name <i>Ms. Anil kumar Immadi</i>	Date <i>14-10-23</i>
Age	UHID No. <i>418557</i>
<input type="checkbox"/> Male <input type="checkbox"/> Female	Ref. Physician
Ref. Diagnosis	

## Echocardiogram Report

**Echogenicity**  Poor  Adequate  Good      Ht. \_\_\_\_\_ Wt. \_\_\_\_\_ BSA \_\_\_\_\_

DIMENSIONS	NORMAL	DIMENSIONS	NORMAL
Ao (ed) <i>3.3</i> cm	(1.5cm / m2)	IVS (Ed) <i>1.1</i> cm	(0.6 - 1.2 cm)
LA (es) <i>3.5</i> cm	(1.5cm / m2)	LVPW (Ed) <i>1.1</i> cm	(0.6 - 1.1 cm)
RVID (ed) <i>3.2</i> cm	(0.9 cm / m2)	EF <i>65%</i>	(0.62 - 0.85)
LVID (ed) <i>4.6</i> cm	(2.6 - 3.4 cm / m2)	% FD <i>35%</i>	(2.8% - 42%)
LVID (es) <i>2.4</i>			

### MORPHOLOGICAL DATA

Mitral Valve	AML <i>2</i>	Interatrial septum <i>Normal</i>
	PML <i>2</i>	Interventricular septum <i>Normal</i>
Aortic Valve	<i>2</i>	Pulmonary artery <i>2</i>
Tricuspid valve	<i>2</i>	Aorta <i>2</i>
Pulmonary valve	<i>2</i>	Right atrium <i>2</i>
Right ventricle <i>2</i>		Left atrium <i>2</i>

## GLASS PRESCRIPTION

DATE: 14/10/2023.

UHID: 1418557.

PATIENT NAME: Mr. Anil Kumar  
Immadi.

9842180535.  
AGE/ GENDER:  
37/m.

	UAVA	SPH	CYL	AXIS	ADD	BCVA
OD	619 616	+0.25.	-1.50.	90	2	nlb
OS	616 616	f	—	—	2	nlb.

COLOR VISION: BB normal

R/E vision Abnormal.

INSTRUCTIONS:

\* Dual optimized  
bifocal lens.

Bluegray  
Signature  
SIGNATURE



### Bill Of Supply

Name : Mr. ANIL KUMAR IMMADI  
 Age/Gender : 37 Y M  
 Contact No : +918885955555  
 Address : HYD  
 UHID : CKON.0000418557  
 Corporate Name : ARCOFEMI HEALTHCARE LIMITED  
 Plan : ARCOFEMI MEDIWHEEL MALE AHC CREDIT PAN INDIA OP AGREEMENT

Bill No : CKON-OCR-116438  
 Bill/Reg Date : 14.10.2023 08:33  
 Referred by : SELF  
 Center : Kondapur  
 Emp No/Auth Code : 2322356

#	Department	Description Of Service	SAC Code	Qty	Rate	Gross Value	Discount	CGST Rate	CGST Amt	SGST/UTGST Rate	SGST/UTGST Amt	Net Value
1	Package Charges	ARCOFEMI - MEDIWHEEL - FULL BODY ANNUAL PLUS MALE - 2D ECHO - PAN INDIA - FY2324	999312	1	2,000.00	2,000.00	0.00	0.00	0.00	0.00	0.00	2,000.00
											<b>Bill Amount:</b>	2,000.00
											<b>Total Discount:</b>	0.00

You can download your report from "www.apolloclinic.com" Enter user name as CKONOPV610920 and password as 153147







Please log on to AskApollo.com for booking Appointments

**Apollo Health and Lifestyle Limited**  
 (CIN - U65110TG2000PLC115819)  
 Regd. Office: #7-1-617/A, 615 & 616, Imperial Towers, 7th Floor, Ameerpet, Hyderabad 500038, Telangana.  
 www.apollohlt.com | Email ID: enquiry@apollohlt.com | Ph No: 040-4904 7777, Fax No: 4904 7744  
**APOLLO CLINICS NETWORK**  
 Telangana: Hyderabad (AS Reso Nagar | Chanda Nagar | Korlapur | Nallakunta | Nizampet | Manikonda | Uppal | Andhra Pradesh: Vizag  
 (Sethamma Peta) Karnataka: Bangalore (Basavangudi | Bellandur | Electronics City | HSR Layout | Indira Nagar | JP Nagar | Kundalahalli |  
 Koramangala | Sarjapur Road) Mysore (VV Mohalla) Tamil Nadu: Chennai (Anna Nagar | Kotturpuram | T Nagar | Valasaravakkam | Velachery  
 ) Maharashtra: Pune (Aundh | Nigdi Pradhikaran | Viman Nagar | Wanowrie | Kharadi) Uttar Pradesh: Ghaziabad (Indrapuram)

GSTIN: 365AADDCA0735E1Z6  
 Address:  
 #7-1-617/A, 615 & 616, Imperial Towers,  
 7th Floor, Ameerpet, Hyderabad, Telangana.





 	 
<p><b>భారత ప్రభుత్వం</b>  <b>Unique Identification Authority of India</b>  <b>Government of India</b></p> <p>రిజిస్ట్రేషన్ / Enrolment No.: 2052/30851/00368</p> <p>To      ఆంధ్ర కుమార్ ఇమ్మాడి      S/O Subbarao Late      2-18      KORLAPADU      MANDAVALLI MANDALAM      NEAR RAMALAYAM      Mandavalli      Krishna Andhra Pradesh - 521345      8885955555</p> <p>Download Date: 15/09/2015</p> <p>Generation Date: 02/07/2015</p> <p>Validity: unknown</p>  <p>మీ ఆధార్ సంఖ్య / Your Aadhaar No. :  <b>5307 6809 9317</b>      VID : 9164 1754 3929 7917</p> <p><b>నా ఆధార్, నా గుర్తింపు</b></p>	<p>సమాచారం</p> <ul style="list-style-type: none"> <li>ఆధార్ గుర్తింపును ధృవీకరణ, వారుకావాడకే వారు.</li> <li>గుర్తింపును ధృవీకరణ ఆన్లైన్ ఆధారితమే ద్వారా వాడవచ్చు.</li> <li>ఇది ఎలక్ట్రానిక్స్ పద్ధతిలో సృష్టించబడిన లేఖ.</li> </ul> <p><b>INFORMATION</b></p> <ul style="list-style-type: none"> <li>Aadhaar is a proof of identity, not of citizenship.</li> <li>To establish identity, authenticate online.</li> <li>This is electronically generated letter.</li> </ul> <div style="border: 1px solid black; padding: 5px;"> <ul style="list-style-type: none"> <li>ఆధార్ దేశమంతటా ఆమోదించబడుతుంది.</li> <li>ఆధార్ తనివ్వటంలో ప్రభుత్వ మరియు ప్రభుత్వేతర సేవలు అందచేయడంలో సహాయ పడుతుంది.</li> <li>Aadhaar is valid throughout the country.</li> <li>Aadhaar will be helpful in availing Government and Non-Government services in future.</li> </ul> </div>
 <p><b>భారత ప్రభుత్వం</b>  <b>Government of India</b></p>  <p>ఆంధ్ర కుమార్ ఇమ్మాడి      S/O S/O06: 2306/1986      పురుషుడు / MALE</p>  <p><b>5307 6809 9317</b>      VID: 9164 1754 3929 7917</p> <p><b>నా ఆధార్, నా గుర్తింపు</b></p>	 <p><b>భారత ప్రభుత్వం</b>  <b>Unique Identification Authority of India</b></p> <p>సమాచారం:      S/O సబ్బారావు లేట్ 2-18, కోర్లపాడు, వందవల్లి మండలం, మందవల్లి రామలయం, మందవల్లి, కృష్ణా, ఆంధ్ర ప్రదేశ్ - 521345</p> <p><b>Address:</b>      S/O Subbarao Late, 2-18, KORLAPADU, MANDAVALLI MANDALAM, NEAR RAMALAYAM, Mandavalli, Krishna, Andhra Pradesh - 521345</p>  <p><b>5307 6809 9317</b>      VID: 9164 1754 3929 7917</p>

**Fwd: Health Check up Booking Confirmed Request(bobE42796),Package Code-  
PKG10000309, Beneficiary Code-62663**

Anil Kumar <anil.imd@gmail.com>

Sat 10/14/2023 8:26 AM

To: Hitechcity Apolloclinic <hitechcity@apolloclinic.com>

----- Forwarded message -----

From: **Mediwheel** <wellness@mediwheel.in>

Date: Wed, 27 Sep 2023 at 6:50 PM

Subject: Health Check up Booking Confirmed Request(bobE42796),Package Code-  
PKG10000309, Beneficiary Code-62663

To: <anil.imd@gmail.com>

Cc: <customercare@mediwheel.in>

**011-41195959**

**Email:wellness@mediwheel.in**

Dear **MR. IMMADI ANIL KUMAR,**

Please find the confirmation for following request.

**Booking Date** : 26-07-2023  
**Package Name** : Arcofemi MediWheel Full Body Annual Plus Male 2D ECHO (Metro)  
**Name of Diagnostic/Hospital** : Apollo Medical Centre - Kondapur  
**Address of Diagnostic/Hospital** : Kothaguda X Roads, Beside Swagth De-Royal Restaurants ,  
Kondapur - 500084  
**Contact Details** : (040)30166600, 45455444/9392167885  
**City** : Hyderabad  
**State** : Telangana  
**Pincode** : 500084  
**Appointment Date** : 14-10-2023  
**Confirmation Status** : Confirmed  
**Preferred Time** : 8:00am-8:30am  
**Comment** : APPOINTMENT TIME 9:00AM

**Instructions to undergo Health Check:**

1. Please ensure you are on complete fasting for 10-To-12-Hours prior to check
2. During fasting time do not take any kind of medication, alcohol, cigarettes, tobacco or any other liquids (except Water) in the morning.
3. Bring urine sample in a container if possible (containers are available at the Health Check centre).
4. Please bring all your medical prescriptions and previous health medical records with you.
5. Kindly inform the health check reception in case if you have a history of diabetes and cardiac problems.

**For Women:**

1. Pregnant Women or those suspecting are advised not to undergo any X-Ray test.
2. It is advisable not to undergo any Health Check during menstrual cycle.

Request you to reach half an hour before the scheduled time.

In case of further assistance, Please reach out to Team Mediwheel.

© 2023-2024, Arcofemi Healthcare Limited.

**Patient Name** : Mr. ANIL KUMAR IMMADI

**Age/Gender** : 37 Y/M

**UHID/MR No.** : CKON.0000418557

**OP Visit No** : CKONOPV610920

**Sample Collected on** :

**Reported on** : 14-10-2023 17:31

**LRN#** : RAD2125118

**Specimen** :

**Ref Doctor** : SELF

**Emp/Auth/TPA ID** : 2322356

---

**DEPARTMENT OF RADIOLOGY**

---

**X-RAY CHEST PA**

Both lung fields and hila are normal .

No obvious active pleuro-parenchymal lesion seen .


Both costophrenic and cardiophrenic angles are clear .

Both diaphragms are normal in position and contour .

Thoracic wall and soft tissues appear normal.

**CONCLUSION :**

No obvious abnormality seen.



**Dr. VIJAYA KUMAR M**  
**MBBS, DMRD**  
Consultant Radiologist

<b>Patient Name</b>	: Mr. ANIL KUMAR IMMADI	<b>Age/Gender</b>	: 37 Y/M
<b>UHID/MR No.</b>	: CKON.0000418557	<b>OP Visit No</b>	: CKONOPV610920
<b>Sample Collected on</b>	:	<b>Reported on</b>	: 14-10-2023 13:49
<b>LRN#</b>	: RAD2125118	<b>Specimen</b>	:
<b>Ref Doctor</b>	: SELF		
<b>Emp/Auth/TPA ID</b>	: 2322356		

**DEPARTMENT OF RADIOLOGY**

**ULTRASOUND - WHOLE ABDOMEN**

**Liver** appears normal in size and mild increased in echotexture. No focal lesion is seen. PV and CBD normal.No dilatation of the intrahepatic biliary radicals.

**Gall bladder** is well distended.**Hyperechoic focus along the Gall bladder wall measuring 3 mm, S/o?polyp.**

**Spleen** appears normal. No focal lesion seen. Splenic vein appears normal.

**Pancreas** appears normal in echopattern. No focal/mass lesion/calcification. No evidence of peripancreatic free fluid or collection. Pancreatic duct appears normal.

**Both the kidneys** appear normal in size, shape and echopattern. Cortical thickness and CM differentiation are maintained. No calculus / hydronephrosis seen on either side.

Right kidney measures 114 x 40 mm.

Left kidney measures 116 x 44 mm.

**Urinary Bladder** is well distended and appears normal. No evidence of any wall thickening or abnormality. No evidence of any intrinsic or extrinsic bladder abnormality detected.

**Prostate** is enlarged in size measuring **35 x 39 x 34mm,Volume--25cc.**No evidence of necrosis/calcification seen.

**IMPRESSION:-**

**Patient Name** : Mr. ANIL KUMAR IMMADI

**Age/Gender** : 37 Y/M


**\*\*HYPERECHOIC FOCUS ALONG THE GALL BLADDER WALL MEASURING 3 MM S/O?POLYP.**

**\*\*MILD FATTY CHANGES IN LIVER.**

**\*\*GRADE I-PROSTATOMEGALY.**

**Suggest – clinical correlation.**

(The sonography findings should always be considered in correlation with the clinical and other investigation finding where applicable.) It is only a professional opinion, Not valid for medico legal purpose.



**Dr. VIJAYA KUMAR M**  
**MBBS, DMRD**  
Consultant Radiologist