## Chandan Diagnostic Centre, Dehradun



Age / Gender: 32/Female Date and Time: 14th Aug 21 10:26 AM

Patient ID: IDUN0192702122

Patient Name: Mrs.DEEPIKA VERMA-PKG10000239



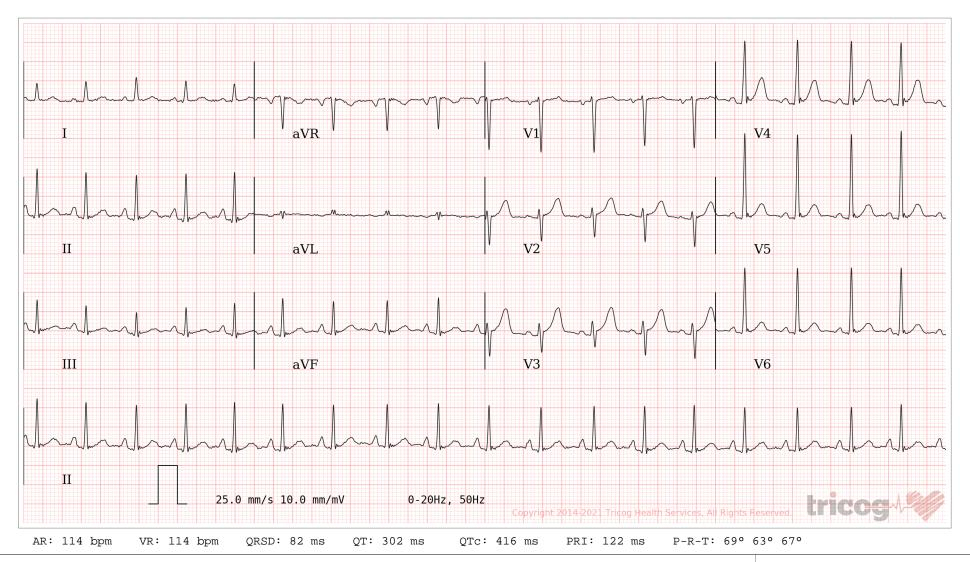

ECG Within Normal Limits: Sinus Tachycardia. Please correlate clinically.

AUTHORIZED BY

REPORTED BY



Dr. Charit Dr Vishwanath, A

MD, DM: Cardiology

63382

Disclaimer: Analysis in this report is based on ECG alone and should only be used as an adjunct to clinical history, symptoms and results of other invasive and non-invasive tests and must be interpreted by a qualified physician.