



PHYSICIAN EXAMINATION

Name :	SANGEETA DAS	Age :	53/FEMALE
Reg.No :	20230309281	DOE :	25/03/2023

Physical Examination:

Height:	149CM	Weight:	59 KG	PULSE:	90	Temperature:	NORMAL
---------	-------	---------	----------	--------	----	--------------	--------

BMI :	26.5	BP :	120/70	SPO2	98%
-------	------	------	--------	------	-----

Chief Complaint :	NO COMPLAINTS
Past History :	NAD
General Examination :	NAD
Systemic Examination :	NAD
INVESTIGATION :	NAD
ADVICE :	NAD


DR. SAURABH JAIN



Savita

Superspeciality Hospital

(A Unit of Solace Healthcare Pvt. Ltd.)

Parivar Char Rasta, Waghodia-Dabhoi Ring Road, Vadodara-390019

☎ 0265-2578844 / 2578849 ✉ mh@savitahospital.com 🌐 savitahospital.com

Examination By Ophthalmologist

Name :	SANGEETA DAS	Age :	53/FEMALE
Reg.No :	20230309281	DOE :	25/03/2023
Present Complaints :	NIL		
Medical History :	NIL		
Examination Of Eye :	NAD		
	NAD	NAD	
External Examination :			
Ati Seg Examination :	A/S WNL	NAD	
Schiotz Tonometry IOP :	RRRL	RRRL	
Fundus :	NILL		
Without Glass	Distant Vision :		
	Near Vision :		
With Glass	Distant Vision : 6/6WITH+0.50DSPH		6/6WITH+0.50DSPH
	Near Vision :N6WITH+2.0 DSPH		N6WITH+2.0DSPH
Colour Vision (With Ishihara Chart) :	WNL		
Advice :	ADDITION BIFOCAL		



DR CHETAN CHAUHAN



EXAMINATION BY DENTAL

Name :	SANGEETA DAS	Age/Sex:	53/M
Reg No :	20230309281	DOE:	25/03/23

Presenting Complaint :	C/O PAIN IN LOWER FRONT TEETH REGION
-------------------------------	---------------------------------------------

Medical History :	NAD
--------------------------	------------

Examination :	PERIAPICAL INFECTION	<table border="1"><tr><td></td><td></td></tr><tr><td>3</td><td></td></tr></table>			3	
3						
	CALCULUS+					

Impression :	NAD
---------------------	------------

Advice :	BRIDGE REMOVAL OF SCALING	<table border="1"><tr><td>3</td><td></td></tr><tr><td>3</td><td>3</td></tr></table>	3		3	3	TAB: KETOROL-DT (1-1-1) (5DAYS) (15) TAB: AUGMENTIN-625(1-0-1) (5DAYS) (10)
3							
3	3						



DR RUSDA MALEK



Examination by GYNAECOLOGIST

Name:	SANGEETA DAS	Age:	53/FEMALE
Reg.No:	20230309281	DOE:	25/03/2023

Presenting Complaint:	NO FRESH COMPLAINTS
-----------------------	---------------------


Medical History :	
M/H:	SUGRGICAL MENOPAUSE-18YEARS
O/H:	G2 P2 A0
OTHER:	2F/ALIVE

EXAMINATION:	
P/A:	SOFT
P/S:	NOT DONE
P/V:	NAD

IMPRESSION:	NAD
ADVICE:	TAB: CALDISON 10DAYS TAB:D /SOL ONCE A WEEK (1 MONTH)




Patient Name :	Sangeeta . Das	Sample No. :	20230316720 
Patient ID :	20230309281	Visit No. :	OPD20230328061
Age / Sex :	53y/-	Call. Date :	25/03/2023 09:04
Consultant :	DR SAURABH JAIN	S. Coll. Date :	25/03/2023 09:43
Ward :	-	Report Date :	25/03/2023 13:19


CBC, ESR

Investigation	Result	Normal Value
Hemoglobin :	11.4 gm/dl	
P.C.V. :	35.2 %	
M.C.V. :	86.7 fL	78 to 100 fL
M.C.H. :	28.1 pg	27 to 31 pg
M.C.H.C. :	32.4 g/dl	32 to 36 g/dl
RDW :	12.4 %	11.5 to 14.0 %
RBC Count :	4.06 X 10 ⁶ / cumm	
Polymorphs :	64 %	38 to 70 %
Lymphocytes :	32 %	15 to 48 %
Eosinophils :	2 %	0 to 6 %
Monocytes :	2 % [L]	3 to 11 %
Total :	100	< 100 > 100
WBC Count :	5600 /cmm	4000 to 10000 /cmm
Platelets Count :	153000 / cmm	1,50,000 to 4,50,000 /cmm
ESR - After One Hour :	8 mm/hr	



Dr. Mehul Desai
M.B.D.C.P
Reg.No.G-9521



Patient Name :	Sangeeta . Das	Sample No. :	20230316720 
Patient ID :	20230309281	Visit No. :	OPD20230328061
Age / Sex :	53y/-	Call. Date :	25/03/2023 09:04
Consultant :	DR SAURABH JAIN	S. Coll. Date :	25/03/2023 09:43
Ward :	-	Report Date :	25/03/2023 15:48

HBA1C

Investigation	Result	Normal Value
Glycosylated Hb :	5.5 %	Near Normal Glycemia : 6 to 7 Excellent Control : 7 to 8 Good Control : 8 to 9 Fair Control : 9 to 10 Poor Control : > 10
Average Plasma Glucose of Last 3 Months :	111.15	


FBS & PPBS

Investigation	Result	Normal Value
Blood Sugar (FBS) :	106 mg/dl [H]	74 - 100 mg/dl
Urine Sugar (FUS) :	Nil	
Blood Sugar (PP2BS) :	108 mg/dl	70 to 120 mg/dl
Urine Sugar (PP2US) :	Nil	



Dr.Mehul Desai
M.B.D.C.P
Reg.No.G-9521



Patient Name :	Sangeeta . Das	Sample No. :	20230316720 
Patient ID :	20230309281	Visit No. :	OPD20230328061
Age / Sex :	53y/-	Call. Date :	25/03/2023 09:04
Consultant :	DR SAURABH JAIN	S. Coll. Date :	25/03/2023 09:43
Ward :	-	Report Date :	25/03/2023 12:39


Blood Group

Investigation	Result	Normal Value
BLOOD GROUP :		
ABO	A	
Rh	Positive	



Dr.Mehul Desai
M.B.D.C.P
Reg.No.G-9521


Patient Name :	Sangeeta . Das	Sample No. :	20230316720 
Patient ID :	20230309281	Visit No. :	OPD20230328061
Age / Sex :	53y/-	Call. Date :	25/03/2023 09:04
Consultant :	DR SAURABH JAIN	S. Coll. Date :	25/03/2023 09:43
Ward :	-	Report Date :	25/03/2023 13:08

Lipid Profile

Investigation	Result	Normal Value
Sample :	Fasting	
Sample Type :	Normal	
Cholesterol (Chol) :	148 mg/dl	Low risk : < 200 Moderate risk : 200 - 239 High risk : > or = 240
Triglyceride :	60 mg/dl	Normal : < 200.0 High : 200 - 499 Very High : > or = 500
HDL Cholesterol :	75 mg/dl	Low risk : >or = 60 mg/dL High risk : Up to 35 mg/dL
LDL :	61 mg/dl [L]	131.0 to 159.0(N) < 130.0(L) > 159.0(H)
VLDL :	12 mg/dl	Up to 0 to 34 mg/dl
LDL/HDL Ratio :	0.81	Low risk : 0.5 to 3.0 Moderate risk : 3.0 to 6.0 Elevted level high > 6.0
Total Chol / HDL Ratio :	1.97	Low Risk : 3.3 to 4.4 Average Risk : 4.4 to 7.1 Moderate Risk : 7.1 to 11.0 High Risk : > 11.0
Total Lipids :	583 mg/dl	400 to 700 mg/dl

Note :- Lipemic samples give high triglyceride value and falsely low LDL value.



Dr.Mehul Desai
M.B.D.C.P
Reg.No.G-9521



Patient Name : Sangeeta . Das

Sample No. : 20230316720



Patient ID : 20230309281

Visit No. : OPD20230328061

Age / Sex : 53y/-

Call. Date : 25/03/2023 09:04

Consultant : DR SAURABH JAIN

S. Coll. Date : 25/03/2023 09:43

Ward : -


Report Date : 25/03/2023 12:39

RENAL FUNCTION TEST

Investigation	Result	Normal Value
Creatinine :	0.7 mg/dl	0.6 - 1.4 mg/dl
Urea :	20 mg/ dl	13 - 45 mg/dl
Uric Acid :	4.7 mg/dl	3.5 - 7.2 mg/dl
Calcium :	8.8 mg/dl	8.5 - 10.5
Phosphorus :	3.9 mg/dl	1.5 - 6.8

Dr.Mehul Desai
M.B.D.C.P
Reg.No.G-9521



Patient Name :	Sangeeta . Das	Sample No. :	20230316720 
Patient ID :	20230309281	Visit No. :	OPD20230328061
Age / Sex :	53y/-	Call. Date :	25/03/2023 09:04
Consultant :	DR SAURABH JAIN	S. Coll. Date :	25/03/2023 09:43
Ward :	-	Report Date :	25/03/2023 12:39

LFT (Liver Function Test)

Investigation	Result	Normal Value
Total Bilirubin :	0.6 mg/dl	0.2 to 1.0 mg/dl
Direct Bilirubin :	0.2 mg/dl	0.0 to 0.2 mg/dl
Indirect Bilirubin :	0.4 mg/dl	0.0 to 0.8 mg/dl
AST (SGOT) :	27 U/L	5 to 34 U/L
ALT (SGPT) :	29 U/L	0 to 55 U/L
Total Protein (TP) :	7.1 g/dL	6.4 to 8.3, g/dl
Albumin (ALB) :	4.1 g/dl	3.5 to 5.2 g/dl
Globulin :	3 g/dl	2.3 to 3.5 g/dl
A/G Ratio :	1.37	
Alkaline Phosphatase (ALP) :	145 U/L	
GAMMA GT. :	20 U/L	7 to 35 U/L



Dr. Mehul Desai
M.B.D.C.P
Reg.No.G-9521



Unipath Specialty Laboratory (Baroda) LLP - Platinum Complex, Opp. HDFC Bank, Nr. Radha Krishna char rasta, Akota, Vadodara - 390020
Mobile: 9998724579 / 8155028222 | Email: info.baroda@unipathllp.in



TEST REPORT

Reg. No. : 30301014553 **Reg. Date** : 25-Mar-2023 12:42 **Collected On** : 25-Mar-2023 12:42
Name : Ms. SANGEETA DAS **Approved On** : 25-Mar-2023 14:24
Age : 53 Years **Gender** : Female **Ref. No.** : **Dispatch At** :
Ref. By : **Tele No.** :
Location : SAVITA SUPERSPECIALTY HOSPITAL @ WAGHODIYA ROAD

Test Name	Results	Units	Bio. Ref. Interval
THYROID FUNCTION TEST			
T3 (triiodothyronine) <i>Method:CLIA</i>	1.10	ng/mL	0.6 - 1.81
T4 (Thyroxine) <i>Method:CLIA</i>	9.70	µg/dL	4.5 - 12.6
TSH (ultra sensitive) <i>Method:CLIA</i>	1.911	µIU/mL	0.55 - 4.78
Sample Type:Serum			

Comments:
Thyroid stimulating hormone (TSH) is synthesized and secreted by the anterior pituitary in response to a negative feedback mechanism involving concentrations of FT3 (free T3) and FT4 (free T4). Additionally, the hypothalamic tripeptide, thyrotropin-releasing hormone (TRH), directly stimulates TSH production. TSH stimulates thyroid cell production and hypertrophy, also stimulate the thyroid gland to synthesize and secrete T3 and T4. Quantification of TSH is significant to differentiate primary (thyroid) from secondary (pituitary) and tertiary (hypothalamus) hypothyroidism. In primary hypothyroidism, TSH levels are significantly elevated, while in secondary and tertiary hypothyroidism, TSH levels are low.

TSH levels During Pregnancy :

- First Trimester : 0.1 to 2.5 µIU/mL
- Second Trimester : 0.2 to 3.0 µIU/mL
- Third trimester : 0.3 to 3.0 µIU/mL

Reference : Carl A.Burtis,Edward R.Ashwood,David E.Bruns. Tietz Textbook of Clinical Chemistry and Molecular Diagnostics. 5th Edition. Philadelphia: WB Saunders,2012:2170

----- End Of Report -----

This is an electronically authenticated report.


Test done from collected sample.

Printed On: 25-Mar-2023 14:25

Dr. Vishal Jhaveri
M.B.B.S, D.C.P
Reg. G-13041

Page 1 of 1



Patient Name : Sangeeta . Das	Sample No. : 20230316720 
Patient ID : 20230309281	Visit No. : OPD20230328061
Age / Sex : 53y/-	Call. Date : 25/03/2023 09:04
Consultant : DR SAURABH JAIN	S. Coll. Date : 25/03/2023 09:43
Ward : -	Report Date : 25/03/2023 12:39

Urine R/M

Investigation	Result	Normal Value
Quantity - :	20 ml	
Colour - :	Pale Yellow	
Reaction (pH) :	5.0	4.6-8.0
Turbidity :	Clear	
Deposit :	Absent	Absent
Sp.Gravity :	1.015	1.005-1.010
Protein :	Absent	Absent
Glucose :	Absent	Absent
Bile Salts :	Absent	Absent
Bile pigments :	Absent	Absent
Ketones :	Absent	Absent
Urobilinogen :	Absent	
Blood :	Absent	Absent
Pus Cells :	0-1 /hpf	0-5/hpf
Red Blood Cells :	0-1 /hpf	Absent
Epithelial Cells :	0-1 /hpf	



Dr.Mehul Desai
M.B.D.C.P
Reg.No.G-9521

Rate 67
PR 116
QRSD 84
QT 384
QTc 406

--AXIS--

P 46
QRS 7
T 16

12 Lead; Standard Placement





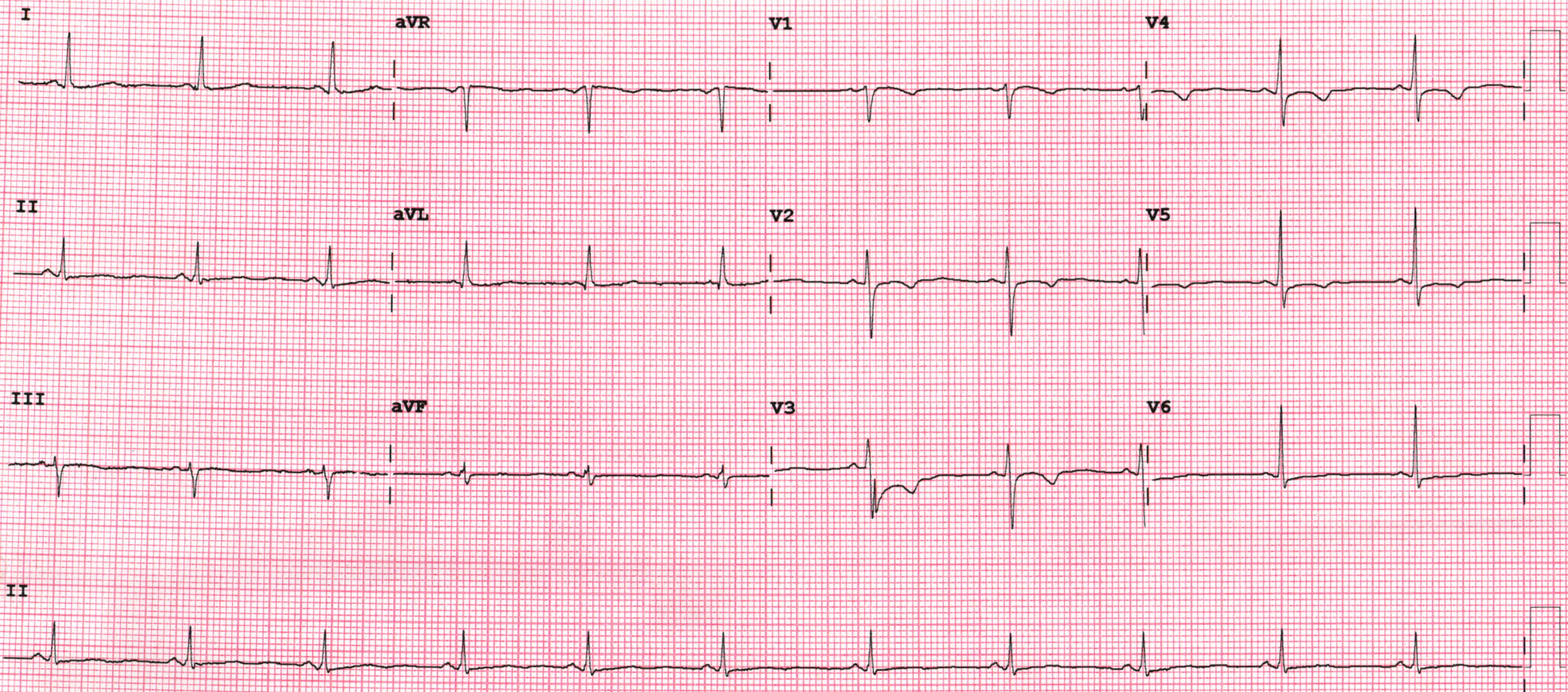

2D-ECHOCARDIOGRAPHY AND COLOR DOPPLER REPORT

NAME: MRS. SANGEETA DAS

AGE/SEX: 53YRS/FEMALE

DATE: 25/03/2023

OBSERVATION:

- NORMAL LV SIZE WITH NORMAL LV SYSTOLIC FUNCTION. LVEF = 60%.
- NO RWMA AT REST.
- NORMAL LV DIASTOLIC FUNCTION.
- NORMAL MITRAL VALVE; TRIVIAL MR. NO MS.
- NORMAL AORTIC VALVE; NO AR. NO AS.
- TRIVIAL TR. NO PAH.
- NORMAL SIZED LA, RA & RV WITH NORMAL RV SYSTOLIC FUNCTION.
- NORMAL SIZED MPA, RPA & LPA.
- INTACT IAS & IVS
- NO E/O INTRACARDIAC CLOT/VEGETATION/PE.
- NORMAL IVC.
- NORMAL PERICARDIUM.

LA: 32MM

AO: 28MM

IVS: 10/17MM

LVPW: 11/17MM

LVID: 47/23MM

CONCLUSION:

- **NORMAL LV/RV SIZE AND GOOD LV SYSTOLIC FUNCTION.**
- **NO RWMA AT REST**
- **NORMAL LV DIASTOLIC FUNCTION**
- **TRIVIAL MR, TRIVIAL TR, NO PAH**

DR.NIRAV BHALANI
[CARDIOLOGIST]

DR.ARVIND SHARMA
[CARDIOLOGIST]

DR. CHIRAG SHETH
[CARDIOLOGIST]

DR PRUTHVIRAJ PUWAR
[CARDIOLOGIST]





Patient name	SANGEETA DAS
Age / Sex	53 Y/F
Date	Saturday, 25 March 2023

ULTRASOUND OF ABDOMEN

LIVER appears normal in size (11.2 cm) and shows normal parenchymal echogenicity. No evidence of focal lesion. No evidence of dilated IHBR or portal vein. CBD appears normal.

GALL BLADDER is not visualized (Correlate with history of surgery)

PANCREAS appears normal. MPD is WNL

SPLEEN appears normal in size (8.5 cm) and shows normal parenchymal echogenicity. No evidence of focal lesion.

BOTH KIDNEYS appear normal in size (RK: 8.4 cm & LK: 10.6 cm), shape and position. Show normal cortical echogenicity. Corticomedullary differentiation is maintained. No evidence of calculus or hydronephrosis on either side.

URINARY BLADDER is partially full. No evidence of abnormal wall thickening or any significant calculus within.

UTERUS is not visualized (Correlate with history of surgery)

BOWEL LOOPS appear normal and show normal peristalsis
No evidence of LYMPHADENOPATHY noted.
No evidence of ASCITES noted.

IMPRESSION:

- NO SIGNIFICANT ABNORMALITY AT PRESENT SCAN.

DR SHARAD BUNGETA
MD RADIOLOGY

Note: All pathologies can be detected on radiograph. Further radiographic evaluation is suggested if required.





NAME: SANGEETA DAS	AGE/SEX: 53 YRS/F
DATE: Saturday, March 25, 2023	

CHEST XRAY (PA)

Orthopedic implant noted in left clavicle.

Both lung fields appear normal.

Both hila appear normal

Bilateral costo-phrenic angles appear grossly clear

Mediastinum and cardiac shadow appear normal

Bony thorax appears unremarkable

No evidence of free gas under domes of diaphragm

IMPRESSION:

- NO SIGNIFICANT ABNORMALITY NOTED IN LUNG FIELDS
- NORMAL CARDIAC SHADOW



Not all pathologies can be detected on radiograph. Further radiographic evaluation is suggested if required.