



भारत सरकार

Government of India



Issue Date: 16/12/2011



विकास सिंह

Vikas Singh

जन्म तिथि / DOB : 19/11/1992

पुरुष / Male



*[Handwritten signature]*



2998 2521 3057

मेरा आधार, मेरी पहचान



Age / Gender: 29/Male  
 Patient ID: CDCA0238622122  
 Patient Name: Mr. VIKAS SINGH

Date and Time: 11th Dec 21 12:12 PM



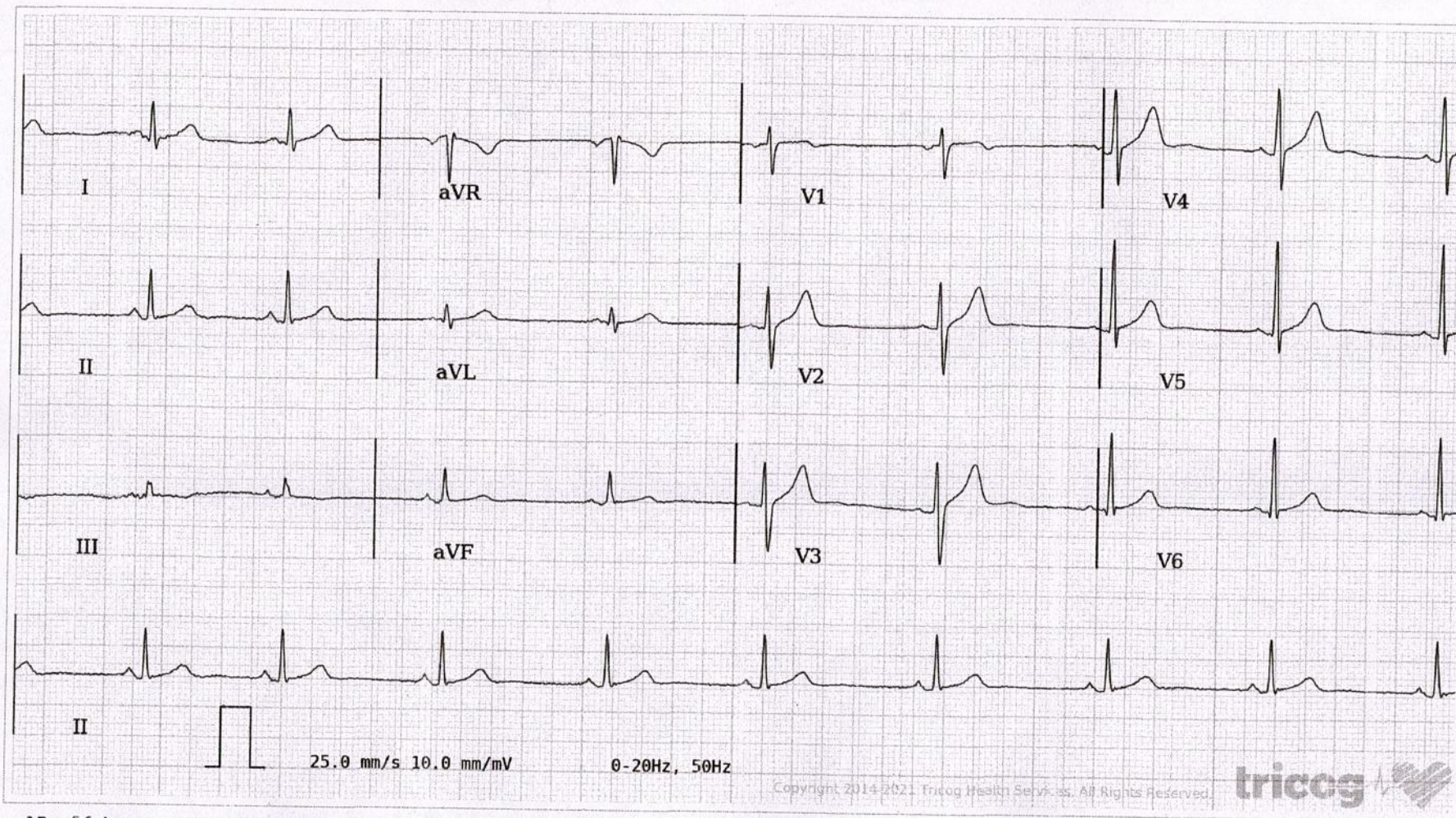

AR: 56 bpm VR: 56 bpm QRSD: 78 ms QT: 380 ms QTc: 366 ms PRI: 124 ms P-R-T: 39° 54° 28°

ECG Within Normal Limits: Sinus Bradycardia, with Sinus Arrhythmia. Please correlate clinically.

AUTHORIZED BY

REPORTED BY

Dr. Charit  
 MD, DM: Cardiology

Dr. Bharati R

63382

72470

Disclaimer: Analysis in this report is based on ECG alone and should only be used as an adjunct to clinical history, symptoms and results of other invasive and non-invasive tests and must be interpreted by a qualified physician.