

Name : Mr. Manish Kumar VISHWAKARMA

Age: 33 Y

UHID:CELE.0000130446

Sex: M

OP Number:CELEOPV344018

Address : ecity

Plan : ARCOFEMI MEDIWHEEL MALE AHC CREDIT PAN
INDIA OP AGREEMENT

Bill No :CELE-OCR-55875

Date : 17.03.2024 09:20

Sno	Service Type/ServiceName	Department
1	ARCOFEMI - MEDIWHEEL - FULL BODY ANNUAL PLUS MALE - 2D ECHO - PAN INDIA - FY2324	
1	GAMMA GLUTAMYL TRANSFERASE (GGT)	
2	2D ECHO — 4	
3	LIVER FUNCTION TEST (LFT)	
4	GLUCOSE, FASTING — 12	
5	HEMOGRAM + PERIPHERAL SMEAR	
6	DIET CONSULTATION	
7	COMPLETE URINE EXAMINATION	
8	URINE GLUCOSE(POST PRANDIAL)	
9	PERIPHERAL SMEAR	
10	ECG — 12	
11	RENAL PROFILE/RENAL FUNCTION TEST (RFT/KFT)	
12	DENTAL CONSULTATION	
13	GLUCOSE, POST PRANDIAL (PP), 2 HOURS (POST MEAL)	
14	URINE GLUCOSE(FASTING)	
15	HbA1c, GLYCATED HEMOGLOBIN	
16	X-RAY CHEST PA — 9	
17	ENT CONSULTATION	
18	FITNESS BY GENERAL PHYSICIAN — 1	
19	BLOOD GROUP ABO AND RH FACTOR	
20	LIPID PROFILE	
21	BODY MASS INDEX (BMI)	
22	OPHTHAL BY GENERAL PHYSICIAN	
23	ULTRASOUND - WHOLE ABDOMEN — 8	
24	THYROID PROFILE (TOTAL T3, TOTAL T4, TSH)	

Personal Details
 UHID: 00XHEI1PU6TN0RE1
 PatientID: 130446
 Name: MR MANISH KUMAR VISHWAKARM
 Age: 33
 Gender: Male
 Mobile: 9644477771

Pre-Existing Medical- Symptoms

Vitals

Measurements
 HR: 71 BPM
 PR: 137 ms
 PD: 117 ms
 QRSd: 89 ms
 QRS Axis: 58 deg
 QT/QTc: 338/338 ms

Interpretation
 Normal Sinus Rhythm
 Normal Axis

Author:



Dr. Yogesh
 M.D. DNB, J
 Reg No- K

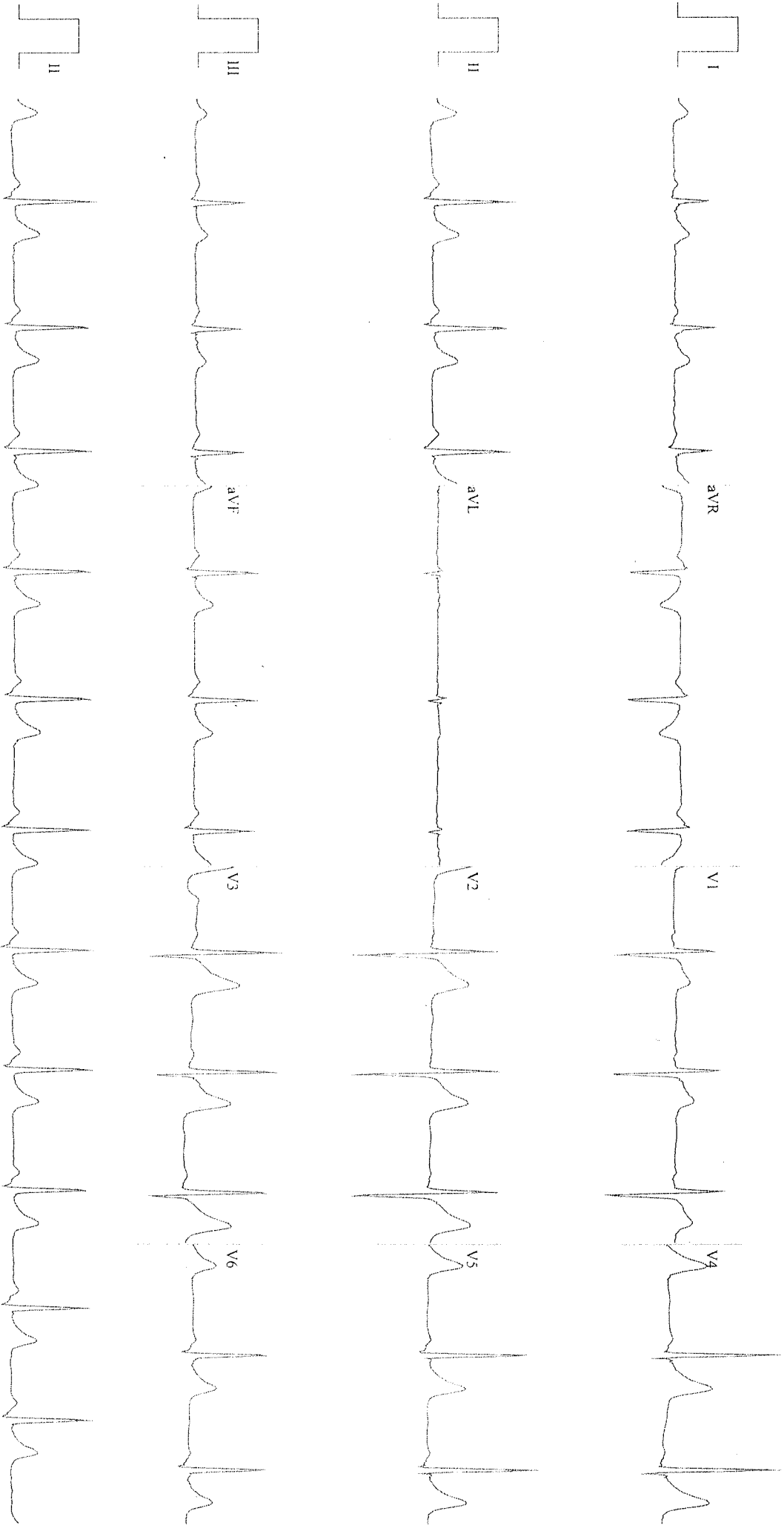

Speed: 25 mm/sec F: 0.05 - 40 Hz Limb: 10 mm/mV Chest: 10 mm/mV

Disclaimer: This analysis is based on ECG data and should be used as an adjunct to a clinical history. Symptoms and results of other non-invasive tests and must be interpreted by a qualified physician. Normal ECG does not rule out heart disease. Abnormal ECG does not always mean severe heart disease. Correlation is important.

2-D ECHO-CARDIOGRAPHY DOPPLER & COLOUR DOPPLER REPORT

NAME : MR MANISH KUMAR VISHWAKARMA

DATE : 17/03/2024

AGE/SEX: 33Y / M

REF ; ARCOFEMI

UHID:130446

*** MEASUREMENTS & FLOW VELOCITIES AS DEPICTED IN IMAGES OVERLEAF.

POOR WINDOW

1. NORMAL VALVES.
2. NORMAL FLOW ACROSS ALL VALVES.
3. NO MR/ AR/ TR.
4. NORMAL GREAT VESSELS.
5. NORMAL SYSTEMIC VEINS & AT LEAST 3 PULMONARY VEINS SEEN DRAINING INTO LA.
6. NORMAL SIZED CHAMBERS.
7. NO REGIONAL WALL MOTION ABNORMALITIES.
8. INTACT SEPTAE (IVS & IAS).
9. GOOD LV & RV SYSTOLIC FUNCTION. LVEF 60%
10. PERICARDIUM : NORMAL
11. NO OBVIOUS VEGETATION / CLOTS.



DR. DAYANAND YALIGAR

Cardiologist

To correlate with clinical findings & other relevant investigations .

Apollo Health and Lifestyle Limited

(CIN - U85110TG2000PLC115819)

Regd. Office: 1-10-60/62, Ashoka Raghupathi Chambers, 5th Floor, Begumpet, Hyderabad, Telangana - 500 016.

Ph No: 040-4904 7777, Fax No: 4904 7744 | Email ID: enquiry@apollohl.com | www.apollohl.com

APOLLO CLINICS NETWORK KARNATAKA

Bangalore (Basavanagudi | Bellandur | Electronic City | Fraser Town | HSR Layout | Indira Nagar | JP Nagar | Kundalahalli | Koramangala | Sarjapur Road) **Mysore** (VV Mohalla)

Online appointments: www.apolloclinic.com

TO BOOK AN APPOINTMENT

 **1860 500 7788**

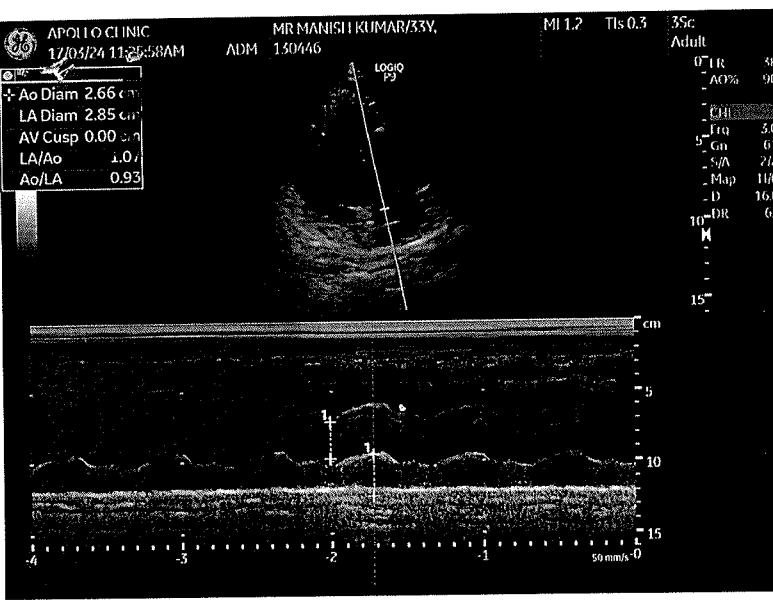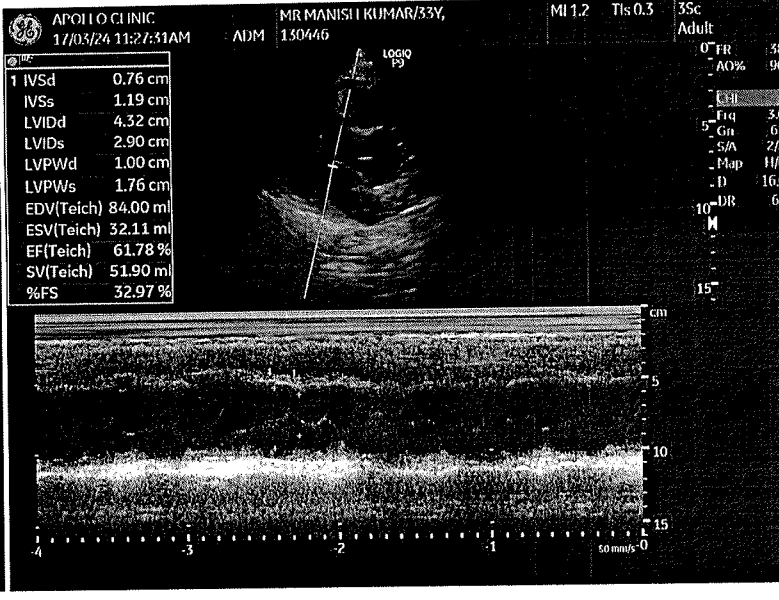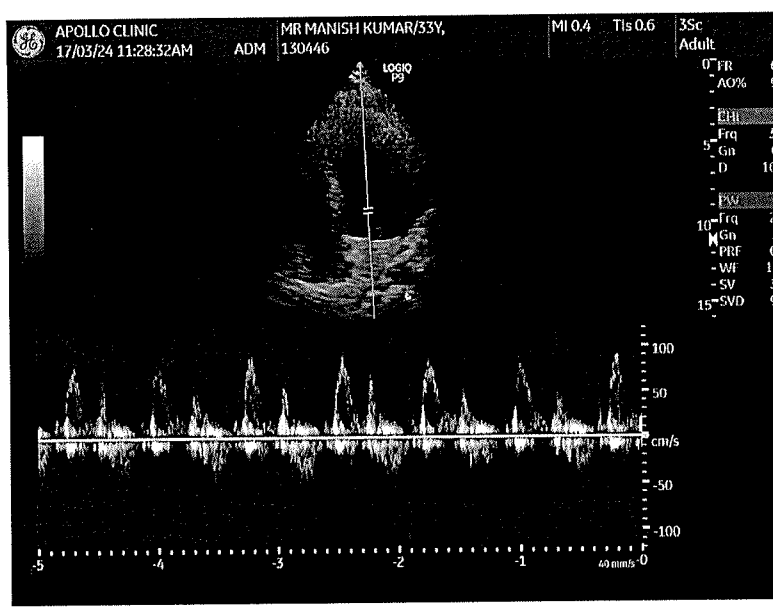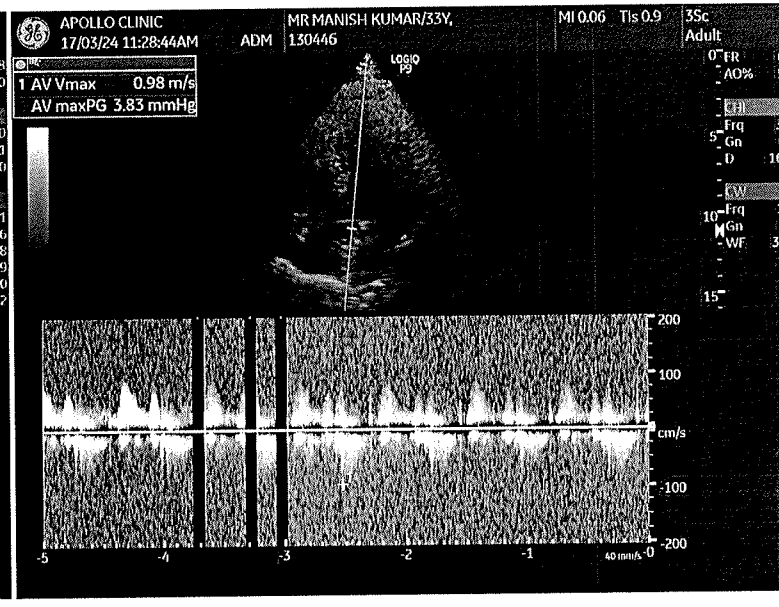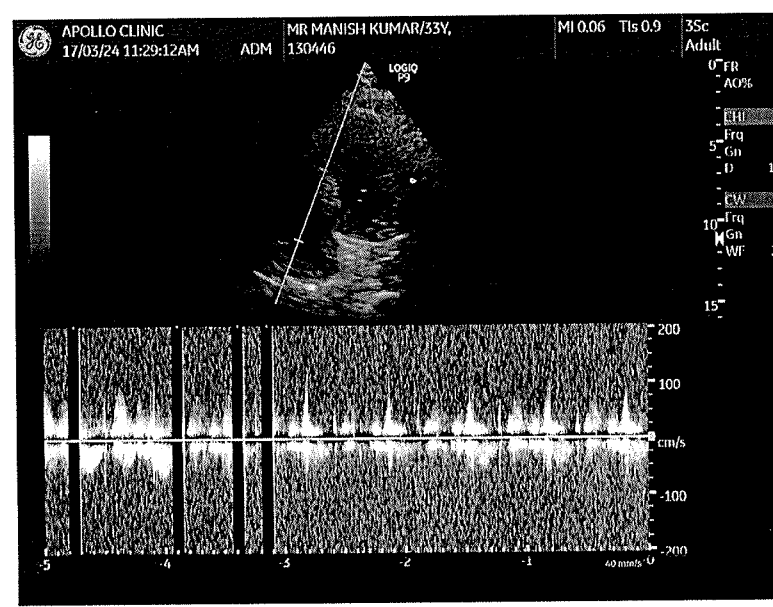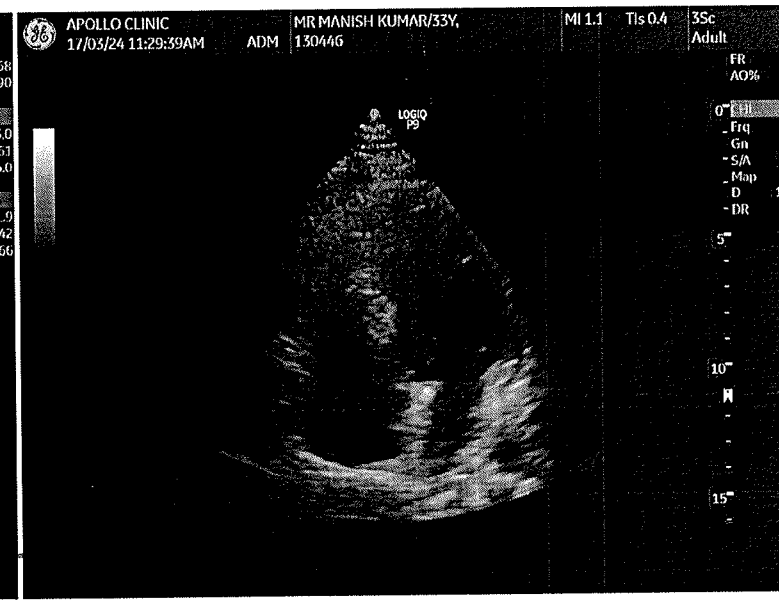

(CIN - U85110TG2000PLC115819)

Regd. Office: 1-10-60/62, Ashoka Raghupathi Chambers, 5th Floor, Begumpet, Hyderabad, Telangana - 500 016.

Ph No: 040-4904 7777, Fax No: 4904 7744 | Email ID: enquiry@apollohl.com | www.apollohl.com

APOLLO CLINICS NETWORK KARNATAKA

Bangalore (Basavanagudi | Bellandur | Electronic City | Fraser Town | HSR Layout | Indira Nagar | JP Nagar | Kundalahalli | Koramangala | Sarjapur Road) Mysore (VV Mohalla)

Online appointments: www.apolloclinic.com

TO BOOK AN APPOINTMENT

1860 500 7788

Patient Name : Mr. Manish Kumar VISHWAKARMA
UHID : CELE.0000130446
Reported on : 17-03-2024 18:18
Adm/Consult Doctor :

Age : 33 Y M
OP Visit No : CELEOPV344018
Printed on : 17-03-2024 18:19
Ref Doctor : SELF

DEPARTMENT OF RADIOLOGY

X-RAY CHEST PA


Both lung fields and hila are normal .
No obvious active pleuro-parenchymal lesion seen .
Both costophrenic and cardiophrenic angles are clear .
Both diaphragms are normal in position and contour .
Thoracic wall and soft tissues appear normal.

CONCLUSION :

No obvious abnormality seen

Printed on:17-03-2024 18:18

---End of the Report---


Dr. VIGNESH K
MBBS, MD Radio-Diagnosis
Radiology

भारत सरकार
Goverment of India

मनीष कुमार विश्वकर्मा
Manish Kumar Vishwakarma
जन्म तिथि / DOB: 23/12/1990
पुरुष / MALE

3569 1252 3573

मेरा आधार, मेरी पहचान



Fwd: Health Check up Booking Request(bobE14972), Beneficiary Code-167744

manish <manish96444@gmail.com>

Sun 2024-03-17 8:27 AM

To: Electronic City <ecity@apolloclinic.com>

----- Forwarded message -----

From: **Mediwheel** <wellness@mediwheel.in>

Date: Tue, 12 Mar, 2024, 12:45 pm

Subject: Health Check up Booking Request(bobE14972), Beneficiary Code-167744

To: <manish96444@gmail.com>

Cc: <customercare@mediwheel.in>

011-41195959

Dear MR. VISHWAKARMA MANISH KUMAR,

We have received your booking request for the following health checkup, please upload your approval letter as soon as possible to enable us to confirm your booking.

[Upload HRM Letter](#)

User Package Name : Mediwheel Full Body Health Checkup Male Below 40

Name of Diagnostic/Hospital : Apollo Clinic - Electronic City

Address of Diagnostic/Hospital : Apollo Clinic, 323/100, Opp.Ajmera infinity Apartment, Neeladri Nagar, Electronic city Phase -1, Electronic city - 560100

Appointment Date : 17-03-2024

Preferred Time : 8:00am

Member Information		
Booked Member Name	Age	Gender
MR. VISHWAKARMA MANISH KUMAR	33 year	Male

Tests included in this Package

- Bmi Check
- Ent Consultation
- Dietician Consultation
- Thyroid Profile
- ESR
- Blood Glucose (Fasting)
- General Physician Consultation
- TMT OR 2D ECHO
- Blood Group

Apollo Clinic

Consent Form

Patient Name: Munish Vishwakarma Age: 33

UHID Number: Company Name: Bank of Baroda

I Mr/Mrs/Ms. Munish Vishwakarma Employee of Bank of Baroda

(Company) want to inform you that I am not getting the Ultrasound of testis
test done which is a part of routine health check package.

Reason if any: Dr. not present at the time of medical

check

And I claim the above statement in my full consciousness.

Patient signature:  Date: 17/03/24