



Nagpur-

#### **OUT PATIENT BILL**

Visit No.

OP3.0051099

Bill Date & Time

: 27/01/2024 09:11 AM

UHID

WHN2.0000332787

BIII No.

: OCR3/24/0005650

Patient Name

Mrs SHWETA BHOJRAJ YEOLE

Bill Type

Credit

Age/Gender

33 Yrs/Female

Hospital GSTIN

27AAACW3342G1ZH

Consultant

33 Yrs/Female

Health Check Up

Hospital PAN No.

Dr. WOCKHARDT DOCTOR

Department

202220

nospital PAN N

AAACW3342G

Name of Company

MEDIWHEEL

Mobile No.

9834372130

Name of TPA/insurance

CORPORATE

Doctor Code

: 1127

Ref. Doctor

| Sr. No. | Service Name                                     | Qty. | Amount  |
|---------|--|------|---------|
| 1       | MEDIWHEEL FULL BODY HOU MALE AND FEMALE BELOW 40 | 1    | 2200.00 |
|         |  |      |         |

Total Amount (Rs.):

2200.00

Net Amount (Rs.):

2200.00

Amount In Words: Rs. TWO THOUSAND TWO HUNDRED ONLY

Received with thanks from -

#### Remark:

| Payer/Patient | Bill Amt. | GST At<br>Bill | Disc. | Deposit | Receipt | Refund | TDS  | Credit Note | Debit Note | Balance |
|---------------|-----------|----------------|-------|---------|---------|--------|------|-------------|------------|---------|
| MEDIWHEEL     | 2200.00   | 0.00           | 0.00  | 0.00    | 0.00    | 0.00   | 0.00 | 0.00        | 0.00       | 2200.00 |
| Patient       | 0.00      | 0.00           | 0.00  | 0.00    | 0.00    | 0.00   | 0.00 | 0.00        | 0.00       | 0.00    |
| Total         | 2200.00   | 0.00           | 0.00  | 0.00    | 0.00    | 0.00   | 0.00 | 0.00        | 0.00       | 2200.00 |

Total: 2200.00

Cashier: VINAY ZADE

Print Date & Time: 27/01/2024 09:12 AM

I have persued the above mentioned bill and acquiesce to the same. I undertake to make the payment immediately and this undertaking will be binding upon me and/or my legal heirs for any non-payment of the bill. This undertaking shall be enforceable till the full and final amount is realized.



VINAY ZADE

Printed By

Authorised By

Patient / Attendant Sign



## **WOCKHARDT HOSPITALS, NAGPUR**

1643, North Ambazari Road, Nagpur - 440 010. Tel : (0712) 6624444, 6624100

Website: www.wockhardthospitals.com

Registered Office: A/501, 5th Floor, Kanakia Zillion, Next to Kurla Bus Depot, Kurla, Mumbai - 400070, India. Tel: +91-22-2653 6917 CIN: U85100MH1991PLC063096

WHL/NAG/CC/HCU/03

Blood Pressure : No HO mm of Hg : 152 cm

Weight Body Mass Index:

27-Jan-24 9:55:36 AM wockhardt hospitals



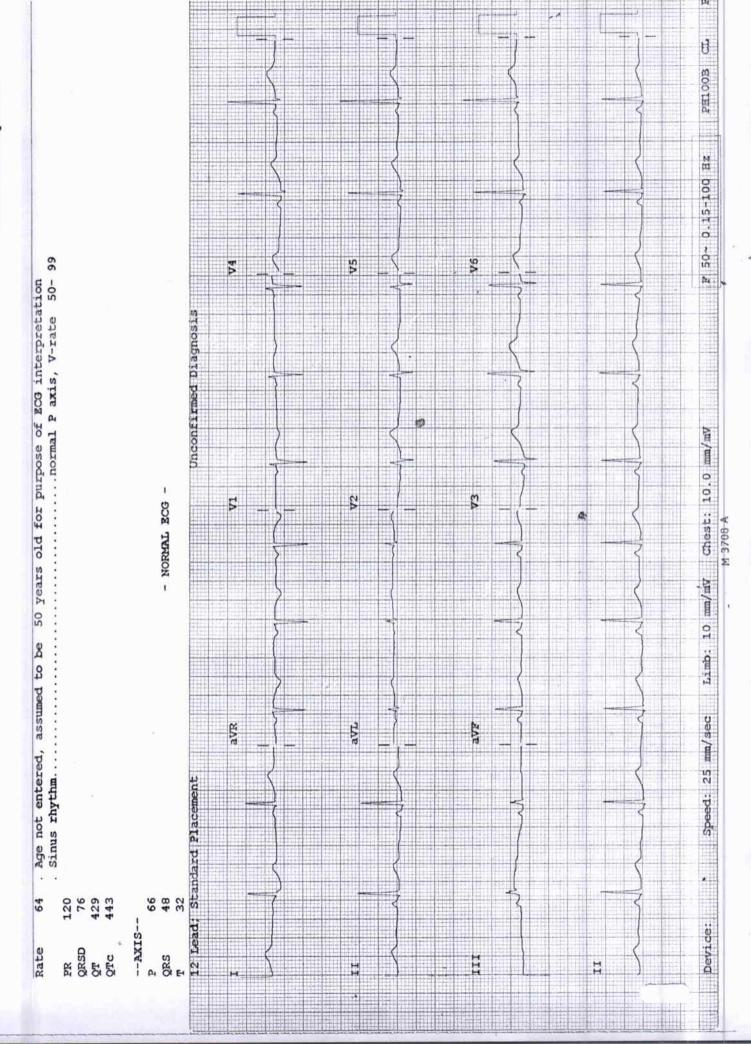

## 2D ECHOCARDIOGRAPHY & DOPPLER REPORT

Name

: Mrs. Shweta Yeole

Age / Sex : 33 yrs / Female

Done by

: Dr. Dinesh Padole

Date: January 27, 2024

UHID NO

: 332787

OPD

2D Echo

CHAMBERS

→ Normal in size

RWMA

→ No RWMA

LVEF

→ 62 %

VALVES

→ Valves are normal structurally

SEPTAE

→ Intact

PERICARDIUM

→ No pericardial effusion

IVC

CLOTS/VEGETATIONS→ Absent → Normal

DOPPLER

E

Flow across valves → Trivial tricuspid regurgitation

CONCLUSION:

Good LV systolic function

LVEF - 62 %

No regional wall motion abnormality is present

Normal LV diastolic function

Trivial tricuspid regurgitation

No pulmonary hypertension

Dr. Dinesh Padole MBBS, MD (Gen. Med.), DNB (Cardiology) Consultant – Interventional Cardiologist



| HEMATOLOGY                            |  |                   |                       |              |  |
|---------------------------------------|--|-------------------|-----------------------|--------------|--|
| Patient Name                          | : Mrs SHWETA BHOJRAJ YEOLE               |                   |                       |              |  |
| Age / Sex                             | : 33 Years / Female                      | Order Date        | : 27/01/2024 09:11 AM |              |  |
| UHID                                  | : WHN2.0000332787                        | Sample Collection |                       |              |  |
| Primary Consultant                    | : DR. WOCKHARDT DOCTOR                   | Report Date       | : 27/01/2024 11:05 AM |              |  |
| Order No.<br>Bill No.                 | : 45323<br>: OCR3/24/0005650             | Specimen          | : EDTA Blood          |              |  |
| PARAMETER                             | METHOD                                   | RESULT            | UNIT                  | B.R.I        |  |
| PHANTER                               | METHOD                                   | THEODET           | <u>viiii</u>          | Ditti        |  |
| Complete Blood C                      | ount (With ESR)- EDTA Blood              |                   |                       |              |  |
| Haemoglobin                           | SLS Method                               | 12.8              | g%                    | 11-15        |  |
| Haematocrit                           | RBC Pulse Height Detection               | 41.3              | %                     | 40 - 50      |  |
| MCV                                   | Calculated                               | 79.4              | fl                    | 83-101       |  |
| мсн                                   | Calculated                               | 24.6              | pg                    | 27-32        |  |
| мснс                                  | Calculated                               | 31.0              | g/dl                  | 32-35        |  |
| RBC Count                             | DC Detection                             | 5.20              | Million/ul            | 3.8-4.8      |  |
| RDW-CV                                | Calculated                               | 14.1              | %                     | 12-14        |  |
| WBC Total Count ( TL                  | .C) Electrical Impedance                 | 7970              | Cells/cumm            | 4000 - 10000 |  |
| Neutrophils                           | Hydrodynamic Focussing And<br>Microscopy | 61                | 96                    | 40-80        |  |
| Lymphocytes                           | Hydrodynamic Focussing And<br>Microscopy | 31                | %                     | 28-48        |  |
| Monocytes                             | Hydrodynamic Focussing And<br>Microscopy | 06                | %                     | 2-10         |  |
| Eosinophils                           | Hydrodynamic Focussing And<br>Microscopy | 02                | %                     | 0-6          |  |
| Basophils                             | Hydrodynamic Focussing And<br>Microscopy | 00                | %                     | 0-2          |  |
| Platelet Count                        | Hydrodynamic Focussing DC                | 309               | Thou/Cumm             | 150-450      |  |
| PDW                                   | Calculated                               | 16.0              | fL                    | 9.0-17       |  |
| MPV                                   | Calculated                               | 11.4              | fl                    | 9.4-12.3     |  |
| P-LCR                                 | Calculated                               | 35.9              | %                     | 13.0-43.0    |  |
| PCT                                   | Calculated                               | 0.35              | 96                    | 0.17-0.35    |  |
| Blood ESR                             | Westergren Method                        | 7                 | mm/hr                 | 0-20         |  |
|                                       | END C                                    | OF REPORT         |                       |              |  |
|                                       |  |                   |                       | Ju-          |  |
| IWALA GAJBHIYE                        |  |                   | Dr.                   | LAXMI LOKESH |  |
| 5.1. THE . S. W. P. S. S. L. L. L. W. |  |                   |                       |              |  |

Verified By

Paintal Reproduction of Report not permitted. This Report Relates to Sample received by Laboratory
\*BR | BIOLOGICAL REPERENCE INTERVAL
\*\* Test not in Scope of Accreditation

Consultant Pathologist

MDPATH

|                     | BIOCH                      | IEMISTRY          |             | Final Report   |
|---------------------|----------------------------|-------------------|-------------|--|
| Patient Name        | : Mrs SHWETA BHOJRAJ YEOLE |                   |             |  |
| Age / Sex           | : 33 Years / Female        | Order Date        | : 27/01/20  | 24 09:11 AM  |
| UHID                | : WHN2.0000332787          | Sample Collection | : 27/01/20  | 24 09:17 AM  |
| Primary Consultant  | : DR. WOCKHARDT DOCTOR     | Report Date       | : 27/01/202 | 24 11:05 AM  |
| Order No.           | : 45323                    | Specimen          | : EDTA Bloc | od   |
| BIII No.            | : OCR3/24/0005650          |                   |             |  |
| PARAMETER           | METHOD                     | RESULT            | UNIT        | B.R.I  |
| Glycosylated Haemog | moglobin- EDTA Blood       | 4.9               | %           | Action required: 7.0-<br>8.0%<br>Good control: 6.5-7.09<br>Normal control: 4.8-<br>6.4%<br>Poor control: >8.0% |
| Estimated Mean gluc | ose Calculated             | 97.14             | mg/dL       |  |
|                     |                            | END OF REPORT     |             |  |
|                     |                            |                   |             | 11   |

Dr. LAXMI LOKESH

Consultant Pathologist

MDPATH

JWALA GAJBHIYE

Verified By

Partial Reproduction of Report not permitted This Report Relates to Sample received by Laboratory
\*\* Test not in Scope of Accreditation
\*\* Test not in Scope of Accreditation

BIOCHEMISTRY **Final Report** Patient Name : Mrs SHWETA BHOJRAJ YEOLE : 27/01/2024 09:11 AM Age / Sex : 33 Years / Female Order Date UHID : WHN2.0000332787 Sample Collection : 27/01/2024 09:17 AM Report Date : 27/01/2024 01:12 PM Primary Consultant : DR. WOCKHARDT DOCTOR Order No. : 45323 Specimen : Serum Bill No. : OCR3/24/0005650 PARAMETER RESULT B.R.I METHOD UNIT Plasma Glucose Plasma Glucose - Fasting. 82 mg/dL 74-109 Enzymatic Hexokinase Double Sequential Enzyme Reaction - Absent Urine Sugar Fasting

--- END OF REPORT ---

JWALA GAJBHIYE

Verified By

Dr. ALKA THOOL

Consultant Pathologist

M.B.B.S, MD PATH

Paintal Reproduction of Report not permitted This Report Relates to Sample received by Laboratory
" B R + B OLDGOCAL REFERENCE INTERVAL"
" Test not in Scope of Accreditation

GOD/ POD

|   | Final Report   |  |                            |   |
|---|--|--|----------------------------|---|
| Patient Name<br>Age / Sex<br>UHID<br>Primary Consultant | : Mrs SHWETA BHOJRAJ YEOLE<br>: 33 Years / Female<br>: WHN2.0000332787<br>: DR. WOCKHARDT DOCTOR | Order Date<br>Sample Collection<br>Report Date | : 27/01/202<br>: 27/01/202 | 24 09:11 AM<br>24 09:17 AM<br>24 11:05 AM   |
| Order No.<br>Bill No.                                   | : 45323  | Specimen                                       | : Serum                    |   |
| PARAMETER   | : OCR3/24/0005650<br>METHOD  | RESULT   | UNIT                       | B.R.I   |
| 1 CHARLES   | METHOD   | NESGET   | OMI                        | Pinil   |
| Serum Urea  | Urease-GLDH  | 31.5   | mg/dL                      | 1-50  |
| Blood Urea Nitrogen                                     | Calculated   | 14.71  | mg/dL                      | 6-20  |
| Creatinine- Serum                                       |  |  |                            |   |
| Creatinine  | Enzymatic colorimetric   | 0.50   | mg/dL                      | 0.51-0.95   |
| Uric Acid- Serum  |  |  |                            |   |
| Uric Acid   | Enzymatic colorimetric   | 4.2  | mg/dL                      | 2.4-5.7   |
| Lipid Profile   |  | *  |                            |   |
| Cholesterol   | Colorimetric - Cholesterol Oxidase   | 130.35   | mg/dL                      | 0-200   |
| Triglycerides   | Enzymatic colorimetric   | 40   | mg/dL                      | 0-150   |
| HDL Cholesterol - Direc                                 | Direct Homogenous Enzymatic<br>Colorimetric  | 53.6   |                            | 1. No Risk: >65<br>2. Moderate Risk: 45-<br>65<br>3. High Risk: <45                                   |
| LDL-Cholesterol -Direct                                 | Direct Homogenous Enzymatic<br>Colorimetric  | 68.75  | mg/dL                      | 0-100   |
| VLDL Cholesterol  | Calculated   | 8  | mg/dL                      | 10-35   |
| Chol/HDL Ratio  |  | 2.43   |                            | 1.Low Risk: 3.3-4.4<br>2.Average Risk: 4.4-7.1<br>3.Moderate Risk: 7.1-<br>11.0<br>4.High Risk: >11.0 |
| Liver Function Test                                     | (L.F.T.)   |  |                            |   |
| Alkaline Phosphatase                                    | Colorimetric IFCC  | 92.4   | U/L                        | 35-104  |
| S.G.O.T (AST)   | IFCC Without Pyridoxal 5 Phosphate   | 19.8   | U/L                        | 0-32  |
| S.G.P.T (ALT)   | IFCC Without Pyridoxal 5 Phosphate   | 18.7   | U/L                        | 0-35  |
| Total Protein (Serum)                                   | Colorimetric - Biuret Method   | 7.10   | g/dL                       | 6.4-8.3   |
| Albumin, BCG  | Colorimetric - Bromo-Cresol Green  | 4.53   | g/dL                       | 3.5-5.2   |
| Globulin  | Calculated   | 2.57   | g/dL                       | 1.9-3.5   |
| Albumin/Globulin Ratio                                  | o Calculated   | 1.76   |                            | 0.9-2   |
| Serum Total Bilirubin                                   | Colorimetric Diazo   | 0.34   | mg/dL                      | 0-1.2   |
| Serum Direct Bilirubin                                  | Colorimetric Diazo   | 0.17   | mg/dL                      | 0-0.4   |
| Serum Indirect Bilirubia                                | n Calculated   | 0.17   | mg/dL                      | 0-1   |
|   | END OF RE  | EPORT  |                            |   |

JAMILUDDIN SIDDIQUI

Verified By

Partial Reproduction of Report not permitted This Report Relates to Sample received by Laboratory
\* 8.8.1 - BIOLOGICAL REFERENCE INTERVAL
\*\* Test not in Scope of Accreditation

Dr. LAXMI LOKESH

Consultant Pathologist

MDPATH

|                           |          | BIOCHEMISTRY                                 |                   |                       | Final Report |  |
|---------------------------|----------|--|-------------------|-----------------------|--------------|--|
| Patient Name : Mrs Si     |          | HWETA BHOJRAJ YEOLE                          |                   |                       |              |  |
| Age / Sex                 | : 33 Yea | ars / Female                                 | Order Date        | : 27/01/2024 09:11 AM |              |  |
| UHID : WHN2.0000332787    |          | 2.0000332787                                 | Sample Collection | : 27/01/202           | 4 11:53 AM   |  |
| Primary Consultant        | : DR. W  | OCKHARDT DOCTOR                              | Report Date       | : 27/01/202           | 4 12:42 PM   |  |
| Order No.                 | : 45323  |  | Specimen          | : Plasma              |              |  |
| Bill No.                  | : OCR3,  | /24/0005650                                  |                   |                       |              |  |
| PARAMETER                 |          | METHOD                                       | RESULT            | UNIT                  | B.R.I        |  |
| Plasma Glucose Post       | Prandial | Enzymatic Hexokinase                         | 84.75             | mg/dl                 | 70-140       |  |
| Urine Sugar Post Prandial |          | Double Sequential Enzyme Reaction - GOD/ POD | NA                |                       |              |  |
|                           |          | END OF REI                                   | PORT              |                       |              |  |

JWALA GAJBHIYE Verified By Dr. LAXMI LOKESH Consultant Pathologist MDPATH

Fairbal Reproduction of Report not permitted. This Report Relates to Sample received by Laboratory
\*\* Test not in Scope of Accreditation

|                    | IMMUNOL                    | LOGY              |                       | Final Report |
|--------------------|----------------------------|-------------------|-----------------------|--------------|
| Patient Name       | : Mrs SHWETA BHOJRAJ YEOLE |                   |                       |              |
| Age / Sex          | : 33 Years / Female        | Order Date        | : 27/01/202           | 4 09:11 AM   |
| UHID               | : WHN2.0000332787          | Sample Collection | : 27/01/2024 09:17 AM |              |
| Primary Consultant | : DR. WOCKHARDT DOCTOR     | Report Date       | : 27/01/202           | 4 10:38 AM   |
| Order No.          | : 45323                    | Specimen          | : Serum               |              |
| BIII No.           | : OCR3/24/0005650          |                   |                       |              |
| PARAMETER          | METHOD                     | RESULT            | UNIT                  | B.R.I        |
| TOTAL T3           | ECLIA                      | 161.2             | ng/dl                 | 80-200       |
| TOTAL T4           | ECLIA                      | 9.37              | ug/dl                 | 4.5-11.7     |
| TSH                | ECLIA                      | 2.37              | μIU/mL                | 0.27-4.2     |
|                    | FD                         | ND OF REPORT      |                       |              |

JAMILUDDIN SIDDIQUI

Verified 8y

Partial Reproduction of Report not permitted This Report Relates to Sample received by Laboratory
\* 8.8.1 BIOLOGICAL REPERENCE INTERVAL
\*\* Test not in Scope of Accreditation

Dr. LAXMI LOKESH Consultant Pathologist MDPATH

|  | CLINICAL PAT   | HOLOGY   |            | Final Report                              |
|--|--|--|------------|---|
| Patient Name<br>Age / Sex<br>UHID<br>Primary Consultant<br>Order No.<br>Bill No. | : Mrs SHWETA BHOJRAJ YEOLE<br>: 33 Years / Female<br>: WHN2.0000332787<br>: DR. WOCKHARDT DOCTOR<br>: 45323<br>: OCR3/24/0005650 | Order Date<br>Sample Collection<br>Report Date<br>Specimen | : 27/01/20 | 24 09:11 AM<br>24 09:17 AM<br>24 09:49 AM |
| PARAMETER  | METHOD   | RESULT   | UNIT       | B.R.I                                     |
| Urine Routine<br>Physical Examination<br>Colour                                  | n  | Pale Yellow  |            |   |
| Appearance   |  | Clear  |            |   |
| Urinalyser (Roche U  | riSys 1100)  |  |            |   |
| Specific Gravity   |  | 1.025  |            | 1.003 - 1.035                             |
| Reaction ( pH )  |  | 5  |            |   |
| Leukocytes, microsco   | ру   | neg  | /hpf       |   |
| Erythrocytes, microso  | сору   | neg  | /hpf       |   |
| Nitrite, urinalyser  |  | neg  |            |   |
| Protein, urinalyser  |  | neg  |            |   |
| Glucose, urinalyzer  |  | neg  |            |   |
| Ketone, urinalyser   |  | neg  |            |   |
| Urobilinogen urinalys  | ser  | neg  |            |   |
| Billirubin uirnalyser  |  | neg  |            |   |
|  | Et   | ND OF REPORT   |            |   |
|  |  |  |            | 11  |

JWALA GAJBHIYE

Verified By

Dr. LAXMI LOKESH Consultant Pathologist MDPATH

Fartial Reproduction of Report not permitted This Report Relates to Sample received by Laboratory
\* 8.R.I - BIOLOGICAL REFERENCE INTERVAL \*\* Test not in Scope of Accreditation



### DEPARTMENT OF RADIODIAGNOSTICS

Patient Name

: Mrs SHWETA BHOJRAJ YEOLE

Age/Sex

: 33 Yrs / Female

**Order Date** 

: 27/01/2024 09:11 AM

UHID

: WHN2.0000332787

Referred by

Reporting Date

: 27/01/2024 11:45 AM

Order No.

: 17446

Bill No.

: OCR3/24/0005650

#### USG ABDOMEN WITH PELVIS:

Real time sonography of the abdomen and pelvis was performed using the 3.5 MHz transducer.

The liver is normal in size and shows bright echotexture suggesting fatty infiltration. No focal parenchymal lesion noted. Intrahepatic biliary tree and venous radicles are normal.

The portal vein and CBD appear normal in course and calibre.

The gall bladder is normal in size with a normal wall thickness and there are no calculi noted within.

The pancreas is normal in size and echotexture. No evidence of focal lesion or calcification or duct dilatation seen.

The spleen is normal in size and echotexture.

Both kidneys are normal in size, position and echogenecity.

Cortical thickness and corticomedullary differentiation are normal.

No hydronephrosis or calculi noted.

The urinary bladder is normal in contour, capacity and wall thickness.

No vesical calculi noted.

The uterus is normal in size and anteverted in position.

Myometrial echotexture is homogenous. No focal lesions seen.

Endometrial echocomplex is central in position and 6 mm in thickness.

Both ovaries are normal in size and echogenecity.

No adnexal mass lesion seen.

There is no evidence of free fluid in pouch of Douglas.

There is no evidence of ascites.

Impression:

Grade I fatty infiltration of liver.

DR. VISHAL GAJBHIYE

M.B.B.S., M.D.

CONSULTANT - RADIOLOGIST



#### DEPARTMENT OF RADIODIAGNOSTICS

**Patient Name** 

: Mrs SHWETA BHOJRAJ YEOLE

Age/Sex

: 33 Yrs / Female

Order Date

: 27/01/2024 09:11 AM

UHID

: WHN2.0000332787

Referred by

Reporting Date

: 27/01/2024 11:37 AM

Order No.

: 17446

Bill No.

: OCR3/24/0005650

#### CHEST X-RAY PA VIEW:

Both lung fields are clear.

The costophrenic angles and domes of diaphragm appear normal.

No hilar or mediastinal lesion seen.

Cardiac silhouette is within normal limits.

Visualised bony thorax and soft tissues appear normal.

Impression:

Normal Chest X-Ray.

DR. VISHAL GAJBHIYE

M.B.B.S., M.D.

CONSULTANT - RADIOLOGIST