Shish Ram

9413086463



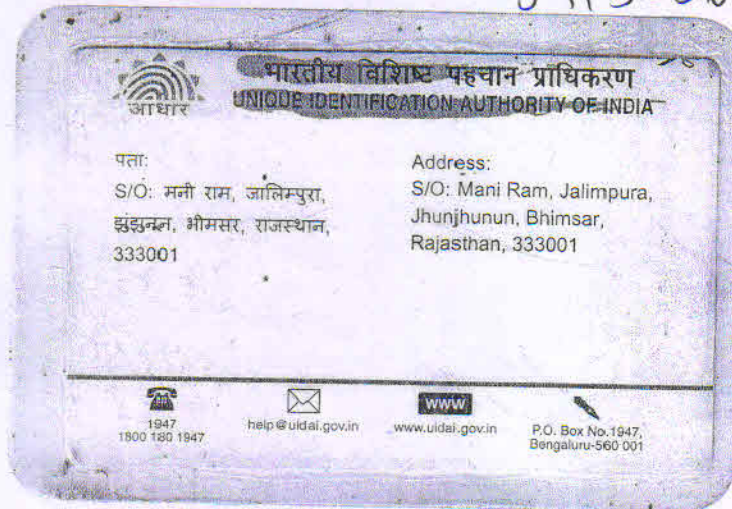

[Signature]
Rajasthan Diagnostic &
Medical Research Centre
Jhunjhunu





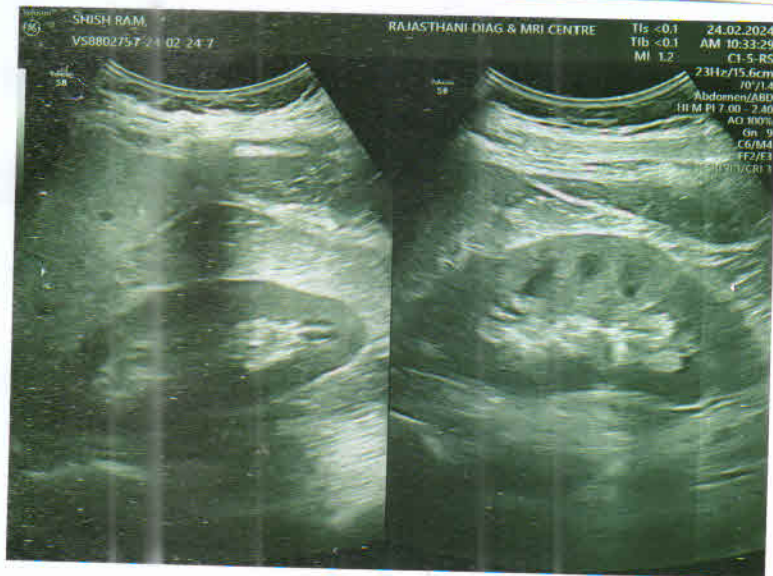

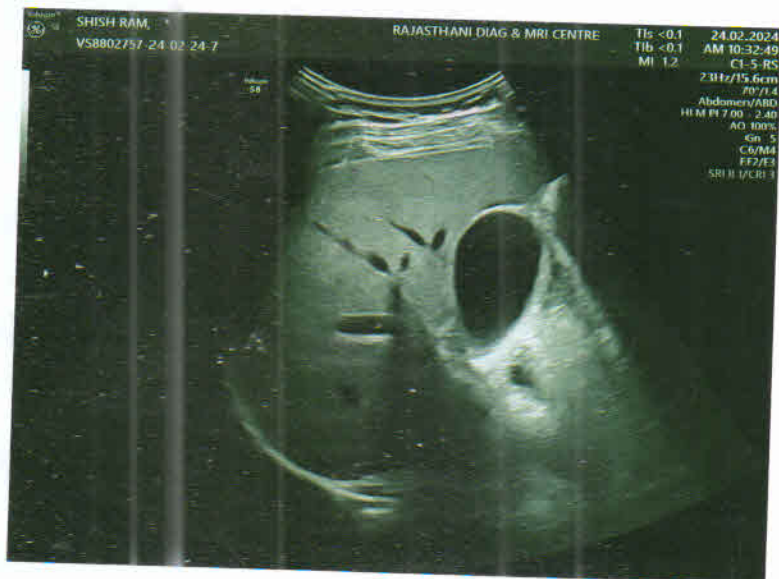

RAJASTHANI DIAGNOSTIC & MR CENTRE

FULLY COMPUTERISED PATHOLOGY LABORATORY

MRI

CT SCAN

TMT

SONOGRAPHY

X-RAY

ECG

MAMOGRAPHY

NAME	SHISH RAM	AGE-	SEX: M
REF/BY:	BOB HEALTH CHECHUP	DATE	24-Feb-24

ULTRASONOGRAPHY WHOLE ABDOMEN

Liver: is normal in size, shape and mild bright echotexture. No IHBR dilatation is seen. No focal mass seen. Portal vein and hepatic veins are normal in diameter. Common bile duct is normal in diameter and lumen is clear.

Gall bladder: is normal in size shape, location with echo free lumen. Wall thickness is normal. No echogenic shadow suggestive of calculus is seen. No focal mass or lesion is seen.

Pancreas: is normal in size, shape and echotexture. No focal mass or lesion is detected. Pancreatic duct is not dilated.

Rt. Kidney: is normal in size, shape, position and echotexture. Corticomedullary differentiation is well maintained. No evidence of definite calculus/ hydronephrosis is seen.

Lt. Kidney: is normal in size, shape, position and echotexture. Corticomedullary differentiation is well maintained. No evidence of definite calculus/ hydronephrosis is seen.

Spleen: is normal in size, regular in shape and echo texture. No focal lesion is seen. Splenic vessels are normal.

Urinary Bladder: is well distended. Outline of bladder is regular. Wall thickness is normal. No focal mass is seen. No echogenic shadow suggestive of calculus is seen.

Prostate: is normal in size, regular in shape and outline. Capsule is intact.

No evidence of ascites is seen. No significant Lymphadenopathy is seen. No obvious bowel pathology is seen. Retroperitoneum including aorta, IVC are unremarkable.

IMPRESSION:

- ❖ Grade I fatty liver.

Advised: clinicopathological correlation

DR. ANUSHA MAHALAWAT
MD RADIODIAGNOSIS
 Dr. Anusha Mah. lawat
 MD (Radiodiagnosis)
 (RMC. 38742/25457)



आपातकालीन सेवार्

THIS REPORT IS NOT VALID FOR MEDICO LEGAL PURPOSE



B-110, Indra Nagar, Jhunjhunu (Raj.) Ph. No. 01592-294977

Name: Mr. Shish Ram -
Patient ID: 3615

Date of birth: 08.07.1987
Gender: Male
Height:
Weight:
Ethnicity:
Facemaker:
Indication:
Remark:

24.02.2024 11:18:00
Standard 12-Lead

HR 88 bpm
P axis 44°
QRS axis 63°
T axis 20°

RR 685 ms
P 99 ms
PR 146 ms
QRS 90 ms
QT 365 ms
QTcB 441 ms

Rajasthan Diagnostic & MR Centre
B-110, Subhash Marg, Indira Nagar, Mandawa Mod
Jhunjhunu (Raj.)

Rajasthan Diagnostic &
Medical Research Centre
Jhunjhunu

Normal



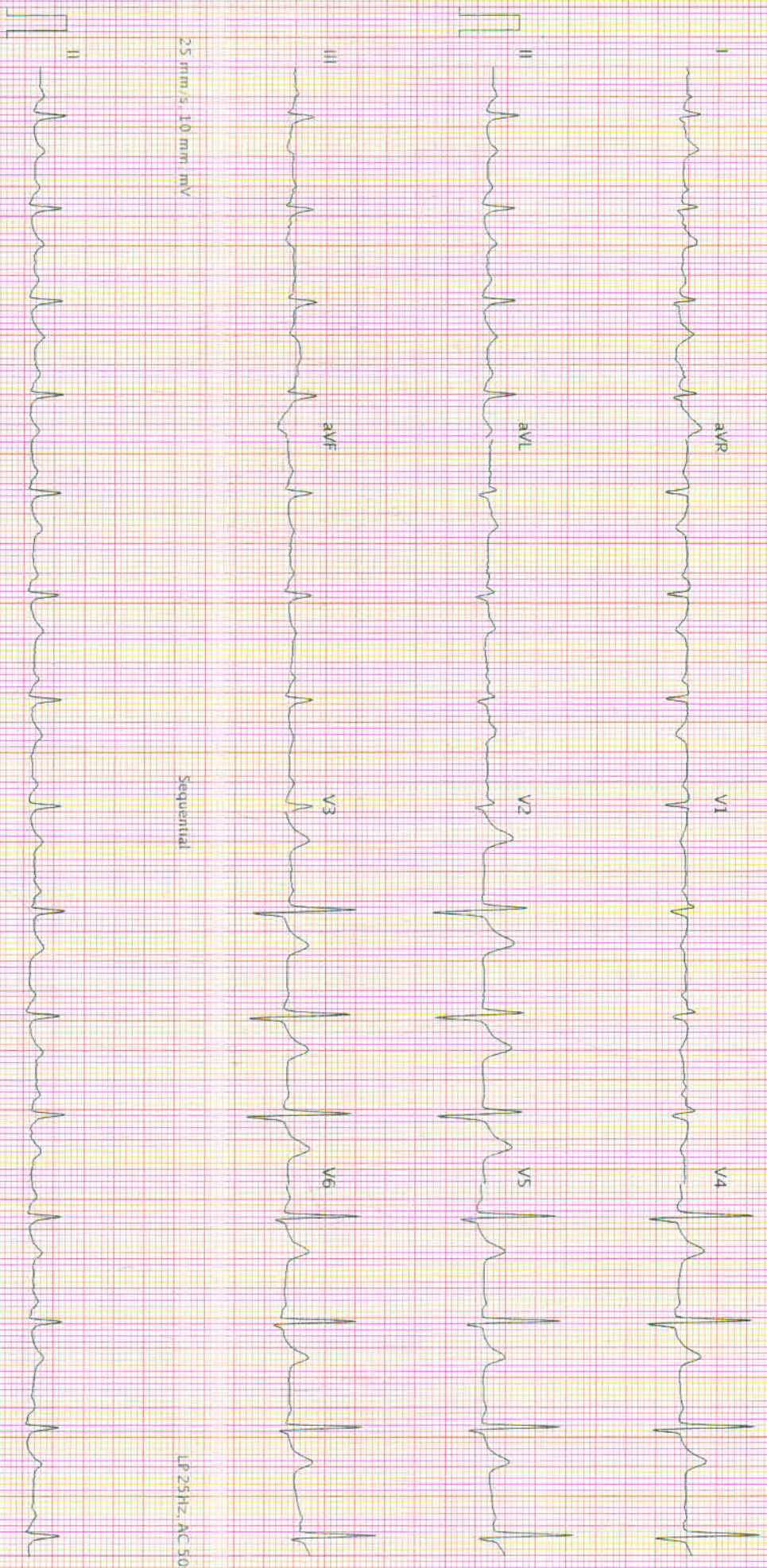

25 mm/s, 10 mm/mV

Sequential

LP 25Hz, AC 50Hz

25 mm/s, 10 mm/mV

LP 25Hz, AC 50Hz

AT 102 G2 1.2.0 (1080-009831)

Printed on 24.02.2024 11:18:16

Page 1 of 1

SCHILLER

Part No.2.157048M

CE 0123

SBD



Hematology Analysis Report

First Name: SHISHRAM
Last Name:
Gender: Male
Age: 38 Year

Sample Type:
Department:
Med Rec. No.:

Sample ID: 9
Test Time: 24/02/2024 10:08
Diagnosis:

Parameter	Result	Ref. Range	Unit
1 WBC	6.33	4.00-10.00	10 ³ /uL
2 Neu%	49.1 L	50.0-70.0	%
3 Lym%	39.1	20.0-40.0	%
4 Mon%	6.9	3.0-12.0	%
5 Eos%	4.2	0.5-5.0	%
6 Bas%	0.7	0.0-1.0	%
7 Neu#	3.10	2.00-7.00	10 ³ /uL
8 Lym#	2.48	0.80-4.00	10 ³ /uL
9 Mon#	0.44	0.12-1.20	10 ³ /uL
10 Eos#	0.27	0.02-0.50	10 ³ /uL
11 Bas#	0.04	0.00-0.10	10 ³ /uL
12 RBC	5.55 H	3.50-5.50	10 ⁶ /uL
13 HGB	12.6	11.0-16.0	g/dL
14 HCT	43.4	37.0-54.0	%
15 MCV	78.2 L	80.0-100.0	fL
16 MCH	22.7 L	27.0-34.0	pg
17 MCHC	29.0 L	32.0-36.0	g/dL
18 RDW-CV	12.3	11.0-16.0	%
19 RDW-SD	38.9	35.0-56.0	fL
20 PLT	217	100-300	10 ³ /uL
21 MPV	8.0	6.5-12.0	fL
22 PDW	10.7	9.0-17.0	%
23 PCT	0.173	0.108-0.282	%
24 P-LCR	23.3	11.0-45.0	%
25 P-LCC	51	30-90	10 ³ /uL



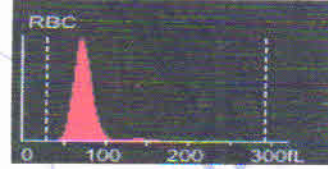

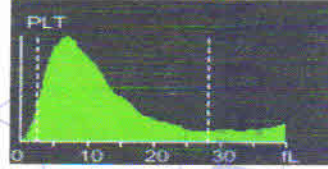

Dr. Mamta Khuteta
M D. (Path.)
RMC No : 4720/16260

Submitter: Operator: admin Approver:
Draw Time: 24/02/2024 10:08 Received Time: 24/02/2024 10:08 Validated Time:
Report Time: 24/02/2024 13:56 Remarks:

*The Report is responsible for this sample only. If you have any questions, please contact us in 24 hours



आपातकालीन सेवाएं

THIS REPORT IS NOT VALID FOR MEDICO LEGAL PURPOSE



B-110, Subhash Marg, Indira Nagar, Jhunjhunu (Raj.) Ph. No. : 1592-294977



RAJASTHANI DIAGNOSTIC & MEDICAL RESEARCH CENTRE

Fully Computerised Pathology Laboratory

MRI

CT SCAN

TMT

SONOGRAPHY

X-RAY

ECG

MEMOGRAPHY

Patient Name: **SHISH RAM**
 Sr. No. : 1866
 Patient ID No.: 2505
 Age : 39 Gender : MALE
 Ref. By Dr : MEDI-WHEEL HEALTH CHECKUP



Registered on : 24-02-2024 10:45 AM
 Collected On : 24-02-2024 10:45 AM
 Received On : 24-02-2024 10:45 AM
 Reported On : 24-02-2024 02:02 PM
 Bar Code 
 LIS Number 2 4 2 8

HAEMATOLOGY

Test Name	Observed Values	Units	Reference Intervals
ESR (Erythrocyte Sedimentation Rate)	10	mm/hr	20
BLOOD GROUPING (ABO & Rh)	B+ Positive		



Ashish Sethi

Dr. Ashish Sethi
 Consultant Biochemist

आयातकालीन सेवाएं

THIS REPORT IS NOT VALID FOR MEDICO LEGAL PURPOSE

Mamta Khutata
 Dr. Mamta Khutata
 M.D.(Path)
 RMC No. 4720/16260

T&C : * This Reports IS Not Valid For Medico Legal Purposes. * Identification and name of person is not our responsibility.

* No part of this report should be reproduced for any purpose. * Interpret result after considering Age,sex effect of drug and other relevant factor.

B-110, Subhash Marg, Indira Nagar, Jhunjhunu (Raj.) Ph. No. : 1592-294977



RAJSTHANI DIAGNOSTIC & MEDICAL RESEARCH CENTRE

Fully Computerised Pathology Laboratory

MRI

CT SCAN

TMT

SONOGRAPHY

X-RAY

ECG

MEMOGRAPHY

Patient Name: **SHISH RAM**
 Sr. No. : 1866
 Patient ID No.: 2505
 Age : 39 Gender : MALE
 Ref. By Dr : MEDI-WHEEL HEALTH CHECKUP



Registered on : 24-02-2024 10:45 AM
 Collected On : 24-02-2024 10:45 AM
 Received On : 24-02-2024 10:45 AM
 Reported On : 24-02-2024 02:02 PM
 Bar Code 
 LIS Number 2 4 2 8

HAEMATOLOGY

HbA1c(Glycosylated hemoglobin)

Test Name	Observed Values	Units	Reference Intervals
HbA1c(Glycosylated hemoglobin)	5.40	%	< 6.50 Non-Diabetic 6.50 - 7.00 Very Good Control 7.10 - 8.00 Adequate Control 8.10 - 9.00 Suboptimal Control 9.10 - 10.00 Diabetic Poor Control > 10.00 Very Poor Control
eAG (Estimated Average Glucose)	6.01	mmol/L	
eAG (Estimated Average Glucose)	108.28	mg/dL	

Method : Fluorescence Immunoassay Technology

Sample Type : EDTA Blood

Test Performed by:-

Fully Automated (EM 200) ERBA MANNHEIM.

Remarks :

Glycosylated Hemoglobin Testing is Recommended for both (a) Checking Blood Sugar Control in People who might be Pre-Diabetic. (b) Monitoring Blood Sugar Control in patients in more elevated levels, termed Diabetes Mellitus. The American Diabetic Association suggests that the Glycosylated Hemoglobin Test be Performed atleast Two Times in Year in Patients with Diabetes that are meeting Treatment Goals (and That have stable glycemic Control) and Quarterly in Patients with Diabetes whos therapy has changed or that are not meeting Glycemic Goals.

Glycosylated Hemoglobin measurement is not appropriate where there has been change in diet or Treatment within 6 Weeks. Hence people with recent Blood Loss, Hemolytic Aneamia, or Genetic Differences in the Hemoglobin Molecule (Hemoglobinopathy) such as Sickle-cell Disease and other Conditions, as well as those that have donated Blood recently, are not suitable for this Test.

BIO-CHEMISTRY

Test Name	Observed Values	Units	Reference Intervals
Glucose Fasting (Method : GOD-POD)	102.00	mg/dL	Glucose Fasting Cord: 45-96 New born, 1d: 40 -60 New born, >1d: 50-80 Child: 60-100 Adult: 74-100 >60 Y: 82-115 >90 Y: 75-121
Blood Sugar PP (Method : GOD-POD)	118.00	mg/dL	Glucose 2 h Postparandial: <120



Ashish sethi
 Dr. Ashish Sethi
 Consultant Biochemist

आपातकालीन सेवार्

THIS REPORT IS NOT VALID FOR MEDICO LEGAL PUPOSE

Mamta Khutera
 Dr. Mamta Khutera
 M.D.(Path.)
 RMC No. 4720/16260

T&C : * This Reports is Not Valid For Medico Legal Purposes. Identification and name of person is not our responsibility.

* No part of this report should be reproduced for any purpose. * Interpret result after considering Age, sex effect of drug and other relevant factor.

B-110, Subhash Marg, Indira Nagar, Jhunjhunu (Raj.) Ph. No. : 1592-294977



RAJASTHANI DIAGNOSTIC & MEDICAL RESEARCH CENTRE

Fully Computerised Pathology Laboratory

MRI

GT SCAN

TMT

SONOGRAPHY

X-RAY

ECG

MEMOGRAPHY

Patient Name: **SHISH RAM**
 Sr. No. : 1866
 Patient ID No.: 2505
 Age : 39 Gender : MALE
 Ref. By Dr : MEDI-WHEEL HEALTH CHECKUP



Registered on : 24-02-2024 10:45 AM
 Collected On : 24-02-2024 10:45 AM
 Received On : 24-02-2024 10:45 AM
 Reported On : 24-02-2024 02:02 PM
 Bar Code 
 LIS Number 2 4 2 8

BIO-CHEMISTRY KIDNEY FUNCTION TEST

Test Name	Observed Values	Units	Reference Intervals
Blood Urea (Method : Urease-GLDH)	24.00	mg/dL	Adults Women < 50 years : 13-40 Women > 50 years : 21-43 Men < 50 years : 19-45 Men > 50 years : 18-55 Children 1-3 years : 11-36 4-13 years : 15-36 13-19 years : 18-45
Creatinine (Method : Enzymatic Creatininase)	0.90	mg/dL	0.6-1.30
Calcium	10.62	mg/dL	8.5-11
Uric Acid (Method : Uricase-POD)	5.14	mg/dL	2.4-7.2

Test Name	Observed Values	Units	Reference Intervals
Gamma glutamyl transferase (GGT)	29.21	IU/L	15.0-85.0



Ashish Sethi
 Dr. Ashish Sethi
 Consultant Biochemist

आपातकालीन सेवाएं

THIS REPORT IS NOT VALID FOR MEDICO LEGAL PURPOSE

Mamta Khurata
 Dr. Mamta Khurata
 M.D.(Path.)
 RMC No. 4720/16260

T&C : * This Reports is Not valid For medico Legal Purposes. Identification and name of person is not our responsibility.
 B-110, Subhash Marg, Indira Nagar, Jhunjhunu (Raj.) Ph. No. : 1592-294977

* No part of this report should be reproduced for any purpose. * Interpret result after considering Age,sex effect of drug and other relevant factor.



RAJSTHANI DIAGNOSTIC & MEDICAL RESEARCH CENTRE

Fully Computerised Pathology Laboratory

MRI

CT SCAN

TMT

SONOGRAPHY

X-RAY

ECG

MEMOGRAPHY

Patient Name: **SHISH RAM**
 Sr. No. : 1866
 Patient ID No.: 2505
 Age : 39 Gender : MALE
 Ref. By Dr : MEDI-WHEEL HEALTH CHECKUP



Registered on : 24-02-2024 10:45 AM
 Collected On : 24-02-2024 10:45 AM
 Received On : 24-02-2024 10:45 AM
 Reported On : 24-02-2024 02:02 PM
 Bar Code 
 LIS Number 2 4 2 8

BIO-CHEMISTRY

Liver Function Test

Test Name	Observed Values	Units	Reference Intervals
SGOT/AST(Tech.:UV Kinetic)	H 45.00	U/L	5--40
SGPT/ALT(Tech.:UV Kinetic)	H 52.00	U/L	5--40
Bilirubin(Total) (Method : Diazo)	0.80	mg/dL	Adults: 0-2, Cord < 2 Newborns, premature 0-1 day :1-8, 1-2 days : 6-12, 3-5 days : 10-14 Newborns, full term 0-1 day: 2-6, 1-2 days : 6-10, 3-5 days : 4-8
Bilirubin(Direct)	0.22	mg/dL	0--0.3
Bilirubin(Indirect)	0.58	mg/dL	0.1--1.0
Total Protein (Method : BIURET Method)	7.01	g/dL	Adults : 6.4 - 8.3 Premature : 3.6 - 6.0 Newborn : 4.6 - 7.0 1 Week : 4.4 - 7.6 7-12 months : 5.1 - 7.3 1-2 Years : 5.6 - 7.5 > 2 Years : 6.0 - 8.0
Albumin(Tech.:BCG) (Method : BCG)	4.01	gm/dL	0-4 days:2.8-4.4 4d-14 yrs: 3.8-5.4 14y-18y : 3.2-4.5 Adults 20-60 yrs: 3.5-5.2 60-90 yrs: 3.2-4.6
Globulin(CALCULATION)	3.00	gm/dL	2.5--4.5
A/G Ratio(Tech.:Calculated)	1.34		1.2 -- 2.5
Alkaline Phosphatase(Tech.:Pnp Amp Kinetic)	163.00	U/L	108-306



Ashish sethi
 Dr. Ashish Sethi
 Consultant Biochemist

आपातकालीन सेवाएं

THIS REPORT IS NOT VALID FOR MEDICO LEGAL PURPOSE

Mamta Khuteta
 Dr. Mamta Khuteta
 M.D.(Path)
 RMC No. 4720/16260

T&C : * This Reports is Not Valid For Medico Legal Purposes. * Identification and name of person is not our responsibility.

* No part of this report should be reproduced for any purpose. * Interpret result after considering Age, sex effect of drug and other relevant factor.

B-110, Subhash Marg, Indira Nagar, Jhunjhunu (Raj.) Ph. No. : 1592-294977



RAJASTHANI DIAGNOSTIC & MEDICAL RESEARCH CENTRE

Fully Computerised Pathology Laboratory

MRI CT SCAN TMT SONOGRAPHY X-RAY ECG MEMOGRAPHY

Patient Name: **SHISH RAM**
 Sr. No. : 1866
 Patient ID No.: 2505
 Age : 39 Gender : MALE
 Ref. By Dr : MEDI-WHEEL HEALTH CHECKUP



Registered on : 24-02-2024 10:45 AM
 Collected On : 24-02-2024 10:45 AM
 Received On : 24-02-2024 10:45 AM
 Reported On : 24-02-2024 02:02 PM
 Bar Code : 
 LIS Number 2 4 2 8

BIO-CHEMISTRY LIPID PROFILE

Test Name	Observed Values	Units	Reference Intervals
Cholesterol (Method : CHOD-PAP)	H 244.00	mg/dL	Adults- Desirable: <200 Borderline: 200-239 High: >239 Children- Desirable: <170 Borderline: 170-199 High: >199
HDL Cholesterol	56.00	mg/dL	35-65
Triglycerides (Method : GPO)	H 194.00	mg/dL	Recommended triglycerides levels for adults: Normal: <161 High: 161-199 Hypertriglycerdemic: 200-499 Very high:>499
LDL Cholesterol	149.20	mg/dL	10-150
VLDL Cholesterol	38.80	mg/dL	0-40



Ashish sethi

Dr. Ashish Sethi
Consultant Biochemist

आपातकालीन सेवाएं

THIS REPORT IS NOT VALID FOR MEDICO LEGAL PUPOSE

Mamta Khurda
Dr. Mamta Khurda
M.D.(Path.)
RMC No. 4720/16260

B-110, Subhash Marg, Indira Nagar, Jhunjhunu (Raj.) Ph. No. : 1592-294977

T&C : * This Reports is Not Valid For medico Legal Purposes. * Identification and name of person is not our responsibility.

* No part of this report should be reproduced for any purpose. * Interpret result after considering Age,sex effect of drug and other relevant factor.



RAJSTHANI DIAGNOSTIC & MEDICAL RESEARCH CENTRE

Fully Computerised Pathology Laboratory

MRI

CT SCAN

TMT

SONOGRAPHY

X-RAY

ECG

MEMOGRAPHY

Patient Name: **SHISH RAM**
 Sr. No. : 1866
 Patient ID No.: 2505
 Age : 39 Gender : MALE
 Ref. By Dr : MEDI-WHEEL HEALTH CHECKUP



Registered on : 24-02-2024 10:45 AM
 Collected On : 24-02-2024 10:45 AM
 Received On : 24-02-2024 10:45 AM
 Reported On : 24-02-2024 02:02 PM
 Bar Code : 
 LIS Number 2 4 2 8

THYROID HORMONES T3,T4,TSH (THYROID PROFILE)

Test Name	Observed Values	Units	Reference Intervals
T3 (Total Triiodothyronine)	0.87	ng/ML	0.5 - 1.5 ng/ML
T4 (Total Thyroxine)	8.52	µg/dL	4.60-12.50 µg/dL
TSH (Thyroid Stimulating Hormone)	1.98	µIU/mL	0.35 -- 5.50 µIU/mL

Sample Type : Serum

Test Performed by:-

Fully Automated Chemi Luminescent Immuno Assay (ARCHITECT- i1000 PLUS) Abbott USA

Remarks :

Primary malfunction of the Thyroid gland may result in excessive (hyper) or Low (hypo) release of T3 or T4. In addition, as TSH directly affect thyroid function, malfunction of the pituitary or the hypothalamus influences the thyroid gland activity.

Disease in any portion of the thyroid-pituitary-hypothalamus system may influence the level of T3 and T4 in the blood, in Primary Hypothyroidism, TSH levels are significantly elevated, while in secondary and tertiary hypothyroidism, TSH levels may be low. In addition, in Euthyroid sick syndrome, multiple alterations in serum thyroid function test findings have been recognized.



Ashish Sethi
 Dr. Ashish Sethi
 Consultant Biochemist

आपातकालीन सेवाएं

THIS REPORT IS NOT VALID FOR MEDICO LEGAL PURPOSE

Mamta Khutela
 Dr. Mamta Khutela
 M.D.(Path.)
 RMC No. 4720/16260

B-110, Subhash Marg, Indira Nagar, Jhunjhunu (Raj.) Ph. No. : 1592-294977

T&C : * This Reports is Not Valid For Medico Legal Purposes. * Identification and name of person is not our responsibility.

* No part of this report should be reproduced for any purpose. * Interpret result after considering Age,sex effect of drug and other relevant factor.



RAJASTHANI DIAGNOSTIC & MEDICAL RESEARCH CENTRE

Fully Computerised Pathology Laboratory

MRI

CT SCAN

TMT

SONOGRAPHY

X-RAY

ECG

MEMOGRAPHY

Patient Name: **SHISH RAM**
 Sr. No. : 1866
 Patient ID No.: 2505
 Age : 39 Gender : MALE
 Ref. By Dr : MEDI-WHEEL HEALTH CHECKUP



Registered on : 24-02-2024 10:45 AM
 Collected On : 24-02-2024 10:45 AM
 Received On : 24-02-2024 10:45 AM
 Reported On : 24-02-2024 02:02 PM
 Bar Code 
 LIS Number 2 4 2 8

URINE EXAMINATION URINE COMPLETE

Test Name	Observed Values	Units	Reference Intervals
PHYSICAL			
Quantity		ml	
Colour	Yellow		
Appearance / Transparency	Clear		
Specific Gravity	1.020		
PH	6.0		4.5--6.5
CHEMICAL			
Reaction	Acidic		
Albumin	TRACE		
Urine Sugar	Nil		
MICROSCOPIC			
Red Blood Cells	Nil	/h.p.f.	
Pus Cells	2--3	/h.p.f.	
Epithelial Cells	1--2	/h.p.f.	
Crystals	Nil	/h.p.f.	
Casts	Nil	/h.p.f.	
Bactria	Nil	/h.p.f.	
Others	Nil	/h.p.f.	
Test Name	Observed Values	Units	Reference Intervals
URINE SUGAR FASTING	Nil		
URINE SUGAR PP	Nil		

<<< END OF REPORT >>>

>>> Results relate only to the sample as received. Kindly correlate with clinical condition. <<<

Note: This report is not valid for medico legal purposes.



Ashish Sethi
 Dr. Ashish Sethi
 Consultant Biochemist

आपातकालीन सेवार्

THIS REPORT IS NOT VALID FOR MEDICO LEGAL PURPOSE

Mamta Khute
 Dr. Mamta Khute
 M.D.(Path)
 RMC No. 4720/16260

B-110, Subhash Marg, Indira Nagar, Jhunjhunu (Raj.) Ph. No. : 1592-294977

T&C : * This Reports is Not Valid For Medico Legal Purposes. Identification and name of person is not our responsibility.

* No part of this report should be reproduced for any purpose. * Interpret result after considering Age,sex effect of drug and other relevant factor.



RAJASTHANI DIAGNOSTIC & MEDICAL RESEARCH CENTRE

Fully Computerised Pathology Laboratory

MRI

CT SCAN

TMT

SONOGRAPHY

X-RAY

ECG

MEMOGRAPHY

NAME : SHISHRAM	AGE 38 /SEX M
REF. BY : BOB HEALTH CHECK-UP	DATE: 24.02.2024

X-RAY CHEST PA

- Both lung fields appear normal in under view
- No e/o consolidation or cavitations is seen.
- Both costo-phrenic angles appear clear.
- Cardiac size is within normal limits.
- Both domes of diaphragm appear normal.
- Bony thoracic cage & soft tissue shadow appear normal.

IMPRESSION :- NORMAL X-RAY CHEST (PA)

JHUNJHUNU (RAJ.)

DR. ANUSHA MAHALAWAT

MD (RADIOLOGIST)

RMC -38742/25457



आपातकालीन सेवाएं

THIS REPORT IS NOT VALID FOR MEDICO LEGAL PUROSE

