

Dear **Prime Hospital and Research Centre.**

City : Dewas . Address : Shop No- 105 A Civil Line Main Road Dewas,

We have received the confirmation for the following booking .

Name : MR. PATLE PANKAJ

Age : 34

Gender : Male

Package Name : Medi-wheel Full Body Health Checkup Male Below 40

User Location : M.G.ROAD,BAGLI, Madhya Pradesh,455227

Contact Details : 7354578611

Booking Date : 17-03-2023

Appointment Date : 25-03-2023

Member Information			
Booked Member Name	Age	Gender	Cost(In INR)
MR. PATLE PANKAJ	34	Male	Cashless
Total amount to be paid			Cashless

We will get back to you with confirmation update shortly. Please find the package details as attached for your reference.

Package Name : Medi-wheel Full Body Health Checkup Male Below 40 - Includes (37)Tests

Tests included in this Package :

Ecg, TSH, X-ray Chest, Stress Test (tmt)/ 2d Echo, Blood Sugar Postprandial, A:g Ratio, Blood Group, Total Cholesterol, Triglycerides, Fasting Blood Sugar, Ultrasound Whole Abdomen , Glycosylated Haemoglobin (hba1c), Hdl, Vldl, Urine Analysis, LDL, Total Protine, General Consultation, HDL/ LDL ratio, GGT(Gamma-glutamyl Transferase), Eye Check-up consultation, ALP (ALKALINE PHOSPHATASE), Uric Acid, AST/ALT Ratio, Serum Protein, CBC with ESR, Stool Analysis, Urine Sugar Fasting, Urine Sugar PP, T3, T4, Cholesterol Total / HDL Ratio, BUN, BUN/Creatinine Ratio, Bilirubin Total & Direct and Indirect, Albumin, Globulin

© 2023-2024 , Arcofemi Healthcare Limited.





Patient's Name: **MR. PANKAJ PATLE**
Age & Sex : 34 Yrs., Male
Referred by : DR. PAWAN CHILLORIA M.B.B.S.M.D.
Consultant Dr. : DR. PAWAN CHILLORIA M.B.B.S.M.D.

Ref.No. : 2223-0003033
Date : 25/03/2023



Haematology Examination

Test Name	Result	Normal Range
Heamoglobin	12.3 gm/dl	M: 13.5 - 18.0 F: 11-16
Total WBC Count	7,600 /cumm	4,000 - 11,000
Neutrophils	75 %	40 - 75
Lymphocytes	20 %	20 - 50
Monocytes	03 %	0 - 10
Eosinophils	02 %	1 - 6
Basophils	00 %	0 - 1
E.S.R. (Wintrobess' Method)	14 mm	M: 1- 13 F: 1-20
P.C.V.	41.0 %	M: 40-52 F: 35-45
R.B.C. Count	4.62 milli/cumm	M: 4.5 -6.5 F: 3.5-5.5
M.C.V.	88.74 fl.	74 -96
M.C.H.	26.62 pg.	27 - 32
M.C.H.C	30.00 g/dl	30 - 35
Platelet Count	2.65 lacs/cumm	1.5 - 4.5
Blood Group	"A"	
Rh (D)	Positive	



All Investigations have technical and biological limitations. Please correlate clinically as well as with other investigative findings.
A Review should be requested in case of any disparity. This Report is not valid for medicolegal purpose.



Patient's Name: **MR. PANKAJ PATLE**
Age & Sex : 34 Yrs. Male
Referred by : DR. PAWAN CHILLORIA M.B.B.S.M.D.
Consultant Dr. : DR. PAWAN CHILLORIA M.B.B.S.M.D.

Ref.No. : **2223-0003033**
Date : **25/03/2023**



Test Name	Result	Normal Range
Biochemical Examination		
GLUCOSE FASTING	101.0 mg/dl	70-100
BLOOD UREA	25.0 mg/dl	15 - 40
S. CREATININE	0.74 mg/dl	0.5- 1.5
BLOOD UREA NITROGEN	11.68 mg/dl	5-21
S. URIC ACID	4.6 mg/dl	M: 2.5-7 F: 1.5 - 6
GAMMA -GT	31 IU/L	M 8-61 F 5-36
Lipid Profile		
TOTAL LIPIDS	535.98	400-700
S. CHOLESTEROL	175.0 mg/dl	150-240
HDL CHOLESTEROL	44.0 mg/dl	30 - 70
S. TRIGLYCERIDES	182.0 mg/dl	< 150 Normal 150-200 Border line high > high
L.D.L. CHOLESTEROL	94.60 mg/dl	Low Risk < 100 , Normal Risk 139-160 >160
V.L.D.L.	36.40 mg/dl	upto 40
RISK RATIO	3.98	Up to 4.97



All Investigations have technical and biological limitations. Please correlate clinically as well as with other investigative findings.
A Review should be requested in case of any disparity. This Report is not valid for medicolegal purpose.



Patient's Name: **MR. PANKAJ PATLE**
Age & Sex : 34 Yrs., Male
Referred by : DR. PAWAN CHILLORIA M.B.B.S.M.D.
Consultant Dr. : DR. PAWAN CHILLORIA M.B.B.S.M.D.

Ref.No. : **2223-0003033**
Date : **25/03/2023**

Liver Profile



Test Name	Result	Normal Range
TOTAL BILIRUBIN	0.99 mg/dl	0.0 - 1.00
DIRECT BILIRUBIN	0.54 mg/fl	0.0 - 0.25
INDIRECT BILIRUBIN	0.45 mg/dl	0.0 - 0.75
S.G.O.T.	25.0 IU/L	upto 49
S.G.P.T.	29.0 IU/L	upto 40
ALKALINE PHOSPHATASE	178.0 IU/L	Ad. 100-250 Ch. 250-770
TOTAL PROTEINS	7.2 g/dl	6.2 - 8.3
ALBUMIN	4.3 g/dl	3.5 - 5.0
GLOBULIN	2.90 g/dl	2.3 - 3.5
A/G RATION	1.48:1	1.2-1.8 : 1
HbsAg	Non Reactive	





Patient's Name: **MR. PANKAJ PATLE**
Age & Sex : 34 Yrs., Male
Referred by : **DR. PAWAN CHILLORIA M.B.B.S.M.D.**
Consultant Dr. : **DR. PAWAN CHILLORIA M.B.B.S.M.D.**

Ref.No. : **2223-0003033**
Date : **25/03/2023**

Thyroid Test



Test Name	Result	Normal Range
Total Triiodothyronine (T3)	1.23 ng/ml	0.60- 1.81
Total Thyroxine (T4)	2.65 ug/dl	4.5 - 12.6
Thyroid Stimulating Hormone (TSH)	3.25 uIU/ml	0.34 - 5.5





Patient's Name : **MR.PANKAJ PATLE**
Age & Sex : 34 YRS. MALE
Referred by : DR. PAWAN CHILLORIA M.B.B.S.M.D.
Consultant Dr. : DR. PAWAN CHILLORIA M.B.B.S.M.D.

DATE : 25/03/2023

GLUCATED HAEMOGLOBIN (HBA1C),

Parameters	observed value	unit	Biological reference Interval
Glyc. Hb (HbA1c) :	4.3		Normal : 4.2 - 6.0 Good control : 6.5 - 8.0 Fair control : 8.0 - 10.0 Poor control : > 10.0
Average Blood Glyc	106.0.0mg/dl		0-154

End of Report

Note - All Pathological tests have technical and biological limitations. Please correlate clinically and with other Investigative findings. A review should be requested in case of any disparity. This report is not valid for medicolegal purpose.





Patient's Name: **MR. PANKAJ PATLE**
Age & Sex : 34 Yrs., Male
Referred by : DR. PAWAN CHILLORIA M.B.B.S.M.D.
Consultant Dr. : DR. PAWAN CHILLORIA M.B.B.S.M.D.

Ref.No. : **2223-0003033**
Date : **25/03/2023**

EXAMINATION OF STOOL



Physical Examination

Colour	Blackish
Consistency	Solid
Mucus	Absent
Blood	Absent

Chemical Examination

Reaction pH	Acidic
Reducing Sugar	Negative
Occult Blood	Absent

Microscopic Examination

Pus Cells	2-3 /hpf	Bacteria	Absent
Starch	Absent	Parasite	Nil
Vegetables	Absent	Red Blood Cells	Absent
Macrophages	Absent	Fat Globules	Absent
Undigested Food Particals	Absent	Epithelial Cells	Absent
Cyst	Nil	Ova	Nil





Patient's Name: **MR. PANKAJ PATLE**
Age & Sex : 34 Yrs., Male
Referred by : **DR. PAWAN CHILLORIA M.B.B.S.M.D.**
Consultant Dr. : **DR. PAWAN CHILLORIA M.B.B.S.M.D.**

Ref.No. : **2223-0003033**
Date : **25/03/2023**



EXAMINATION OF URINE

Physical Examination

Collection From : **Hospital**
Sample Collection : **Random**
Quantity : **30 ml**
Colour : **Pale Yellow**
Appearance : **S.Turbid**
Specific Gravity : **1.015**

Chemical Examination

Reaction : **Acidic**
Albumin : **Nil**
Sugar : **Nil**
Ketone Bodie : **Absent**
Bile Salts : **Absent**
Bile Pigment : **Absent**
Occult Blood : **Negative**

Microscopic Examination

(After Centrifugation at 2000 rpm. for 5 minuts)

Leucocytes(Pus Cells) : **2-3 /hpf**
Epithelial Cells : **1-2 /hpf**
Red Blood Cells : **NIL /hpf**
Crystals : **Absent**
Spermatozoa : **Absent**
Parasites : **Absent**
Cast : **Absent**
Yeast Cells : **Absent**
Bactiria : **Nil**

Trichomonoas Vaginalls: Absent

DR. RAJ
M.B.B.S.DCP
(PATHOLOGIST)

All Investigations have technical and biological limitations. Please correlate clinically as well as with other investigative findings.
A Review should be requested in case of any disparity. This Report is not valid for medicolegal purpose.

Better Diagnosis, Better Care

प्राइम हॉस्पिटल एण्ड रिसर्च सेन्टर

हमारा उद्देश्य बेहतर चिकित्सा सेवाएं उपलब्ध कराना

105-ए, सिविल लाईन, मेन रोड, देवास फोन : 07272 -400060, 9827265457

Date

Patient's Name : MR. PANKAJ PATLE
Date : 25/03/2023
Age & Sex : 34Yr. MALE
Referred : DR. P.K.CHILLORIA [M.D]
Consultant Dr : DR. P.K.CHILLORIA [M.D]

Radiologist's Report

X RAY CHEST PA VIEW

- CHEST X RAY PA VIEW TAKEN IN FULL INSPIRATION
- TRACHEA IN A CENTRAL POSITION.
- CARDIOPHERENIC AND COSTOPHERENIC ANGLES ARE FREE
- PROMINENT BRONCHO VASCULAR MARKINGS PRESENT
- CARDIAC SHADOW APPEARS NORMAL
- NO BONY ABNORMALITIES DETECTED

IMPRESSION :- SUGGESTIVE OF BRONCHITIS.



R. Patle

Better Diagnosis, Better Care

प्राइम हॉस्पिटल एण्ड रिसर्च सेन्टर

हमारा उद्देश्य बेहतर चिकित्सा सेवाएं उपलब्ध कराना

105-ए, सिविल लाईन, मेन रोड, देवास फोन : 07272 -400060, 9827265457

Date

ECHO REPORT

Date:25/03/2023

Patient's Name : MR. PANKAJ PATLE

AGE/SEX 34 / M

Ref. Doctor : Dr. PAWAN KUMAR CHILLORIA MBBS, MD.

M. Mode

PARAMETERS

MEASUREMENT mm.

1. LV ID (Diastolic)	38
2. LVID (Systolic)	25
3. EF	62 %
4. IVS	09
5. Posterior wall	09
6. Aorta	31
7. LA	39
8. RV	27

2-D ECHO

1. RWMA ARE NOT PRESENT AT REST
2. IAS / IVS intact.
3. No clot / vegetation / NO Pericardial Effusion.

DOPPLER

1. MV flow E > A, AV flow vP m/sec
2. NO MR/TR/AR.
3. No significant gradient across any valves.

IMPRESSION: NORMAL ECHO STUDY.
LVEF-62%



DR. PAWAN KUMAR CHILLORIA
MBBS, MD.

P. Patle

10mm/mV AUTO

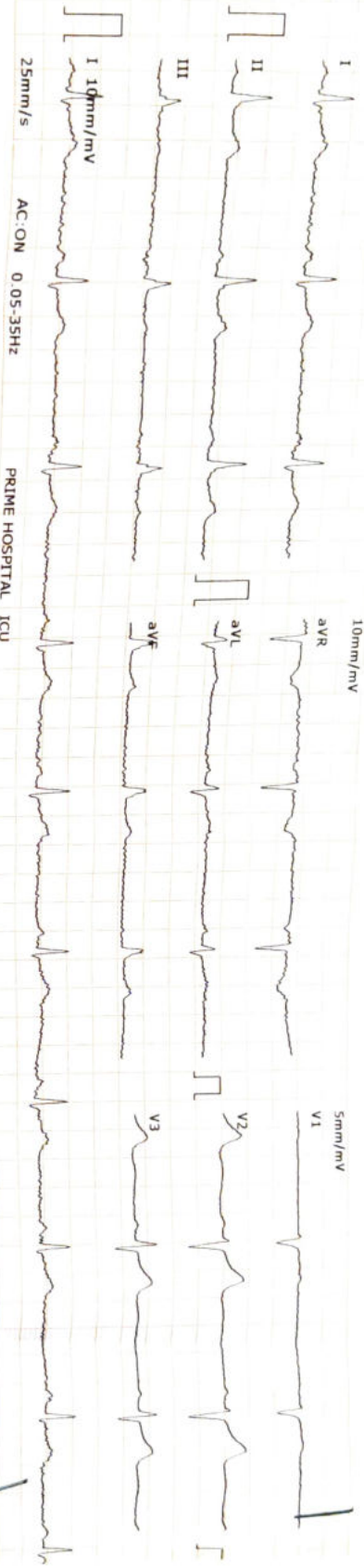

5mm/mV

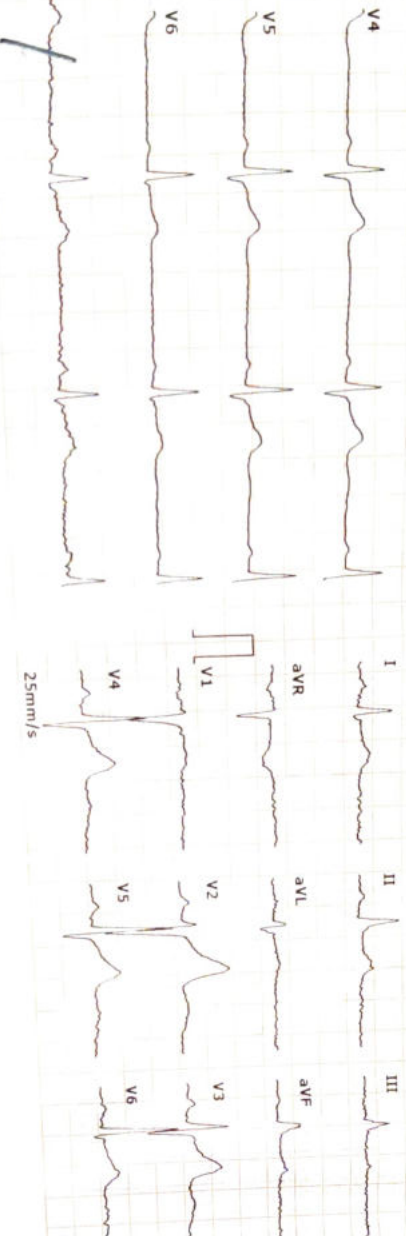

ID: 00002490

2023-3-24 21:34:15

Name: Pardeep Ratta

Age: 34yrs

Weight(Kg): 70

HR: 55 bpm

P-R: 136 ms

Q-R-S: 123 ms

QT/QTc: 420/400 ms

P/QRS/T AXES: deg 53/59/53

RV5/SV1: mv 1.43/0.88

RV5+SV1: mv 2.31

*The result must be confirmed by doctor!
Report Confirmed by: DR P K CHILLORIA

<< Conclusion >>
802 Sinus Bradycardia
** SUSPECTED ABNORMAL ECG **

BP = 130/88 mmHg

Signature: Pardeep Ratta

Signature: Pardeep Ratta



Signature: P. Ratta

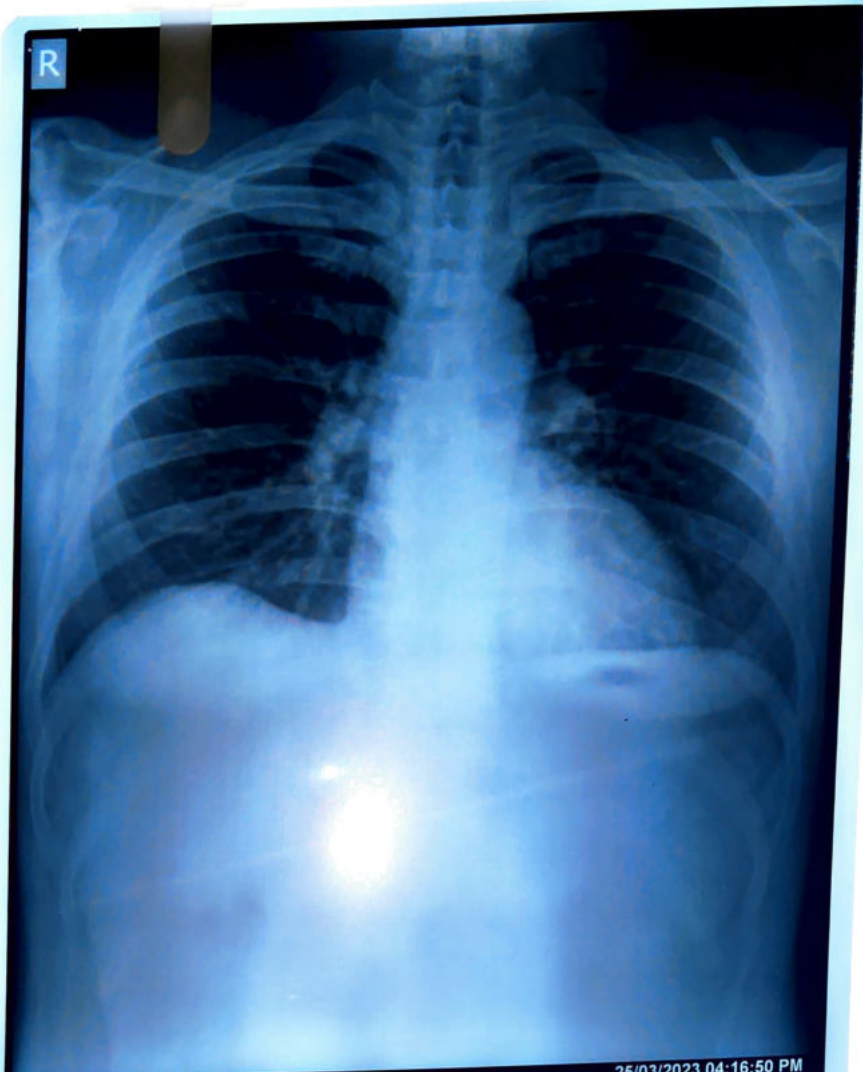

MR PATLE PANKAJ 36 year(s) Male
DR.P.K. CHILLORIA (MBBS MD)

Chest
Chest PA

25/03/2023 04:16:50 PM

PRIME HOSPITAL & RESEARCH CENTRE , DEWAS (M.P.)