

Name : Mrs. HUMAKALA PANTI Age : 52Yr 0Mth 0Days Gender : Female
UHID : AHLG2.0000028318 / APHCAH14363 W/BNo/RefNo : AHC
SIN \ LRN : 120884102 \ 120884108 \ 120884103 \ 9373296
Specimen : Serum
Ref Doctor : Dr. Prabin Kumar Saikia



Collected on : 25-MAR-2023 08:54:56 AM Received on : 25-MAR-2023 10:04:36 AM Reported on : 25-MAR-2023 11:51:55 AM

TEST NAME	RESULT	BIOLOGICAL REFERENCE INTERVALS	UNITS
ALT(SGPT) - SERUM / PLASMA (UV With P5P-IFCC)	51	Healthy Females:14-59 U/L	U/L
ALBUMIN - SERUM (Brom Cresol Green)	3.9	Healthy Adults:3.5-5.2	g/dL
GLOBULIN-SERUM(Calculated)	3.2	Healthy Adults: 1.8 - 3.6	
ALBUMIN:GLOBULIN-SERUM(RATIO)(Calculated)	1 *	0 - 0	
ALKALINE PHOSPHATASE - SERUM/PLASMA PNPP,AMP Buffer-IFCC	94	Healthy Adults:40-150	U/L
AST (SGOT) - SERUM (UV With P5P-IFCC)	35	Healthy Adults:15 - 37	U/L
BILIRUBIN, TOTAL - SERUM (Modified Doumas Ref. method/Jendrassik & Grof.)	1.0	Healthy Adults:<=1.0	mg/dL
CHOLESTEROL - SERUM / PLASMA (Cholesterol Oxidase)	118	Desirable:<200 Borderline:200 - 240 High Risk:>=240	mg/dL
GGTP: GAMMA GLUTAMYL TRANSPEPTIDASE - SERUM (L-gamma-glutamyl-3-carboxy-4-nitranilide)	22	Healthy Women:5 - 55	U/L
GLUCOSE -PLASMA (FASTING) (Hexokinase)	97	Non-Diabetic: <=100 Pre-Diabetic: 100-125 Diabetic: >=126	mg/dL

CONSULTANTS

Page 1 of 3

DR. I. KALITA, MD

DR. T. SARMA, DCP

DR. P. GOSWAMI, MD

DR. M. SAIKIA, MD(BIOCHEMISTRY)

DR. A. VERMA, DCP

DR. M. BARMAN, MD

DR. D.J. LAHON, MD (MICRO)

DR. M. SARMA, MD (MICRO)

* The results relate to sample tested only. Partial reproduction of reports is prohibited.

Name : Mrs. HUMAKALA PANTI Age : 52Yr 0Mth 0Days Gender : Female
 UHID : AHLG2.0000028318 / APHCAH14363 W/BNo/RefNo : AHC
 SIN \ LRN : 120884102 \ 120884108 \ 120884103 \ 9373296
 Specimen : Serum
 Ref Doctor : Dr. Prabin Kumar Saikia



Collected on : 25-MAR-2023 08:54:56 AM Received on : 25-MAR-2023 10:04:36 AM Reported on : 25-MAR-2023 11:51:55 AM

HDL CHOLESTEROL - SERUM / PLASMA (Direct Measurement)	39 *	Low: <40 High: >=60	mg/dL
TOTAL CHOLESTEROL/HDL CHOLESTEROL RATIO(Calculated)	3.0	Desirable :< 4.5	
LDL CHOLESTEROL - SERUM / PLASMA (DIRECT LDL) (Homogenous Method)	64	Optimal:<100 Near Optimal:100-129 Borderline High:130-159 High:160-189 Very High:>=190	mg/dL
PROTEIN, TOTAL - SERUM (Biuret)	7.1	Healthy Adults:6.4-8.3	mg/dl
TRIGLYCERIDES - SERUM (Glycerol Phosphate Oxidase)	140	Normal : <150 Borderline High :150-199 High : 200-499 Very High : >=500	mg/dL
UREA - SERUM (Enzymatic,Urease-GLDH) (Urease)	7 *	>50 years:21-43	mg/dL
URIC ACID - SERUM (Modified Uricase)	4.7	Healthy Women:2.6 - 6.0	mg/dL
VLDL CHOLESTEROL - SERUM CALCULATED.	28	Desirable:<30	
BILIRUBIN CONJUGATED (DIRECT) - SERUM			

CONSULTANTS

Page 2 of 3

DR. I. KALITA, MD

DR. T. SARMA, DCP

DR. P. GOSWAMI, MD

DR. M. SAIKIA, MD(BIOCHEMISTRY)

DR. A. VERMA, DCP

DR. M. BARMAN, MD

DR. D.J. LAHON, MD (MICRO)

DR. M. SARMA, MD (MICRO)

* The results relate to sample tested only. Partial reproduction of reports is prohibited.

Name : Mrs. HUMAKALA PANTI Age : 52Yr 0Mth 0Days Gender : Female
 UHID : AHLG2.0000028318 / APHCAH14363 W/BN0/RefNo : AHC
 SIN \ LRN : 120884102 \ 120884108 \ 120884103 \ 9373296
 Specimen : Serum
 Ref Doctor : Dr. Prabin Kumar Saikia



Collected on : 25-MAR-2023 08:54:56 AM Received on : 25-MAR-2023 10:04:36 AM Reported on : 25-MAR-2023 11:51:55 AM

(Jendrassik & Grof)	0.2	Healthy Adults: 0.0-0.5	mg/dL
CREATININE - SERUM			
JAFFE METHOD	0.6	Healthy Women: 0.57 - 1.11	mg/dL
TOTAL T3: TRI IODOTHYRONINE - SERUM	2.5	Healthy Adults	nmol/L
(Eclia)		Euthyroid: 1.2-3.1	
TOTAL T4: THYROXINE - SERUM	126.4	Healthy Adults	nmol/L
(Eclia)		Euthyroid: 58.1-154.8	
TSH: THYROID STIMULATING HORMONE - SERUM	4.17	Healthy Adults Euthyroid:	uIU/mL
(Eclia)		0.270-4.20	
GLUCOSE - PLASMA (POST PRANDIAL)			
(Hexokinase)			
POST PRANDIAL (Hexokinase)	101	Normal: <140	mg/dL
		Pre-Diabetic: 140-199	
		Diabetic :>=200	

Report Status: Final

KINDLY CORRELATE RESULTS WITH CLINICAL FINDINGS.

ApollO HOSPITALS
GUWAHATI
TOUCHING LIVES

* END OF REPORT *

CHECKED BY 1078452
1078550

Printed On : 26-MAR-2023 01:38:32 PM

DR. MOUSHUMI SAIKIA, MD
REDG NO. 14979 AMC
CONSULTANT BIOCHEM

CONSULTANTS

Page 3 of 3

DR. I. KALITA, MD

DR. T. SARMA, DCP

DR. P. GOSWAMI, MD

DR. M. SAIKIA, MD (BIOCHEMISTRY)

DR. A. VERMA, DCP

DR. M. BARMAN, MD

DR. D.J. LAHON, MD (MICRO)

DR. M. SARMA, MD (MICRO)

* The results relate to sample tested only. Partial reproduction of reports is prohibited.

Name : Mrs. HUMAKALA PANTI Age : 52Yr 0Mth 0Days Gender : Female
 UHID : AHLG2.0000028318 / APHCAH14363 W/BN/RefNo : AHC
 SIN \ LRN : 120884104 \ 9373296
 Specimen : Whole blood
 Ref Doctor : Dr. Prabin Kumar Saikia



Collected on : 25-MAR-2023 08:54:56 AM Received on : 25-MAR-2023 10:01:13 AM Reported on : 25-MAR-2023 11:04:28 AM

TEST NAME	RESULT	BIOLOGICAL REFERENCE INTERVALS	UNITS
GLYCOSYLATED HEMOGLOBIN (HBA1C) - WHOLE BLOOD	5.2	GOAL:<6.5% Prediabetic:5.7-6.4%	%
GLYCOSYLATED HEMOGLOBIN (HbA1C) - WHOLE BLOOD		Diabetic:>6.5% Non-diabetic:<5.7%	
		Uncontrolled-diabetics>8%	
Mean Plasma Glucose (MPG) Estimate:	102.5400		mg/dL
Methodology Type	Ion Exchange High Performance Liquid Chromatography		

Report Status:Final

KINDLY CORRELATE RESULTS WITH CLINICAL FINDINGS.

* END OF REPORT *

CHECKED BY 1078450
1078550

Printed On : 26-MAR-2023 01:38:53 PM

DR. MOUSHUMI SAIKIA, MD
REDG NO. 14979 AMC
CONSULTANT BIOCHEM

CONSULTANTS

Page 1 of 1

DR. I. KALITA, MD

DR. T. SARMA, DCP

DR. P. GOSWAMI, MD

DR. M. SAIKIA, MD(BIOCHEMISTRY)

DR. A. VERMA, DCP

DR. M. BARMAN, MD

DR. D.J. LAHON, MD (MICRO)

DR. M. SARMA, MD (MICRO)

* The results relate to sample tested only. Partial reproduction of reports is prohibited.

Name : Mrs. HUMAKALA PANTI Age 52Yr 0Mth 0Days Gender Female
 UHID : AHLG2.0000028318 / APHCAH14363 W/BNo/RefNo : AHC
 SIN ILRN : 120884105 \ 120884107 \ 9373296
 Specimen : Urine
 Ref Doctor : Dr. Prabin Kumar Saikia



Collected on : 25-MAR-2023 08:54:56 AM Received on : 25-MAR-2023 11:23:28 AM Reported on : 25-MAR-2023 01:15:23 PM

TEST NAME	RESULT	BIOLOGICAL REFERENCE INTERVALS	UNITS
HEMOGRAM(CBC+ESR+RECTIC+PS)			
Hemoglobin	11.1 *	12.0 - 15.0	g/dl
RBC COUNT	2.92 *	3.8 - 4.8	Million/ul
MCV	108.9 *	82.0 - 92.0	fl
MCH	38 *	26.0 - 32.0	pg
MCHC	34.9	31.0 - 36.0	g/dl
RDW-CV	17.6 *	11.6 - 14	%
RETICULOCYTE COUNT	2.16	Healthy Adult -0.5-2.5%	%
Platelet Count	184	150 - 400	10 ³ /mm ³
ERYTHROCYTE SEDIMENTATION RATE (ESR)	40 *	0 - 20	mm/1st hr
Differential Count			
Neutrophils	75.3 *	40 - 70	%
Lymphocytes	20.4	20 - 40	%
Eosinophils	1.7	1 - 6	%
Monocytes	2.4	2 - 10	%
Basophils	0.2	0 - 2	%
PERIPHERAL SMEAR			
RBC:	Normocytic & normochromic		
WBC:	Total and Differential counts are within normal limits		
Platelets:	Adequate on the smear		
Hemoparasites	No hemoparasites		
PACKED CELL VOLUME [PCV]	31.8 *	36 - 46	%
URINE- BENCE JONES PROTEINS	Negative	Negative	
URINE ROUTINE (CUE)			

CONSULTANTS

DR. I. KALITA, MD

DR. T. SARMA, DCP

Page 1 of 2

DR. P. GOSWAMI, MD

DR. M. SAIKIA, MD(BIOCHEMISTRY)

DR. A. VERMA, DCP

DR. M. BARMAN, MD

DR. D.J. LAHON, MD (MICRO)

DR. M. SARMA, MD (MICRO)

* The results relate to sample tested only. Partial reproduction of reports is prohibited.

Name : Mrs. HUMAKALA PANTI Age 52Yr 0Mth 0Days Gender Female
 UHID : AHLG2.0000028318 / APHCAH14363 W/BNo/RefNo : AHC
 SIN \LRN : 120884105 \ 120884107 \ 9373296
 Specimen : Urine
 Ref Doctor : Dr. Prabin Kumar Saikia

Collected on : 25-MAR-2023 08:54:56 AM Received on : 25-MAR-2023 11:23:28 AM Reported on : 25-MAR-2023 01:15:23 PM

Color,:	Pale yellow	Pale Yellow/amber	
Transparency:	Clear	Clear	
Specific Gravity(Strip Method)	1.010 *	1.016 - 1.026	
pH(Strip Method+ Ph Paper)	6.0	4.6 - 8	
Glucose:(Benedicts+Strip Method)	Negative	Negative	
Protein :(Strip+Heat Method)	Negative	Negative	
DEPOSITS:(Microscopy)			
RBC	Not Detected.	Upto 3 Cells/hpf	
WBC/Pus Cells	1-2/HPF	Upto to 5 Cells/hpf	
Squamous epithelial cells	+	Up to 20	
Casts:(Microscopy)	Not Detected	Absent	/lpf
Crystals:	Not Detected	Absent	/lpf
Nitrite	Negative	Negative	
URINE SUGAR	Not Detected.		
Report Status:Final			

KINDLY CORRELATE RESULTS WITH CLINICAL FINDINGS.

* END OF REPORT *



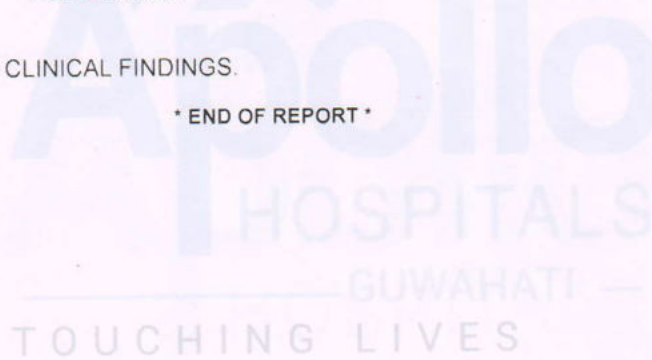

CHECKED BY : 1078435

Printed On : 26-MAR-2023 01:39:16 PM

DR. ASHWIN VERMA, D.C.P
ASSOCIATE CONSULTANT PATHOLOGIST
REGD NO. 5340 AMC

CONSULTANTS

DR. I. KALITA, MD

DR. T. SARMA, DCP

Page 2 of 2

DR. P. GOSWAMI, MD

DR. M. SAIKIA, MD(BIOCHEMISTRY)

DR. A. VERMA, DCP

DR. M. BARMAN, MD

DR. D.J. LAHON, MD (MICRO)

DR. M. SARMA, MD (MICRO)

* The results relate to sample tested only. Partial reproduction of reports is prohibited.

Name : Mrs. HUMAKALA PANTI Age : 52Yr 0Mth 0Days Gender : Female
UHID : AHLG2.0000028318 / APHCAH14363 W/BNo/RefNo : AHC
SIN \LRN : 120884106 \ 9373296
Specimen : Blood
Ref Doctor : Dr. Prabin Kumar Saikia



Collected on : 25-MAR-2023 08:54:56 AM Received on : 25-MAR-2023 12:37:07 PM Reported on : 25-MAR-2023 12:40:32 PM

TEST NAME **RESULT**

BLOOD GROUPING AND TYPING

ABO Group: O
Rh (D) Type: POSITIVE
Report Status:Final

KINDLY CORRELATE RESULTS WITH CLINICAL FINDINGS.

* END OF REPORT *



CHECKED BY : 1078548

First Report Printed On : 25-MAR-2023 12:40:38 PM
Printed On : 25-MAR-2023 12:41:45 PM

CONSULTANTS
DR. DEEPA BHUYAN
MOIC, BLOOD BANK

* The results relate to sample tested only. Partial reproduction of reports is prohibited.

Patient ID:	0000028318	Patient Name:	HOMA KANTI PANTI
Age:	52 Years	Sex:	F
Accession Number:		Modality:	US
Study Date:	25-Mar-2023	Study:	W/A
Referring Physician:	DR P KR SAIKIA		

USG OF WHOLE ABDOMEN

LIVER

The liver shows focal fatty infiltration. No focal lesion is seen. The intrahepatic portal and hepatic venous system are normal. The intrahepatic bile ducts are not dilated.

GALL BLADDER

The gall bladder is normally distended and shows smooth contour. There is no obvious echoreflexive calculus in the gall-bladder. GB wall thickness is within normal limit.

CBD

The CBD is normal in course and calibre. No obvious luminal pathology in visualized portion.

SPLEEN

The spleen is normal in size and echotexture. No focal lesion is noted.

PANCREAS

The pancreas is normal in size and echotexture. No focal lesion is seen. Pancreatic duct is not dilated.

KIDNEYS

Both the kidneys are normal in size, shape, position and echotexture. Cortico-medullary differentiation is maintained. No evidence of calculi or calyceal dilatation on either side. Ureters are not dilated.

Right kidney measures – 97 mm

Left kidney measures – 103 mm

URINARY BLADDER

The urinary bladder is normal in capacity and contour. The wall is not thickened. No intraluminal calculus or mass is seen.

UTERUS

The uterus is post menopausal.


ADNEXAE

No solid or cystic adnexal mass lesion is seen.

No ascites or lymphadenopathy is seen.

Impression:

- **Focal hepatic fatty infiltration**
- **Rest of organs imaged are within normal limits.**



Date: 25-Mar-2023 9:54:44

DEPARTMENT OF RADIOLOGY & IMAGING
Division of Colour Doppler & Ultrasonography

Patient ID:	AHLG20000028318	Patient Name:	HOMA KANTI PANTI
Age:	52 Years	Sex:	F
Accession Number:	2532023101410374	Modality:	DX
Study Date:	25-Mar-2023	Study:	Chest PA
Referring Physician:	Dr.PRABIN KUMAR SAIKIA		

CHEST PA VIEW

- No active parenchymal lesion is seen in the lung fields.
- Hilar shadows are normal.
- Cardiac size is normal.
- Hemidiaphragms are normal. CP angles are normal.
- Bony thorax is intact.

Sarmah

Date: 25-Mar-2023 11:59:37

S Hazarika, MD R. Baruah, DMRD P. Hatimota, MD R. Sarmah, MD A. Agarwal, MD S Boruah, MD M. Gohain, MD, S. Choudhury, MD
Discrepancy or transcription error if detected should be sent for correction