

LETTER OF APPROVAL / RECOMMENDATION

To,

The Coordinator,
Mediwheel (Arcofemi Healthcare Limited)
Helpline number: 011- 41195959

Dear Sir / Madam,

Sub: Annual Health Checkup for the employees of Bank of Baroda

This is to inform you that the following employee wishes to avail the facility of Cashless Annual Health Checkup provided by you in terms of our agreement.

PARTICULARS	EMPLOYEE DETAILS
NAME	MS. PANDAVADRA ROBINCE GIRISHBHAI
EC NO.	180925
DESIGNATION	V-CIP CELL
PLACE OF WORK	GANDHINAGAR,GIFT CITY,NATIONAL
BIRTHDATE	13-02-1993
PROPOSED DATE OF HEALTH CHECKUP	25-12-2021
BOOKING REFERENCE NO.	21D180925100007968E

This letter of approval / recommendation is valid if submitted along with copy of the Bank of Baroda employee id card. This approval is valid from **13-12-2021** till **31-03-2022** The list of medical tests to be conducted is provided in the annexure to this letter. Please note that the said health checkup is a **cashless facility** as per our tie up arrangement. We request you to attend to the health checkup requirement of our employee and accord your top priority and best resources in this regard. The EC Number and the booking reference number as given in the above table shall be mentioned in the invoice, invariably.

We solicit your co-operation in this regard.

Yours faithfully,

Sd/-

Chief General Manager
HRM Department
Bank of Baroda

(Note: This is a computer generated letter. No Signature required. For any clarification, please contact Mediwheel (Arcofemi Healthcare Limited))

बैंक ऑफ़ इंडिया
 Bank of India


ए.सी. नं. 180925
 E.C. No. 180925

नाम | Name : रोबिन्स पांडवरा / Robince Pandaradra
 पदनाम | Designation : Officer JMG-I
 धारक के हस्ताक्षर | Signature of Holder

जारी करने की तारीख
 Date of Issue

जारीकर्ता | प्राधिकारी
 Issuing Authority

22/07/2021

Dr. Jinen M. Shah
 DNB (Medicine) FACS (USA)
 Reg. No. Q-20693

Patient's name : ROBINCE PANDAVADRA
Referred by : Self
Date : 25/12/2021
Patient's Id : RP549

Age/Sex : 28 Years/Female
Reg. No : 6244
Mobile : 9033805792
Ref ID. :

Fitness Certificate

GENERAL EXAMINATION

Height (cms) : 160

Weight (kgs) : 100.1

Blood Pressure : 120/80 mmHg

Pulse : 89/Min

No Clubbing/Cynosis/Pallor/Pedel Oedem

Systemic Examination:

Cardio vascular System - S1,S2 Normal, No Murmur

Respiratory system - AEBE

Central Nervous System - No FND

Abdomen - Soft, Non Tender, No Organomegaly

----- End of Report -----

Dr Jinen M Shah
DNB (Medicine)FCCS (USA)

This is an electronically authenticated report.
Note: (LL-Very Low, L-Low, HH-Very High)

Approved On : 25/12/2021 14:17:00
Generated On : 25/12/2021 14:22



Patient's name : ROBINCE PANDAVADRA	Age/Sex : 28 Years/Female
Referred by : Self	Reg. No : 6244
Date : 25/12/2021	Mobile : 9033805792
Patient's Id : RP549	Ref ID. :

HEMOGRAM REPORT

Performed on 5-Part Fully Auto Hematology Analyzer SIEMENS ADVIA 2120i)

Test	Result	Unit	Biological Reference Interval
Sample Type:	EDTA		
Haemoglobin:	13.1	gm/dL	12.5 - 16.0
Total WBC Count:	9100	/microlitre	4000 - 10500
Platelets Count:	454000	/microlitre	1,50,000 - 4,50,000
Differential Count:			
Neutrophils:	70	%	40-80
Lymphocytes:	27	%	20-40
Eosinophils:	02	%	Upto 6
Monocytes:	01	%	2-10
Basophils:	00	%	<1-2
RBC indices:			
RBC Count:	4.76	*10 ⁶ /microL	3.8 - 4.8
HCT:	40.8	%	36 - 46
MCV:	85.7	fL	83 - 101
MCH:	27.5	pg	27-32
MCHC:	32.1	%	31.5-34.5
Erythrocytes Sedimentation Rate(ESR): (By AUTO ESR-10, USA)			
ESR 1st Hr:	06	mm	2 - 20 mm in 1Hr.
Thick Smear Preparation:			
Haemoparasite:	Malarial parasites are not seen.		
Peripheral Smear Examination:			
RBCs:	Normocytic & Normochromic.		
Platelet:	Platelet adequate & normal on smear.		

J.P. Panchal

Dr. Jaimin Panchal

MBBS,MD(Pathology)

----- End of Report -----

This is an electronically authenticated report.
Note:((LL-Very Low, L-Low, HH-Very High)

Approved On : 25/12/2021 15:26:00
Generated On : 27/12/2021 15:00



'B' Block, Mondeal Business Park, Near Gurudwara, Bodakdev, S.G. Highway, Ahmedabad-380054, Gujarat.

Patient's name : ROBINCE PANDAVADRA Age/Sex : 28 Years/Female
Referred by : Self Reg. No : 6244
Date : 25/12/2021 Mobile : 9033805792
Patient's Id : RP549 Ref ID. :

GLYCOSYLATED HAEMOGLOBIN (HbA1C) ESTIMATION

Test	Result	Unit	Biological Reference Interval
Sample Type: EDTA			
Glycosylated Haemoglobin (HbA1C)	5.80	%	Pre-Diabetic (Adult): 5.7 - 6.4 Diabetic (Adult): >6.5 Therapeutic goal for glycemc control: <7.0
Mean Blood Glucose Level (An average of 2 -3 Months)	119.76		

Method : HPLC on D-10, Bio-Rad,USA

INTERPRETATION:

- * Blood sample can be drawn at any time. Fasting is not required.
- * Reflects average blood sugar levels for the 2 to 3 months period before the test.
- * Provides information for evaluating diabetic treatment modalities and tracks control of blood glucose of particular value in diabetic children, diabetics in whom the renal threshold for glucose is abnormal, unstable insulin dependent diabetics where blood sugars vary markedly from day to day.
- * High value in poorly controlled DM and moves towards normal in patients with optimal control.

Dr. Jaimin Panchal

MBBS,MD(Pathology)

----- End of Report -----

This is an electronically authenticated report.
Note:(LL-Very Low, L-Low, HH-Very High)

Approved On : 25/12/2021 15:26:00
Generated On : 27/12/2021 15:00



Patient's name : ROBINCE PANDAVADRA Age/Sex : 28 Years/Female
Referred by : Self Reg. No : 6244
Date : 25/12/2021 Mobile : 9033805792
Patient's Id : RP549 Ref ID. :

BLOOD GROUP

Sample Type: EDTA
ABO Group : "O"
Rh Type : Positive

BLOOD GLUCOSE LEVEL

Test	Result	Unit	Biological Reference Interval
Sample Type:	Flouride		
Fasting Blood Glucose (Hexokinase)	93.3	mg/dl	70-110
Collection Time:			
Collection Time:			
Post Prandial Blood Glucose (2 Hrs) (Hexokinase)	96.8	mg/dl	80-140

Tests Performed on Fully Auto DRY Chemistry Analyzer VITROS-250



Dr. Jaimin Panchal

MBBS, MD(Pathology)

-----End of Report-----

This is an electronically authenticated report.
Note:((LL-Very Low, L-Low, HH-Very High))

Approved On : 25/12/2021 15:40:00
Generated On : 27/12/2021 15:00



Patient's name : ROBINCE PANDAVADRA Age/Sex : 28 Years/Female
Referred by : Self Reg. No : 6244
Date : 25/12/2021 Mobile : 9033805792
Patient's Id : RP549 Ref ID. :

LIPID PROFILE

(Performed on Semi Auto Chemistry Analyzer BeneSphera)

Test	Result	Unit	Biological Reference Interval
Sample Type: Fasting Serum			
S.Cholesterol (Oxidase Peroxidase)	197	mg/dL	< 200 Desirable 200-239 Boderline High > 240 High
S.HDLC (Direct) (Phosphotungsstic Acid)	43.3	mg/dL	< 40 Low > 60 High
S.Triglyceride (GPO-POD)	137.7	mg/dL	< 150 mg/dl Normal 150-199 Boderline High 200-499 High > 500 Very High
S.VLDL (Calculated)	27.54	mg/dL	10-40 Normal
S.LDLC (Calculated)	126.16	mg/dL	< 100 Optimal 100-129 Near to above optimal 130-159 Boderline high 160-189 High >190 Very High
S.Cholesterol / HDLC Ratio (Calculated)	4.55		< 4 Normal 4-6 Borderline 6-8 Risklevel > 8 High Risk
S.LDLC / HDLC Ratio (Calculated)	2.91		< 3 Normal 3-4 Borderline 4-6 Risk Level > 6 High Risk
Cholesterol / HDLC Ratio (Calculated)	4.55		< 3.5 Normal
Triglyceride / HDLC Ratio (Calculated)	3.18		< 2 Normal > 4 Risk Level > 6 High Risk
Non HDLC (Calculated)	153.7		< 130 Normal 130 - 159 Near Normal 160 - 189 Borderline 190 - 219 Risklevel > 220 High Risk

Dr. Jaimin Panchal

Dr. Jaimin Panchal

MBBS,MD(Pathology)

End of Report

This is an electronically authenticated report.
Note:((LL-Very Low, L-Low, HH-Very High)

Approved On : 25/12/2021 15:26:00
Generated On : 27/12/2021 14:58



'B' Block, Mondeal Business Park, Near Gurudwara, Bodakdev, S.G. Highway, Ahmedabad-380054, Gujarat.

Patient's name : ROBINCE PANDAVADRA Age/Sex : 28 Years/Female
Referred by : Self Reg. No : 6244
Date : 25/12/2021 Mobile : 9033805792
Patient's Id : RP549 Ref ID. :

LIVER FUNCTION TEST

(Performed on Fully Auto DRY Chemistry Analyzer VITROS-250)

Test	Result	Unit	Biological Reference Interval
Sample Type: Serum			
S.Bilirubin			
Total Bilirubin (Azobilirubin)	0.36	mg/dl	0 - 1.2
Conjugated Bilirubin (Dual Wavelength spectrophotometric)	0.10	mg/dl	0 - 0.4
Unconjugated Bilirubin (Dual Wavelength spectrophotometric)	0.26	mg/dl	0.0 - 1.1
S.G.P.T. (ALT) (Kinetic with Pyridoxal 5-Phosphate)	39.6	IU/L	0 - 49
S.G.O.T. (AST) (Kinetic with Pyridoxal 5-Phosphate)	23.3	IU/L	Up to 46
S.ALP (Alkaline Phosphatase) (4-Nitrophenyl phosphate)	251.7	U/L	64 - 306
S.Protein			
Total Protein (Biuret)	7.60	gm/dl	6.3 - 8.2
Albumin (BCG)	4.76	gm/dl	3.5 - 5.2
Globulin (Calculated)	2.84	gm/dl	1.9 - 3.5
Albumin Globulin Ratio	1.68		
S.GammaGT (L-Gamma Glutamyl-4-Nitroanalide)	89.7	IU/L	12-43

SERUM LDH LEVEL

Test	Result	Unit	Biological Reference Interval
Sample Type: Serum			
LDH Activity (Lactate Dehydrogenase): Pyruvate to lactate Kinetic Method	167.78	U/L	120 - 246

#Tests Performed on Fully Auto DRY Chemistry Analyzer VITROS-250

J.Panchal

Dr. Jaimin Panchal

MBBS,MD(Pathology)

----- End of Report -----

This is an electronically authenticated report.
 Note:(LL-Very Low, L-Low, HH-Very High)

Approved On : 25/12/2021 15:26:00
 Generated On : 27/12/2021 15:00



'B' Block, Mondeal Business Park, Near Gurudwara, Bodakdev, S.G. Highway, Ahmedabad-380054, Gujarat.

Patient's name : ROBINCE PANDAVADRA
Referred by : Self
Date : 25/12/2021
Patient's Id : RP549

Age/Sex : 28 Years/Female
Reg. No : 6244
Mobile : 9033805792
Ref ID. :

THYROID FUNCTION TEST
(by CLIA on SIEMENS ADVIA Centaur XP)

Test	Result	Unit	Biological Reference Interval
Sample Type: Serum			
S.T3 (Total Triiodothyronine by CLIA)	1.37	ng/mL	1 - 23 Months: 1.17 - 2.39 2 - 12 Years: 1.05 - 2.07 13 - 20 Years: 0.86 - 1.92 Adult: 0.6 - 1.81
S.T4 (Total Thyroxine by CLIA)	7.50	mcg/dL	3.2 - 12.6
S.TSH (Thyroid Stimulating Hormone by CLIA)	2.108	microU/mL	0 - 12 Yrs: 0.77 - 5.64 12-19 Yrs: 0.75-3.69 19-100 Yrs: 0.35 -5.50

Dr. Jaimin Panchal

MBBS,MD(Pathology)

----- End of Report -----

This is an electronically authenticated report.
Note:((LL-Very Low, L-Low, HH-Very High)

Approved On : 25/12/2021 15:26:00

Generated On : 27/12/2021 15:00



Patient's name : ROBINCE PANDAVADRA
Referred by : Self
Date : 25/12/2021
Patient's Id : RP549

Age/Sex : 28 Years/Female
Reg. No : 6244
Mobile : 9033805792
Ref ID. :

RENAL FUNCTION TEST

(Performed on Fully Auto DRY Chemistry Analyzer VITROS-250)

Test	Result	Unit	Biological Reference Interval
Sample Type: Serum			
S.Urea (Urease with indicator dye)	25.3	mg/dl	Male: 19.6-43.6 Female: 15.2-37.0
S.Creatinine (Enzymatic)	0.67	mg/dL	0.55 - 1.30
S.Uric Acid (Uricase)	5.40	mg/dL	Male: 3.5-8.5 Female: 2.5-6.2

Dr. Jaimin Panchal

MBBS, MD(Pathology)

----- End of Report -----

This is an electronically authenticated report.

Note:((LL-Very Low, L-Low, HH-Very High)

Approved On : 25/12/2021 15:26:00

Generated On : 27/12/2021 15:01



'B' Block, Mondeal Business Park, Near Gurudwara, Bodakdev, S.G. Highway, Ahmedabad-380054, Gujarat.

Patient's name : **ROBINCE PANDAVADRA**
Referred by : **Self**
Date : **25/12/2021**
Patient's Id : **RP549**

Age/Sex : **28 Years/Female**
Reg. No : **6244**
Mobile : **9033805792**
Ref ID. :

URINE ROUTINE ANALYSIS

Sample Type: **Fresh Urine**

Physical Examination

(Naked Eye Observation)

	Result	Biological Ref. Value
Amount	20 ml	>10 ml
Colour	Pale Yellow	Pale Yellow
Appearance	Clear	Clear

Chemical Examination

pH (Dip stick)	5.5	4.5-8.0
Specific Gravity (Bromothymol Blue)	1.010	1.002-1.030
Albumin (Tetrabromophenol)	Absent	Absent
Glucose (Specific Glucose Oxidase/Peroxidase)	Absent	Absent
Bilirubin (Azo-coupling reaction)	Absent	Absent
Acetone (Sodium Nitroprusside Reaction)	Absent	Absent
Urobilinogen (Modified Ehrlich Reaction)	Absent	Absent
Nitrites (Diazotization Reaction)	Absent	Absent

Microscopic Examination

(After centrifugation at 1500 RPM for 10min./hpf)

Pus Cells(WBCs)	2-3	Absent
Red Blood Cells(RBCs)	Occasional	Absent
Epithelial cells	Absent	
T.Vaginals	Absent	Absent
Spermatozoa	Absent	Absent
Casts	Absent	Absent
Crystals	Absent	Absent
Amorphous Material	Absent	Absent

J. Panchal

Dr. Jaimin Panchal

MBBS,MD(Pathology)

----- End of Report -----

This is an electronically authenticated report.
Note:((LL-Very Low, L-Low, HH-Very High)

Approved On : 25/12/2021 15:26:00
Generated On : 27/12/2021 15:00



Patient's name	: ROBINCE PANDAVADRA	Age/Sex	: 28 Years/Female
Referred by	: Self	Reg. No	: 6244
Date	: 25/12/2021	Mobile	: 9033805792
Patient's Id	: RP549	Ref ID.	:

Electrocardiogram

Findings

Normal Sinus Rhythm.

Within Normal Limit.

----- End of Report -----

This is an electronically authenticated report.
Note:((LL-Very Low, L-Low, HH-Very High)


Dr Jinen M Shah
DMB (Medicine) FCCS (USA)

Approved On : 25/12/2021 14:17:00
Generated On : 25/12/2021 14:22



Name: **Robince Pandavdra**
Patient ID: **15**

25.12.2021 12:46:35
Standard 12-lead

Age: 028Y
Gender: Female
Height: 160 cm
Weight: 100.1 kg
Date of birth: [redacted]
Occupation: Unknown

Visit ID: [redacted]
Room: [redacted]
Medication: [redacted]
Order ID: [redacted]
Ord. prov: [redacted]
Ord. prot: [redacted]

HR: 89 bpm
RR: [redacted]
P: 671 ms
PR: 90 ms
P axis: 19°
QRS axis: 15°
QT: 346 ms
QTc: 422 ms
T axis: 15°
QTcB: [redacted]

Unconfirmed report

Indication:
Remark:



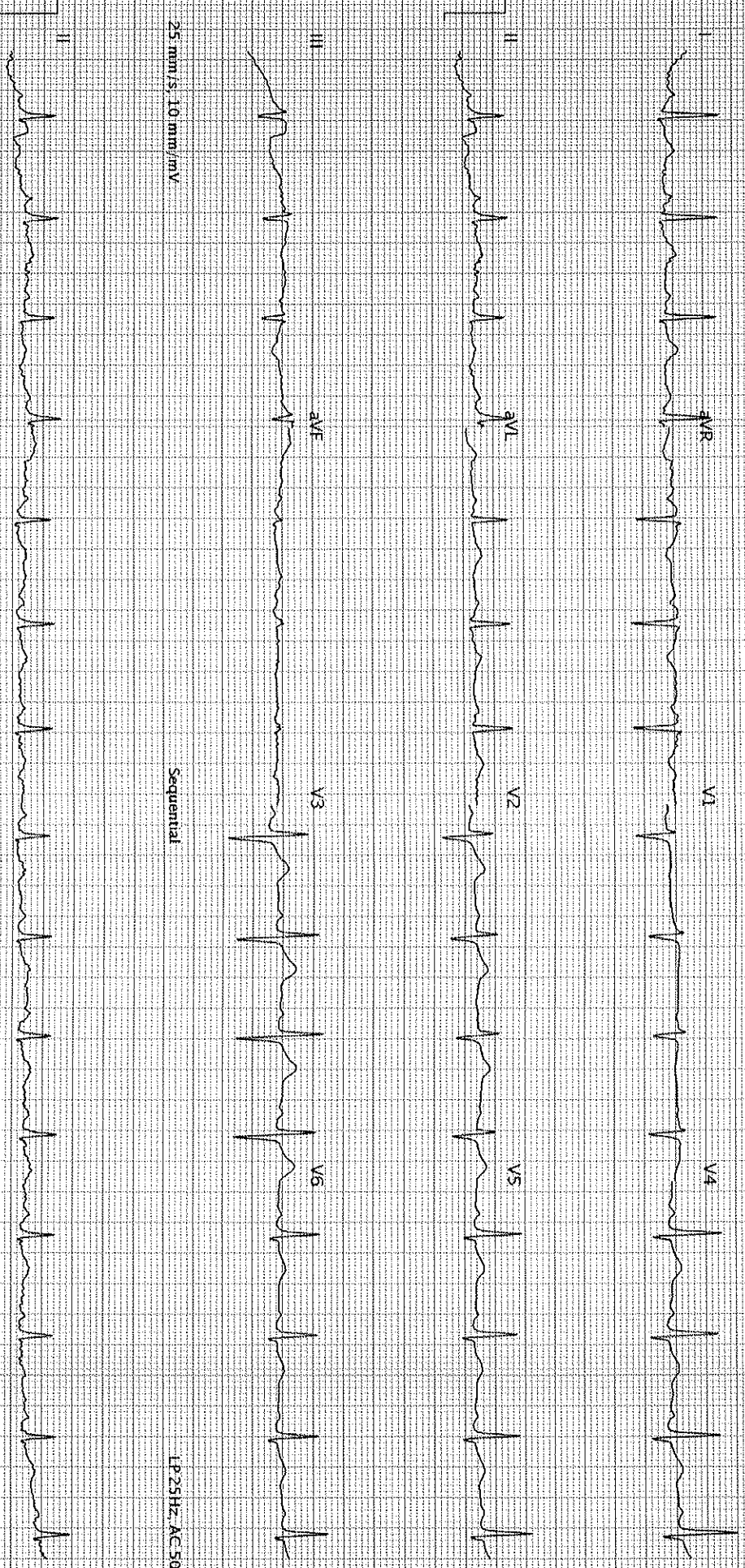

25 mm/s, 10 mm/mV

Sequential

LP 25Hz, AC 50Hz

25 mm/s, 10 mm/mV

LP 25Hz, AC 50Hz

Patient's name : ROBINCE PANDAVADRA
Referred by : Self
Date : 25/12/2021
Patient's Id : RP549

Age/Sex : 28 Years/Female
Reg. No : 6244
Mobile : 9033805792
Ref ID. :

2D Echo Colour Doppler

OBSERVATION:

2 D Echo and color flow studies were done in long and short axis, apical and Sub costal views.

1. Normal LV size. No RWMA at rest.
2. Normal RV and RA. No Concentric LVH.
3. All Four valves are structurally normal.
4. Good LV systolic function. LVEF = 60%.
5. Normal LV Compliance.
6. Trivial TR. Mild MR. No AR.
7. No PAH. RVSP = 28 mmHG.
8. Intact IAS and IVS.
9. No Clot, No Vegetation.
10. No pericardial effusion.

CONCLUSION

1. Normal LV size with Good LV systolic function.
2. No Concentric LVH . Normal LV Compliance
3. Trivial TR with No PAH. Mild MR. No AR
4. No RWMA at rest.

This echo doesn't rule out any kind of congenital cardiac anomalies.

End of Report

This is an electronically authenticated report.
Note:((LL-Very Low, L-Low, HH-Very High)

Approved On : 25/12/2021 14:17:00
Generated On : 25/12/2021 14:22




Dr Jinen M Shah
DNB (Medicine) FCCS (USA)

Patient's name : ROBINCE PANDAVADRA
Referred by : Self
Date : 25/12/2021
Patient's Id : RP549

Age/Sex : 28 Years/Female
Reg. No : 6244
Mobile : 9033805792
Ref ID. :

X RAY CHEST PA

Both lung fields appear clear.

No evidence of any active infiltrations or consolidation.

Cardiac size appears within normal limits.

Both costo-phrenic angles appear free of fluid.

Both domes of diaphragm appear normal.

COMMENT: No significant abnormality is detected.

----- End of Report -----

Atul Patel

Dr. Atul Patel

MD Radio-Dignosis

This is an electronically authenticated report.

Note:((LL-Very Low, L-Low, HH-Very High)

Approved On : 25/12/2021 3:25:00 PM

Generated On : 25/12/2021 15:25



Patient's name : ROBINCE PANDAVADRA	Age/Sex : 28 Years/Female
Referred by : Self	Reg. No : 6244
Date : 25/12/2021	Mobile : 9033805792
Patient's Id : RP549	Ref ID. :

USG ABDOMEN

Liver appears normal in size , show homogenous increased parenchymal echo. No evidence of focal solid or cystic lesion seen. No evidence of dilatation of intra-hepatic biliary or portal radicals. PV is normal in caliber.

Gall bladder is normally distended. No evidence of calculus or mass seen. Gall bladder wall thickness appears normal.

Pancreas Visualized portion appears normal in size and echopattern. No evidence of focal lesions.

Spleen appears normal in size & echopattern. No evidence of focal lesions.

Both kidney are normal in size, shape and position. C.M. differentiation on both sides is maintained. No evidence of hydronephrosis, calculus or solid mass seen.

Urinary bladder contour is normal, no calculus or wall thickening seen.

Uterus appears normal. No adnexal mass is seen.

No evidence of free fluid in peritoneal cavity.
No evidence of para-aortic lymph adenopathy.
No evidence of dilated small bowel loops,

COMMENTS :

Fatty changes in liver.

----- End of Report -----

This is an electronically authenticated report.
Note:((LL-Very Low, L-Low, HH-Very High)

Approved On : 25/12/2021 3:25:00 PM
Generated On : 25/12/2021 15:25

Atul Patel
Dr. Atul Patel
MD Radio-Dignosis



Patient's name : ROBINCE PANDAVADRA
Referred by : Self
Date : 25/12/2021
Patient's Id : RP549

Age/Sex : 28 Years/Female
Reg. No : 6244
Mobile : 9033805792
Ref ID. :

Eye Check - Up

RIGHT EYE

SP: -3.50
CY: -0.75
AX: 08

LEFT EYE

SP: -1.50
CY: -1.00
AX: 171

	Without Glasses	With Glasses
Right Eye	6/60	6/5
Left Eye	6/18	6/5

Near Vision: Right Eye -N/6, Left Eye - N/6

Fundus Examination: Within Normal Limits.

Colour Vision: Normal

Comments: Normal

Dr.Kejal Patel
MB,DO(Ophth)

Approved On : 25/12/2021 14:18:00
Generated On : 25/12/2021 14:22

CLIENT NAME: - ROBINCE PANDAVADRA.

AGE:- 28Y/ F

DATE:- 28/12/2021

AUDIOGRAM



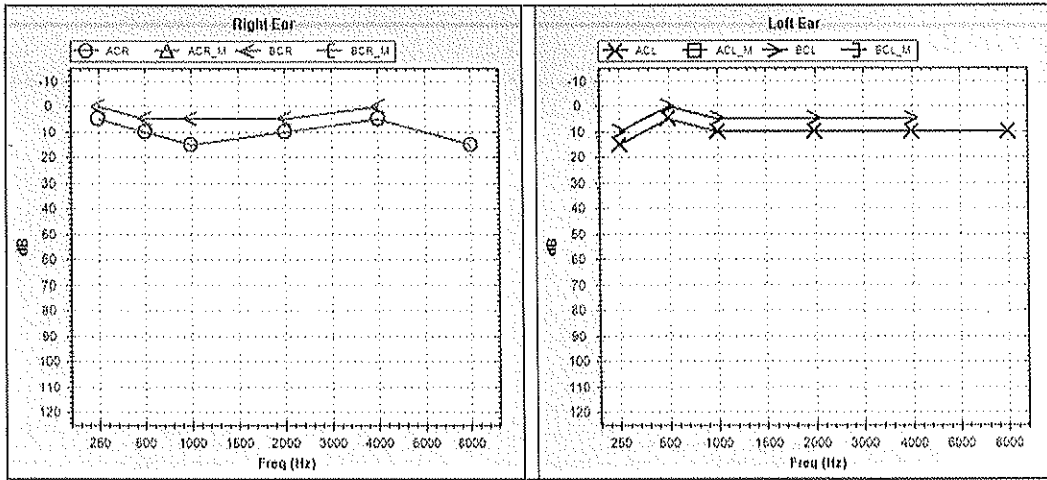

EAR	MODE	Air Conduction		Bone Conduction		Colour Code	Threshold In dB	RIGHT	LEFT
		Masked	UnMasked	Masked	UnMasked				
LEFT		<input type="checkbox"/>	×	<input type="checkbox"/>	>	Blue	AIR CONDUCTION	10.5	10.5
RIGHT		△	○	<input type="checkbox"/>	<	Red	BONE CONDUCTION		
NO RESPONSE : Add ↓ below the respective symbols							SPEECH		

Comments:-

Bilateral Hearing Sensitivity Within Normal Limits.

