



भारत सरकार
GOVERNMENT OF INDIA



विवेक जैन
Vivek Jain

जन्म वर्ष / Year of Birth: 1987
लिंग / Male

Vivek Jain



9783 1815 1954

आधार — आम आदमी का अधिकार



Age / Gender: 34/Male
Patient ID: CDCA0133352122
Patient Name: Mr.VIVEK JAISWAL

Date and Time: 24th Jul 21 2:25 PM



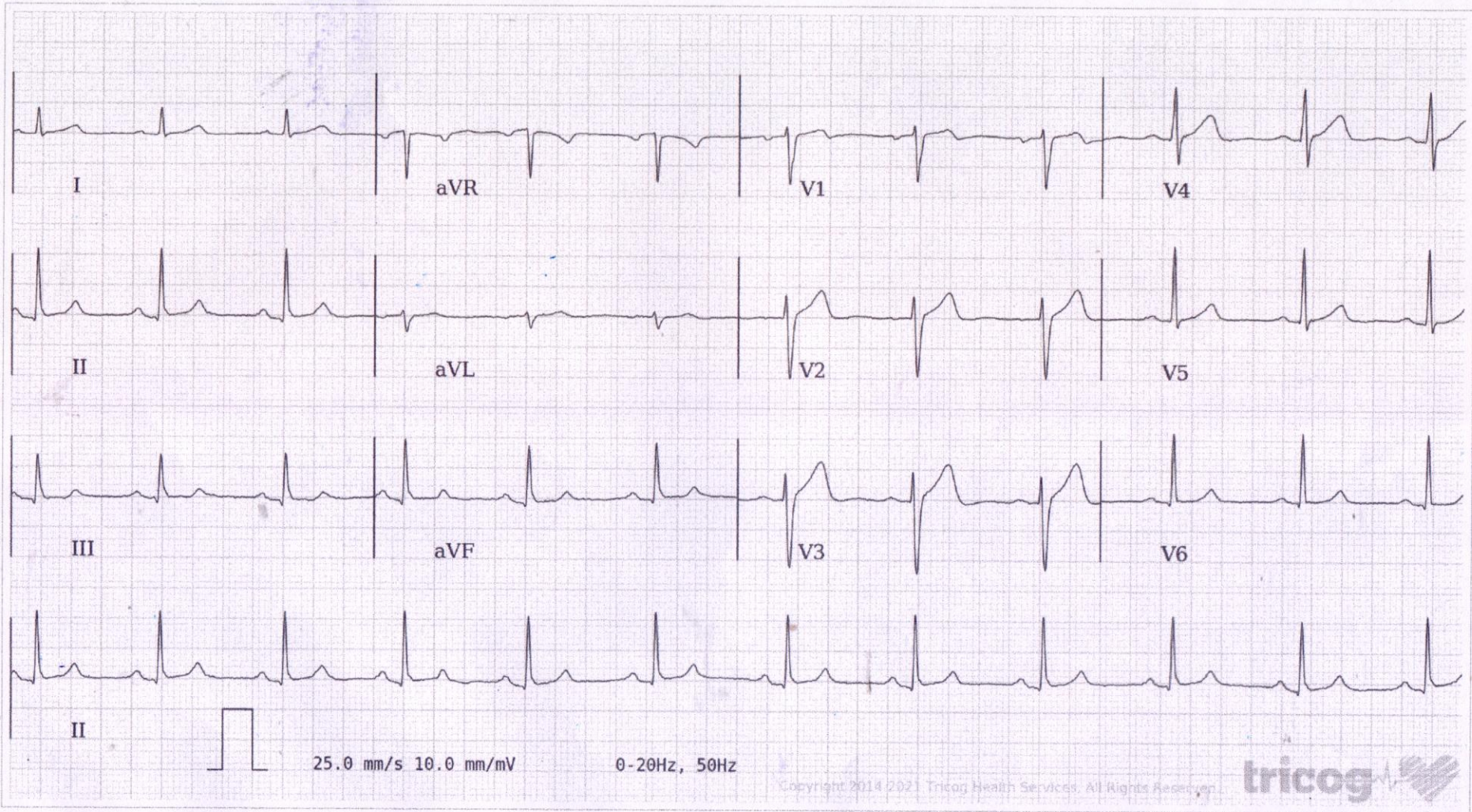

AR: 72 bpm VR: 72 bpm QRSD: 88 ms QT: 358 ms QTc: 392 ms PRI: 166 ms P-R-T: 74° 70° 55°

ECG Within Normal Limits: Sinus Rhythm, Normal Axis. Please correlate clinically.

AUTHORIZED BY

Dr. Charit
MD, DM: Cardiology

63382

REPORTED BY

Dr. Bharati R

72470