080-41103111

DENTAL SCRIPT



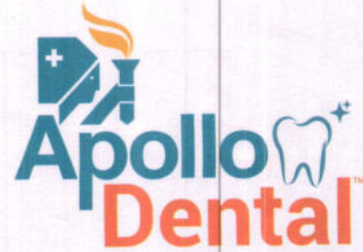

Date: 8/10/22

Patient ID: AHB-0001103710

MHC

Patient Name: Mr. Rahul Gupta

Age: 33

Sex: Male Female

Main Complaint: AHC

Medical History: NRH

Drug Allergy: Not known

Medication currently taken by the Guest :

Initial Screenign Findings :

Dental Caries : DDC 87/78

Missing Teeth :

Impacted Teeth :

Attrition / Abrasion :

Bleeding :

Pockets / Recession :

Calculus / Stains : +/+++

Mobility :

Restored Teeth :

Non - restorable Teeth for extraction /
Root Stumps :

Malocclusion :

Others :

Advice:- Oral prophylaxis
x^n 87/78

Doctor

Name & Signature: Dr. Nidhi Chandra

[Signature]
8/10/22

Dr. Shalini Shetty
MBBS, MS (Oph), FRCS (UK)
Sr. Consultant - Ophthalmology

Place Label Here
Mr. Rahul
1103710 33y/m
If label not available, write Pt. Name, UHID No.,
Age, Sex, Date, Name of Treating Physician



Allergies :	Fall Risk Assessment		Wt: _____	Ht: _____	T: _____	P: _____	BP: _____
	H/o fall (within 1 year)	Yes No	Pain _____ /10 <input type="checkbox"/> Psychological & Social Assessment done				
Mobility Aid	Yes No						
Gait	Dep. indep						

Routine Eye Test 12/6 6/6
without-glass
N6 N6

Medicine Reconciliation Done & Frequency Advice & Plan
Ocular movement fine (BE)

17/17 colour vision 17/17

Clinical Normal
Kindly get this document scanned at the counter for the record purpose

Signature and Date



DEPT. OF APOLLO HEALTH CHECK

CASE RECORD

AHB.0001103710
 MR. RAHUL GUPTA
 Age: 33 Year(s) Year: 4 / Male
 8 Oct 2022 10:04:38 AM
 A

Age : Sex : M/F
 UHID :

Physical Examination

General : Build Height 165.cm Weight 75 kg BMI :
 Anaemia Icterus Cyanosis Clubbing
 Oedema Glands

HEAD & NECK :

ENT :

CVS : Heart Rate & Rhythm 97. bpm
 B.P. : Supine 110/86 Sitting Standing 98 SpO2%

Chest shape mm Ltg
 Heart Sounds Increasing Echo Report
 Murmurs Normal LV Systolic function
 No RWMA
 Thrills LVEF = 60%
 RVSP = 17 + 10 mmHg

RS : Rate & Type
 Breath Sounds

YOUR CLINICAL TEST RESULTS

Mr. RAHUL GUPTA

MALE / 33 Yrs / AHB.0001103710 / AHBHC109796

2022 MEDIWHEEL FULL BODY HEALTH CHECK UP MALE BELOW 40 YEARS

Date : 08/10/2022

HEMOGRAM

Test Name	Result	Unit	Level	Range
Hemoglobin :Oxyhemoglobin method(Photometric measurement)	14.8	g/dL	●	13-17
RBC Count (Impedance)	4.97	x(10) ¹² /l	●	4.5 - 5.5
Packed cell volume (Calculated)	44	%	●	40 - 50
MCV (Derived from RBC histogram)	89	fl	●	83 - 101
MCH (Calculated)	30	pg	●	27 - 32
MCHC (Calculated)	34	g/dl	●	31.5 - 34.5
RDW (Calculated)	14	%	●	11.60-14.00
Platelet Count (Impedance)	294	x(10) ⁹ /l	●	150 - 450
WBC Count (Impedance)	7.0	x(10) ⁹ /l	●	4 - 11
Neutrophils	47	%	●	40 - 80
Lymphocytes	40	%	●	8.6 -23.8
Monocytes	7	%	●	2 - 10
Monocytes	7	%	●	2 - 10
Eosinophils	6	%	●	1 - 6
Basophils	0	%	●	0 - 2
ERYTHROCYTE SEDIMENTATION RATE (ESR) (Teflon Capillary Photometry)	45 *	mm/1st hr	●	Adult Male- 0 - 10

URINE ROUTINE (CUE)

● Within Normal Range ● Boderline High/Low ● Outside Range

YOUR CLINICAL TEST RESULTS

Mr. RAHUL GUPTA

MALE / 33 Yrs / AHB.0001103710 / AHBHC109796

2022 MEDIWHEEL FULL BODY HEALTH CHECK UP MALE BELOW 40 YEARS

Date : 08/10/2022

Test Name	Result	Unit	Level	Range
Color :	Yellow			Yellow
Volume :	30	ml		
Appearance	Clear			Clear
pH	6.5			
Specific Gravity	1.015 *		●	1.016 - 1.022
Protein :	NEGATIVE			NEGATIVE
Glucose:	NEGATIVE			NEGATIVE
Ketone	NEGATIVE			NEGATIVE
Bile Salts :	NEGATIVE			NEGATIVE
Bile Pigments:	NEGATIVE			NEGATIVE
Urobilinogen	0.2	E.U./dL	●	0.2 - 1.0
Blood :	NEGATIVE			NEGATIVE
Nitrate:	NEGATIVE			NEGATIVE
Leucocyte Esterases	NEGATIVE			NEGATIVE
RBC	Nil	Cells/hpf		0 - 2
Pus Cells	1-2 /h.p.f	/HPF		0 - 5
Epithelial Cells	Occasional			Occasional - Few

BLOOD GROUPING AND TYPING (ABO and Rh)

Test Name	Result	Unit	Level	Range
Blood Group:	B			
<p>● Within Normal Range ● Borderline High/Low ● Outside Range</p>				

YOUR CLINICAL TEST RESULTS

Mr. RAHUL GUPTA

MALE / 33 Yrs / AHB.0001103710 / AHBHC109796

2022 MEDIWHEEL FULL BODY HEALTH CHECK UP MALE BELOW 40 YEARS

Date : 08/10/2022

Rh (D) Type: POSITIVE
Method: COLUMN AGGLUTINATION

LIVER FUNCTION TEST (PACKAGE)

Test Name	Result	Unit	Level	Range
ALT(SGPT) - SERUM	73 *	U/L	●	<= 50

Test Name	Result	Unit	Level	Range
GLOBULIN - SERUM - CALCULATED	3.6	g/dL	●	Adult 2.0 - 4.0
ALBUMIN:GLOBULIN (RATIO) - CALCULATED	1.2		●	0.8 - 2.0
ALBUMIN - SERUM	4.5	g/dL	●	Adult- 3.5-5.2

Test Name	Result	Unit	Level	Range
ALKALINE PHOSPHATASE - SERUM	105	U/L	●	Adult: 30 - 120

Test Name	Result	Unit	Level	Range
AST (SGOT) - SERUM	49	U/L	●	<= 50

Test Name	Result	Unit	Level	Range
BILIRUBIN, TOTAL - SERUM	0.38	mg/dL	●	0.30-1.20

● Within Normal Range ● Boderline High/Low ● Outside Range

YOUR CLINICAL TEST RESULTS

Mr. RAHUL GUPTA

MALE / 33 Yrs / AHB.0001103710 / AHBHC109796

2022 MEDIWHEEL FULL BODY HEALTH CHECK UP MALE BELOW 40 YEARS

Date : 08/10/2022

NEPHROLOGY RENAL PROFILE (RANDOM)

Test Name	Result	Unit	Level	Range
CHLORIDE - SERUM	104	mmol/L	●	98 - 107

LIPID PROFILE TEST (PACKAGE)

Test Name	Result	Unit	Level	Range
Total Cholesterol	199	mg/dL	●	"Desirable : <200 Borderline : 200 - 239 High Risk : >239"

NEPHROLOGY RENAL PROFILE (RANDOM)

Test Name	Result	Unit	Level	Range
CREATININE - SERUM	0.93	mg/dL	●	Male : 0.9 -1.3

LIVER FUNCTION TEST (PACKAGE)

Test Name	Result	Unit	Level	Range
GGTP: GAMMA GLUTAMYL TRANSPEPTIDASE - SERUM	89 *	U/L	●	<= 55

GLUCOSE - SERUM / PLASMA (POST PRANDIAL)

Test Name	Result	Unit	Level	Range
Glucose - Plasma (POST PRANDIAL)	128	mg/dL	●	"Non-Diabetic : <=140 Impaired : 140-199 Diabetic : >=200"

GLYCOSYLATED HEMOGLOBIN (HBA1C) - WHOLE BLOOD

● Within Normal Range ● Boderline High/Low ● Outside Range

YOUR CLINICAL TEST RESULTS

Mr. RAHUL GUPTA

MALE / 33 Yrs / AHB.0001103710 / AHBHC109796

2022 MEDIWHEEL FULL BODY HEALTH CHECK UP MALE BELOW 40 YEARS

Date : 08/10/2022

Test Name	Result	Unit	Level	Range
Glycosylated Hemoglobin (HbA1c)	6.4	%	●	"NON-DIABETICS<=5.6PRE-DIABETIC: 5.7-6.4DIABETIC>=6.5"

LIPID PROFILE TEST (PACKAGE)

Test Name	Result	Unit	Level	Range
HDL CHOLESTEROL - SERUM	34 *	mg/dL	●	"Low : <40High: >59"

Test Name	Result	Unit	Level	Range
LDL Cholesterol (Direct LDL)	142 *	mg/dL	●	"Optimal : <100Near/Above Optimal: 100 - 129Borderline High: 130 - 159High: 160 - 189Very High: > 189"

NEPHROLOGY RENAL PROFILE (RANDOM)

Test Name	Result	Unit	Level	Range
POTASSIUM - SERUM	4.6	mmol/L	●	3.5-5.1

LIVER FUNCTION TEST (PACKAGE)

Test Name	Result	Unit	Level	Range
PROTEIN TOTAL - SERUM	8.1	g/dL	●	ADULT: 6.0 - 8.5

NEPHROLOGY RENAL PROFILE (RANDOM)

Test Name	Result	Unit	Level	Range
SODIUM - SERUM	136	mmol/L	●	135 - 145

● Within Normal Range ● Boderline High/Low ● Outside Range

YOUR CLINICAL TEST RESULTS

Mr. RAHUL GUPTA

MALE / 33 Yrs / AHB.0001103710 / AHBHC109796

2022 MEDIWHEEL FULL BODY HEALTH CHECK UP MALE BELOW 40 YEARS

Date : 08/10/2022

THYROID PROFILE - I(T3,T4 AND TSH)

Test Name	Result	Unit	Level	Range
TOTAL T3: TRI IODOTHYRONINE - SERUM	107.57	ng/dL	●	Adults: 87 - 178

Test Name	Result	Unit	Level	Range
TOTAL T4: THYROXINE - SERUM	7.8	µg/dL	●	5.93 - 13.29

LIPID PROFILE TEST (PACKAGE)

Test Name	Result	Unit	Level	Range
Triglycerides - Serum	379 *	mg/dL	●	"Normal: < 150 Borderline High: 150 - 199 High: 200 - 499 Very High: > 499"
TOTAL CHOLESTEROL/HDL CHOLESTEROL RATIO(Calculated)	6.0 *		●	< 5.0

THYROID PROFILE - I(T3,T4 AND TSH)

Test Name	Result	Unit	Level	Range
THYROID STIMULATING HORMONE [TSH]	2.45	µIU/mL	●	0.34 - 5.6

NEPHROLOGY RENAL PROFILE (RANDOM)

Test Name	Result	Unit	Level	Range
UREA - SERUM	16	mg/dL	●	15 - 45

● Within Normal Range ● Boderline High/Low ● Outside Range

YOUR CLINICAL TEST RESULTS

Mr. RAHUL GUPTA

MALE / 33 Yrs / AHB.0001103710 / AHBHC109796

2022 MEDIWHEEL FULL BODY HEALTH CHECK UP MALE BELOW 40 YEARS

Date : 08/10/2022

Test Name	Result	Unit	Level	Range
URIC ACID - SERUM	6.4	mg/dL	●	Adult Male: 3.0 - 7.0

LIPID PROFILE TEST (PACKAGE)

Test Name	Result	Unit	Level	Range
VLDL CHOLESTEROL - SERUM	76 *	mg/dl	●	Desirable: <30

LIVER FUNCTION TEST (PACKAGE)

Test Name	Result	Unit	Level	Range
BILIRUBIN DIRECT - SERUM	0.06	mg/dL	●	upto 0.4
BILIRUBIN INDIRECT - SERUM - CALCULATED	0.32	mg/dL	●	0.1 - 1.0

NEPHROLOGY RENAL PROFILE (RANDOM)

Test Name	Result	Unit	Level	Range
BICARBONATE (HCO3) - SERUM	30		●	Healthy Adults: 22 - 29

● Within Normal Range ● Boderline High/Low ● Outside Range

YOUR CLINICAL TEST RESULTS

Mr. RAHUL GUPTA

MALE / 33 Yrs / AHB.0001103710 / AHBHC109796

2022 MEDIWHEEL FULL BODY HEALTH CHECK UP MALE BELOW 40 YEARS

Date : 08/10/2022

INVESTIGATIONS NOT DONE / NOT YET REPORTED / NOT PART OF PACKAGE(LAB,RADIOLOGY & CARDIOLOGY)

Haematology

STOOL ROUTINE

Biochemistry

GLUCOSE - SERUM / PLASMA (FASTING)

GLUCOSE - SERUM / PLASMA (RANDOM)

CARDIOLOGY

ECHO/TMT - OPTIONAL

Ultrasound Radiology

ULTRASOUND - WHOLE ABDOMEN

CARDIOLOGY

ECG

X Ray

X-RAY CHEST PA

● Within Normal Range ● Boderline High/Low ● Outside Range

AH-QF-RD-04

DEPARTMENT OF RADIOLOGY


Patient's Details :	Mr. RAHUL GUPTA		M		033Y
UHID :	AHB.0001103710	Ward/Bed No. :			AHC /
I.P.No./Bill No. :	AHBHC109796	Scanned on :			08-Oct-2022
Accession Number :	10601.122106928	Reported On :			11:33
Referring Doctor :	Dr. MHC				08-Oct-2022

X-RAY CHEST PA VIEW

Lung fields appear clear bilaterally with normal bronchovascular markings.
 Cardiac silhouette and cardiothoracic ratio appear normal.
 Costophrenic angles appear normal on both sides.
 Domes of the diaphragm appear normal.
 Underlying bony and soft tissue shadows appear normal.

IMPRESSION:

No definite abnormality noted on the chest radiograph.



DR. MEDIPALLY MADHUKAR
REGISTRAR

---END OF THE REPORT---

N.B. : This is only a professional opinion and not the final diagnosis. Radiological investigations are subject to variations due to technical limitations. Hence, correlation with clinical findings and other investigations should be carried out to know true nature of illness.

DEPARTMENT OF RADIOLOGY

Patient's Details : Mr. RAHUL GUPTA	M 033Y
UHID : AHB.0001103710	Ward/Bed No. : AHC /
I.P.No./Bill No. : AHBHC109796	Scanned on : 08-Oct-2022 11:37
Accession Number : 10601.222087295	Reported On :
Referring Doctor : Dr. MHC	

ULTRASOUND WHOLE ABDOMEN

Clinical Information: - Health checkup.

Liver appears normal in size and shows diffuse increase in echogenicity. No focal parenchymal lesions identified. No evidence of intra/extrahepatic biliary tree dilatation noted. Portal vein appears to be of normal size.

Gall bladder is -Partially distended.

Spleen appears normal in size, shape and echopattern. No focal parenchymal lesions identified.

Pancreas – Head and body appear normal. Tail obscured by bowel gas.

Both kidneys appear normal in size, shape and echopattern. Corticomedullary differentiation appears maintained. No evidence of calculi or hydronephrosis seen on either side.

Urinary bladder is minimally distended.

Prostate appears normal in size. Normal echopattern noted within the gland.

No evidence of ascites or pleural effusion seen.

Impression:

Fatty liver.

- Suggested clinical correlation.

(Enclose reports) LM


DR. SALIM SHAIKH
RADIOLOGIST

N.B. : This is only a professional opinion and not the final diagnosis. Radiological investigations are subject to variations due to technical limitations. Hence, correlation with clinical findings and other investigations should be carried out to know true nature of illness.

APOLLO HOSPITALS
BANNERGHATTA ROAD
BANGALORE-560076

Station
Telephone:

EXERCISE STRESS TEST REPORT

Patient Name: RAHUL GUPTA,
Patient ID: AHB/1103710
Height: 165 cm
Weight: 75 kg

DOB: 03.11.1988
Age: 33yrs
Gender: Male
Race: Indian

Study Date: 08.10.2022
Test Type: Treadmill Stress Test
Protocol: BRUCE

Referring Physician: AHC
Attending Physician: DR K M NAIR
Technician: JAGADEESHA A B

Medications:
--

Medical History:
--

Reason for Exercise Test:
Screening for CAD

Exercise Test Summary

Phase Name	Stage Name	Time in Stage	Speed (mph)	Grade (%)	HR (bpm)	BP (mmHg)	Comment
PRETEST	SUPINE	00:49	0.00	0.00	96	113/76	
	STANDING	00:01	0.00	0.00	96	113/76	
	HYPERV.	00:01	0.00	0.00	96	113/76	
	WARM-UP	00:38	0.90	0.00	90	113/76	
EXERCISE	STAGE 1	03:00	1.70	10.00	114	120/76	
	STAGE 2	03:00	2.50	12.00	137	138/76	
	STAGE 3	03:00	3.40	14.00	157	142/80	
	STAGE 4	00:11	4.20	16.00	160		
RECOVERY		03:16	0.00	0.00	113	120/80	


The patient exercised according to the BRUCE for 9:10 min:s, achieving a work level of Max. METS: 10.60. The resting heart rate of 92 bpm rose to a maximal heart rate of 160 bpm. This value represents 85 % of the maximal, age-predicted heart rate. The resting blood pressure of 113/76 mmHg, rose to a maximum blood pressure of 142/80 mmHg. The exercise test was stopped due to Target heart rate achieved.

Interpretation

Summary: Resting ECG: normal.
Functional Capacity: normal.
HR Response to Exercise: appropriate.
BP Response to Exercise: normal resting BP - appropriate response.
Chest Pain: none.
Arrhythmias: none.
ST Changes: none.

Conclusions

IMP:- STRESS TEST NEGATIVE FOR INDUCIBLE ISCHEMIA.

 **Dr. K.M. Nair**
Senior Consultant-Non Invasive Cardiologist
Apollo Hospitals, Bangalore
154/11, Opp. IIM,
Bannerghatta Road, Bangalore - 560076.
KMC - 20148 Ph : 9632121999

Rate 77

PR 149

QRSD 89

QT 349

QTc 395

--AXIS--

P 30

QRS 44

T 27

12 Lead; Standard Placement

AHB.0001103710
 MR. RAHUL GUPTA
 Age: 33 Year(s) Year(s)/Male
 8 Oct 2022 10:04:58 AM



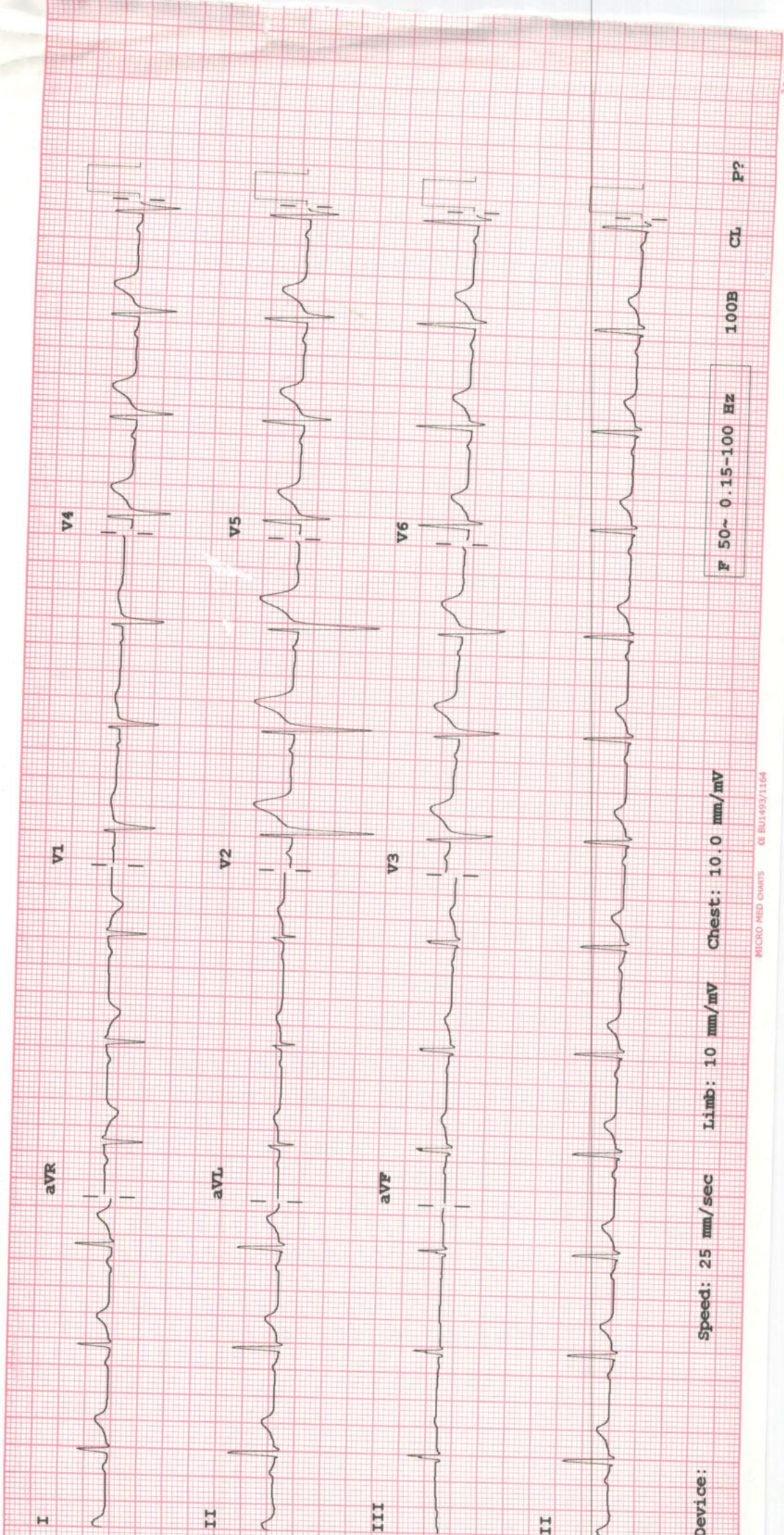

Device:

Speed: 25 mm/sec

Limb: 10 mm/mV

Chest: 10.0 mm/mV

F 50~ 0.15-100 Hz

100B

CL

P?