

22 20653

CHECK LIST

NAME	Niloy Halder	PATHOLOGY/PP
OP	2220653	ECG/PFT <i>ECG</i>
AGE		ECHO/TMT <i>Echo</i>
DATE		USG / CXR
PACKAGE		URINE / STOOL
REFERRED BY		MAMMO/ PAP
HT	166.7cm	EYE/ DENTAL
WT	68kg	GP CONSULTATION
BP	140/80mm/hg	DIETITION
PULSE	95b/min	CARDIOLOGIST
WAIST	85.5cm	GYNECOLOGIST
HIP	97.5cm	DENTAL
RESPIRATORY RATE		
CHEST (INHALE)	97cm	
CHEST (EXHALE)	95cm	
ABDOMEN	86cm	

SPO2 = 98%

USG w/A (Screening)
Echo (Screening)



7-1-7-3
7-1-7-3
7-1-7-3

To

শিল্প হালদার

Niloy Halder

B 23/3 ANANDA NAGAR DAKSHIN BEHALA ROAD

Sarsuna

Sarsuna

South Twenty Four Parganas

West Bengal 700061

9051761067

27/01/2013

80195827



MD801958271FH



আপনার আধার সংখ্যা / Your Aadhaar No. :

3263 5172 9064

আমার আধার আমার পবিচর

২৭/০১/১৩

T

LABORATORY INVESTIGATION REPORT

Patient Name : Mr. NILOY HALDER
UHID : NMHK.2220653
Episode : OP
Ref. Doctor : NMH

Age/Sex : 32 Year(s)/Male
Order Date : 19/11/2022 08:29
Mobile No : 9051761067
DOB : 03/11/1990
Facility : NARAYAN MEMORIAL HOSPITAL

Address : B.23/3 ANANDA NAGAR, SOUTH BEHALA ROAD ,
BEHALA ,Kolkata,West Bengal ,700060

Biochemistry

INVESTIGATION	RESULTS	UNITS	BIOLOGICAL REF RANGE
---------------	---------	-------	----------------------

Sample No : 07H0089715 Collection Date : 19/11/22 08:52 Ack Date : 19/11/2022 09:28 Report Date : 19/11/22 10:25

SERUM CREATININE

SAMPLE : SERUM

SERUM CREATININE 0.9 mg/dl 0.7 - 1.2
Jaffe Gen2 Compensated

BLOOD UREA NITROGEN

BLOOD UREA NITROGEN 7.0 mg/dl 6 - 20
Calculated

URIC ACID

SAMPLE : SERUM

URIC ACID 7.9 ▲ mg/dl 3.4 - 7
Enzymatic Colorimetric

SAMPLE : SERUM

RESULT 7.8

Sample No : 07H0089715B Collection Date : 19/11/22 08:52 Ack Date : 19/11/2022 09:30 Report Date : 19/11/22 10:25

BLOOD SUGAR(F)

SAMPLE : PLASMA

BLOOD SUGAR FASTING 109 mg/dl 70 - 109
Hexokinase

Sample No : 07H0089760B Collection Date : 19/11/22 13:21 Ack Date : 19/11/2022 14:15 Report Date : 19/11/22 16:47

BLOOD SUGAR(PP)

SAMPLE : PLASMA

BLOOD SUGAR PP 147 ▲ mg/dl 70.00 - 140.00
Hexokinase

End of Report





LABORATORY INVESTIGATION REPORT

Patient Name : Mr. NILOY HALDER	Age/Sex : 32 Year(s)/Male
UHID : NMHK.2220653	Order Date : 19/11/2022 08:29
Episode : OP	Mobile No : 9051761067
Ref. Doctor : NMH	DOB : 03/11/1990
Address : B.23/3 ANANDA NAGAR, SOUTH BEHALA ROAD , BEHALA ,Kolkata,West Bengal ,700060	Facility : NARAYAN MEMORIAL HOSPITAL

Dr.S. Chatterjee
MD, MBBS, FAACC
(CONSULTANT BIOCHEMIST)

Dr.MAINAK CHAKRABORTY
MBBS, MD(PATH)
(CONSULTANT PATHOLOGIST)

Checked By

LABORATORY INVESTIGATION REPORT

Patient Name : Mr. NILOY HALDER **Age/Sex** : 32 Year(s)/Male
UHID : NMHK.2220653 **Order Date** : 19/11/2022 08:29
Episode : OP
Ref. Doctor : NMH **Mobile No** : 9051761067
DOB : 03/11/1990
Address : B.23/3 ANANDA NAGAR, SOUTH BEHALA ROAD ,
BEHALA ,Kolkata,West Bengal ,700060 **Facility** : NARAYAN MEMORIAL HOSPITAL

Biochemistry

INVESTIGATION	RESULTS	UNITS	BIOLOGICAL REF RANGE
Sample No : 07H0089715A	Collection Date : 19/11/22 08:52	Ack Date : 19/11/2022 13:16	Report Date : 19/11/22 16:47

GLYCOSYLATED HAEMOGLOBIN (HBA1C)

SAMPLE : EDTA BLOOD

HBA1C 5.0

Interpretation & Remark:

- HbA1c is used for monitoring diabetic control. It reflects the estimated average glucose.
- HbA1c has been endorsed by clinical groups & American Diabetes Association guidelines 2017, for diagnosis of diabetes using a cut-off point of 6.5%.
- Trends in HbA1c are a better indicator of diabetic control than a solitary test.
- Low HbA1c in a non-diabetic individual are often associated with systemic inflammatory diseases, chronic anaemia (Specially severe iron deficiency anaemia & haemolytic), chronic renal failure and liver diseases. Clinical correlation suggested.
- Interference of Haemoglobinopathies in HbA1c estimation.
A. For HbF > 25%, an alternate platform (Fructosamine) is recommended for testing of HbA1c.
B. Homozygous hemoglobinopathy is detected, fructosamine is recommended for monitoring diabetic status.
C. Heterozygous state detected (D10/ turbo is corrected for HbS and HbC trait).
- For known diabetic patients, following values can be considered as a tool for monitoring the glycemic control :

Excellent Control - 6 -7 % ,
Fair to Good Control - 7 - 8 % ,
Unsatisfactory Control - 8 - 10 %
Poor Control - > 10 % .

Note : Hemoglobin electrophoresis (HPLC method) is recommended for detecting hemoglobinopathy.

End of Report



Dr.S. Chatterjee
MD, MBBS, FAACC
(CONSULTANT BIOCHEMIST)

Checked By



LABORATORY INVESTIGATION REPORT

Patient Name : Mr. NILOY HALDER
UHID : NMHK.2220653
Episode : OP
Ref. Doctor : NMH
Address : B.23/3 ANANDA NAGAR, SOUTH BEHALA ROAD ,
 BEHALA ,Kolkata,West Bengal ,700060

Age/Sex : 32 Year(s)/Male
Order Date : 19/11/2022 08:29
Mobile No : 9051761067
DOB : 03/11/1990
Facility : NARAYAN MEMORIAL HOSPITAL

INVESTIGATION

Biochemistry

Sample No : 07H0089715

RESULTS

Collection Date : 19/11/22 08:52

Ack Date : 19/11/2022 09:28

UNITS

BIOLOGICAL REF RANGE

Report Date : 19/11/22 10:25

LIVER FUNCTION TEST (LFT)

SAMPLE : SERUM

TEST	RESULT	UNIT	REF RANGE
TOTAL BILIRUBIN <i>Diazo Method</i>	3.7 ▲		
DIRECT BILIRUBIN <i>Diazo Method</i>	0.9 ▲	mg/dl	0 - 1.1
INDIRECT BILIRUBIN <i>Calculated</i>	2.8 ▲	mg/dl	0 - 0.2
SGPT (ALT) <i>IFCC Without Pyridoxal Phosphate</i>	129 ▲	mg/dl	0.2 - 0.9
SGOT (AST) <i>IFCC Without Pyridoxal Phosphate</i>	62 ▲	U/L	0 - 34
ALKALINE PHOSPHATASE <i>IFCC</i>	75	U/L	0 - 31
TOTAL PROTEIN <i>Biuret</i>	8.0	U/L	53 - 128
ALBUMIN <i>Bromocresol Green</i>	5.0	g/dl	6.4 - 8.2
GLOBULIN <i>Calculated</i>	3.0	gm/dl	3.5 - 5.2
ALBUMIN:GLOBULIN <i>Calculated</i>	1.7	g/dl	2 - 3.5
GGT <i>Enzymatic colorimetric assay</i>	54	-	1.1 - 2.5
		U/L	8 - 61



LABORATORY INVESTIGATION REPORT

Patient Name : Mr. NILOY HALDER	Age/Sex : 32 Year(s)/Male
UHID : NMHK.2220653	Order Date : 19/11/2022 08:29
Episode : OP	Mobile No : 9051761067
Ref. Doctor : NMH	DOB : 03/11/1990
Address : B.23/3 ANANDA NAGAR, SOUTH BEHALA ROAD , BEHALA ,Kolkata,West Bengal ,700060	Facility : NARAYAN MEMORIAL HOSPITAL

End of Report

Dr. MAINAK CHAKRABORTY
MBBS, MD(PATH)
(CONSULTANT PATHOLOGIST)

Checked By

LABORATORY INVESTIGATION REPORT



Patient Name : Mr. NILOY HALDER

UHID : NMHK.2220653

Episode : OP

Ref. Doctor : NMH

Address : B.23/3 ANANDA NAGAR, SOUTH BEHALA ROAD ,
BEHALA ,Kolkata,West Bengal ,700060

Age/Sex : 32 Year(s)/Male

Order Date : 19/11/2022 08:29

Mobile No : 9051761067

DOB : 03/11/1990

Facility : NARAYAN MEMORIAL HOSPITAL

Biochemistry

INVESTIGATION	RESULTS	UNITS	BIOLOGICAL REF RANGE
Sample No : 07H0089715	Collection Date : 19/11/22 08:52	Ack Date : 19/11/2022 09:28	Report Date : 19/11/22 10:25

LIPID PROFILE

SAMPLE : SERUM

TOTAL CHOLESTEROL	207	mg/dl	Desirable <200 Borderline 200-239 High >=240
<i>CHOD-PAP</i>			
HDL CHOLESTEROL	49	mg/dl	40 - 60
<i>Homogenous Enzymatic Colorimetric</i>			
LDL CHOLESTEROL	113	mg/dl	Optimal < 100 Borderline 130
<i>Homogenous Enzymatic Colorimetric</i>			
VLDL	45 ▲	mg/dl	0 - 30
<i>CALCULATED</i>			
CHOLESTEROL-HDL RATIO	4.22	-	
LDL-HDL RATIO	2.31	-	
TRIGLYCERIDES	404	mg/dl	Desirable <150 Borderline 150 - 200 High >200
<i>Enzymatic Colorimetric</i>			

End of Report

Dr. MAINAK CHAKRABORTY
MBBS, MD(PATH)
(CONSULTANT PATHOLOGIST)

Checked By

LABORATORY INVESTIGATION REPORT

Patient Name : Mr. NILOY HALDER	Age/Sex : 32 Year(s)/Male
UHID : NMHK.2220653	Order Date : 19/11/2022 08:29
Episode : OP	Mobile No : 9051761067
Ref. Doctor : NMH	DOB : 03/11/1990
Address : B.23/3 ANANDA NAGAR, SOUTH BEHALA ROAD , BEHALA ,Kolkata,West Bengal ,700060	Facility : NARAYAN MEMORIAL HOSPITAL

Hematology

INVESTIGATION	RESULTS	UNITS	BIOLOGICAL REF RANGE
Sample No : 07H0089715	Collection Date : 19/11/22 08:52	Ack Date : 19/11/2022 09:29	Report Date : 19/11/22 16:52

COMPLETE HAEMOGRAM (CBC)

SAMPLE : EDTA BLOOD

HAEMOGLOBIN (HB) <i>Colorimetric method (Cyn Meth)</i>	16.3	gm/dl	13 - 17
RBC COUNT <i>Electrical Impedance Method</i>	5.38	$\times 10^6/\mu\text{l}$	4.5 - 5.5
TOTAL WBC COUNT <i>Electrical Impedance Method</i>	6.2	$10^3/\text{cmm}$	4 - 10
PLATELET COUNT <i>Electrical Impedance Method</i>	150	$10^3/\text{cmm}$	150 - 410
PCV <i>RBC pulse ht. detection method</i>	50	%	40 - 50
MCV <i>calculated</i>	94	fl	83 - 101
MCH <i>Calculated</i>	30	pg	27 - 32
MCHC <i>Calculated</i>	32	gm/dl	31.5 - 34.5
ESR <i>Modified Westergren Method</i>	10	%	0 - 10

DIFFERENTIAL COUNT

NEUTROPHILS <i>Microscopy</i>	54	%	40 - 80
LYMPHOCYTES <i>Microscopy</i>	41 ▲	%	20 - 40
MONOCYTES <i>Microscopy</i>	03	%	2 - 10

LABORATORY INVESTIGATION REPORT



Patient Name : Mr. NILOY HALDER

UHID : NMHK.2220653

Episode : OP

Ref. Doctor : NMH

Address : B.23/3 ANANDA NAGAR, SOUTH BEHALA ROAD ,
BEHALA ,Kolkata,West Bengal ,700060

Age/Sex : 32 Year(s)/Male

Order Date : 19/11/2022 08:29

Mobile No : 9051761067

DOB : 03/11/1990

Facility : NARAYAN MEMORIAL HOSPITAL

EOSINOPHILS

Microscopy

02

BASOPHILS

Microscopy

00

%

1 - 6

%

0 - 2

PERIPHERAL BLOOD SMEAR

RBC

WBC

PLATELET

Normocytic Normochromic

Within normal limits

Adequate

End of Report

Angkita K. Ghosh

Dr. ANGKITA K. GHOSH
MBBS, MD(PATH)
(CONSULTANT PATHOLOGIST)

RegNo: 82734

Checked By



LABORATORY INVESTIGATION REPORT

Patient Name : Mr. NILOY HALDER	Age/Sex : 32 Year(s)/Male
UHID : NMHK.2220653	Order Date : 19/11/2022 08:29
Episode : OP	Mobile No : 9051761067
Ref. Doctor : NMH	DOB : 03/11/1990
Address : B.23/3 ANANDA NAGAR, SOUTH BEHALA ROAD , BEHALA ,Kolkata,West Bengal ,700060	Facility : NARAYAN MEMORIAL HOSPITAL

Immunology

INVESTIGATION	RESULTS	UNITS	BIOLOGICAL REF RANGE
Sample No : 07H0089715	Collection Date : 19/11/22 08:52	Ack Date : 19/11/2022 09:29	Report Date : 19/11/22 17:39

BLOOD GROUPING & Rh TYPING

SAMPLE : EDTA BLOOD

BLOOD GROUP	' AB '
<i>Agglutination forward & Reverse</i>	
RH TYPE	POSITIVE

THYROID FUNCTION TEST

SAMPLE : SERUM

T3	0.95	ng/ml	0.60 - 1.80
<i>ECLIA</i>			
T4	7.12	ug/dL	5.40 - 11.70
<i>ECLIA</i>			
TSH	5.82	uIU/ml	Adult Male – 0.27-5.50 Adult Female – 0.27-5.50 Newborns - <25 Upto 12 years – 0.3-5
<i>ECLIA</i>			

Interpretations:

- For diagnostic purposes, the result should always be assessed in conjunction with the patient's medical history, clinical examinations and other findings.
- The assay is unaffected by icterus (Bilirubin < 701 µmol/L or < 41 mg/dL), hemolysis (Hb < 0.621 mmol/L or < 1 g/dL), lipemia (Intralipid < 1500 mg/dL), biotin (< 102 nmol/L or < 25 ng/ml), IgG < 2 g/dL and IgM < 0.5 g/dL)
- There is no high dose hook effect at TSH concentrations upto 1000 µmol/ml.
- TSH values may be transiently altered because of non thyroidal illness like several infections, liver disease, renal and heart failure, several burns, trauma and surgery etc. Drugs that decrease TSH values e.g. L-dopa, Glucocorticoid drugs that increase TSH values e.g. Iodine, Lithium, Amlodarone.
- The assay is unaffected by icterus (bilirubin < 633 µmol/L or < 37 mg/dl), hemolysis (Hb < 1.4 mmol/L or < 2.3 g/dl), lipemia (triglycerides < 28.5 mmol/L or 2500 mg/dl) and biotin (< 409 nmol or < 100 ng/ml).
- The assay is unaffected by icterus (bilirubin < 599 µmol/L or < 35 mg/dl), hemolysis (Hb < 1.2 mmol/L or < 2.0 g/dl), lipemia (Intralipid < 1800 mg/dl) and biotin (< 123 nmol or < 30 ng/ml).



LABORATORY INVESTIGATION REPORT

Patient Name : Mr. NILOY HALDER	Age/Sex : 32 Year(s)/Male
UHID : NMHK_2220553	Order Date : 19/11/2022 08:29
Episode : OP	Mobile No : 9051761067
Ref. Doctor : NMH	DOB : 03/11/1990
Address : B.23/3 ANANDA NAGAR, SOUTH BEHALA ROAD , BEHALA ,Kolkata,West Bengal ,700060	Facility : NARAYAN MEMORIAL HOSPITAL

End of Report

Dr. MATNAK CHAKRABORTY
MBBS, MD(PATH)
(CONSULTANT PATHOLOGIST)

Checked By

Dr. ANGKITA K. GHOSH
MBBS, MD(PATH)
(CONSULTANT PATHOLOGIST)
RegNo: 82734

LABORATORY INVESTIGATION REPORT



Patient Name : Mr. NILOY HALDER

UHID : NMHK.2220653

Episode : OP

Ref. Doctor : NMH

Address : B.23/3 ANANDA NAGAR, SOUTH BEHALA ROAD ,
BEHALA ,Kolkata,West Bengal ,700060

Age/Sex : 32 Year(s)/Male

Order Date : 19/11/2022 08:29

Mobile No : 9051761067

DOB : 03/11/1990

Facility : NARAYAN MEMORIAL HOSPITAL

Clinical Pathology

INVESTIGATION

RESULTS

UNITS

BIOLOGICAL REF RANGE

Sample No : 07H0089715

Collection Date : 19/11/22 08:52

Ack Date : 19/11/2022 13:00

Report Date : 19/11/22 17:27

URINE FOR R/E

SAMPLE : URINE

PHYSICAL EXAMINATION

VOLUME	50	ml	
COLOUR	PALE YELLOW		
APPEARANCE	SLIGHTLY HAZY		
SPECIFIC GRAVITY	1.005		1.010 - 1.030
REACTION(pH)	ACIDIC 6.5		

CHEMICAL EXAMINATION

SUGAR	ABSENT	ABSENT
ALBUMIN.	ABSENT	ABSENT
BLOOD	ABSENT	ABSENT
KETONE	ABSENT	ABSENT
BILE SALT	ABSENT	ABSENT
BILE PIGMENTS	ABSENT	ABSENT

MICROSCOPIC EXAMINATION

PUS CELLS	1-2 / HPF	<5/HPF
EPITHELIAL CELLS	1-2 / HPF	<20/HPF
RBC	NIL	
CAST	ABSENT	ABSENT
CRYSTAL	ABSENT	ABSENT

Please correlate clinically.

URINE FOR SUGAR FASTING

SAMPLE : URINE

RESULT ABSENT

Sample No : 07H0089760

Collection Date : 19/11/22 13:21

Ack Date : 19/11/2022 15:44

Report Date : 19/11/22 16:47

URINE FOR SUGAR PP

LABORATORY INVESTIGATION REPORT

Patient Name : Mr. NILOY HALDER
UHID : NMHK.2220653
Episode : OP
Ref. Doctor : NMH

Age/Sex : 32 Year(s)/Male
Order Date : 19/11/2022 08:29
Mobile No : 9051761067
DOB : 03/11/1990
Facility : NARAYAN MEMORIAL HOSPITAL

Address : B.23/3 ANANDA NAGAR, SOUTH BEHALA ROAD ,
BEHALA ,Kolkata,West Bengal ,700060

SAMPLE : URINE

RESULT

ABSENT

End of Report



Dr.S. Chatterjee
MD, MBBS, FAACC
(CONSULTANT BIOCHEMIST)

Checked By



Dr.ANGKITA K. GHOSH
MBBS, MD(PATH)
(CONSULTANT PATHOLOGIST)

RegNo: 82734



DIAGNOSTICS REPORT

Patient Name	: Mr. NILOY HALDER	Order Date	: 19/11/2022 08:29
Age/Sex	: 32 Year(s)/Male	Report Date	: 19/11/2022 14:55
UHID	: NMHK.2220653	IP No	:
Ref. Doctor	: NMH	Facility	: NARAYAN MEMORIAL HOSPITAL
Address	: B.23/3 ANANDA NAGAR, SOUTH BEHALA ROAD, BEHALA, Kolkata, West Bengal, 700060	Mobile	: 9051761067

USG REPORT OF WHOLE ABDOMEN (SCREENING)

LIVER : Liver is normal in size and **parenchymal echogenicity is raised**. Intrahepatic biliary radicles are not dilated. No focal mass lesion is seen.

PORTA :PV : Normal. PV measures 0.8 cm.

CD : Normal . CD measures 0.3 cm.

GALL BLADDER :Gall bladder is normal in size, contour, outline and position. No calculus is seen. Wall thickness is normal.

PANCREAS :Pancreas is normal in size and parenchymal echogenicity. Pancreatic duct is not dilated.

SPLEEN :Spleen is not enlarged and parenchyma shows normal homogeneous pattern. Spleen measures : 10.8 cm.

KIDNEYS :Both kidneys are normal in size, shape, outline, position and parenchymal echogenicity. Corticomedullary differentiation maintained. No evidence of any calculus/ mass / hydronephrosis is seen. Right kidney measures : 9.5 cm & Left kidney measures : 9.4 cm.

URINARY BLADDER : Urinary bladder is normal in contour, outline and distension. No vesical lesion is seen.



DIAGNOSTICS REPORT

Patient Name	: Mr. NILOY HALDER	Order Date	: 19/11/2022 08:29
Age/Sex	: 32 Year(s)/Male	Report Date	: 19/11/2022 14:55
UHID	: NMHK.2220653	IP No	:
Ref. Doctor	: NMH	Facility	: NARAYAN MEMORIAL HOSPITAL
Address	: B.23/3 ANANDA NAGAR, SOUTH BEHALA ROAD, BEHALA, Kolkata, West Bengal, 700060	Mobile	: 9051761067

PROSTATE : Prostate is normal size, outline and echotexture appear normal. No focal lesion is seen. Prostate measures 2.9 cm x 3.8 cm x 2.9 cm. It weight approx 17.0 gm.

PERITONEUM : No free fluid is noted.

RETROPERITONEUM : IVC and aorta appear normal. No lymphadenopathy is seen.

IMPRESSION : Fatty changes in liver (grade II).

Dr. MADHUSHREE RAY NASKAR ,
MBBS, DMRD

Consultant Radiologist

RegNo: 57032



DIAGNOSTICS REPORT

Patient Name	: Mr. NILOY HALDER	Order Date	: 19/11/2022 08:29
Age/Sex	: 32 Year(s)/Male	Report Date	: 19/11/2022 16:03
UHID	: NMHK.2220653	IP No	:
Ref. Doctor	: NMH	Facility	: NARAYAN MEMORIAL HOSPITAL
Address	: B.23/3 ANANDA NAGAR, SOUTH BEHALA ROAD, BEHALA, Kolkata, West Bengal, 700060	Mobile	: 9051761067

CHEST X-RAY REPORT OF PA VIEW

Lung fields are clear. No focal parenchymal opacity is seen.

No appreciable pleural thickening / calcification is noted.

Costo-phrenic angles are normal.

Cardiac shadow appears normal.

Bilateral hilar shadows are normal.

No obvious bony abnormality is seen.

Dr. Sayani Mahal, MD Radiology
(AIIMS), PDCC (AIIMS)

RegNo: 74369



DIAGNOSTICS REPORT

HCO

Patient Name	: Mr. NILOY HALDER	Order Date	: 19/11/2022 08:29
Age/Sex	: 32 Year(s)/Male	Report Date	: 19/11/2022 11:57
UHID	: NMHK.2220653	IP No	:
Ref. Doctor	: NMH	Facility	: NARAYAN MEMORIAL HOSPITAL
Address	: B.23/3 ANANDA NAGAR, SOUTH BEHALA ROAD, BEHALA, Kolkata, West Bengal, 700060	Mobile	: 9051761067

ELECTROCARDIOGRAM REPORT (ECG)

HR	: 96 bpm
Rhythm	: Sinus
P wave	: Normal
PR Interval	: 150 msec
QRS axis	: Normal (59 Degree)
QRS duration	: 88 msec
QRS configuration	: Normal
T wave	: Non specific changes
ST segment	: Non specific changes
QTc	: 377 msec
QT	: 298 msec

IMPRESSION:

- Sinus rhythm. Normal QRS axis.
 - Non specific ST-T changes.
- Clinical correlation please.

Dr.INDIRA BANERJEE ,
MD,DNB,MRCPC (UK)

Board Certified Comprehensive
Echocardiographer (USA)

NILOY HALDER

2220653

32 years

Male

cm / kg

HR 96/min

Intervals:

RR 628 ms

P 100 ms

PR 150 ms

QR5 88 ms

QT 298 ms

QTc 377 ms

(Bazett)
10 mm/mV

Axis:

P 51 °

QR5 59 °

T 37 °

P (II) 0.09 mV

S (V1) -1.57 mV

R (V5) 2.39 mV

Sokol. 5.00 mV

SINUS RHYTHM
OTHERWISE NORMAL ECG

6.02

UNCONFIRMED REPORT

10 mm/mV



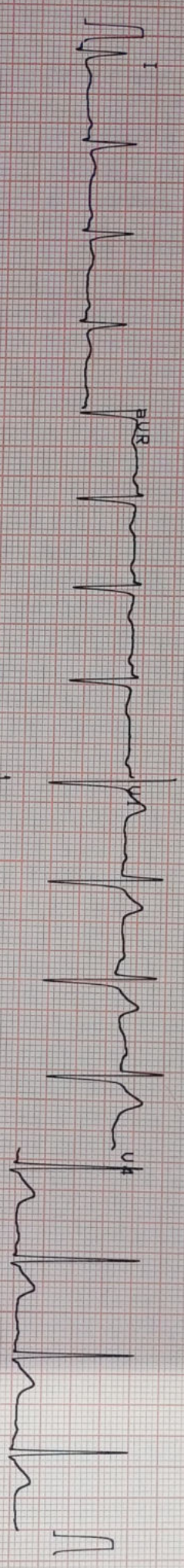

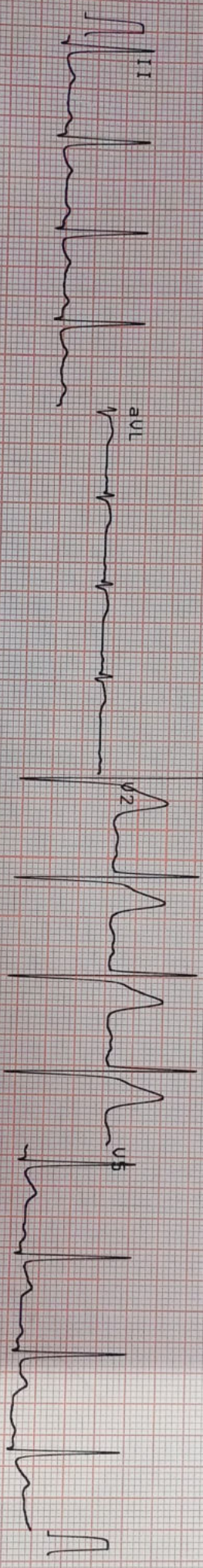

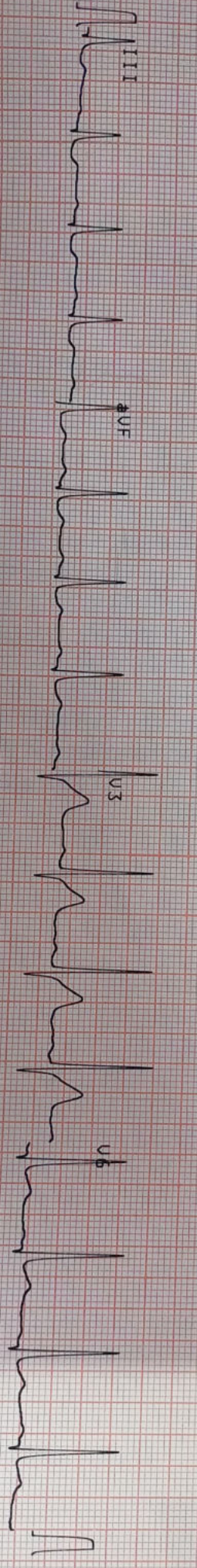

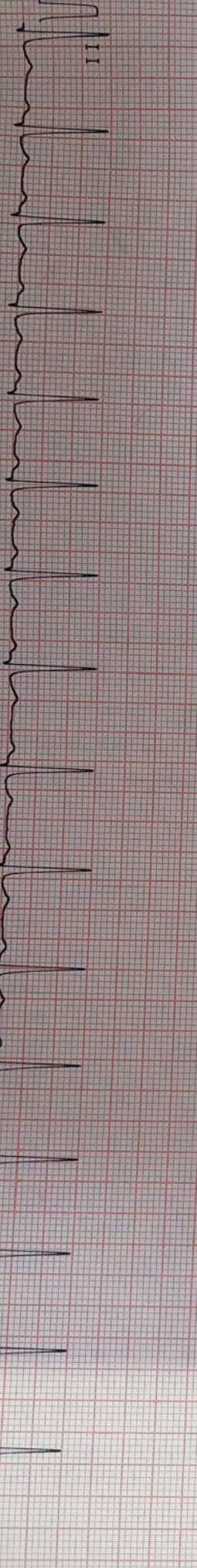

0.05-25 HZ FS0 55F 585 19.11.2022 09:56:11

NARAYAN MEMORIAL HOSPITAL, BEHALA

HT-102Plus 1 25.11

Narayan Memorial Hospital

(A Unit of Narayan Health Services Pvt. Ltd.)



DIAGNOSTICS REPORT

Patient Name	: Mr. NILOY HALDER	Order Date	: 19/11/2022 08:29
Age/Sex	: 32 Year(s)/Male	Report Date	: 19/11/2022 12:49
UHID	: NMHK.2220653	IP No	:
Ref. Doctor	: NMH	Facility	: NARAYAN MEMORIAL HOSPITAL
Address	: B.23/3 ANANDA NAGAR, SOUTH BEHALA ROAD, BEHALA, Kolkata, West Bengal, 700060	Mobile	: 9051761067

ECHOCARDIOGRAPHY (SCREENING)

Status of Patient :

- * No regional wall motion abnormality at rest.
- * Good LV systolic function (EF = 65%).
- * Good RV systolic function (TAPSE = 23 mm).
- * Trivial TR, TR gradient = 20 mmHg.
- * Normal valve morphology.
- * Normal LV diastolic function.
- * No pericardial effusion.
- * No pulmonary arterial hypertension.
- * IVC normal diameter & > 50% respiratory variation.
- * No thrombus, mass, vegetation seen.

Dr.INDIRA BANERJEE,
MD,DNB,MRCPC (UK)
Board Certified Comprehensive
Echocardiographer (USA)