

Patient Name Mrs. JYOTI GORE 36/F

September 04, 2021

Time 12:31:01

QT / QTc : 0.288 / 0.356 Sec

P-QRS-T Axis (-17)-(-27)-(-25) deg

Resting ECG Report

RR Interval: 0.65 sec

HR : 91 bpm

BP : 110 / 70 mmHg

PR Interval: 0.14 sec

QRS Duration : 0.064 Sec

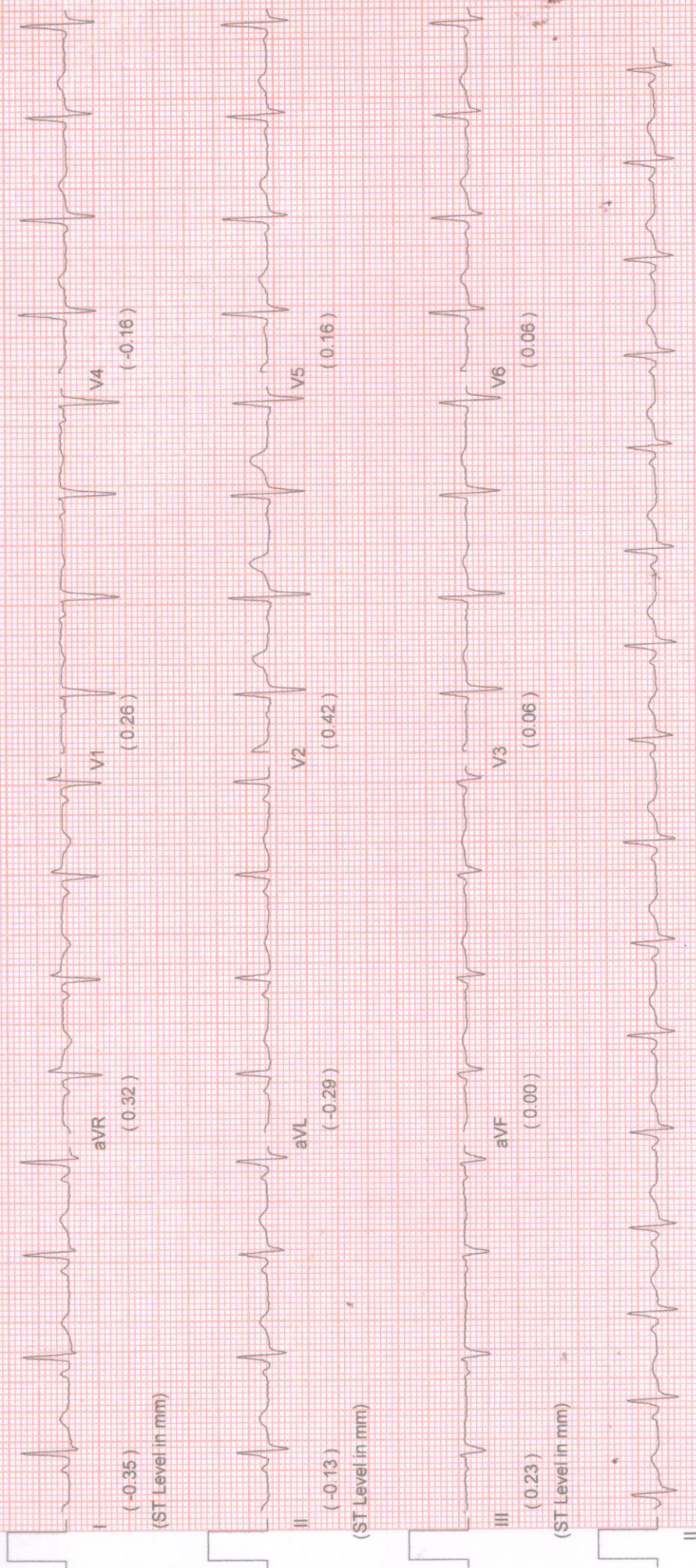

Comments :-

Jyoti Gore

NAME: MRS. JYOTI GORE	MR NO: FSIN-0000	DATE : 04.09.2021
AGE: 36YRS.	SEX:FEMALE	REF BY: CORPORATE

ECG REPORT

HR : 91 b/min
AXIS : NORMAL
RHYTHM : SINUS
PR INTERVAL : 0.14 sec
QT INTERVAL : 0.356 sec
QRS DURATION : 0.064 sec
T-WAVE : NORMAL

IMPRESSION:

- RESTING ECG IS WITHIN NORMAL LIMITS.



SIDDHARTHA KUNDU

MBBS (Cal), PGDCC, CCFBDM
Clinical Cardiologist

Ex Sr Resident, Cardiology Dept
B.R Singh Hospital, Eastern Railway

APOLLO CLINIC @ OM TOWER
Opp. of Rabindra Bharati University
Licensee : **Satyam Credit Pvt. Ltd.**

36C, B. T. Road, Kolkata - 700 002
E-mail : sinthimor@theapolloclinic.com
satyamcreditpvtltd@gmail.com



033 2556 3333



033 2556 5555



+91 98521 66666



+91 74392 97827