## **SUBURBAN DIAGNOSTICS - VASHI**



Patient Name: AKASH MOYAL

Patient ID: 2124037729

Date and Time: 28th Aug 21 9:58 AM

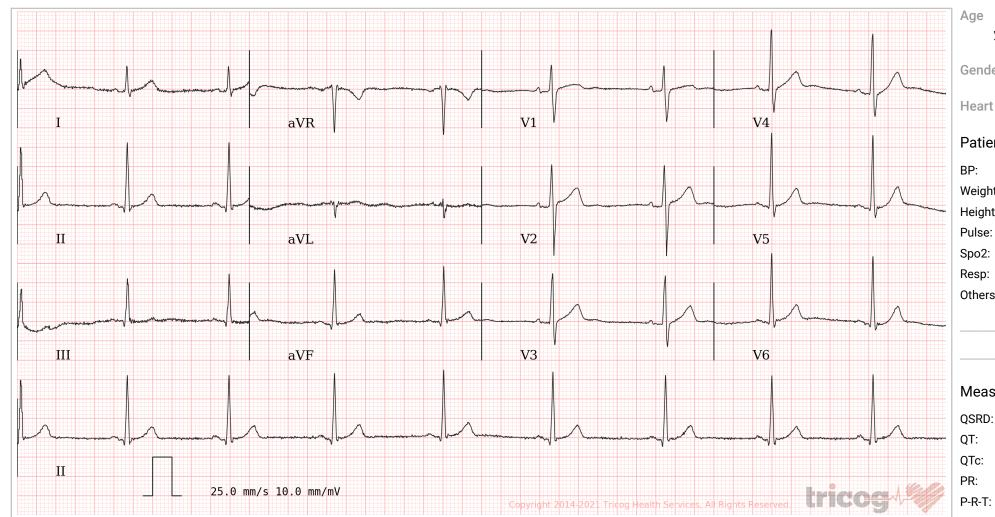

Age 32 NA 18 years months days

Gender Male

Heart Rate 55 bpm

## **Patient Vitals**

BP: NA
Weight: NA
Height: NA
Pulse: NA
Spo2: NA
Resp: NA
Others:

## Measurements

QSRD: 88 ms
QT: 392 ms
QTc: 375 ms
PR: 134 ms
P-R-T: 51° 69° 48°

ECG Within Normal Limits: Sinus Bradycardia. Otherwise.Please correlate clinically.

REPORTED BY

ALIMAN

Dr.Anand N Motwani M.D (General Medicine) Reg No 39329 M.M.C

Disclaimer: 1) Analysis in this report is based on ECG alone and should be used as an adjunct to clinical history, symptoms, and results of other invasive and non-invasive tests and must be interpreted by a qualified physician. 2) Patient vitals are as entered by the clinician and not derived from the ECG.