



Patient ID:	542409002574	Patient Name:	MANISHA SINHA
Age:	49 Years	Sex:	F
Accession Number:		Modality:	DX
Referring Physician:	DR.ER PHYSICIAN	Study:	Chest
Study Date:	28-Sep-2024		

X RAY CHEST PA VIEW

Both lungs are clear.

The frontal cardiac dimensions are normal.

The pleural spaces are clear.

Both hilar shadows are normal in position and density.

No diaphragmatic abnormality is seen.

The soft tissues and bony thorax are normal.

IMPRESSION:

- **No significant abnormality is seen.**

Dr. Garima Shailendra Sharma
MBBS, M.D. (Radio Diagnosis),
DNB, FRCR
Consultant Radiologist

Date: 28-Sep-2024 10:48:23

Patient ID:	2409002574	Patient Name:	MANISHA SINHA 49YRS/F
Age:		Sex:	F
Accession Number:		Modality:	CR
Referring Physician:		Study:	BREAST
Study Date:	28-Sep-2024		

X-RAY MAMMOGRAPHY

INDICATION: Routine screening.

MAMMOGRAPHY

ilateral mammograms were obtained in the oblique mediolateral and craniocaudad projections. The film markers are placed on the axillary / lateral part of the breast. Both breasts display scattered areas of fibroglandular density (ACR category b). There is no focal spiculated mass lesion seen. There are no clusters of microcalcification, distortion of the lobular architecture or nipple retraction. Skin and subcutaneous tissues are normal. Bilateral subcentimeter sized axillary lymphnodes are seen.

IMPRESSION :-

No significant abnormality is seen.

BIRADS Category I (Negative)

Suggest a routine screening mammography after one year.

'BIRADS CATEGORY : BIRADS 0 - Requires additional evaluation, I - Negative, II - Benign findings, III - Probably benign findings, IV - Suspicious abnormality, V - Highly suggestive of malignancy, VI - Known biopsy proven malignancy.)



Dr. Yogini Hetal Shah
MBBS, DNB, DMRD

Date: 28-Sep-2024 18:53:41

Patient ID:	542409002574	Patient Name:	MANISHA SINHA
Age:	49YRS	Sex:	F
Accession Number:		Modality:	US
Referring Physician:	EHC	Study:	USG ABDO
Study Date:	28-Sep-2024		

ULTRASOUND EXAMINATION OF ABDOMEN & PELVIS

The Liver is normal in size (13.3 cm) and shows mild increase in parenchymal reflectivity. No focal lesion is seen. The Hepatic veins appear normal. There is no evidence of any dilated IHBR. The portal vein appears normal.

The gall bladder is physiologically distended with normal wall thickness. There is no evidence of gallstones. C.D. is of normal caliber.

The Pancreas is normal in size and shows homogeneous reflectivity. There is no evidence of any calcification or ductal dilatation.

The spleen is normal in size and shows a homogeneous echotexture. It measures 9.8 cm in long axis. There is no evidence of any focal lesion.

Both kidneys are normal in position and size. They show normal cortical reflectivity and cortico-medullary distinction.

The Right Kidney measures 9.9 x 4.5 cm. The Left Kidney measures 9.7 x 4.4 cm.

There is no evidence of renal calculi, hydronephrosis, or mass noted.

There is no evidence of ascites or para aortic lymphadenopathy.

The Urinary bladder is adequately distended and shows normal wall thickness. No evidence of any intraluminal mass or calculi.

The uterus is Anteverted. It measures 8.2 x 4.2 x 2.8 cm.

The uterine myometrial echotexture is homogeneous. No focal lesion is seen.

The Endometrial thickness is 3.1 mm.

Both ovaries are well visualized and appear normal for age.

The Right ovary measures 2.0 x 0.8 cm.

The Left ovary measures 2.0 x 0.8 cm.

There is no evidence of any ovarian or adnexal mass lesion.

No evidence of any fluid collection in the pelvis.

IMPRESSION:

Grade I fatty liver.



Dr. Garima Shailendra Sharma
MBBS, M.D. (Radio Diagnosis),
DNB, FRCR
Consultant Radiologist

Date: 28-Sep-2024 12:05:47

HC 2574
49 years

MANISHA SINHA
Female

9/28/2024 1:16:53 PM

TT V3-V6 A

Rate 70 . Sinus rhythm.....normal P axis, V-rate 50- 99
PR 149 . Nonspecific T abnormalities, diffuse leads.....T <-0.10mV, ant/lat/inf
QRSD 86 . Baseline wander in lead(s) V1

Dr. Rishi A Bhargava
MBBS MD (Medicine) DM (Cardiology)
FSCAI (USA).
Consultant Interventional Cardiologist
Reg. No.: MMC/2019/02/0494.
Mob. No. 7738395936

--AXIS--
P 4
QRS 45
T -8

- ABNORMAL ECG -

12 Lead; Standard Placement

Unconfirmed Diagnosis



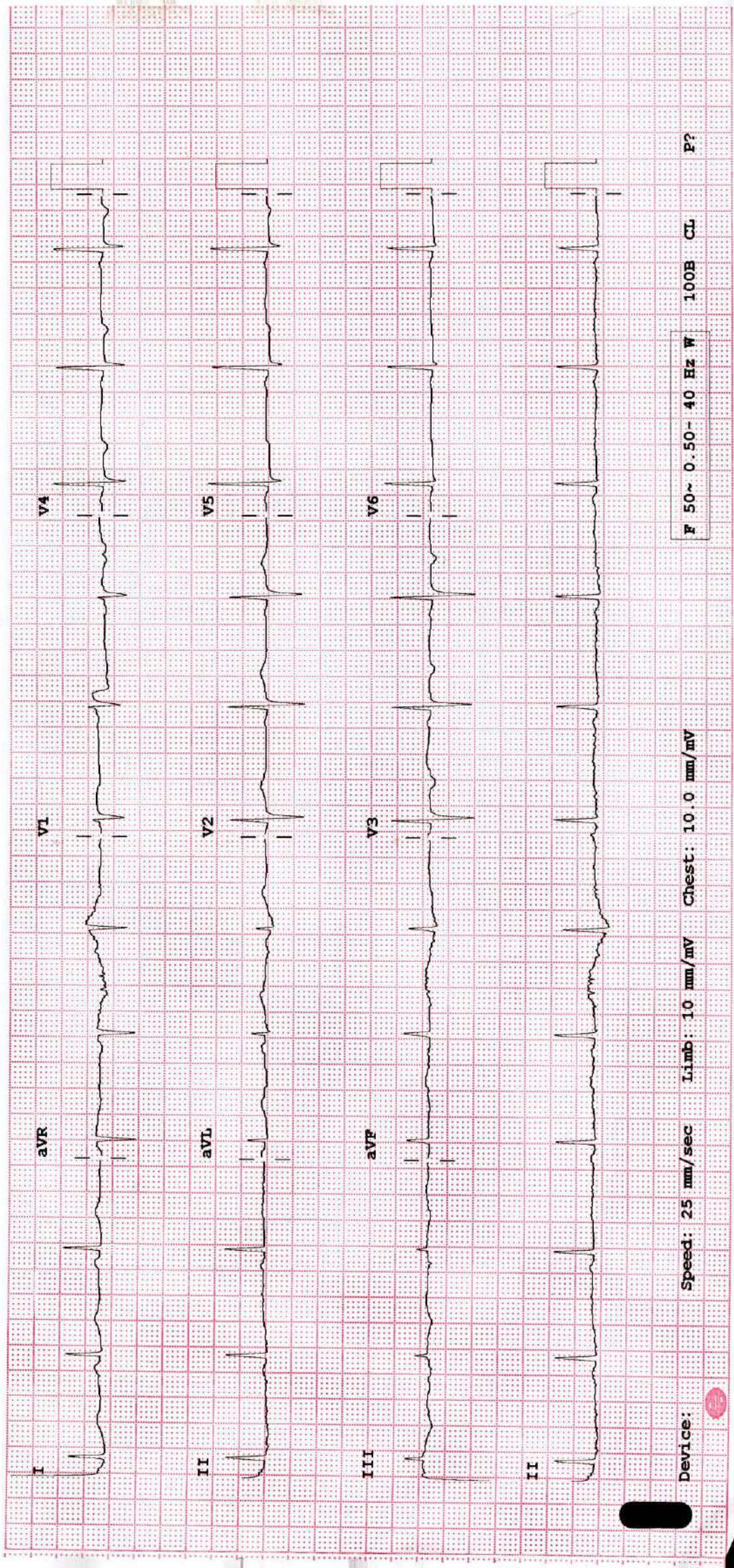

Device: Speed: 25 mm/sec Limb: 10 mm/mV Chest: 10.0 mm/mV

F 50~ 0.50~ 40 Hz W 100B CL

P?

2D ECHO CARDIOGRAPHY WITH COLOR DOPPLER


<i>Name</i>	: Mrs. Manisha Sinha	Date:- 28/09/2024
<i>Age / Sex</i>	: 49 Yrs / Female	NMU : 00002574
<i>Referred By</i>	: Health Check Up	

FINDINGS:

- No left ventricle regional wall motion abnormality.
- Normal left ventricle systolic function. LVEF = 60%.
- No left ventricle diastolic dysfunction.
- Trivial mitral regurgitation.
- No aortic regurgitation. No aortic stenosis.
- Trivial tricuspid regurgitation. No pulmonary hypertension. PASP = 25mm Hg.
- No left ventricle clot / vegetation / pericardial effusion.
- Intact IAS and IVS.
- Normal left atrium and left ventricle dimensions.
- Normal right atrium and right ventricle dimensions.
- Normal right ventricle systolic function. No hepatic congestion.

IMP:

- No RWMA.
- Trivial MR and TR. No PH.
- Normal LV and RV systolic function.



DR. RISHI BHARGAVA
MD DM CARDIOLOGY



M-MODE MEASUREMENTS:

LA	34	mm
AO root	29	mm
AO CUSP SEP	18	mm
LVID(s)	31	mm
LVID(d)	43	mm
IVS(d)	11	mm
LVPW(d)	10	mm
RVID(d)	29	mm
RA	31	mm
LVEF	60	%

	PEAK	MEAN	Vmax	Gradient of Regurgitation
MITRAL	N			Trivial
AORTIC	5			NIL
TRICUSPID	25			Trivial
PULMONERY	4.1			Nil



LABORATORY REPORT : BIOCHEMISTRY

Name	: Mrs. MANISHA SINHA	Age /Sex	: 49Y Y(s)/FEMALE
Bill Date	: 28-Sep-2024 08:56 AM	UMR No.	: 542409002574
Rec. Dt	: 28-Sep-2024 11:40 AM	Bill No.	: MCB54240907496
Rept. Dt	: 28-Sep-2024 05:46 PM	Result No	: RMI240924333
Ref By	: Dr. ER PHYSICIAN	Sample ID	: MCNMI6035784
Sample Type	: SERUM		

BUN(BLOOD UREA NITROGEN)

<u>Parameters</u>	<u>Result</u>	<u>Reference Range</u>	<u>Units</u>
BUN (Blood Urea Nitrogen.) <i>Calculated</i>	8	7 - 21.0	mg/dL

*** End Of Report ***


DR. MEHROTRA VISHAL
MD PATHOLOGY



LABORATORY REPORT : BIOCHEMISTRY

Name	: Mrs. MANISHA SINHA	Age /Sex	: 49Y Y(s)/FEMALE
Bill Date	: 28-Sep-2024 08:56 AM	UMR No.	: 542409002574
Rec. Dt	: 28-Sep-2024 11:40 AM	Bill No.	: MCB54240907496
Rept. Dt	: 28-Sep-2024 05:46 PM	Result No	: RMI240924334
Ref By	: Dr. ER PHYSICIAN	Sample ID	: MCNMI6035784
Sample Type	: SERUM		

SERUM CREATININE

<u>Parameters</u>	<u>Result</u>	<u>Reference Range</u>	<u>Units</u>
CREATININE <i>Jaffe</i>	0.64	0.6 - 1.2	mg/dL

*** End Of Report ***


DR. MEHROTRA VISHAL
MD PATHOLOGY



LABORATORY REPORT : BIOCHEMISTRY

Name	: Mrs. MANISHA SINHA	Age /Sex	: 49Y Y(s)/FEMALE
Bill Date	: 28-Sep-2024 08:56 AM	UMR No.	: 542409002574
Rec. Dt	: 28-Sep-2024 11:40 AM	Bill No.	: MCB54240907496
Rept. Dt	: 29-Sep-2024 10:14 AM	Result No	: RMI240924344
Ref By	: Dr. ER PHYSICIAN	Sample ID	: MCNMI6035791
Sample Type	: PLASMA		

FBS (FASTING BLOOD GLUCOSE WITH URINE GLUCOSE)

<u>Parameters</u>	<u>Result</u>	<u>Reference Range</u>	<u>Units</u>
FASTING BLOOD GLUCOSE <i>Hexokinase</i>	107 *	Normal Range : 70 - 99 Impaired Glucose tolerance : 100 -125 Diabetes Mellitus : >=126	mg/dL
FASTING URINE GLUCOSE	NIL		

*** End Of Report ***


DR. MEHROTRA VISHAL
MD PATHOLOGY



UNIT NO.04,BASEMENT, C/O MEDICOVER
HOSPITALS,PLOT NO.01,SECTOR
NO.10,KHARGHAR,PANVEL (RAIGAD ZONE 1
)MAHARASHTRA INDIA 410210 ., Navimumbai

LABORATORY REPORT : BIOCHEMISTRY

Name	: Mrs. MANISHA SINHA	Age /Sex	: 49Y Y(s)/FEMALE
Bill Date	: 28-Sep-2024 08:56 AM	UMR No.	: 542409002574
Rec. Dt	: 28-Sep-2024 11:40 AM	Bill No.	: MCB54240907496
Rept. Dt	: 28-Sep-2024 05:46 PM	Result No	: RMI240924335
Ref By	: Dr. ER PHYSICIAN	Sample ID	: MCNMI6035784
Sample Type	: SERUM		

LIPID PROFILE

<u>Parameters</u>	<u>Result</u>	<u>Reference Range</u>	<u>Units</u>
TOTAL CHOLESTEROL <i>Enzymatic colorimetric</i>	173	Desirable :: < 200 mg/dL Borderline High :: 200 - 239 mg/dL High risk : > 240 mg/dL	mg/dL
HDL CHOLESTEROL <i>Homogeneous enzymatic colorimetric</i>	36	Low :: < 40 mg/dL High :: > 60 mg/dL	mg/dL
LDL CHOLESTEROL <i>Direct-Enzymatic colorimetric</i>	102 *	Very High : - > 190 mg/dL Optimal : - < 100 mg/dL Near Optimal : 100 - 129 mg/dL High : 160 - 189 mg/dL Borderline High:130-159 mg/dl	mg/dL
VLDL <i>Calculation</i>	31 *	2 - 30 mg/dL	mg/dL
SERUM TRYGLYCERIDES <i>Enzymatic colorimetric</i>	155 *	< 150 mg/dL Borderline High : 150 - 199 mg/dL High : 200 - 499 mg/dL	mg/dL
CHO/HDL RATIO <i>Calculation</i>	4.81 *	Normal : - < 3.5 High Risk : - > 5.0	
LDL/HDL RATIO	2.83		

*** End Of Report ***


DR. MEHROTRA VISHAL
MD PATHOLOGY



UNIT NO.04,BASEMENT, C/O MEDICOVER
HOSPITALS,PLOT NO.01,SECTOR
NO.10,KHARGHAR,PANVEL (RAIGAD ZONE 1
)MAHARASHTRA INDIA 410210 ., Navimumbai

LABORATORY REPORT : BIOCHEMISTRY

Name	: Mrs. MANISHA SINHA	Age /Sex	: 49Y Y(s)/FEMALE
Bill Date	: 28-Sep-2024 08:56 AM	UMR No.	: 542409002574
Rec. Dt	: 28-Sep-2024 11:40 AM	Bill No.	: MCB54240907496
Rept. Dt	: 28-Sep-2024 02:44 PM	Result No	: RMI240924341
Ref By	: Dr. ER PHYSICIAN	Sample ID	: MCNMI6035788
Sample Type	: SERUM		

HBA1C (GLYCOSYLATED HAEMOGLOBIN)

<u>Parameters</u>	<u>Result</u>	<u>Reference Range</u>	<u>Units</u>
HBA1C HPLC	5.7	" Normal : < 5.7% Pre diabetic : 5.7 % - 6.5 % Diabetic : > 6.5 %	

*** End Of Report ***


DR. MEHROTRA VISHAL
MD PATHOLOGY




LABORATORY REPORT : BIOCHEMISTRY

Name	: Mrs. MANISHA SINHA	Age /Sex	: 49Y Y(s)/FEMALE
Bill Date	: 28-Sep-2024 08:56 AM	UMR No.	: 542409002574
Rec. Dt	: 28-Sep-2024 02:22 PM	Bill No.	: MCB54240907496
Rept. Dt	: 29-Sep-2024 10:14 AM	Result No	: RMI240925078
Ref By	: Dr. ER PHYSICIAN	Sample ID	: MCNMI6036177
Sample Type	:		

PLBS (POST LUNCH BLOOD SUGAR WITH URINE SUGAR)

<u>Parameters</u>	<u>Result</u>	<u>Reference Range</u>	<u>Units</u>
PLBS (POST LUNCH BLOOD GLUCOSE)	100		
URINE SUGAR	NIL		

*** End Of Report ***


DR. MEHROTRA VISHAL
MD PATHOLOGY



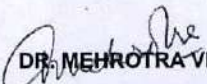

LABORATORY REPORT : BIOCHEMISTRY

Name	: Mrs. MANISHA SINHA	Age /Sex	: 49Y Y(s)/FEMALE
Bill Date	: 28-Sep-2024 08:56 AM	UMR No.	: 542409002574
Rec. Dt	: 28-Sep-2024 11:40 AM	Bill No.	: MCB54240907496
Rept. Dt	: 28-Sep-2024 04:46 PM	Result No	: RMI240924342
Ref By	: Dr. ER PHYSICIAN	Sample ID	: MCNMI6035789
Sample Type	: SERUM		

T3,T4 AND TSH

<u>Parameters</u>	<u>Result</u>	<u>Reference Range</u>	<u>Units</u>
T3 ECLIA	82.47	70 - 204	ng/dL
T4 ECLIA	7.21	5.1 - 14.1	ug/dL
TSH(THYROID STIMULATING HORMONE) ECLIA	2.88	0.270 - 4.20	uIU/mL

*** End Of Report ***


DR. MEHROTRA VISHAL
MD PATHOLOGY



LABORATORY REPORT : BIOCHEMISTRY

Name	: Mrs. MANISHA SINHA	Age /Sex	: 49Y Y(s)/FEMALE
Bill Date	: 28-Sep-2024 08:56 AM	UMR No.	: 542409002574
Rec. Dt	: 28-Sep-2024 11:40 AM	Bill No.	: MCB54240907496
Rept. Dt	: 28-Sep-2024 05:46 PM	Result No	: RMI240924336
Ref By	: Dr. ER PHYSICIAN	Sample ID	: MCNMI6035784
Sample Type	: SERUM		

LFT(LIVER FUNCTION TEST)

Parameters	Result	Reference Range	Units
TOTAL BILIRUBIN <i>DIAZO</i>	0.5	<1.2	mg/dL
DIRECT BILIRUBIN <i>DIAZO</i>	0.2	<=0.20	mg/dL
INDIRECT BILIRUBIN <i>Calculated</i>	0.3	<=1.0	mg/dL
SGPT (ALT) <i>UV without P5P</i>	18	<=33	U/L
SGOT (AST) <i>UV without P5P</i>	15	<= 32	U/L
ALKALINE PHOSPHATASE (ALP) <i>PNPP, AMP Buffer - IFCC Ref.</i>	154 *	35 - 105	U/L
TOTAL PROTEINS <i>Biuret method</i>	7.4	6.0 - 8.0 g/dL	g/dL
SERUM ALBUMIN <i>Bromcresol Green (BCG)</i>	4.6	3.5 - 5.2 g/dL	g/dL
GLOBULINS <i>Calculated</i>	2.8	2.5 - 3.5 g/dL	g/dL
A/G RATIO <i>Calculation</i>	1.6	1.2 - 2.5	
GAMMA GLUTAMYL TRANSFERASE(GGT) <i>G-glutamyl-carboxy-nitroanilide-IFCC</i>	17	6-42	U/L

Dr. Mehrotra Vishal
DR. MEHROTRA VISHAL
MD PATHOLOGY


UNIT NO.04,BASEMENT, C/O MEDICOVER
HOSPITALS,PLOT NO.01,SECTOR
NO.10,KHARGHAR,PANVEL (RAIGAD ZONE 1
)MAHARASHTRA INDIA 410210 ., Navimumbai

LABORATORY REPORT : BIOCHEMISTRY

Name	: Mrs. MANISHA SINHA	Age /Sex	: 49Y Y(s)/FEMALE
Bill Date	: 28-Sep-2024 08:56 AM	UMR No.	: 542409002574
Rec. Dt	: 28-Sep-2024 11:40 AM	Bill No.	: MCB54240907496
Rept. Dt	: 28-Sep-2024 05:46 PM	Result No	: RMI240924336
Ref By	: Dr. ER PHYSICIAN	Sample ID	: MCNMI6035784
Sample Type	: SERUM		

*** End Of Report ***


DR. MEHROTRA VISHAL
MD PATHOLOGY




LABORATORY REPORT : BIOCHEMISTRY

Name	: Mrs. MANISHA SINHA	Age /Sex	: 49Y Y(s)/FEMALE
Bill Date	: 28-Sep-2024 08:56 AM	UMR No.	: 542409002574
Rec. Dt	: 28-Sep-2024 11:40 AM	Bill No.	: MCB54240907496
Rept. Dt	: 28-Sep-2024 05:46 PM	Result No	: RMI240924337
Ref By	: Dr. ER PHYSICIAN	Sample ID	: MCNMI6035784
Sample Type	: SERUM		

SERUM URIC ACID

<u>Parameters</u>	<u>Result</u>	<u>Reference Range</u>	<u>Units</u>
SERUM URIC ACID <i>uricase</i>	3.4	2.4-5.7	mg/dL

*** End Of Report ***


DR. MEHROTRA VISHAL
MD PATHOLOGY



LABORATORY REPORT : CLINICAL PATHOLOGY

Name	: Mrs. MANISHA SINHA	Age /Sex	: 49Y Y(s)/FEMALE
Bill Date	: 28-Sep-2024 08:56 AM	UMR No.	: 542409002574
Rec. Dt	: 28-Sep-2024 11:06 AM	Bill No.	: MCB54240907496
Rept. Dt	: 28-Sep-2024 03:21 PM	Result No	: RMI240924338
Ref By	: Dr. ER PHYSICIAN	Sample ID	: MCNMI6035785
Sample Type	: URINE		

CUE(COMPLETE URINE EXAMINATION)

<u>Parameters</u>	<u>Result</u>	<u>Reference Range</u>	<u>Units</u>
-------------------	---------------	------------------------	--------------

PHYSICAL EXAMINATION

VOLUME	30 ml		ml
COLOUR	PALE YELLOW	PALE YELLOW	
APPEARANCE	CLEAR	CLEAR	

CHEMICAL EXAMINATION

DEPOSIT	ABSENT	ANSENT	
SPECIFIC GRAVITY <i>Bromthymol blue</i>	1.010	1.000 - 1.030	
PH <i>Bromthymol blue</i>	5.0	5.0 - 8.0	
PROTEIN <i>Tetra-bromophenol blue/Heat coagulation test</i>	NIL	NIL (<15 mg/dL)	
GLUCOSE <i>Glucose oxidase Peroxidase/Benedict?s test</i>	NIL	NIL (<25 mg/dL)	
UROBILINOGEN <i>Diazonium salt</i>	NIL	NIL	

Neeta Shrivastava

Dr Neeta Shrivastava
MBBS, MD, DNB (MICROBIOLOGY)



LABORATORY REPORT : CLINICAL PATHOLOGY

Name	: Mrs. MANISHA SINHA	Age /Sex	: 49Y Y(s)/FEMALE
Bill Date	: 28-Sep-2024 08:56 AM	UMR No.	: 542409002574
Rec. Dt	: 28-Sep-2024 11:06 AM	Bill No.	: MCB54240907496
Rept. Dt	: 28-Sep-2024 03:21 PM	Result No	: RMI240924338
Ref By	: Dr. ER PHYSICIAN	Sample ID	: MCNMI6035785
Sample Type	: URINE		

KETONE NIL NIL (<5 mg/dL)
Sodium nitroprusside/Rothera's test.

BILIRUBIN NIL NEGATIVE
Dipstick/Fouchets test

BILE SALT NIL NEGATIVE
Hays sulphur powder

BILE PIGMENT NIL NEGATIVE
Fouchet test

NITRITE NIL NEGATIVE
Sulfanilic acid

LEUCOCYTE ESTERASE NIL NEGATIVE

MICROSCOPIC EXAMINATION

PUS CELLS 1-2 0 - 5 /hpf

EPITHELIAL CELLS 1-2 0 - 5 hpf

RBC NIL 0 - 5 /hpf

CAST NIL NIL
Microscopy examination

CRYSTALS NIL NIL



Dr Neeta Shrivastava
MBBS, MD, DNB (MICROBIOLOGY)



UNIT NO.04,BASEMENT, C/O MEDICOVER
HOSPITALS,PLOT NO.01,SECTOR
NO.10,KHARGHAR,PANVEL (RAIGAD ZONE 1
)MAHARASHTRA INDIA 410210 ., Navimumbai

LABORATORY REPORT : CLINICAL PATHOLOGY

Name	: Mrs. MANISHA SINHA	Age /Sex	: 49Y Y(s)/FEMALE
Bill Date	: 28-Sep-2024 08:56 AM	UMR No.	: 542409002574
Rec. Dt	: 28-Sep-2024 11:06 AM	Bill No.	: MCB54240907496
Rept. Dt	: 28-Sep-2024 03:21 PM	Result No	: RMI240924338
Ref By	: Dr. ER PHYSICIAN	Sample ID	: MCNMI6035785
Sample Type	: URINE		

BACTERIA NIL
Microscopic examination

YEAST NIL
Microscopic examination

AMORPHOUS DEPOSITS NIL
Microscopic examination

MUCUS THREAD NIL
Microscopic examination

NOTE

*** End Of Report ***



Dr Neeta Shrivastava
MBBS, MD, DNB (MICROBIOLOGY)



LABORATORY REPORT : BLOOD BANK

Name	: Mrs. MANISHA SINHA	Age /Sex	: 49Y Y(s)/FEMALE
Bill Date	: 28-Sep-2024 08:56 AM	UMR No.	: 542409002574
Rec. Dt	: 28-Sep-2024 11:40 AM	Bill No.	: MCB54240907496
Rept. Dt	: 28-Sep-2024 03:04 PM	Result No	: RMI240924343
Ref By	: Dr. ER PHYSICIAN	Sample ID	: MCNMI6035790
Sample Type	: WHOLE BLOOD		

BLOOD GROUPING AND RH

<u>Parameters</u>	<u>Result</u>	<u>Reference Range</u>	<u>Units</u>
BLOOD GROUP <i>Automated microcolumn gel method</i>	O		
RH TYPE	POSITIVE		

INTERPRETATION

1. If Rh is Du positive it is best considered as Rh negative as recipient and Rh positive as donor. Proper Cross matching is recommended before transfusion.
2. In case of forward and reverse grouping discrepancy, clinical correlation and repeat sample analysis is recommended.
3. For Infants below 6 months only forward grouping is performed.
4. A sub-grouping is recommended after the age of 6 months.

*** End Of Report ***


DR. MEHROTRA VISHAL
MD PATHOLOGY



LABORATORY REPORT : HAEMATOLOGY

Name	: Mrs. MANISHA SINHA	Age /Sex	: 49Y Y(s)/FEMALE
Bill Date	: 28-Sep-2024 08:56 AM	UMR No.	: 542409002574
Rec. Dt	: 28-Sep-2024 11:40 AM	Bill No.	: MCB54240907496
Rept. Dt	: 28-Sep-2024 01:29 PM	Result No	: RMI240924339
Ref By	: Dr. ER PHYSICIAN	Sample ID	: MCNMI6035786
Sample Type	: WHOLE BLOOD		

ESR

<u>Parameters</u>	<u>Result</u>	<u>Reference Range</u>	<u>Units</u>
ESR MODIFIED WESTERGRENS METHOD	10	0 - 20	mm/1st hour

*** End Of Report ***


DR. MEHROTRA VISHAL
MD PATHOLOGY


LABORATORY REPORT : HAEMATOLOGY

Name	: Mrs. MANISHA SINHA	Age /Sex	: 49Y Y(s)/FEMALE
Bill Date	: 28-Sep-2024 08:56 AM	UMR No.	: 542409002574
Rec. Dt	: 28-Sep-2024 11:40 AM	Bill No.	: MCB54240907496
Rept. Dt	: 28-Sep-2024 01:21 PM	Result No	: RMI240924340
Ref By	: Dr. ER PHYSICIAN	Sample ID	: MCNMI6035787
Sample Type	: WHOLE BLOOD		

CBP(COMPLETE BLOOD PICTURE)

Parameters	Result	Reference Range	Units
R B C COUNT <i>Electrical Impedance</i>	4.21	3.8-4.8	10 ¹² /L
HEMOGLOBIN <i>Photometric</i>	12.3	12.0 - 15.0	gms/dL
PCV/HCT <i>Calculated</i>	39.2	36 - 46	%
MCV <i>Calculated</i>	93.2	83 - 101	fl
MCH <i>Calculated</i>	29.3	27 - 32	pg
MCHC <i>Calculated</i>	31.5	31 - 37	g/dL
RDW(cv)	15.0 *	11.6 - 14.0 %	%
TLC (TOTAL LEUCOCYTE COUNT) <i>Impedance</i>	5.97	4.0 - 10.0	10 ³ /μl
<u>DIFFERENTIAL COUNT</u>			
NEUTROPHILS <i>DHSS/Microscopy</i>	57	40 - 80 %	
LYMPHOCYTES <i>DHSS/Microscopy</i>	34	20 - 40 %	


DR. MEHROTRA VISHAL
MD PATHOLOGY


LABORATORY REPORT : HAEMATOLOGY

Name	: Mrs. MANISHA SINHA	Age /Sex	: 49Y Y(s)/FEMALE
Bill Date	: 28-Sep-2024 08:56 AM	UMR No.	: 542409002574
Rec. Dt	: 28-Sep-2024 11:40 AM	Bill No.	: MCB54240907496
Rept. Dt	: 28-Sep-2024 01:21 PM	Result No	: RMI240924340
Ref By	: Dr. ER PHYSICIAN	Sample ID	: MCNMI6035787
Sample Type	: WHOLE BLOOD		

MONOCYTES <i>DHSS/Microscopy</i>	05	02 - 10 %	
EOSINOPHILS <i>DHSS/Microscopy</i>	04	00 - 06 %	
BASOPHILS <i>DHSS/Microscopy</i>	00	00 - 01 %	
PLATELET COUNT <i>Electrical Impedance</i>	218	150 - 400 $10^3/\mu\text{L}$	$10^3/\mu\text{L}$

*** End Of Report ***


DR. MEHROTRA VISHAL
MD PATHOLOGY