

Name : Mr. Rahul Rajendra Sharma

Age : 41Y 4M 27D

UHID : CWAN.0000137899

Address : Kondhwa Bk Pune Maharashtra INDIA 411048

sex : Male



CWAN.0000137899

Plan : ARCOFEMI MEDIWHEEL PMC CREDIT PAN  
INDIA OP AGREEMENT

OP No: CWANOPV239720

Bill No: CWAN-OCR-52048

Date: Sep 12th, 2024, 8:56 AM

Sno.	Service Type/Service Name	Department	
1	ARCOFEMI - MEDIWHEEL - PMC PACK D - PAN INDIA - FY2324		
<del>1</del>	<del>HEMOGRAM + PERIPHERAL SMEAR</del>	Haematology	<input type="checkbox"/>
<del>2</del>	<del>PERIPHERAL SMEAR</del>	Haematology	<input type="checkbox"/>
3	STOOL ROUTINE EXAMINATION <i>SKIP</i>	Clinical Pathology	<input type="checkbox"/>
<del>4</del>	<del>ECG</del> <i>IN 10:17 AM - 10:23</i>	Cardiology	<input type="checkbox"/>
<del>5</del>	<del>X-RAY CHEST PA</del>	X Ray Radiology	<input type="checkbox"/>
<del>6</del>	<del>COMPLETE URINE EXAMINATION</del>	Clinical Pathology	<input type="checkbox"/>
<del>7</del>	<del>OPHTHAL BY GENERAL PHYSICIAN</del>	Consultation	<input type="checkbox"/>
<del>8</del>	<del>CHOLESTEROL - SERUM / PLASMA</del>	Biochemistry	<input type="checkbox"/>
9	FITNESS BY GENERAL PHYSICIAN	Consultation	<input type="checkbox"/>
<del>10</del>	<del>ALANINE AMINOTRANSFERASE (ALT/SGPT), SERUM</del>	Biochemistry	<input type="checkbox"/>
<del>11</del>	<del>BLOOD GROUP ABO AND RH FACTOR</del>	Blood Bank	<input type="checkbox"/>
<del>12</del>	<del>CREATININE, SERUM</del>	Biochemistry	<input type="checkbox"/>
<del>13</del>	<del>GLUCOSE, FASTING</del>	Biochemistry	<input type="checkbox"/>
<del>14</del>	<del>UREA - SERUM / PLASMA</del>	Biochemistry	<input type="checkbox"/>

Ht - 175 cm

Ht - 76.5

BP - 130/80



## CERTIFICATE OF MEDICAL FITNESS

This is to certify that I have conducted the clinical examination

of Mr. Rahul R. Sharma on 13/9/2024

After reviewing the medical history and on clinical examination it has been found that he/she is

	Tick
<ul style="list-style-type: none"><li>• Medically Fit</li></ul>	<input type="checkbox"/>
<ul style="list-style-type: none"><li>• Fit with restrictions/recommendations</li></ul> <p>Though following restrictions have been revealed, in my opinion, these are not impediments to the job.</p> <p>1. <u>Increase in Cholesterol levels</u></p> <p>2. ....</p> <p>3. ....</p> <p>However the employee should follow the advice/medication that has been communicated to him/her.</p> <p>Review after _____</p>	<input checked="" type="checkbox"/>
<ul style="list-style-type: none"><li>• Currently Unfit. Review after _____ recommended</li></ul>	<input type="checkbox"/>
<ul style="list-style-type: none"><li>• Unfit</li></ul>	<input type="checkbox"/>

Dr. Mushfiya  
Medical Officer  
The Apollo Clinic, (Location)

*This certificate is not meant for medico-legal purposes*

**DR. MUSHFIYA BAHRAINWALA**  
M.B.B.S  
Reg. No.: 47527  
Apollo Clinic Wanowarie  
NIBM Road, Kondi wa.

Date : 9/12/2024 Department : General Physician  
 Patient Name : Mr. Rahul Rajendra Sharma Doctor : Dr. MUSHFIYA BAHRAINWALA  
 UHID : CWAN.0000137899 Registration No. : 2020010062  
 Age / Gender : 41Yrs 4Mths 27Days / Male Qualification : MBBS and PG in Hospital Management

Consultation Timing : 8:57 AM

Height : 175 cm.	Weight : 76.5 kg.	BMI :	Waist Circum :
Temp :	Pulse :	Resp :	B.P : 130/80 mmHg

General Examination / Allergies History

Pres. - D.M.


Clinical Diagnosis & Management Plan

For PNC

No Cas. at the moment

OK:- CVS  
 CVS  
 Resp. NAD  
 Abcd

Plays & Reports



Follow up date:

Doctor Signature

GE MAC1200 ST SHARMA, RAHUL 000137899, APOLLO CLINIC WANOWRIE  
Male, 41 Years (16.04.1983)

HR 73 bpm

*wal*  
*ml*

DR. MUSHFIYA BAHRAINWALA  
M.B.B.S  
Reg. No.: 47527  
Apollo Clinic Wanowarie  
NIBM Road, Kondhwa.

Interpretation:  
normal ECG

Measurement Results:  
 QRS : 94 ms  
 QT/QTcB : 380 / 419 ms  
 PR : 138 ms  
 P : 110 ms  
 RR/PP : 822 / 810 ms  
 P/QRS/T : 60/ 60/ 30 degrees  
 QTd/QTcBD : 56 / 62 ms  
 Sokolow : 2.4 mV  
 NK : 10

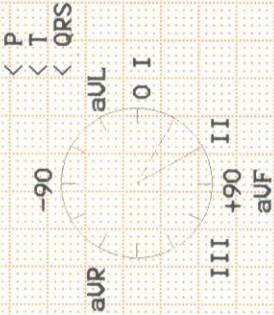

Unconfirmed report.

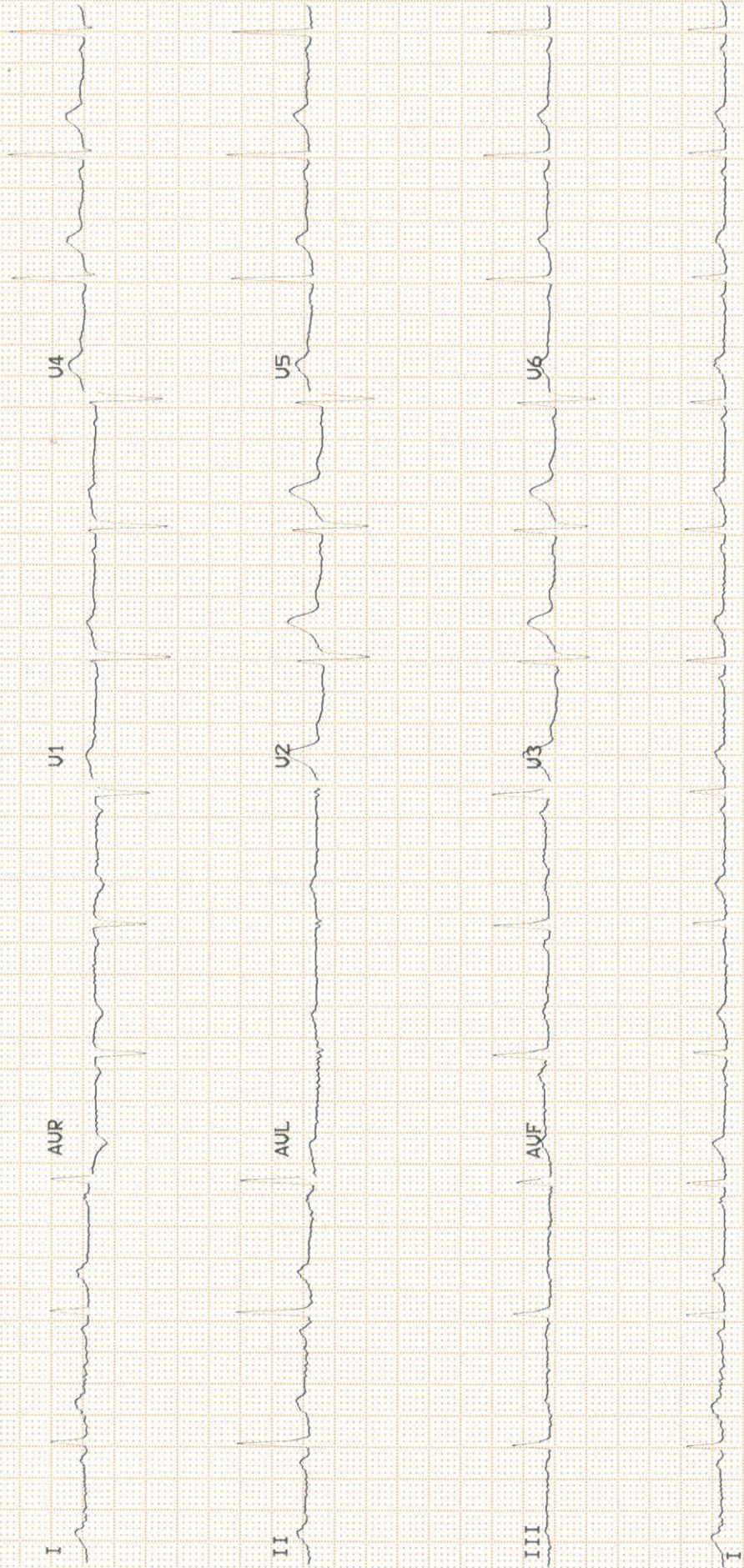

**The Apollo Clinic**

Wanowrie  
Pune-411048

PATIENT NAME :- Mr. Rahul Sharma

DATE :- 12.09.24

AGE/SEX :- 41 / M

UHID : 137899

EYE CHECK UP

COMPLETE

PREMEDICAL/OTHER

	RIGHT EYE	LEFT EYE
Far Vision	6/6 ✓	6/6 ✓
Near Vision	N/6 ✓	N/6 ✓
Anterior Segment Pupil	NORMAL ✓	NORMAL ✓
Fundus	NORMAL	NORMAL
Colour Vision	NORMAL ✓	NORMAL ✓
Iop	NORMAL ✓	NORMAL ✓
Family History/Medical History	NO	NO

IMPRESSION:- Both Eyes Normal

Advice :-

Ophthalmologist

Patient Name : Mr. Rahul Rajendra Sharma Age : 41Yrs 4Mths 27Days  
UHID : CWAN.0000137899 OP Visit No. : CWANOPV239720  
Printed On : 12-09-2024 11:29 AM Advised/Pres Doctor : --  
Department : Radiology Qualification : --  
Referred By : Self Registration No. : --  
Employee Id : 9920144559

**DEPARTMENT OF RADIOLOGY**

Both lung fields and hila are normal .

No obvious active pleuro-parenchymal lesion seen .

Both costophrenic and cardiophrenic angles are clear .

Cardiac shadow is normal.


Both diaphragms are normal in position and contour .

Thoracic wall and soft tissues appear normal.

**CONCLUSION :**

No obvious abnormality seen.

---End Of The Report---



Dr. SHAAZ AHMED KHAN  
MBBS,DMRE  
2008/06/2464  
Radiology