



**DEPARTMENT OF LABORATORY**

NAVI MUMBAI

<b>Patient Name</b> : Mr. ADITYA KUMAR ANUJ	<b>Age / Gender</b> : 39 Y(s)/Male
<b>Bill No/ UMR No</b> : NMBC59262/NMU0046036	<b>Referred By</b> : Dr. DMO
<b>Received Dt</b> : 01-Mar-24 12:37 pm	<b>Report Date</b> : 01-Mar-24 05:10 pm

**FINAL REPORT**

<u>Parameters</u>	<u>Specimen</u>	<u>Result</u>	<u>Biological Reference Intervals</u>	<u>Method</u>
<b>CUE(COMPLETE URINE EXAMINATION)</b>				
<b><u>PHYSICAL EXAMINATION</u></b>				
<b>VOLUME</b>	Urine	20 ML		
<b>COLOUR APPEARANCE</b>		PALE YELLOW	PALE YELLOW	
<b>DEPOSIT</b>		SLIGHTLY HAZY	CLEAR	
<b>CHEMICAL EXAMINATION</b>		ABSENT	ABSENT	
<b>SPECIFIC GRAVITY</b>	Urine	1.015	1.000 - 1.030	Dipstick
<b>PH</b>		6.0	5.0 - 8.0	Dipstick
<b>PROTEIN</b>		NEGATIVE	NEGATIVE	Dipstick/Heat coagulation test
<b>GLUCOSE</b>		ABSENT	ABSENT	Dipstick/Benedict's test
<b>UROBILINOGEN</b>		NORMAL	NORMAL	Dipstick
<b>KETONE</b>		NEGATIVE	NEGATIVE	Dipstick/Rothera's Nitroprusside test.
<b>BLOOD</b>		NEGATIVE	NEGATIVE	Dipstick/Microscopy
<b>BILIRUBIN</b>		NEGATIVE	NEGATIVE	Dipstick/Fouchet's test
<b>BILE SALT</b>		NEGATIVE	NEGATIVE	Hay's sulphur powder test
<b>BILE PIGMENT</b>		NEGATIVE	NEGATIVE	Fouchet test
<b>NITRITE</b>		NEGATIVE	NEGATIVE	Dipstick
<b>LEUCOCYTE ESTERASE</b>		NEGATIVE	NEGATIVE	
<b><u>MICROSCOPIC EXAMINATION</u></b>				
<b>PUS CELLS</b>	Urine	2-3	0 - 5 /hpf	MICROSCOPIC EXAMINATION
<b>RBC</b>		NIL	0 - 5 /hpf	MICROSCOPIC EXAMINATION
<b>EPITHELIAL CELLS</b>		1-2	0 - 5 /hpf	MICROSCOPIC EXAMINATION
<b>CRYSTALS</b>		NIL	NIL	MICROSCOPIC EXAMINATION
<b>CASTS</b>		NIL	NIL	MICROSCOPIC EXAMINATION
<b>BACTERIA</b>		ABSENT		MICROSCOPIC EXAMINATION
<b>YEAST</b>		ABSENT		MICROSCOPIC EXAMINATION
<b>AMORPHOUS DEPOSITS</b>		ABSENT		MICROSCOPIC EXAMINATION
<b>SPERMATOZOA</b>				MICROSCOPIC EXAMINATION
<b>MUCUS THREAD</b>		ABSENT		MICROSCOPIC EXAMINATION





# MEDICOVER HOSPITALS

## DEPARTMENT OF LABORATORY

NAVI MUMBAI

<b>Patient Name</b> : Mr. ADITYA KUMAR ANUJ	<b>Age / Gender</b> : 39 Y(s)/Male
<b>Bill No/ UMR No</b> : NMBC59262/NMU0046036	<b>Referred By</b> : Dr. DMO
<b>Received Dt</b> : 01-Mar-24 12:37 pm	<b>Report Date</b> : 01-Mar-24 05:10 pm

**Parameters**  
**NOTE**

**Specimen**

**Result**

**Biological Reference In Method**

Microscopic examination of urine is carried out on centrifuged urinary sediment.

\*\*\* End Of Report \*\*\*





**DEPARTMENT OF LABORATORY**

NAVI MUMBAI

<b>Patient Name</b> : Mr. ADITYA KUMAR ANUJ	<b>Age / Gender</b> : 39 Y(s)/Male
<b>Bill No/ UMR No</b> : NMBC59262/NMU0046036	<b>Referred By</b> : Dr. DMO
<b>Received Dt</b> : 01-Mar-24 12:37 pm	<b>Report Date</b> : 01-Mar-24 02:37 pm

**FINAL REPORT**

**Parameter**                      **Specimen**                      **Result Values**                      **Biological Reference**                      **Method**

**COMPLETE BLOOD COUNT**

**RBC**

R B C COUNT	Blood	5.08	4.5 - 5.5 10 <sup>6</sup> /μL
HEMOGLOBIN		15.3	13.0 - 17.0 g/dl
PCV/HCT		45.2	40 - 50 % 36 - 46 %
MCV		89	83 - 101 fl 83 - 101 fl
MCH		30.2	27 - 32 pg
MCHC		33.9	31.5 - 34.5 g/dL
RDW(cv)		11.8	11.6 - 14.0 %

**PLATELETS**

PLATELET COUNT	Blood	284	150 - 400 10 <sup>3</sup> /μL
MPV		8.6	7.5 - 11.5 fl

**WBC**

TC (TOTAL LEUCOCYTE COUNT)	Blood	7.1	4.0 - 11.0 10 <sup>3</sup> /μl
----------------------------	-------	-----	--------------------------------

**DIFFERENTIAL COUNT**

NEUTROPHILS	Blood	38	40 - 80 %
LYMPHOCYTES		46	20 - 40 %
MONOCYTES		06	02 - 10 %
EOSINOPHILS		10	00 - 06 %
BASOPHILS		00	00 - 01 %

<b>ESR</b>	CITRATED BLOOD	10	0 - 10 mm/1st hour	WESTERGREN'S METHOD
------------	----------------	----	--------------------	---------------------

\*\*\* End Of Report \*\*\*





**DEPARTMENT OF LABORATORY**

NAVI MUMBAI

<b>Patient Name</b> : Mr. ADITYA KUMAR ANUJ	<b>Age / Gender</b> : 39 Y(s)/Male
<b>Bill No/ UMR No</b> : NMBC59262/NMU0046036	<b>Referred By</b> : Dr. DMO
<b>Received Dt</b> : 01-Mar-24 12:37 pm	<b>Report Date</b> : 01-Mar-24 02:33 pm

**FINAL REPORT**

<u>Parameters</u>	<u>Specimen</u>	<u>Result</u>	<u>Biological Reference Intervals</u>	<u>Method</u>
<b>HBA1C (GLYCOSYLATED HAEMOGLOBIN)</b>				
HBA1C		5.6	< 5.7 Normal Prediabetic 5.7 - 6.4 & >=6.5 Diabetic %	TINIA
MPG(Mean Plasma Glucose)		114	Excellent Control : 90 - 120 mg/dL Good Control : 121 - 150 mg/dL	
<b>T3,T4 AND TSH</b>				
T3		87.84	70 - 204 ng/dL	Method : ECLIA
T4		6.68	5.1 - 14.1 ug/dL	Method : ECLIA
TSH(THYROID STIMULATING HORMONE)		3.98	0.270 - 4.20 uIU/mL	Method : ECLIA
<b>SERUM CREATININE</b>				
CREATININE		1.24	0.8 - 1.3 mg/dl	Method : jaffe
<b>BUN / CREATININE RATIO</b>				
BUN (Blood Urea Nitrogen.)		11	7.0 - 21.0 mg/dL	Calculated
SERUM CREATININE		1.24	0.8 - 1.3 mg/dL	
BUN / CREATININE RATIO		8.9	10 - 20	
<b>LFT(LIVER FUNCTION TEST)</b>				
TOTAL BILIRUBIN		0.5	< 1.2 mg/dL	Method : Diazo Method
DIRECT BILIRUBIN		0.1	<= 0.20 mg/dL	Method: Diazo Method
INDIRECT BILIRUBIN		0.4	<= 1.0 mg/dL	
SGPT (ALT)		22	<= 41 U/L	Method : UV without P5P
SGOT (AST)		18	<= 40 U/L	Method : UV without P5P
ALKALINE PHOSPHATASE (ALP)		42	40 - 129 U/L 35 - 105 U/L	Method : PNPP, AMP Buffer - IFCC Ref.
TOTAL PROTEINS		7.9	6.0 - 8.0 g/dL	Method : Biuret method
SERUM ALBUMIN		4.3	3.5 - 5.2 g/dL	
GLOBULINS		3.6	2.5 - 3.5 g/dL	
A/G RATIO		1.19	1.2 - 2.5	
GAMMA GLUTAMYL TRANSFERASE(GGT)		19	10 - 71 U/L	Method : G-glutamyl-carboxy-nitr oanilide - IFCC Ref.
<b>BUN(BLOOD UREA NITROGEN)</b>				
BUN (Blood Urea Nitrogen.)		11	7.0 - 21.0 mg/dL	Calculated





# MEDICOVER HOSPITALS

## DEPARTMENT OF LABORATORY

NAVI MUMBAI

**Patient Name** : Mr. ADITYA KUMAR ANUJ **Age / Gender** : 39 Y(s)/Male  
**Bill No/ UMR No** : NMBC59262/NMU0046036 **Referred By** : Dr. DMO  
**Received Dt** : 01-Mar-24 12:37 pm **Report Date** : 01-Mar-24 03:16 pm

Parameter	Specimen	Result Values	Biological Reference	Method
<b>TOTAL PROTEIN</b>				
TOTAL PROTEINS		7.9	6.0 - 8.0 g/dL	Method : Biuret method
<b>LIPID PROFILE</b>				
TOTAL CHOLESTEROL		217	Desirable : : < 200 mg/dL Borderline High : : 200 - 239 mg/dL High risk : > 240 mg/dL	METHOD : Enzymatic colorimetric
HDL CHOLESTEROL		38	Low : : < 40 mg/dL High : : > 60 mg/dL	Homogeneous enzymatic colorimetric
LDL CHOLESTEROL		150	Optimal : - < 100 mg/dL Near Optimal : 100 - 129 mg/dL Borderline High : 130 - 159 mg/dL High : 160 - 189 mg/dL Very High : - > 190 mg/dL	Direct-Enzymatic colorimetric
VLDL		37		
SERUM TRYGLYCERIDES		183	< 150 mg/dL Borderline High : 150 - 199 mg/dL High : 200 - 499 mg/dL	METHOD: Enzymatic colorimetric
CHO/HDL RATIO		5.71	Normal : - < 3.5 High Risk : - > 5.0	
LDL/HDL RATIO		3.95		
SERUM URIC ACID		6.3	3.4 - 7.0 mg/dL	uricase
<b>FBS (FASTING BLOOD GLUCOSE WITH URINE GLUCOSE)</b>				
FASTING BLOOD GLUCOSE		95	Normal Range : 70 - 99 mg/dL	Hexokinase
FASTING URINE SUGAR		NIL		

\*\*\* End Of Report \*\*\*

*Amehotra*

Lab Incharge

Dr. VISHAL MEHROTRA, MD Pathology  
 Head of Laboratory Services

Verified By : : 022633

Test results related only to the item tested.

No part of the report can be reproduced without written permission of the laboratory.



Rate 73 . Sinus rhythm.....normal P axis, V-rate 50- 99  
 . Nonspecific intraventricular conduction delay.....QRSd >115ms, not LBBB/RBBB  
 PR 156 . ST elev, probable normal early repol pattern.....ST elevation, age<55  
 QRSD 127  
 QT 380  
 QTc 419

--AXIS--

P 22  
 QRS 62  
 T 29

- ABNORMAL ECG -

12 Lead; Standard Placement

Unconfirmed Diagnosis

*Asale*

Dr. Anuj A. Sathe  
 DM Cardiology, MD (Med), MBBS  
 Consultant Interventional Cardiologist  
 Reg No 2005/03/1862





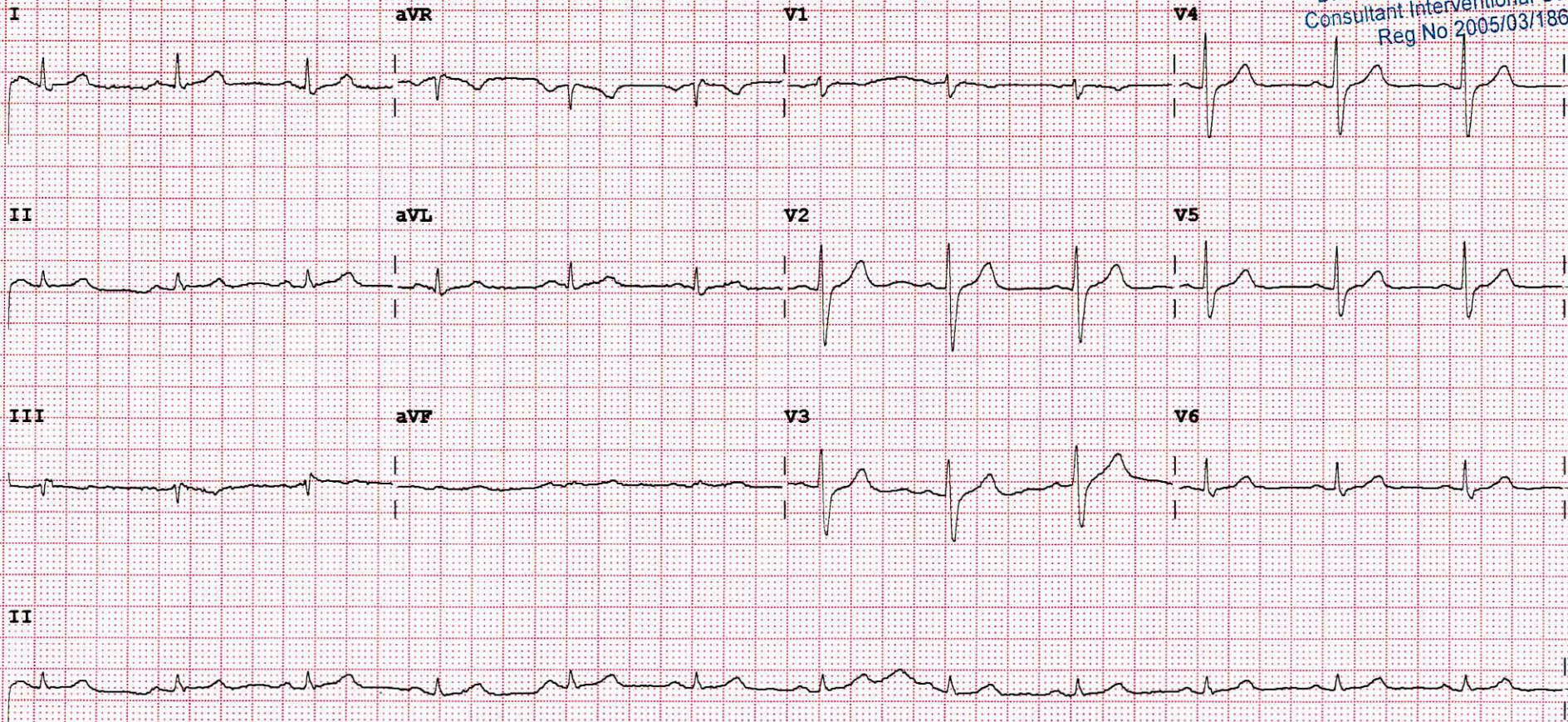

**MEDICOVER**  
HOSPITALS

NAVI MUMBAI

## 2D ECHO CARDIOGRAPHY WITH COLOUR DOPPLER

**Name** : Mr. Aditya Anuj

**Date**:-01/03/2024

**Age / Sex** : 39 Yrs / male

**UMR No.** 0046034

**Referred By** : Health Check up

### FINDINGS:

- No left ventricle regional wall motion abnormality.
- Normal left ventricle systolic function. LVEF = 60%.
- No left ventricle diastolic dysfunction.
- Trivial mitral regurgitation.
- No aortic regurgitation. No aortic stenosis.
- Trivial tricuspid regurgitation. No pulmonary hypertension.  
PASP = 20 mm Hg.
- Intact IAS and IVS.
- No left ventricle clot / vegetation / pericardial effusion.
- Normal right atrium and right ventricle dimensions.
- Normal left atrium and left ventricle dimensions.
- Normal right ventricle systolic function. No hepatic congestion.

### IMP:

- No RWMA.
- Trivial MR and TR. No PH.
- Normal LV and RV systolic function.

*AS*

**DR. ANUJ SATHE**  
**MD DM CARDIOLOGY**

**Dr. Anuj A. Sathe**  
DM Cardiology, MD (Med), MBBS  
Consultant Interventional Cardiologist  
Reg No 2005/03/1862





**MEDICOVER**  
HOSPITALS

NAVI MUMBAI

**M MODE MEASUREMENTS:**

LA	34	mm
AO root	29	mm
AO CUSP SEP	18	mm
LVID( s)	31	mm
LVID(d)	44	mm
IVS(d)	11	mm
LVPW(d)	10	mm
RVID(d)	29	mm
RA	32	mm
LVEF	60	%

	PEAK	MEAN	Vmax	Gradient of Regurgitation
MITRAL	N			Trivial
AORTIC	5.1			Nil
TRICUSPID	20			Trivial
PULMONERY	4.4			Nil





<b>Patient ID:</b>	NMU0046036	<b>Patient Name:</b>	ADITYA KUMAR ANUJ
<b>Age:</b>	39YRS	<b>Sex:</b>	M
<b>Accession Number:</b>		<b>Modality:</b>	US
<b>Referring Physician:</b>	DR. DMO	<b>Study:</b>	
<b>Study Date:</b>	01-Mar-2024		

### USG WHOLE ABDOMEN

LIVER is normal in size (14 cm), normal in shape and echotexture. No evidence of any focal lesion. The portal vein appears normal & shows normal hepatopetal flow. No evidence of intra-hepatic biliary duct dilatation.

Gall Bladder appears partially distended with normal wall thickness. There is no obvious calculus or pericholecystic collection or free fluid noted. CBD appears normal.

Visualised parts of head & body of pancreas appear normal. PD is not dilated.

SPLEEN is normal in size (11.4 cm) and echotexture. No focal lesion seen. SV is normal.

Both kidneys are normal in size, shape and echotexture with normal parenchymal reflectivity and maintained cortico-medullary differentiation. No hydronephrosis or calculi or mass seen.

Urinary Bladder is adequately distended; no e/o wall thickening or mass or calculi seen. Post-void residue is not significant.

PROSTATE is normal in size, shape & echotexture. It ms 12 gms.

Visualised bowel loops appear normal. There is no free fluid seen.

*NB:- This scan does not rule out all pathologies related to bowel and appendix.*

### IMPRESSION –

- **No significant abnormality detected.**

THIS REPORT IS NOT TO BE USED FOR MEDICOLEGAL PURPOSE. THE CONTENTS OF THIS REPORT REQUIRE CLINICAL CO-RELATION BEFORE ANY APPLICATION.



DR. ANUPKUMAR AGRAWAL  
Consultant & HOD Radiology  
MBBS, MD

Date: 01-Mar-2024 12:23:25

<b>Patient ID:</b>	<b>NMU0046036</b>	<b>Patient Name:</b>	<b>ADITYA KUMAR ANUJ</b>
<b>Age:</b>	<b>39 Years</b>	<b>Sex:</b>	<b>M</b>
<b>Accession Number:</b>	<b>NMBC</b>	<b>Modality:</b>	<b>DX</b>
<b>Referring Physician:</b>		<b>Study:</b>	<b>CHEST</b>
<b>Study Date:</b>	<b>01-Mar-2024</b>		

**X RAY CHEST PA VIEW**

Both lungs are clear.

The frontal cardiac dimensions are normal.

The pleural spaces are clear.

Both hilar shadows are normal in position and density.

No diaphragmatic abnormality is seen.

The soft tissues and bony thorax are normal.

**Impression:**

- **No significant abnormality is seen.**

  
**Dr. Sofiya I Modak**  
MBBS, MD Radiology  
Consultant Radiologist

Date: 01-Mar-2024 17:34:42

Aditya

01/03/2024



**MEDICOVER**  
HOSPITALS

NAVI MUMBAI

Routine ENT  
check up

no complaints

ENT - NATD

Clinically hearing normal

**Dr. Rajendra Waghela**  
M.B.B.S, MS ENT  
Consultant - ENT & Endoscopic Surgery  
Regd. No.: MMC 2009/09/3178





**MEDICOVER**  
HOSPITALS

NAVI MUMBAI

Aditya

O/E: pericoronitis  $\bar{e}$   $\frac{+}{8}$

Generalised Attrition -

Stains ++

Calculus +++

Lower anterior crowding.

Adv: complete Oral prophylaxis.



**Dr. Sayali Vasant Mandekar**  
MDS In Conservative Dentistry  
And Endodontics  
Reg. No. A-32634.





# DEPARTMENT OF OPHTHALMOLOGY

# MEDICOVER HOSPITALS

DATE: 01/03/24

PATIENT NAME: Mrs Aditya Akumar Anuj AGE / SEX: 39 / M

UMR NO: 25500046086

NAVI MUMBAI

	RE	LE
VA (DISTANCE)	6/6 <u>200</u>	6/6 <u>200</u>
VA (NEAR)	N6 <u>200</u>	N6 <u>200</u>
COLOUR VISION	<del>Normal</del> Partial Colourblind	<del>Normal</del> Partial Colourblind

*[Signature]*

		SPHERE	CYLINDER	AXIS	VA
MRx	O D (R)	-1.50	-0.50	30°	6/6, N6
	O S (L)	-2.00	-0.50	150°	6/6, N6

### HISTORY :

• Nil/O systemic illness (DM, HTN, Thyroid). • H/O using spectacles (Distance).  
 • Nil/O ocular trauma, Allergies & surgery.

### OCULAR FINDINGS :

(BE) - Ant seg WNL  
 (undilated) Disc < 0.2, FR ⊕  
 0.3, FR ⊕

### ADVICE:

Refresh Tears eld qid 1777 X 1 month.

*[Signature]*  
(DR. ANUSREE VANIKAR)



**MEDICAL HEALTH CHECK- UP ASSESMENT FORM**

NAME : Mr / Mrs Aditya-----

DATE: 1/3/2024

AGE : 39

SEX: Male / Female

NMU: NMU00046036

DOCTOR'S NAME: Health Package

TEMP :	<u>97</u> ° f	BP :	<u>100/60</u> mmHg
PULSE :	<u>78</u> b/m	HEIGHT :	<u>169</u> cm
RR :	<u>20</u> b/m	WEIGHT :	<u>82.5</u> kg
SPO2 :	<u>95</u> % R.A.	HGT:	<u>-</u>

REMARK: