

# DR. NETRAVALKAR'S ASHWINI PATHOLOGY LABORATORY

(For all Investigation in Histopathology, Cytopathology, Haematology, Clinical Pathology, Microbiology & Hormonal Chemistry)

Consultant Pathologist : **Dr. Prasad Netravalkar** MBBS, MD (Path) BOM

(HOME COLLECTION FACILITY AVAILABLE)

**Panaji** : 1st, Floor, Rizvi Sadan, Above Saroj Emporium, Near Inox Theatre, Opp. Municipal Market, Panaji.

Ph.: 2229142, 8407912840, 8390242524

E-mail: ashwinilabpanaji@gmail.com, drprasadnetravalkar@gmail.com

**Mapusa** : FS, Ramchandra Chambers, 1st Floor, Mapusa Clinic Road, Mapusa - Bardez, Goa. Ph.: 2252320, 2250709

**Sanquelim** : 1st floor, Shanta Commercial Complex, Sanquelim - Goa. Ph.: 2364524, 9119574524

Pt.No. : 47 240224

Pt.Name : Mr. Avkhale Snehal Jaiwant

Age : 35 Yrs. Sex : M

Ref. By : -

Date : 24-02-2024

Normal Range

## COMPLETE HEMOGRAM

Haemoglobin	: 15.1	g/dl	13.5 - 18 g/dl
W.B.C Count	: 5200	cells/ cu-mm	4000 - 11000 cells/ cu-mm
R.B.C Count	: 4.90	millions / cu-mm	4.5 - 6.5 millions / cu-mm
MCV	: 82.1	fl	80 - 96 fl
MCH	: 30.7	Pg	27 - 33 Pg
MCHC	: 37.4	%	32 - 37 %
PCV	: 40.3	%	40 - 54 %
Platelet Count	: 1.84	lakhs /cu mm	1.5 - 4.5 lakhs /cu mm
E.S.R (Westergren)	: 17	mm/hr	0 - 20 mm/hr

## DIFFERENTIAL COUNT

Stab Cells	: 03	%	1-5 %
Neutrophils	: 52	%	40 - 60 %
Lymphocytes	: 35	%	20 - 45 %
Eosinophils	: 03	%	1 - 6 %
Monocytes	: 07	%	0 - 10 %
Basophils	: 00	%	0 - 1 %
Abnormal Cells	: Nil		

## SMEAR EXAMINATION

RBC Morphology	: Normocytic , Normochromic
W.B.C Morphology	: Within Normal Limits
Platelets on Smear	: Adequate
Parasites	: Absent
Blood Group	: 'O' Rh Positive



Pathologist

**Dr. Prasad Netravalkar**  
MBBS, MD (Bom)  
GMC Reg. No. 1294

*We Care*

*All Diagnostic facilities under one roof in Panaji centre - Lab, ultrasound, X ray, ECG, TMT, ECHO*

# DR. NETRAVALKAR'S ASHWINI PATHOLOGY LABORATORY

(For all Investigation in Histopathology, Cytopathology, Haematology, Clinical Pathology, Microbiology & Hormonal Chemistry)

Consultant Pathologist : **Dr. Prasad Netravalkar** MBBS, MD (Path) BOM

(HOME COLLECTION FACILITY AVAILABLE)

**Panaji** : 1st, Floor, Rizvi Sadan, Above Saroj Emporium, Near Inox Theatre, Opp. Municipal Market, Panaji.

Ph.: 2229142, 8407912840, 8390242524

E-mail: ashwinilabpanaji@gmail.com, drprasadnetravalkar@gmail.com

**Mapusa** : F8, Ramchandra Chambers, 1st Floor, Mapusa Clinic Road, Mapusa - Bardez, Goa. Ph.: 2252320, 2250709

**Sanquelim** : 1st floor, Shanta Commercial Complex, Sanquelim - Goa. Ph.: 2364524, 9119574524

Pt.No. : 47 240224

Pt.Name : Mr. Avkhale Snehal Jaiwant

Age : 35 Yrs. Sex : M

Ref. By : -

Date : 24-02-2024

Normal Range

Fasting Blood Sugar : 104.0 mg/dl

70 - 110 mg/dl

## GLYCOSYLATED HAEMOGLOBIN IN BLOOD ( HPLC METHOD )

HbA1C : 5.50 %

Mean Blood Glucose : 112 mg %

INTERPRETATION:

HbA1c %

NORMAL

Below 6.5 %

GOOD DIABETIC CONTROL

6.5 % - 7.5 %

FAIR CONTROL

7.5 % - 8.0 %

UNSATISFACTORY CONTROL

8.0 % - 10.0 %

POOR CONTROL

Above 10.0 %

Pathologist



**Dr. Prasad Netravalkar**  
MBBS, MD (Bom)  
GMC Reg. No. 1294

*We Care*

*All Diagnostic facilities under one roof in Panaji centre - Lab. ultrasound, X ray, ECG, TMT, ECHO*

# DR. NETRAVALKAR'S ASHWINI PATHOLOGY LABORATORY

(For all Investigation in Histopathology, Cytopathology, Haematology, Clinical Pathology, Microbiology & Hormonal Chemistry)

Consultant Pathologist : **Dr. Prasad Netravalkar** MBBS, MD (Path) BOM

(HOME COLLECTION FACILITY AVAILABLE)

**Panaji** : 1st, Floor, Rizvi Sadan, Above Saroj Emporium, Near Inox Theatre, Opp. Municipal Market, Panaji.  
Ph.: 2229142, 8407912840, 8390242524

E-mail: ashwinilabpanaji@gmail.com, drprasadnetravalkar@gmail.com

**Mapusa** : F8, Ramchandra Chambers, 1st Floor, Mapusa Clinic Road, Mapusa - Bardez, Goa. Ph.: 2252320, 2250709

**Sanquelim** : 1st floor, Shanta Commercial Complex, Sanquelim - Goa. Ph.: 2364524, 9119574524

Pt.No. : 47 240224

Pt.Name : Mr. Avkhale Snehal Jaiwant

Age : 35 Yrs. Sex : M

Ref. By : -

Date : 24-02-2024

Normal Range

## LIPID PROFILE

Total Cholesterol	: 219.0 mg/dl	130 - 220 mg/dl
S. Triglycerides	: 103.0 mg/dl	35 - 170 mg/dl
HDL Cholesterol	: 51.0 mg/dl	> 35 mg/dl
LDL Cholesterol	: 147 mg/dl	< 130 mg/dl
VLDL Cholesterol	: 21 mg/dl	Upto 35 mg/dl
TC/HDLC Ratio	: 4.3	< 4.5
LDLC/HDLC Ratio	: 2.9	2.5 - 3.5



Pathologist

**Dr. Prasad Netravalkar**  
MBBS, MD (Bom)  
GMC Reg. No. 1294

*We Care*

*All Diagnostic facilities under one roof in Panaji centre - Lab. ultrasound, X ray, ECG, TMT, ECHO*

# DR. NETRAVALKAR'S ASHWINI PATHOLOGY LABORATORY

(For all Investigation in Histopathology, Cytopathology, Haematology, Clinical Pathology, Microbiology & Hormonal Chemistry)

Consultant Pathologist **Dr. Prasad Netravalkar** MBBS, MD (Path) BOM

(HOME COLLECTION FACILITY AVAILABLE)

**Panaji** : 1st, Floor, Rizvi Sadan, Above Saroj Emporium, Near Inox Theatre, Opp. Municipal Market, Panaji.  
**Ph.:** 2229142, 8407912840, 8390242524

**E-mail:** ashwinilabpanaji@gmail.com, drprasadnetravalkar@gmail.com

**Mapusa** : F8, Ramchandra Chambers, 1st Floor, Mapusa Clinic Road, Mapusa - Bardez, Goa. **Ph.:** 2252320, 2250709

**Sanquelim** : 1st floor, Shanta Commercial Complex, Sanquelim - Goa. **Ph.:** 2364524, 9119574524

Pt.No. : 47 240224

Pt.Name : Mr. Avkhale Snehal Jaiwant

Age : 35 Yrs. Sex : M

Ref. By : -

Date : 24-02-2024

Normal Range

## LIVER FUNCTION TEST

S. Bilirubin (Total)	: 0.53	mg/dl	0 - 1 mg/dl
S. Bilirubin (Direct)	: 0.20	mg/dl	0 - 0.25 mg/dl
S. Bilirubin (Indirect)	: 0.33	mg/dl	0 - 0.75 mg/dl
S.G.O.T	: 22.0	U/L	0 - 42 U/L
S.G.P.T	: 24.0	U/L	0 - 42 U/L
S. Alkaline Phosphatase	: 95.0	IU/L	15 - 112 IU/L
GGTP	: 23.0	U/L	11-43 U/L
Total Proteins	: 6.84	g/dl	6.0 - 10.0 g/dl
S. Albumin	: 4.01	gm%	3.2 - 5.5 gm%
S. Globulin	: 2.8	g/dl	2.3 - 3.5 g/dl
A/G Ratio	: 1.4 : 1		

Pathologist



**Dr. Prasad Netravalkar**  
MBBS, MD (Bom)  
GMC Reg. No. 1294

*We Care*

*All Diagnostic facilities under one roof in Panaji centre - Lab, ultrasound, X ray, ECG, TMT, ECHO*

# DR. NETRAVALKAR'S ASHWINI PATHOLOGY LABORATORY

(For all Investigation in Histopathology, Cytopathology, Haematology, Clinical Pathology, Microbiology & Hormonal Chemistry)

Consultant Pathologist : **Dr. Prasad Netravalkar** MBBS, MD (Path) BOM

(HOME COLLECTION FACILITY AVAILABLE)

**Panaji** : 1st, Floor, Rizvi Sadan, Above Saroj Emporium, Near Inox Theatre, Opp. Municipal Market, Panaji.  
Ph.: 2229142, 8407912840, 8390242524

E-mail: ashwinilabpanaji@gmail.com, drprasadnetravalkar@gmail.com

**Mapusa** : F8, Ramchandra Chambers, 1st Floor, Mapusa Clinic Road, Mapusa - Bardez, Goa. Ph.: 2252320, 2250709

**Sanquelim** : 1st floor, Shanta Commercial Complex, Sanquelim - Goa. Ph.: 2364524, 9119574524

Pt.No. : 47 240224

Pt.Name : Mr. Avkhale Snehal Jaiwant

Age : 35 Yrs. Sex : M

Ref. By : -

Date : 24-02-2024

Normal Range

## KIDNEY FUNCTION TESTS

Blood Urea	: 28.0 mg/dl	15 - 40 mg/dl
S. Creatinine	: 0.85 mg/dl	0.7 - 1.4 mg/dl
S. Uric Acid.	: 3.80 mg/dl	2.5-7.5 mg/dl
S. Sodium	: 139.6 mEq/L	135 - 155 mEq/L
S. Potassium	: 4.18 mEq/L	3.5 - 5.5 mEq/L
S. Chlorides	: 100.9 mEq/L	99 - 108 mEq/L



Pathologist



**Dr. Prasad Netravalkar**  
MBBS, MD (Bom)  
GMC Reg. No. 1294

*We Care*

*All Diagnostic facilities under one roof in Panaji centre - Lab. ultrasound, X ray, ECG, TMT, ECHO*



# DR. NETRAVALKAR'S ASHWINI PATHOLOGY LABORATORY

(For all investigation in Histopathology, Cytopathology, Haematology, Clinical Pathology, Microbiology & Hormonal Chemistry)  
Consultant Pathologist **Dr. Prasad Netravalkar** MBBS, MD (Path) BOM

(HOME COLLECTION FACILITY AVAILABLE)

**Panaji** : 1st. Floor, Rizvi Sadan, Above Saroj Emporium, Near Inox Theatre, Opp. Municipal Market, Panaji.  
Ph.: 2229142, 8407912840, 8390242524

E-mail: ashwinilabpanaji@gmail.com, drprasadnetravalkar@gmail.com

**Mapusa** : F8, Ramchandra Chambers, 1st Floor, Mapusa Clinic Road, Mapusa - Bardez, Goa. Ph.: 2252320, 2250709

**Sanquelim** : 1st floor, Shanta Commercial Complex, Sanquelim - Goa. Ph.: 2364524, 9119574524

Pt.No. : 47 240224

Pt.Name : Mr. Avkhale Snehal Jaiwant

Age : 35 Yrs. Sex : M

Ref. By : -

Date : 24-02-2024

## EXAMINATION OF URINE

### PHYSICAL EXAMINATION

Quantity : 20 ml  
Colour : Pale Yellow  
Appearance : Slightly Hazy  
pH : 6.5  
Specific Gravity : 1.010

### CHEMICAL EXAMINATION

Proteins : Absent  
Glucose : Absent  
Ketone Bodies : Absent  
Bile Salts : Absent  
Bile Pigments : Absent  
Occult Blood : Negative  
Urobilinogen : Normal

### MICROSCOPIC EXAMINATION [As per hpf]

Epithelial Cells : Occasional /hpf  
Pus Cells : 5 - 6 /hpf  
Red Blood Cells : Absent  
Casts : Absent  
Crystals : Absent



Pathologist



**Dr. Prasad Netravalkar**  
MBBS, MD (Bom)  
GMC Reg. No. 1294

*We Care*

*All Diagnostic facilities under one roof in Panaji centre - Lab. ultrasound, X ray, ECG, TMT, ECHO*

# DR. NETRAVALKAR'S ASHWINI PATHOLOGY LABORATORY

(For all investigation in Histopathology, Cytopathology, Haematology, Clinical Pathology, Microbiology & Hormonal Chemistry)

Consultant Pathologist : **Dr. Prasad Netravalkar** MBBS, MD (Path) BOM

(HOME COLLECTION FACILITY AVAILABLE)

**Panaji** : 1st. Floor, Rizvi Sadan, Above Saroj Emporium, Near Inox Theatre, Opp. Municipal Market, Panaji.  
Ph.: 2229142, 8407912840, 8390242524

E-mail : ashwinilabpanaji@gmail.com, drprasadnetravalkar@gmail.com

**Mapusa** : F8, Ramchandra Chambers, 1st Floor, Mapusa Clinic Road, Mapusa - Bardez, Goa. Ph.: 2252320, 2250709

**Sanquelim** : 1st floor, Shanta Commercial Complex, Sanquelim - Goa. Ph.: 2364524, 9067292714

**Patient Name** : MR. AUKHALE SNEHAL JAIWANT

**Referral** : SELF

**Age / Gender** : 35 / Male

**Reporting Time** : Feb 24, 2024, 01:27 p.m.

**Patient ID** : 30918

**Sample ID** :



**Source** : DIRECT

Test Description	Value(s)	Reference Range	Unit
<b>Thyroid Profile</b>			
T3 (Total) Method : Serum ECL	1.86	1.30 - 3.10	nmol/l
T4 (Total)* Method : Serum ECL	100.4	66.0 - 181.0	nmol/l
TSH(Ultrasensitive)* Method : Serum ECL	2.58	0.270 - 4.20	uIU/ml

\*\*END OF REPORT\*\*



**Pathologist**

**Dr. Prasad Netravalkar**  
MBBS, MD (Bom)  
GMC Reg. No. 1294

Page 1 of 1

*We Care*

*All Diagnostic facilities under one roof in Panaji centre - Lab, ultrasound, X ray, ECG, TMT, ECHO*



Google

**Panaji, Goa, India**  
**B 165, New Municipal Market, Panaji, Goa 403001, India**  
**Lat 15.498495°**  
**Long 73.822384°**  
**24/02/24 08:43 AM GMT +05:30**



# CERTIFICATE OF MEDICAL FITNESS

This is to certify that I have conducted the clinical examination

of Akhale Jaiwant on 24/2/24

After reviewing the medical history and on clinical examination it has been found that he/she is

• Medically Fit

• Fit with restrictions/recommendations

Though following restrictions have been revealed, in my opinion, these are not impediments to the job.

1.....

2.....

3.....

However the employee should follow the advice/medication that has been communicated to him/her.

Review after \_\_\_\_\_

• Currently Unfit.

Review after \_\_\_\_\_ recommended

• Unfit



Dr.   
Medical Officer  
The Apollo Clinic, (Location)

*This certificate is not meant for medico-legal purposes*

MER- MEDICAL EXAMINATION REPORT

Date of Examination	24/2/24		
NAME	Akhate Jaiwant		
AGE	25	Gender	male
HEIGHT(cm)	178	WEIGHT (kg)	60kg
B.P.	120/80 mmHg		
ECG	normal		
X Ray	normal		
Vision Checkup	Color Vision : normal		
	Far Vision Ratio : 6/6		
	Near Vision Ratio : 6/6		
Present Ailments	-NO-		
Details of Past ailments (If Any)	-NO-		
Comments / Advice : She /He is Physically Fit	He is Physically Fit		

  
Signature with Stamp of Medical Ex

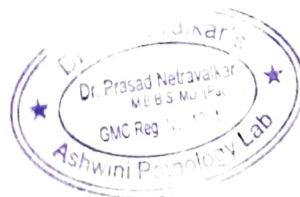



201,202,203, Rizvi Sadan, 2nd Floor, Near Municipal Market, Next to Vaidya Hospital, Panaji - Goa.  
Tel.: 0832 2238122 | Email : drashanetravalkar@gmail.com

NAME: MR.SNEHAL AVKHALE  
AGE: 35/YRS  
REF BY: DR.SELF

DATE: 24/02/2024  
SEX: M

**X-RAY CHEST--- PA VIEW**

*Prominent bronchovascular markings are seen. Otherwise lung fields are clear.*

*Both costophrenic angles are clear.*

*Cardiac size is normal*

*Both domes of diaphragm are normal.*

*Rib cage is normal.*

**IMPRESSION :** ? Bronchitis .

With regards,



DR.ASHADEVI NETRAVALKAR, MD  
RADIOLOGIST

DR. ASHADEVI NETRAVALKAR  
MBBS., MD, AFIH  
Consultant Radiologist  
2nd Floor, Rizvi Sadan, Panaji  
Tel: 0832-2238122 | 0832-2238122



# Dr. Netravalkar's Imaging Centre

Dr. Ashadevi Netravalkar

MBBS., MD, AFIH

Consultant Radiologist & Sonologist

Name : Snehal Aukhale  
Age : 35 M/F M Date : 24.02.24  
Investigation : ECG  
Ref. by Dr. : \_\_\_\_\_

201,202,203, Rizvi Sadan, 2nd Floor, Near Municipal Market,  
Next to Vaidya Hospital, Panaji - Goa.

Tel.: 0832 2238122 | Email : drashanetravalkar@gmail.com

Timing : 8.00 am to 1.00 pm | 4.00 pm to 7.00 pm

ID: 4302 14-02-2024 16:25:57

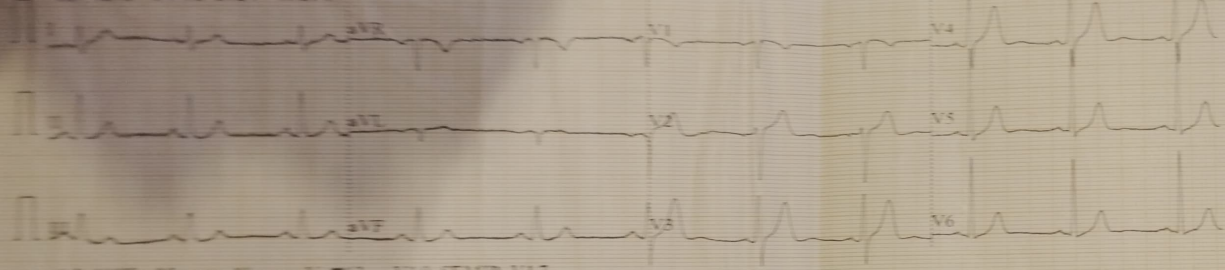

U.S. 250Hz 25mm/s 10mm/mV V10 SEMP V1.7

ID: 4302

Male  
 37 years  
 68 kg

*Handwritten signature*

HR	64	bpm
P	103	ms
PR	145	ms
QRS	96	ms
QT/QTc	402/373	ms
PRST	1279/54	
RV5RV1	2.065/1.651	mV

*ECG is normal*

*Handwritten signature*  
 24/02/24



DR. SIGN.