



MC-3480

Name : Mrs. ALIVIA DAS  
UHID : AHLG2.0000026427 / APHCAH12491  
SIN \ LRN : 120501479 \ 120501486 \ 120501481 \ 9221817  
Specimen : Serum  
Ref Doctor : Dr. Prabin Kumar Saikia

Age : 28Yr 4Mth 5Days Gender : Female

W/BNo/RefNo : AHC



Collected on : 28-JAN-2023 10:54:49 AM

Received on : 28-JAN-2023 11:56:28 AM

Reported on

: 28-JAN-2023 03:55:41 PM

MediWheel Full Body Health Check up-Female below 40Yrs

TEST NAME	RESULT	BIOLOGICAL REFERENCE INTERVALS	UNITS
TOTAL T3: TRI IODOTHYRONINE - SERUM (Eclia)	2.1	Healthy Adults Euthyroid:1.3-3.1	nmol/L
TOTAL T4: THYROXINE - SERUM (Eclia)	120	Healthy Adults Euthyroid: 66-181	nmol/L
TSH: THYROID STIMULATING HORMONE - SERUM (Eclia)	2.77	Healthy Adults Euthyroid: 0.270-4.20	uIU/mL
ALT(SGPT) - SERUM / PLASMA (UV With P5P-IFCC)	54	Healthy Females:14-59 U/L	U/L
ALBUMIN - SERUM (Brom Cresol Green)	4.1	Healthy Adults-3.5-5.2	g/dL
GLOBULIN-SERUM(Calculated)	3.7 *	Healthy Adults: 1.8 - 3.6	
ALBUMIN:GLOBULIN-SERUM(RATIO)(Calculated)	1.1 *	Healthy Adults : 3.4 - 5.0 G/dl	
ALKALINE PHOSPHATASE - SERUM/PLASMA PNPP,AMP Buffer-IFCC	75	Healthy Adults:40-150	U/L
AST (SGOT) - SERUM (UV With P5P-IFCC)	27	Healthy Adults:15 - 37	U/L
BILIRUBIN, TOTAL - SERUM (Modified Doumas Ref. method/Jendrassik & Grof.)	0.6	Healthy Adults:<=1.0	mg/dL
CHOLESTEROL - SERUM / PLASMA (Cholesterol Oxidase)	110	Desirable:<200	mg/dL

CONSULTANTS

Page 1 of 3

DR. I. KALITA, MD

DR. T. SARMA, DCP

DR. P. GOSWAMI, MD

DR. M. SAIKIA, MD(BIOCHEMISTRY)

DR. A. VERMA, DCP

DR. M. BARMAN, MD

DR. D.J. LAHON, MD (MICRO)

DR. M. SARMA, MD (MICRO)

\* The results relate to sample tested only. Partial reproduction of reports is prohibited.

**NAME :** Mrs. ALIVIA DAS      **Age :** 28Yr 4Mth 5Days      **Gender :** Female  
**ID :** AHLG2.0000026427 / APHCAH12491      **W/BNo/RefNo :** AHC  
**MRN \ LRN :** 120501479 \ 120501486 \ 120501481 \ 9221817  
**Specimen :** Serum  
**Ref Doctor :** Dr. Prabin Kumar Saikia



**Collected on :** 28-JAN-2023 10:54:49 AM      **Received on :** 28-JAN-2023 11:56:28 AM      **Reported on :** 28-JAN-2023 03:55:41 PM

<b>GGTP: GAMMA GLUTAMYL TRANSPEPTIDASE - SERUM</b> (L-gamma-glutamyl-3-carboxy-4-nitrilide)	<b>28</b>	Borderline:200 - 240 High Risk:>=240 Healthy Women:5 - 55	U/L
<b>GLUCOSE -PLASMA (FASTING)</b> (Hexokinase)	<b>81</b>	Non-Diabetic: <=100 Pre-Diabetic: 100-125 Diabetic: >=126	mg/dL
<b>FASTING (Hexokinase)</b>			
<b>HDL CHOLESTEROL - SERUM / PLASMA</b> (Direct Measurement)	<b>48</b>	Low: <40 High: >=60	mg/dL
<b>TOTAL CHOLESTEROL/HDL CHOLESTEROL</b> RATIO(Calculated)	<b>2.3</b>	Desirable :< 4.5	
<b>LDL CHOLESTEROL - SERUM / PLASMA (DIRECT LDL)</b> (Homogenous Method)	<b>53</b>	Optimal:<100 Near Optimal:100-129 Borderline High:130-159 High:160-189 Very High:>=190	mg/dL
<b>PROTEIN, TOTAL - SERUM</b> (Biuret)	<b>7.8</b>	Healthy Adults:6.4-8.3	mg/dl
<b>TRIGLYCERIDES - SERUM</b> (Glycerol Phosphate Oxidase)	<b>124</b>	Normal : <150 Borderline High :150-199 High : 200-499 Very High : >=500	mg/dL

**CONSULTANTS**

Page 2 of 3

DR. I. KALITA, MD

DR. T. SARMA, DCP

DR. P. GOSWAMI, MD

DR. M. SAIKIA, MD(BIOCHEMISTRY)

DR. A. VERMA, DCP

DR. M. BARMAN, MD

DR. D.J. LAHON, MD (MICRO)

DR. M. SARMA, MD (MICRO)

\* The results relate to sample tested only. Partial reproduction of reports is prohibited.



Age : 28Yr 4Mth 5Days Gender : Female  
 : Mrs. ALIVIA DAS  
 : AHLG2.0000026427 / APHCAH12491 W/BNo/RefNo : AHC  
 N \ LRN : 120501479 \ 120501486 \ 120501481 \ 9221817  
 Specimen : Serum  
 Ref Doctor : Dr. Prabin Kumar Saikia



Collected on : 28-JAN-2023 10:54:49 AM Received on : 28-JAN-2023 11:56:28 AM Reported on : 28-JAN-2023 03:55:41 PM

UREA - SERUM (Enzymatic,Urease-GLDH) (Urease)	22	<50 years:15-40	mg/dL
URIC ACID - SERUM (Modified Uricase)	3.6	Healthy Women:2.6 - 6.0	mg/dL
VLDL CHOLESTEROL - SERUM CALCULATED.	24.8	Desirable:<30	
BILIRUBIN CONJUGATED (DIRECT) - SERUM (Jendrassik & Grof)	0.2	Healthy Adults:0.0-0.5	mg/dL
CREATININE - SERUM JAFFE METHOD	0.68	Healthy Women: 0.57 - 1.11	mg/dL
GLUCOSE - PLASMA (POST PRANDIAL) (Hexokinase)	77	Normal: <140 Pre-Diabetic: 140-199 Diabetic :->=200	mg/dL

Report Status:Final

KINDLY CORRELATE RESULTS WITH CLINICAL FINDINGS.



\* END OF REPORT \*

CHECKED BY 1078452  
1078701

Printed On : 29-JAN-2023 12:05:02 PM

*Indrajit Kalita*

DR. INDRAJIT KALITA, MD  
REDG NO:12852-AMC  
CONSULTANT PATHOLOGY

**CONSULTANTS**

Page 3 of 3

DR. I. KALITA, MD

DR. T. SARMA, DCP

DR. P. GOSWAMI, MD

DR. M. SAIKIA, MD(BIOCHEMISTRY)

DR. A. VERMA, DCP

DR. M. BARMAN, MD

DR. D.J. LAHON, MD (MICRO)

DR. M. SARMA, MD (MICRO)

\* The results relate to sample tested only. Partial reproduction of reports is prohibited.

**MR. AELIVIA DAS**      Age : 28Yr 4Mth 5Days      Gender : Female  
 AHLG2.0000026427 / APHCAH12491      W/BNo/RefNo : AHC  
 N ILRN : 120501483 \ 120501480 \ 9221817  
 Specimen : Whole Blood ( EDTA )  
 Ref Doctor : Dr. Prabin Kumar Saikia



Collected on : 28-JAN-2023 10:54:49 AM      Received on : 28-JAN-2023 11:51:54 AM      Reported on : 28-JAN-2023 12:33:28 PM

**MediWheel Full Body Health Check up-Female below 40Yrs**

TEST NAME	RESULT	BIOLOGICAL REFERENCE INTERVALS	UNITS
<b>HEMOGRAM(CBC+ESR+RECTIC+PS)</b>			
Hemoglobin	13.5	12.0 - 15.0	g/dl
RBC COUNT	4.51	3.8 - 4.8	Million/ul
MCV	90	82.0 - 92.0	fl
MCH	29.9	26.0 - 32.0	pg
MCHC	33.3	31.0 - 36.0	g/dl
RDW-CV	13.2	11.6 - 14	%
RETICULOCYTE COUNT	2.64 *	Healthy Adult :-0.5-2.5%	%
Platelet Count	216	150 - 400	10 <sup>3</sup> /mm <sup>3</sup>
TLC/WBC Count	6.78	4.0 - 11.0	10 <sup>3</sup> /mm <sup>3</sup>
<b>Differential Count</b>			
Neutrophils	60.7	40 - 70	%
Lymphocytes	35	20 - 40	%
Eosinophils	1.8	1 - 6	%
Monocytes	2.2	2 - 10	%
Basophils	0.3	0 - 2	%
<b>PERIPHERAL SMEAR</b>			
RBC:	Normocytic & normochromic		
WBC:	Total and Differential counts are within normal limits		
Platelets:	Adequate on the smear		
Hemoparasites	No hemoparasites		
PACKED CELL VOLUME [PCV]	40.6	36 - 46	%
URINE- BENCE JONES PROTEINS	Negative		
URINE ROUTINE (CUE)	Negative		
Color,:	Pale yellow	Pale Yellow/amber	
Transparency:	Clear	Clear	
Specific Gravity(Strip Method)	1.015 *	1.016 - 1.026	
pH(Strip Method+ Ph Paper)	6.0	4.6 - 8	
Glucose:(Benedicts+Strip Method)	Negative	Negative	

**CONSULTANTS**

DR. I. KALITA, MD      DR. T. SARMA, DCP      Page 1 of 2      DR. P. GOSWAMI, MD      DR. M. SAIKIA, MD(BIOCHEMISTRY)  
 DR. A. VERMA, DCP      DR. M. BARMAN, MD      DR. D.J. LAHON, MD (MICRO)      DR. M. SARMA, MD (MICRO)

\* The results relate to sample tested only. Partial reproduction of reports is prohibited.



MC-3480

**Age :** 28Yr 4Mth 5Days      **Gender :** Female  
**W/BN/RefNo :** AHC  
**Ref Doctor :** Dr. Prabin Kumar Saikia  
**Specimen :** Whole Blood ( EDTA )  
**MRN :** 120501483 \ 120501480 \ 9221817  
**APHLG2.0000026427 / APHCAH12491**



**Collected on :** 28-JAN-2023 10:54:49 AM      **Received on :** 28-JAN-2023 11:51:54 AM      **Reported on :** 28-JAN-2023 12:33:28 PM

Protein :(Strip+Heat Method)	Negative	Negative
<b>DEPOSITS:(Microscopy)</b>		
RBC	Not Detected.	Upto 3 Cells/hpf
WBC/Pus Cells	1-2/HPF	Upto to 5 Cells/hpf
Squamous epithelial cells	0-1/HPF	Up to 20
Casts:(Microscopy)	Not Detected	Absent /lpf
Crystals:	Not Detected	Absent /lpf
Nitrite	Negative	Negative
<b>URINE SUGAR</b>	Not Detected.	
Report Status:Final		

KINDLY CORRELATE RESULTS WITH CLINICAL FINDINGS.

\* END OF REPORT \*



CHECKED BY : 1078450

DR. TRIDIB SARMA, D.C.P  
CONSULTANT PATHOLOGIST

Printed On : 29-JAN-2023 12:05:29 PM

**CONSULTANTS**

- DR. I. KALITA, MD
- DR. T. SARMA, DCP
- DR. P. GOSWAMI, MD
- DR. M. SAIKIA, MD(BIOCHEMISTRY)
- DR. A. VERMA, DCP
- DR. M. BARMAN, MD
- DR. D.J. LAHON, MD (MICRO)
- DR. M. SARMA, MD (MICRO)

\* The results relate to sample tested only. Partial reproduction of reports is prohibited.



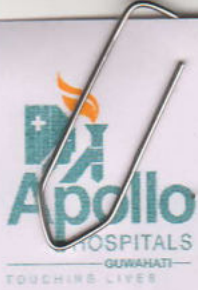

# APOLLO HOSPITALS GUWAHATI

Unit : International Hospital  
(A unit of Assam Hospitals Ltd.)

## DEPARTMENT OF RADIOLOGY & IMAGING

Division of Computerised Radiography & IITV, DEXA, Computed Tomography & MRI

Patient ID:	0000026427	Patient Name:	ALIVIA DAS
Age:	28 Years	Sex:	F
Accession Number:		Modality:	US
Study Date:	28-Jan-2023	Study:	W/A
Referring Physician:	DR P KR SAIKIA		

### USG OF WHOLE ABDOMEN

#### **LIVER**

The liver is normal in size with homogenous mid level parenchymal echotexture. No focal lesion is seen. The intrahepatic portal and hepatic venous system are normal. The intrahepatic bile ducts are not dilated.

#### **GALL BLADDER**

The gall bladder is normally distended and shows smooth contour. There is no obvious echoreflexive calculus in the gall-bladder. GB wall thickness is within normal limit.

#### **CBD**

The CBD is normal in course and calibre. No obvious luminal pathology in visualized portion.

#### **SPLEEN**

The spleen is normal in size and echotexture. No focal lesion is noted.

#### **PANCREAS**

The pancreas is normal in size and echotexture. No focal lesion is seen. Pancreatic duct is not dilated.

#### **KIDNEYS**

Both the kidneys are normal in size, shape, position and echotexture. Cortico-medullary differentiation is maintained. No evidence of calculi or calyceal dilatation on either side. Ureters are not dilated.

Right kidney measures – 96 mm                      Left kidney measures – 100 mm

#### **URINARY BLADDER**

The urinary bladder is normal in capacity and contour. The wall is not thickened. No intraluminal calculus or mass is seen.

#### **UTERUS**

The uterus is normal in size and is anteverted in position. The midline endometrial echo is normal. The myometrium shows homogenous echotexture. No focal myometrial lesion is seen. Cervix appears normal.

#### **ADNEXAE**

Both the ovaries are mildly bulky. There are multiple peripherally located immature follicles in both ovaries with echogenic stroma. No dominant follicle is seen.

No ascites or lymphadenopathy is seen.

### Impression:

- **Bilateral PCO pattern**
- **Rest of organs imaged are within normal limits.**

Date: 28-Jan-2023 10:57:24

S Hazarika, MD R. Baruah, DMRD P. Hatimota, MD R. Sarmah, MD A. Agarwal, MD S Boruah, MD M. Gohain, MD, S. Choudhury, MD  
*Discrepancy or transcription error if detected should be sent for correction*

APOLLO HOSPITALS GHY  
RG BARUAH ROAD  
GUWAHATI

Station  
Telephone:

## EXERCISE STRESS TEST REPORT

Patient Name: MRS. ALIVIA, DAS  
Patient ID: 23309  
Height:  
Weight:

DOB: 23.09.1994  
Age: 28yrs  
Gender: Female  
Race: Indian

Study Date: 28.01.2023  
Test Type: --  
Protocol: BRUCE

Referring Physician: --  
Attending Physician: --  
Technician: --

Medications:  
--

Medical History:  
--

Reason for Exercise Test:  
--

### Exercise Test Summary

Phase Name	Stage Name	Time in Stage	Speed (km/h)	Grade (%)	HR (bpm)	BP (mmHg)	Comment
PRETEST	SUPINE	01:11	0.00	0.00	115	120/80	
	STANDING	00:13	0.00	0.00	117		
	HYPERV.	00:02	0.00	0.00	116		
EXERCISE	WARM-UP	00:08	0.90	0.00	107		
	STAGE 1	03:00	2.70	10.00	136	120/80	
	STAGE 2	03:00	4.00	12.00	169	140/80	
	STAGE 3	02:01	5.50	14.00	187	150/86	
RECOVERY		04:04	0.00	0.00	116	120/80	

The patient exercised according to the BRUCE for 8:00 min:s, achieving a work level of Max. METS: 10.20. The resting heart rate of 87 bpm rose to a maximal heart rate of 187 bpm. This value represents 97 % of the maximal, age-predicted heart rate. The resting blood pressure of 120/80 mmHg, rose to a maximum blood pressure of 150/86 mmHg. The exercise test was stopped due to Target heart rate achieved.

### Interpretation

Summary: Resting ECG: normal.  
Functional Capacity: normal.  
HR Response to Exercise: appropriate.  
BP Response to Exercise: normal resting BP - appropriate response.  
Chest Pain: none.  
Arrhythmias: none.  
ST Changes: none.  
Overall impression: Normal stress test.

### Conclusions

TMT IS NEGATIVE FOR INDUCIBLE MYOCARDIAL ISCHEAMIA.

DR. MONTREVEE BARUAH  
MBBS, PGDC,  
Jr. Consultant Cardiologist  
Apollo Hospitals, Guwahati  
Unit: International Hospital

**DEPARTMENT OF RADIOLOGY & IMAGING**

Division of Colour Doppler & Ultrasonography

Patient ID:	AHLG20000026427	Patient Name:	ALIVIA DAS
Age:	28 Years	Sex:	F
Accession Number:	28120239482940	Modality:	DX
Study Date:	28-Jan-2023	Study:	Chest PA
Referring Physician:	Dr.PRABIN KUMAR SAIKIA		

**CHEST PA VIEW**

- No active parenchymal lesion is seen in the lung fields.
- Hilar shadows are normal.
- Cardiac size is normal.
- Hemidiaphragms are normal. CP angles are normal.
- Bony thorax is intact.

*Sarmah*

Date: 28-Jan-2023 10:30:19



S Hazarika, MD R. Baruah, DMRD P. Hatimota, MD R. Sarmah, MD A. Agarwal, MD S Boruah, MD M. Gohain, MD, S. Choudhury, MD  
*Discrepancy or transcription error if detected should be sent for correction*



**Patient Details** : Mrs. ALIVIA DAS | Female | 28Yr 4Mth 5Days

**UHID** : AHLG2.0000026427 **Patient Location:** AHC

**Patient Identifier:** APHCAH12491



**DRN** : 100014195 **Completed on :** 28-JAN-2023 09:41


**Ref Doctor** : Dr. Prabin Kumar Saikia

ECG

**Impression**

ECG TRACING IS WITHIN NORMAL LIMITS

— END OF THE REPORT —

  
**DR. MOTREYEE BARUAH**  
MBBS, PGDCC  
Jr. Consultant Cardiologist  
Apollo Hospitals, Guwahati  
Unit: International Hospital