

R



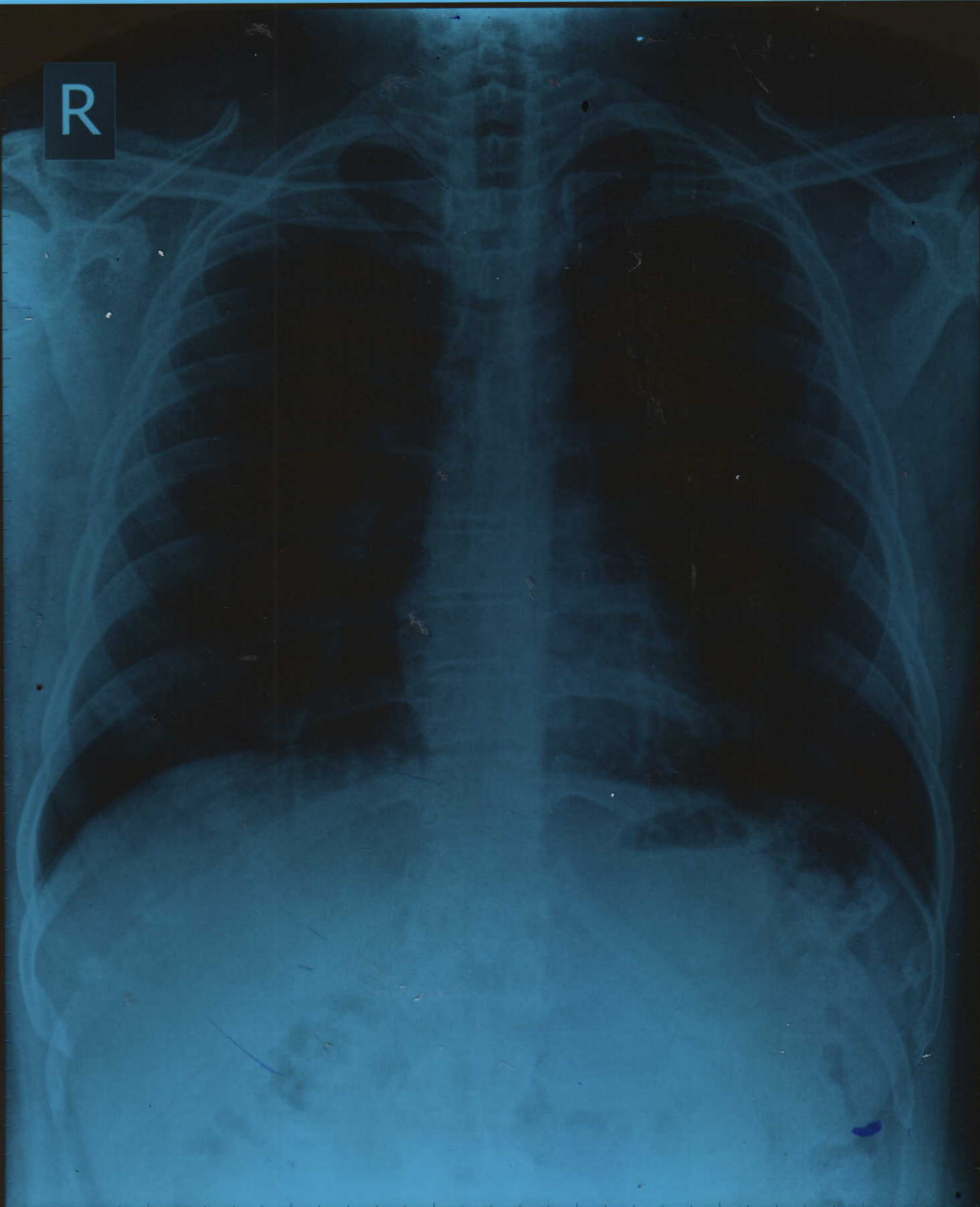

YOGESH KULKARNI Male / 34 YRS

Chest PA

12/03/2022 06:37:22 PM

SHRI DASHABHUJA X-RAY CLINIC. PUNE. 020-25468187.



**SHRI DASHABHUJA  
X-RAY CLINIC**

Digital X-Ray (CR System) Available  
OPG Facility Available

GANGAVATARANA, Ground Floor, Plot  
No. 7, S. No. 42 A/1A/2F, Dashbhujja  
Ganesh Colony, Near Dashbhujja  
Ganesh Temple, Next to Mankar Dosa  
Center, Karve Road, Pune. 411038.  
Clinic : 2546 8187, 8308839383  
Res : 2422 1359, 9822041859

**Dr. LALIT P. PATHAK**

M. D. Radiologist  
Reg. No. 52382

Timing : 9.00 a.m. To 1.30 p.m.  
4.30 p.m. To 8.30 p.m.  
**SUNDAY CLOSED**

Patient's Name : Mr. Yogesh Kulkarni  
Date : 12/03/2022  
Referred By : Dr. Vivekanand Nadkarni  
Investigation : **Xray Chest PA View.**

Xray chest shows that the lung parenchyma and pleural sinuses  
are clear on both sides.

Both the diaphragms are in normal position.

The heart, the aorta, the mediastinum and the pulmonary  
vasculature appear normal.

There is no hilar or mediastinal lymphadenopathy.

The bony thorax and soft tissues reveal no abnormality.

Conclusion : Normal xray chest.

**DR. PRADEEP NAIK**  
MD (RADIO DIAGNOSIS)  
MMC REG. NO.: 47989

**CBCT, OPG & PORTABLE X-RAY FACILITY AVAILABLE**

(P.T.O)