



*Signature*

DATE :-

HEIGHT -

WEIGHT:-

S/B DR. JAYDEEP BHAMBARE

PATIENT NAME :- Kalyankar Santosh Pandurang AGE /SEX:- 44 / M

No any fresh Complaint  
For routine check up

lipids, ↑ Hb  
↑ UGTH  
Wt gain 2w.

↑ Rpt UGTH x 3m.  
TruT<sub>3</sub>, TruT<sub>4</sub>.  
↑ PP x 3m.

Kupids x 6m.

O/E

BP - 136/90 mm of Hg

P - 86/min

CBC - 12.5 | 9300 | 283

ESR - 18

HBA1C - 5.1

F/PP - 130.5 | 112.1

Creat - 0.98

Uric acid - 6.2

Lipids - 245.8 | 144.2 | 181.56

Bili - 0.7

SAPT - 22

UGTH - 6.859

S.RSA - 0.546

LVEF - 60%.

*Signature*

ECHOCARDIOGRAPHY AND COLOUR DOPPLER IMAGING

PATIENT NAME:- SANTOSH KALYANKAR

AGE/SEX- 44 YRS/M

DATE :-04/04/2023

REF:- HEALTH CHECK-UP

Normal LV Size & Function

No regional wall motion abnormality.

**Normal LV & RV systolic function. LVEF-60%.**

No S/o Diastolic Dysfunction.

Left atrium is normal.

Normal RA and RV size and shape.

Normal RV systolic function.

PASP - 20mmHg

No Pulmonary Hypertension.

IVC Collapsing with respiration. No Clot/Vegetation.

IVS and IAS are intact.

Normal pericardium. No effusion.

**IMPRESSION:- Good LV Function with LVEF- 60%**



**DR. RAHUL SHEWALE**

M.D. (Medicine)

D.M. (Cardiology)

Consultant Cardiologist

Regd. No. 210041390

ID: 1  
SANTOSH KALYANKAR  
Male 42Years  
Department: ER

04-04-2023 09:19:17 AM  
HR : 70 bpm  
P : 112 ms  
PR : 176 ms  
QRS : 74 ms  
QT/QTc : 382/441 ms  
P/QRS/T : 64/61/46 °  
RV5/SV1 : 1.067/0.398 mV

Diagnosis Informa...:  
Sinus rhythm  
Normal ECG

Report Confirmed by:



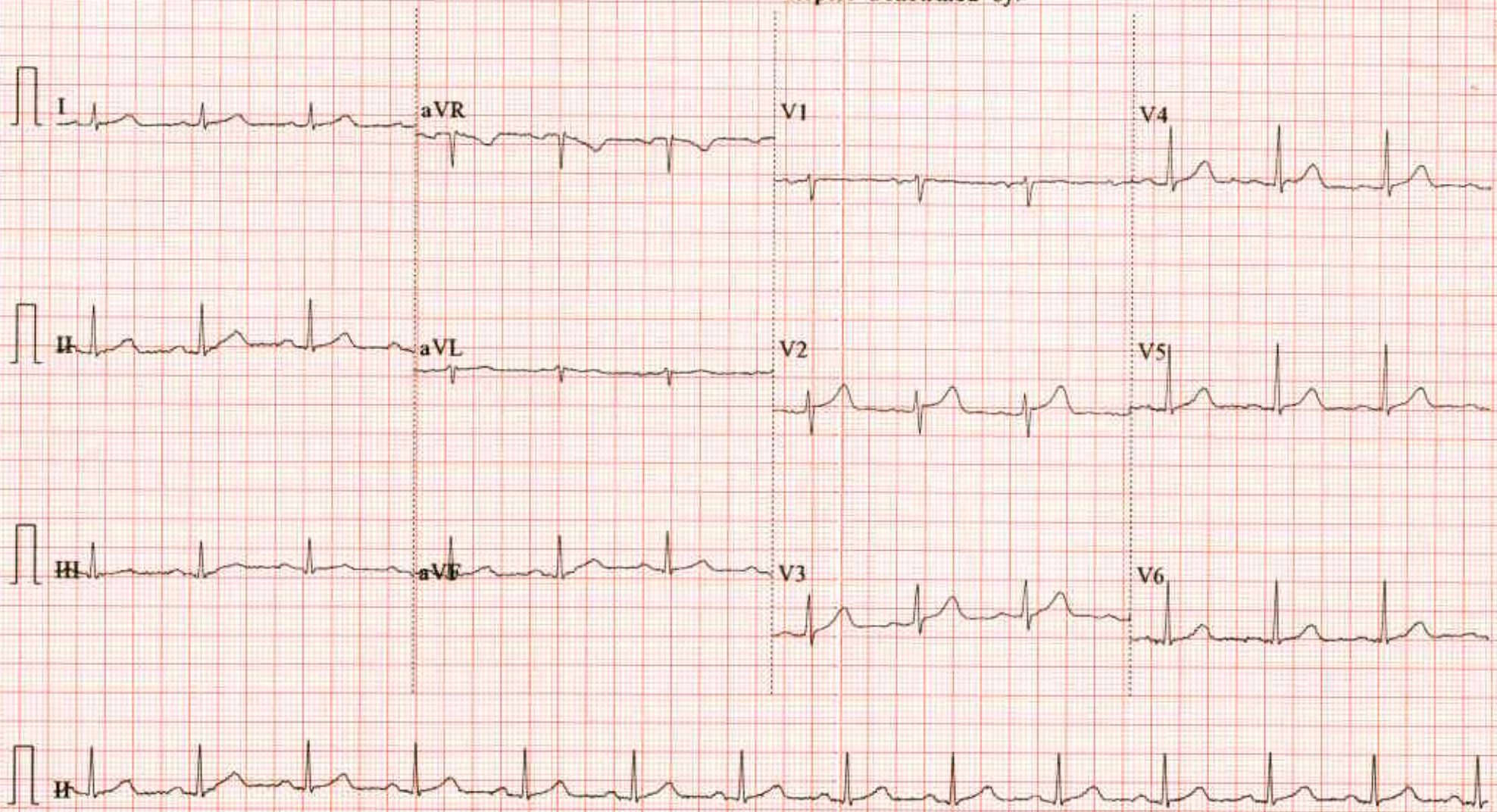

NAME: MR. SANTOSH KALYANKAR	DATE: 04/04/2023
AGE/ SEX: 44 YEARS / MALE	REFERRED BY: HEALTH CHECKUP

XRAY CHEST PA (VIEW)

Both the lungs are clear and do not show any obvious focal lesion.

Bilateral costo-phrenic and cardio-phrenic angles appear clear.

There is no evidence of pleural effusion or pneumothorax on either side.

Both the hilum appear normal.

Domes of diaphragm have normal contours and positions.

Visualised bones and soft tissues reveal no abnormality.

**CONCLUSION:**

- No significant abnormality is seen.

  
DR TRIPTI PAREEK  
(DNB RADIOLOGIST)

NAME: MR. SANTOSH KALYANKAR	DATE: 04/04/2023
AGE/ SEX: 44 YEARS/ MALE	REFERRED BY: HEALTH CHECKUP
<b>ULTRASOUND ABDOMEN &amp; PELVIS</b>	

Clinical profile- Health checkup

**Liver:** Normal in size (15.1 cm), shape and shows fatty infiltration. No evidence of any space occupying lesion seen. Intrahepatic biliary radicals are not dilated. Portal vein is normal in caliber.

**Gallbladder:** GB is collapsed. No pericholecystic fluid collection noted. CBD is normal in caliber.

**Pancreas:** Head & part of the body is visualized, appears normal in bulk & echotexture. Rest of the pancreas is obscured by bowel gases.

**Spleen:** Appears normal in size, shape and echotexture. No calcification or mass is seen. Splenic vein is not dilated.

**Kidneys:** Right kidney – 9.9 x 4.4 cm. Left kidney - 11.1 x 5.2 cm.

Both kidneys are normal in size, shape, positions and echotexture. Bilateral corticomedullary differentiation appears normal. No hydronephrosis seen. No evidence of any calculus or mass lesion seen.

**Urinary Bladder:** is well distended. No evidence of calculus/ wall thickening noted.

**Prostate** is normal in size and echotexture.

**Free fluid:** No evidence of any free fluid in peritoneal cavity.

**Anterior abdominal wall defect** measuring 1.7 cm is noted at the level of umbilicus with fat as contents. Hernia sac measures around 5 x 2.5 cm.

**IMPRESSION:**

- Fatty liver.
- Umbilical hernia.

Clinical correlation is suggested.

  
DR TRIPTI PAREEK  
(DNB RADIOLOGIST)

**MAGNUM MULTISPECIALITY HOSPITAL  
NASIK ROAD, NASHIK**

Name **SANTOSH K**

Sex

Age

Date **04/04/2023**

