



दिवाकर डायग्नोस्टिक सेंटर

E-7/636, पंजाब नेशनल बैंक के पास, मैन रोड, अरेरा कॉलोनी भोपाल (म.प्र.)

फोन: 0755-2465288, 0755-3520545 मो: 9826340190



Dr. B. M. Agarwal
MBBS, DCP
Consultant Pathologist

Handwritten signature



दिवाकर डायग्नोस्टिक सेंटर

E-7/636, पंजाब नेशनल बैंक के पास, मैन रोड, अंरा कॉलोनी भोपाल (म.प्र.)

फोन: 0755-2465288, 0755-3520545 मो: 9826340190

Pt.Name :-	Mr. Ajay Pateriya
Age :-	40y/M
Refd. By :-	BOB
Lab.pNo.:-	89
Date :-	30/03/2022

EXAMINATION OF BLOOD

TEST	RESULT	NORMAL VALUE
Haemoglobin	14.6mgs%	Female 12-16gms%, Male 14-18gms%
Red Cell count	4.9	4.5-5.6 million /cumm
Platlate Count	2.86	1.5-5.6 Lac/cumm
Leucocytes per.cu.mm	7200/cumm	5000-11000/cumm
Neutrophils	57%	50-70%
Lymphocytes	32%	20-40%
Eosinophils	07%	0-7%
Monocytes	04%	2-8%
PCV	38.3	37-47
MCV	79.8	76-96
MCH	30.1	27-32
MCHC	32.3	31-35
ESR	06	Male 0-9, Female 0-20mm/FHR
Blood Group	"B"Positive	By Slide Merhod
S.Bilirubin(Total)	0.83	0.2-1.0mg/dl
Direct	0.32	0.0-0.25mg/dl
Indirect	0.51	
SGOT	30.6	5-35U/L
SGPT	33.8	8-40U/L
Alk Phosphatase	9.6	3-13 KA units
S. Protein(Total)	7.0	6.0-8.0mg%
Albumin	4.0	3.7-5.3mg%
Globulin	3.0	1.5 to 3.5 mg%
AG Ratio	1.23	1.-2.0
Blood Urea Nitrogen (BUN)	14.3	7-20 mg/dl
S.Creatine	0.89	0.5-1.4mg/dl
S. Uric Acid	5.7	3.5-7.5mg%
Calcium	9.1	8.5-10.5 gm/dl
GGTP	33.0	5-35 UL/dl
Fasting Blood Sugar	89.2	70 to 110mg/dl
Post Prandial Blood Sugar	143.5	
Total Serum Cholesterol	174.5	100-250 mg%
Serum Triglyceride	133.5	Up to 160 mg%
Serum Cholesterol HDL	45.7	Up to 65 mg%
Serum CholesterolLDL	100.8	Up to 125 mg%
VLDL	26.7	Up to 30 mg%
TC/HDL Ratio	3.48	
Glycosylated Hemoglobin HBA1c	5.7	Below - 6.0 % -Non Diabetic control 6-7 % -Excellent control Above- 8 % -Poor control



Jr. B. M. Agarwal
Pathologist MBBS, DCP
Consultant Pathologist

Patient Information

Name: **Muhammad Aday Paderiya**
Age Y/M: **40** Gender: **M**
Height: **170** cms Weight: **70** Kg
BP: **110/70** mmHg
Smoker: **No**
Time/Date: **05:09:30 30/03/22**

ECG Settings

Printing Mode: **AUTO 3**
Gain: **10** mm/mV
Speed: **25** mm/Sec
Filter: **35** Hz
Pulse: **ON**
ECG lead: **II**

KRS PISCES-A-103 (Ver-2.09)



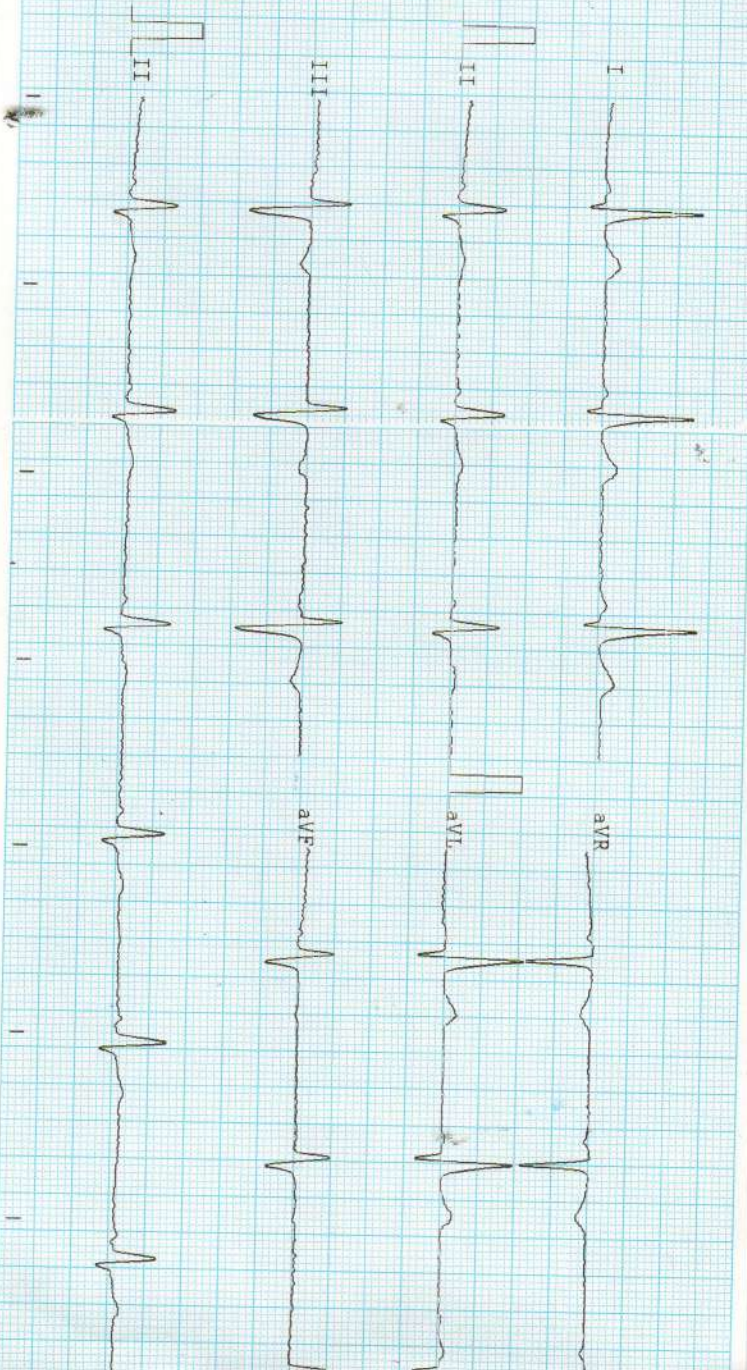

Arkow CE



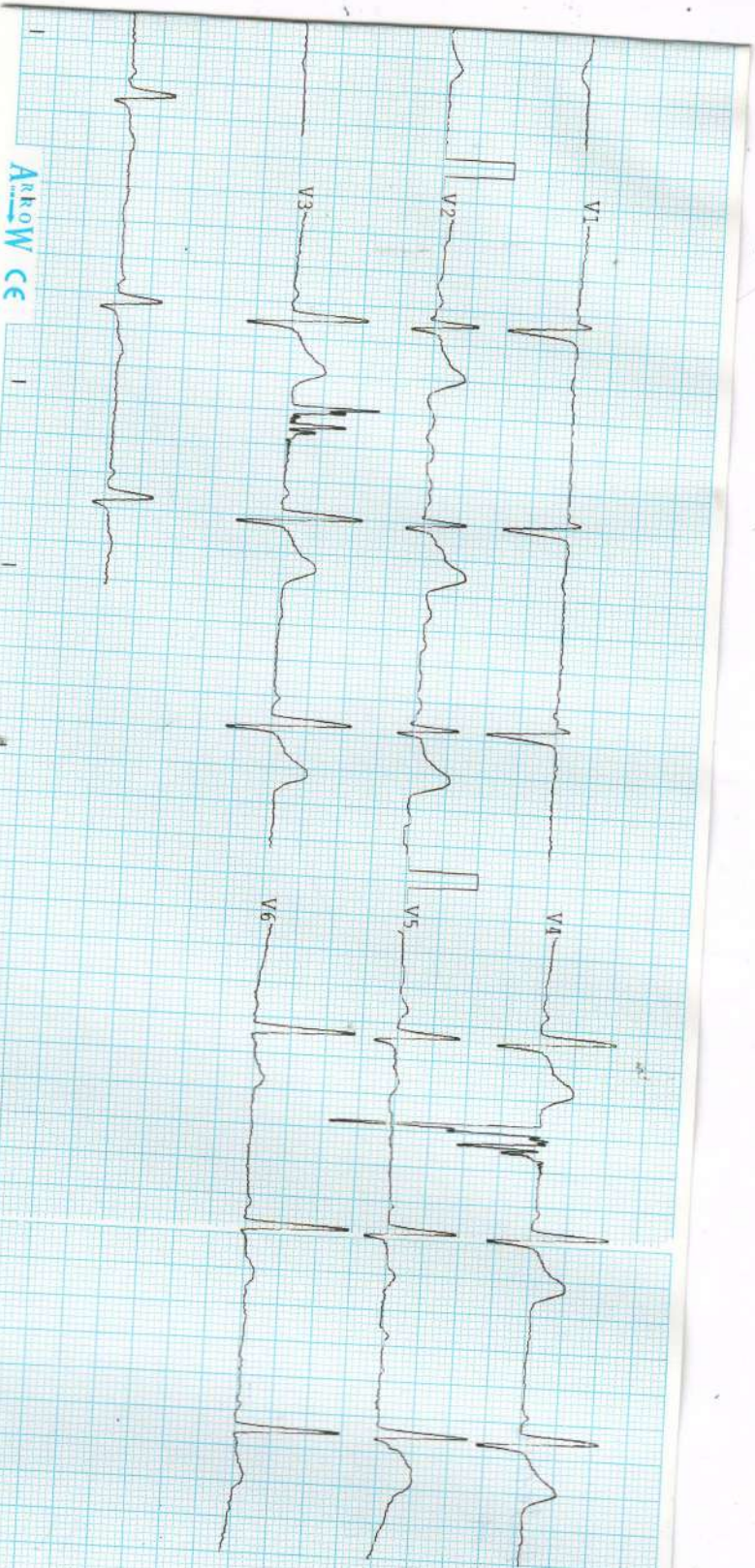

Observations:-
 HR :- 53 bpm
 R-R :- 116ms
 P-R :- 057 ms
 QRS :- 91 ms
 QT/QTc :- 220/208 ms
 P Axis:- 42°
 R Axis:- 84°
 T Axis:- 09°

Remarks:- **CONV!**
 Unconfirmed report

Smoking 2N
 at 8 AM

6 AM



द्विवाकर डायग्नोस्टिक सेंटर

E-7/636, पंजाब नेशनल बैंक के पास, मैन रोड, अरेरा कॉलोनी भोपाल (म.प्र.)

फोन: 0755-2465288, 0755-3520545 मो: 9826340190

Pt.Name :-	Mr. Ajay Pateriya
Age :-	40y/M
Refd. By :-	BOB
Lab.pNo.:-	89
Date :-	30/03/2022

EXAMINATION OF BLOOD

<u>TEST</u>	<u>RESULT</u>	<u>NORMAL VALUE</u>
PSA	4.12 ng/ml.	0.21-6.77 ng/ml.



B
Dr. B. M. Agarwal
MBBS, DCP
Consultant Pathologist

All test have technical limitation. Collaborative clinic pathological interpretation is mandatory. In case of disparity test may be repeated immediately. Typographic mistakes should be get correct instantly. This report is not valid for medico legal purpose



द्विवाकर डायग्नोस्टिक सेंटर

E-7/636, पंजाब नेशनल बैंक के पास, मैन रोड, अरेरा कॉलोनी भोपाल (म.प्र.)

फोन: 0755-2465288, 0755-3520545 मो: 9826340190

Pt.Name :-	Mr. Ajay Pateriya
Age :-	40y/M
Refd. By :-	BOB
Lab.pNo.:-	89
Date :-	30/03/2022

REPORT

Tricia Central

Thoracic cage normal

Both Lungs Field Clear.

Both hilers normal

Cardiac border normal

Both cp angles clear

Both domes and diaphragm normal

IMPRESSION

- NO CARDIO PULMONARY PATHOLOGY
- COORELATE WITH CLINICAL FINDINGS.



Dr. B. M. Agarwal
MD, Radiology
Consultant Radiologist
Radiologist



दिवाकर डायग्नोस्टिक सेंटर

E-7/636, पंजाब नेशनल बैंक के पास, मैन रोड, अरेरा कॉलोनी भोपाल (म.प्र.)

फोन: 0755-2465288, 0755-3520545 मो: 9826340190

Pt.Name :-	Mr. Ajay Pateriya
Age :-	40y/M
Refd. By :-	BOB
Lab.pNo.:-	89
Date :-	30/03/2022

URINE ANALYSIS

<u>A. PHYSICALEXAMINATION</u>		<u>C. MICROSCOPIEXAMINATION</u>	
1. Colour	Pale Yellow	Pus Cells	3-4/HPF
2. Appearance	Clear	R.B.C.	Nil
3. Specific Gravity	Q.N.S.	Epithelial Cell	ooc/HPF
<u>B. CHEMICAL EXAMINATION</u>		Cast	Nil
1.Reaction	Acidic	Crystals(Cal.Oxa)	Nil
2.Albumin	Nil	Bacteria	Nil
3.Sugar	Nil	Amorphous	Nil
4.Bile Salts	Absent	T. Vaginitis	Nil

URINE COTININE	Negative	By Card method
----------------	----------	----------------



Dr. B. M. Agarwal
MBBS, DCP
Consultant Pathologist
Pathologist

All test have technical limitation. Collaborative clinic pathological interpretation is mandatory. In case of disparity test may be repeated immediately. Typographic mistakes should be get correct instantly. This report is not valid for medico legal purp



द्विवाकर डायग्नोस्टिक सेंटर

E-7/636, पंजाब नेशनल बैंक के पास, मैन रोड, अरेरा कॉलोनी भोपाल (म.प्र.)

फोन: 0755-2465288, 0755-3520545 मो: 9826340190

Pt.Name :-	Mr. Ajay Pateriya
Age :-	40y/M
Refd. By :-	BOB
Lab.pNo.:-	89
Date :-	30/03/2022

EXAMINATION OF BLOOD

Thyroid profile

<u>TEST</u>	<u>RESULT</u>	<u>NORMAL VALUE</u>
T3 - TOTAL	99.5	82-213 ng/dL
T4 - TOTAL	7.38	6.09-12.23 ug/dL
THYROID STIMULATING HORMONE (TSH)	2.88	0.45-4.25 ul/mL

Interpretation:

TSH Levels will be elevated in primary hypothyroidism, TSH levels will be low in Hyperthyroidism there is decreased production of thyroid hormones by the thyroid hence the person may experience symptoms such as weight gain, constipation, cold intolerance and fatigue. Iodine deficiency and Hashimoto

thyroiditis is the most common cause of hypothyroidism It makes Thyroid stimulating hormone. If TSH levels are abnormally high it could mean you have an underactive thyroid or hypothyroidism.



Dr. B. M. Agarwal
Pathologist
MBBS, DCP
Consultant Pathologist

All test have technical limitation. Collaborative clinic pathological interpretation is mandatory. In case of disparity test may be repeated immediately. Typographic mistakes should be get correct instantly. This report is not valid for medico legal purpose



डॉ. सविता क्लिनिक

34, भूलल, मोहिनी अदिति आर्केड, शाहपुरा मस्जिद के पास
भरत नगर रोड, ई-7/194, अरेरा कॉलोनी, भोपाल - 462038

Mob. : 8989649694, 9516333619

Clinic Registration : CL/5392/Jun/2017

PNDT Registration : MPPCPNDT/BPL/2017/206



Name : Mrs. Ajay Patania 40 male Age.....YRS./F
R/B Health check-up No. 30/3/2022 Date

WHOLE ABDOMES ULTRASOUND REPORT

Indication:

Liver appears normal in size and shape with normal outline. ~~Normal/~~ increased parenchymal echogenicity is noted. No E/O focal lesion/ IHBR dilatation is seen. Hepatic veins and portal veins appear normal. grade III fatty liver.

No E/O subdiaphragmatic Collection.

Gall Blader is physiologically well distended. No. E/O echogenic foci in GB lumen. GB wall is normal / ~~thickened~~. No E/O pericholecystic collection. Common duct reveals normal course and caliber.

Pancreas appear normal in size, shape and echo texture with smooth contour. No peripancreatic pathology seen. (~~Not seen due to gases~~)

Spleen is normal in size and echo texture.

IVC and aorta appear to be normal.

No evidence of lymphadenopathy is noted.

No evidence of free fluid is noted.

Right Kidney is normal in size. size, shape and position. Corticomedullary defferentiation (CMD) is well maintained. Normal cortical thickness is noted. No E/O hydronephrosis or calculus is noted.

PTO

Dr. P. Savita, MD
MBBS, MD (O&G) Reg. No. 9971
स्त्री रोग विशेषज्ञ

Dr. Jayant Yadav, MD
MBBS, MD (Radiologist) Reg. No. 4166
रेडियोलॉजिस्ट

Left Kidney is normal is size, shape and position. CMD is well maintained. Normal cortical thickness is noted. No E/O hydronephrosis or calculus is noted.

Urinary Bladder is well distended (physiological). its contents are echo free. No E/O bladder wall thickening is noted. ~~Post-void residue is insignificant.~~

Prostate is normal in size. Shape and echo texture with smooth outline. No E/O focal lesion is noted.

Uterus is ante/ retro verted and normal in size, shape and echotexture with smooth outline. No E/O focal lesion is noted. Endometrial echo appear normal. Cervical and vaginal shadows appear normal.

Right Ovary appears enlarged / Normal in size, shape and echo texture.

Left Ovary appears enlarged / Normal in size, shape and echo texture.

Impression : Normal study. *grade III fatty liver*

Advised clinical Correlation.

J. Yadav

Dr. P. Savita, MD
MBBS, MD (O&G) Reg. No. 9971
स्त्री रोग विशेषज्ञ

Dr. Jayant Yadav, MD
MBBS, MD (Radiologist) Reg. No. 4166
रेडियोलॉजिस्ट

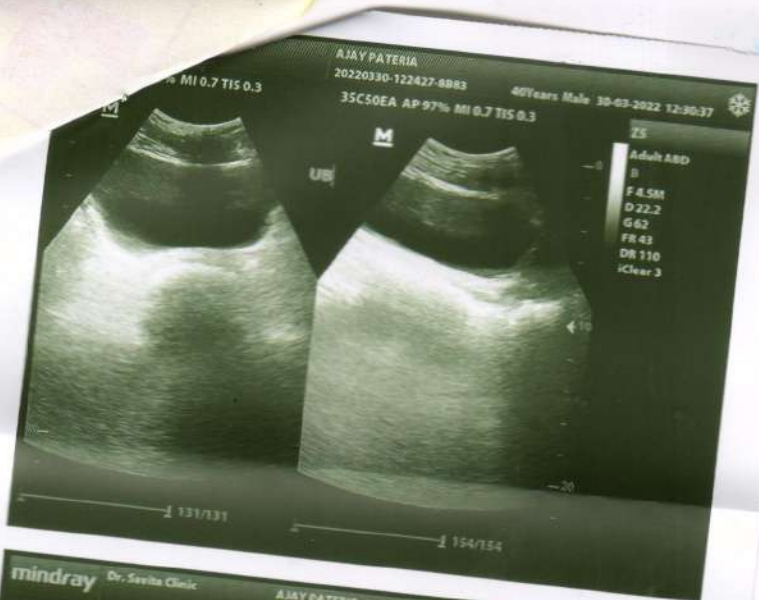

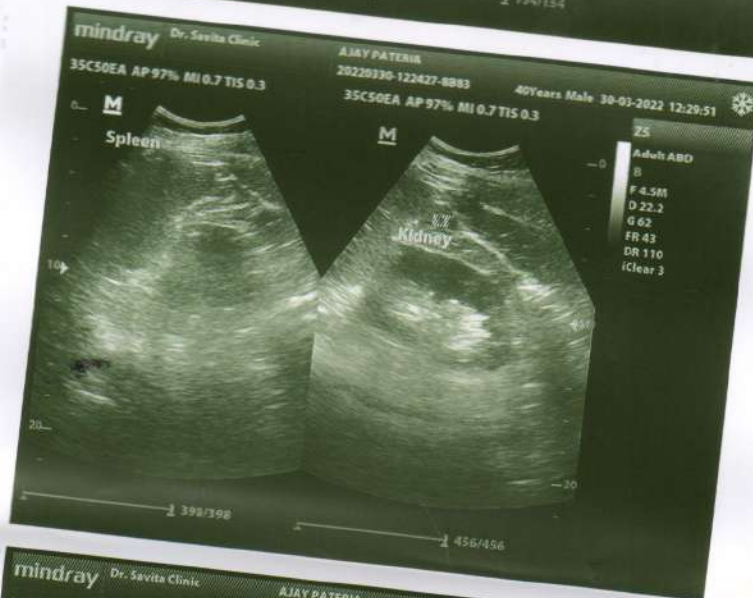

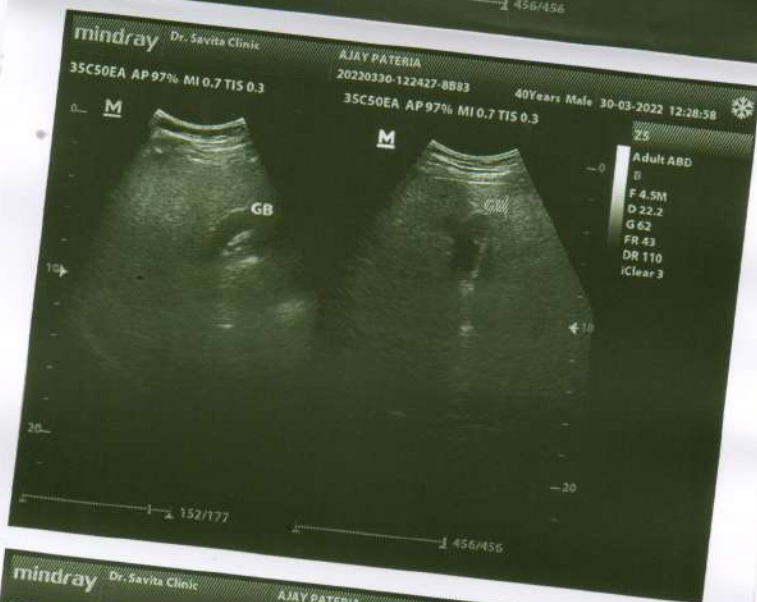

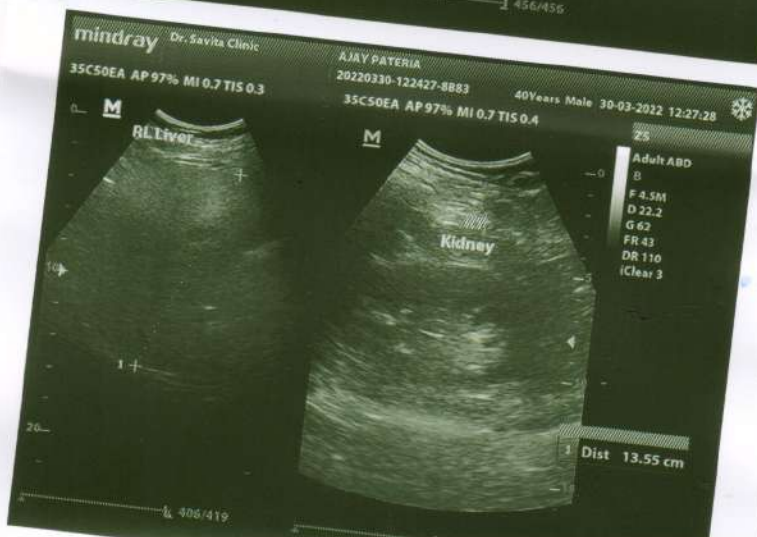

Diwakar Diagnostic Centre

पैथोलोजी | टी.एम्.टी. | एक्स-रे | ई.सी.जी. | एको कार्डियोग्राफी | सोनोग्राफी





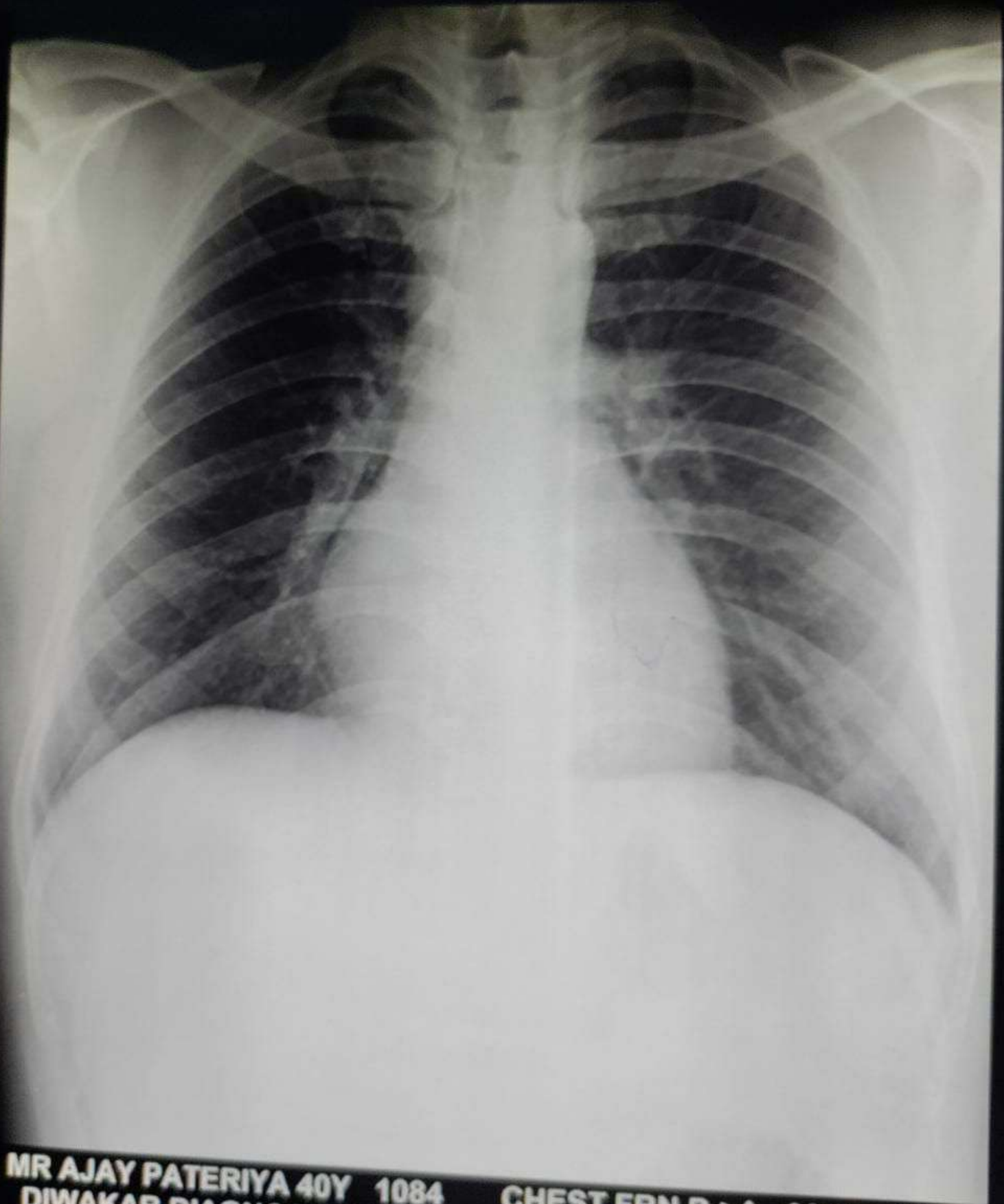

MR AJAY PATERIYA 40Y 1084 CHEST,FRN P->A 30-Mar-22
DIWAKAR DIAGNOSTIC CENTRE , ARERA COLONY ,BHOPAL