SUBURBAN DIAGNOSTICS PRECISE TESTING - HEALTHIER LIVING

SUBURBAN DIAGNOSTICS - ANDHERI WEST

Patient PARULKUMARI SHRISURENDRA Date and Time: 16th May 22 10:19 AM

Name: JAIN

Patient ID: 2213601244



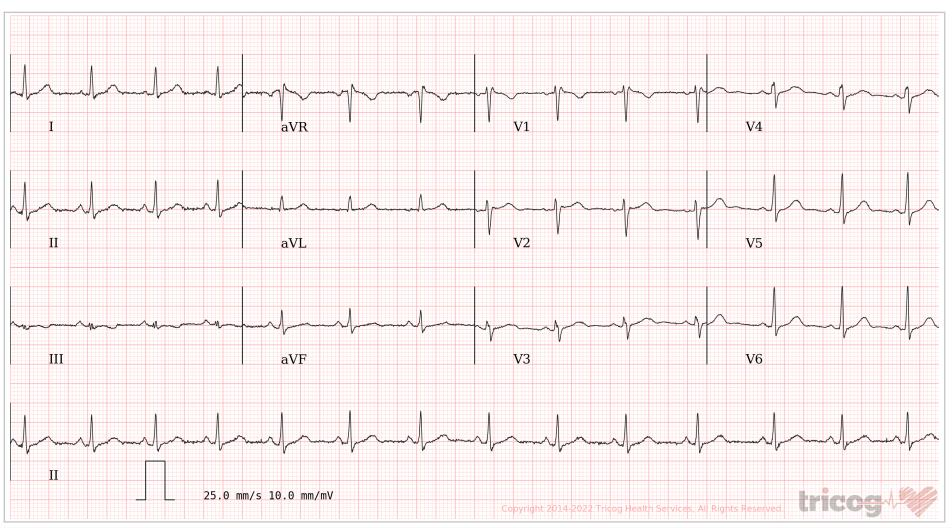

Age 32 4 0 years months days

Gender Female

Heart Rate 86bpm

Patient Vitals

BP: NA
Weight: NA
Height: NA
Pulse: NA
Spo2: NA
Resp: NA
Others:

Measurements

QSRD: 88ms
QT: 364ms
QTc: 435ms
PR: 130ms
P-R-T: 69° 28° 30°

ECG Within Normal Limits: Sinus Rhythm, Normal Axis with Sinus Arrhythmia. Please correlate clinically.

REPORTED BY

Dr.Ajita Bhosale M.B.B.S/P.G.D.C.C (DIP. Cardiology) 2013062200

Disclaimer: 1) Analysis in this report is based on ECG alone and should be used as an adjunct to clinical history, symptoms, and results of other invasive and non-invasive tests and must be interpreted by a qualified physician. 2) Patient vitals are as entered by the clinician and not derived from the ECG.