

Consult. PHYSIO/DIET/DENTAL _____

Blood Pressure : 110/70 mm of Hg

Height : 161 cm

Weight : 72 Kg

Body Mass Index : 27.29

WHL/NAG/CC/HCU/03

Rate 81 . Age not entered, assumed to be 50 years old for purpose of ECG interpretation
 . Sinus rhythm.....normal P axis, V-rate 50- 99
 PR 115 . Borderline short PR interval.....PR int <120ms
 QRSD 88 . Borderline T abnormalities, inferior leads.....T flat/neg, II III aVF
 QT 343 . Baseline wander in lead(s) V3
 QTc 398

--AXIS--
 P 47
 QRS 55
 T -4
 - - BORDERLINE ECG - -

12 Lead; Standard Placement

Unconfirmed Diagnosis



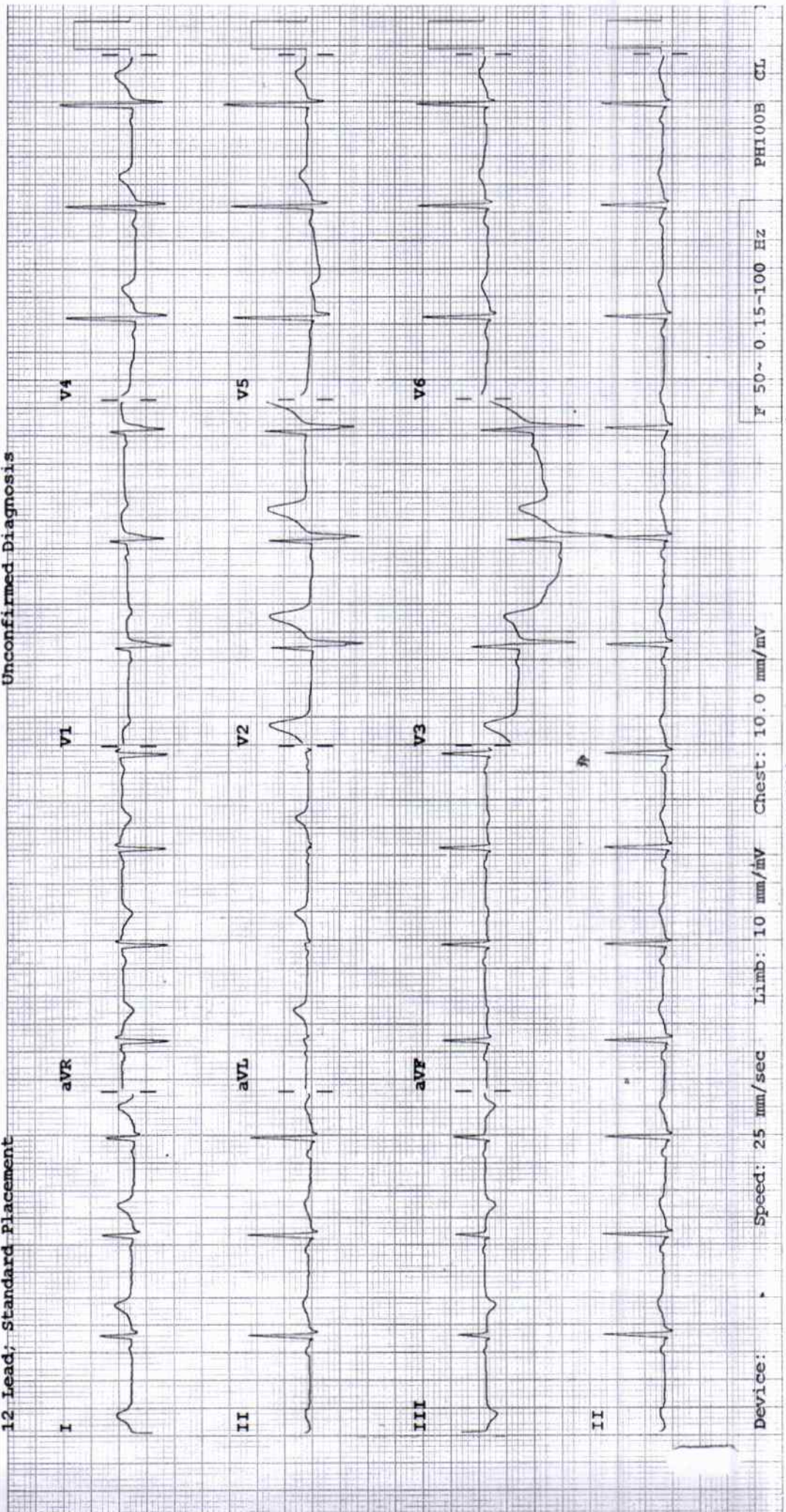

Device: . Speed: 25 mm/sec Limb: 10 mm/mV Chest: 10.0 mm/mV

F 50~ 0.15-100 Hz

PH100B CL

2D ECHOCARDIOGRAPHY & DOPPLER REPORT

Name : Mr. Harishchandra Pate Age / Sex : 35 yrs / Male
Done by : Dr. Dinesh Padole Date : December 09, 2023
UHID NO : 319632 OPD

2D Echo :

CHAMBERS → Normal in size
RWMA → No RWMA
LVEF → 64 %
VALVES → Valves are normal structurally
SEPTAE → Intact
PERICARDIUM → No pericardial effusion
CLOTS/VEGETATIONS → Absent
IVC → Normal

DOPPLER

E > A
Flow across valves → Normal

CONCLUSION :

Good LV systolic function
LVEF – 64 %
No regional wall motion abnormality is present
No LV diastolic dysfunction
No pulmonary hypertension

Dr. Dinesh Padole
MBBS, MD (Gen. Med.), DNB (Cardiology)
Consultant – Interventional Cardiologist

DEPARTMENT OF LABORATORY MEDICINE

HEMATOLOGY


Final Report

Patient Name	: Mr HARISHCHANDRA PATE	Order Date	: 09/12/2023 10:59 AM
Age / Sex	: 35 Years / Male	Sample Collection	: 09/12/2023 11:09 AM
UHID	: WHN2.0000319632	Report Date	: 09/12/2023 11:52 AM
Primary Consultant	: DR. WOCKHARDT DOCTOR	Specimen	: EDTA Blood
Order No.	: 37689		
Bill No.	: OCR3/24/0004533		

PARAMETER	METHOD	RESULT	UNIT	B.R.I
MEDIWHEEL FULL BODY HCU MALE AND FEMALE BELOW 40				
Complete Blood Count (With ESR)- EDTA Blood				
Haemoglobin	SLS Method	13.5	g%	11-15
Haematocrit	RBC Pulse Height Detection	41.8	%	40 - 50
MCV	Calculated	82.9	fl	83-101
MCH	Calculated	26.8	pg	27-32
MCHC	Calculated	32.3	g/dl	32-35
RBC Count	DC Detection	5.04	Million/ul	4.5-5.5
RDW-CV	Calculated	13.1	%	12-14
WBC Total Count (TLC)	Electrical Impedance	5480	Cells/cumm	4000 - 10000
Neutrophils	Hydrodynamic Focussing And Microscopy	63	%	40-80
Lymphocytes	Hydrodynamic Focussing And Microscopy	30	%	20-40
Monocytes	Hydrodynamic Focussing And Microscopy	6	%	2-10
Eosinophils	Hydrodynamic Focussing And Microscopy	1	%	0-6
Basophils	Hydrodynamic Focussing And Microscopy	0	%	0-2
Platelet Count	Hydrodynamic Focussing DC	272	Thou/Cumm	150-450
PDW	Calculated	10.4	fL	9.0-17
MPV	Calculated	9.2	fl	9.4-12.3
P-LCR	Calculated	19.8	%	13.0-43.0
PCT	Calculated	0.25	%	0.17-0.35
Neutrophil Lymphocyte Ratio		2.1		
Blood ESR	Westergren Method	2	mm/hr	0-15

--- END OF REPORT ---

PRAKASH SHAHU
Verified By


Dr. ALKA THOOL
 Consultant Pathologist
 M.B.B.S, MD PATH

Partial Reproduction of Report not permitted. This Report Relates to Sample received by Laboratory
 * S R I : BIOLOGICAL REFERENCE INTERVAL ** Test not in Scope of Accreditation

DEPARTMENT OF LABORATORY MEDICINE


BIOCHEMISTRY

Final Report

Patient Name	: Mr HARISHCHANDRA PATE	Order Date	: 09/12/2023 10:59 AM
Age / Sex	: 35 Years / Male	Sample Collection	: 09/12/2023 11:09 AM
UHID	: WHN2.0000319632	Report Date	: 09/12/2023 12:14 PM
Primary Consultant	: DR. WOCKHARDT DOCTOR	Specimen	: EDTA Blood
Order No.	: 37689		
Bill No.	: OCR3/24/0004533		

PARAMETER	METHOD	RESULT	UNIT	B.R.I
MEDIWHEEL FULL BODY HCU MALE AND FEMALE BELOW 40				
Glycosylated Haemoglobin- EDTA Blood				
Glycosylated Haemoglobin	HPLC	5.3	%	Action required: 7.0-8.0% Good control: 6.5-7.0% Normal control: 4.8-6.4% Poor control: >8.0%
Estimated Mean glucose	Calculated	111.38	mg/dL	
--- END OF REPORT ---				

PRAKASH SHAHU
Verified By


Dr. ALKA THOOL
 Consultant Pathologist
 M.B.B.S, MD PATH

Partial Reproduction of Report not permitted This Report Relates to Sample received by Laboratory
 * B.R.I : BIOLOGICAL REFERENCE INTERVAL ** Test not in Scope of Accreditation

DEPARTMENT OF LABORATORY MEDICINE

BIOCHEMISTRY

Final Report

Patient Name : Mr HARISHCHANDRA PATE	Order Date : 09/12/2023 10:59 AM
Age / Sex : 35 Years / Male	Sample Collection : 09/12/2023 11:09 AM
UHID : WHN2.0000319632	Report Date : 09/12/2023 12:23 PM
Primary Consultant : DR. WOCKHARDT DOCTOR	Specimen : Serum
Order No. : 37689	
Bill No. : OCR3/24/0004533	

<u>PARAMETER</u>	<u>METHOD</u>	<u>RESULT</u>	<u>UNIT</u>	<u>B.R.I</u>
MEDIWHEEL FULL BODY HCU MALE AND FEMALE BELOW 40				
Serum Urea	Urease-GLDH	34	mg/dL	1-50
Blood Urea Nitrogen	Calculated	15.88	mg/dL	6-20
Creatinine- Serum				
Creatinine	Enzymatic colorimetric	0.93	mg/dL	0.67-1.17
Plasma Glucose				
Plasma Glucose - Fasting.	Enzymatic Hexokinase	108.05	mg/dL	74-109
Urine Sugar Fasting	Double Sequential Enzyme Reaction - GOD/ POD	Absent		
Uric Acid- Serum				
Uric Acid	Enzymatic colorimetric	7	mg/dL	3.4-7
Lipid Profile				
Cholesterol	Colorimetric - Cholesterol Oxidase	211.74	mg/dL	0-200
Triglycerides	Enzymatic colorimetric	121.9	mg/dL	0-150
HDL Cholesterol - Direct	Direct Homogenous Enzymatic Colorimetric	40.9		1. No Risk: >65 2. Moderate Risk: 45-65 3. High Risk: <45
LDL-Cholesterol -Direct	Direct Homogenous Enzymatic Colorimetric	146.46	mg/dL	0-100
VLDL Cholesterol	Calculated	24.38	mg/dL	10-35
Chol/HDL Ratio		5.17		1.Low Risk: 3.3-4.4 2.Average Risk: 4.4-7.1 3.Moderate Risk: 7.1-11.0 4.High Risk: >11.0
Liver Function Test (L.F.T.)				
Alkaline Phosphatase	Colorimetric IFCC	67.1	U/L	40-129
S.G.O.T (AST)	IFCC Without Pyridoxal 5 Phosphate	15.1	U/L	0-40
S.G.P.T (ALT)	IFCC Without Pyridoxal 5 Phosphate	18.5	U/L	0-50
Total Protein (Serum)	Colorimetric - Biuret Method	7.28	g/dL	6.4-8.3
Albumin, BCG	Colorimetric - Bromo-Cresol Green	4.88	g/dL	3.5-5.2
Globulin	Calculated	2.40	g/dL	1.9-3.5
Albumin/Globulin Ratio	Calculated	2.03		0.9-2
Serum Total Bilirubin	Colorimetric Diazo	0.48	mg/dL	0-1.2
Serum Direct Bilirubin	Colorimetric Diazo	0.18	mg/dL	0-0.4
Serum Indirect Bilirubin	Calculated	0.30	mg/dL	0-1

--- END OF REPORT ---

SOHEL KHAN
Verified By


Dr. ALKA THOOL
 Consultant Pathologist
 M.B.B.S, MD PATH

Partial Reproduction of Report not permitted. This Report Relates to Sample received by Laboratory

DEPARTMENT OF LABORATORY MEDICINE

BIOCHEMISTRY

Final Report

Patient Name	: Mr HARISHCHANDRA PATE	Order Date	: 09/12/2023 10:59 AM
Age / Sex	: 35 Years / Male	Sample Collection	: 09/12/2023 02:11 PM
UHID	: WHN2.0000319632	Report Date	: 09/12/2023 03:01 PM
Primary Consultant	: DR. WOCKHARDT DOCTOR	Specimen	: Plasma
Order No.	: 37689		
Bill No.	: OCR3/24/0004533		

<u>PARAMETER</u>	<u>METHOD</u>	<u>RESULT</u>	<u>UNIT</u>	<u>B.R.I</u>
<u>MEDIWHEEL FULL BODY HCU MALE AND FEMALE BELOW 40</u>				
Plasma Glucose Post Prandial	Enzymatic Hexokinase	105.80	mg/dl	70-140
Urine Sugar Post Prandial	Double Sequential Enzyme Reaction - GOD/ POD	NA		

--- END OF REPORT ---

JAMILUDDIN SIDDIQUI
Verified By



Dr. ALKA THOOL
Consultant Pathologist
M.B.B.S, MD PATH

Partial Reproduction of Report not permitted. This Report Relates to Sample received by Laboratory
* B.R.I. : BIOLOGICAL REFERENCE INTERVAL ** Test not in Scope of Accreditation

DEPARTMENT OF LABORATORY MEDICINE

IMMUNOLOGY

Final Report

Patient Name : Mr HARISHCHANDRA PATE	Order Date : 09/12/2023 10:59 AM
Age / Sex : 35 Years / Male	Sample Collection : 09/12/2023 11:09 AM
UHID : WHN2.0000319632	Report Date : 09/12/2023 12:44 PM
Primary Consultant : DR. WOCKHARDT DOCTOR	Specimen : Serum
Order No. : 37689	
Bill No. : OCR3/24/0004533	

<u>PARAMETER</u>	<u>METHOD</u>	<u>RESULT</u>	<u>UNIT</u>	<u>B.R.I</u>
MEDIWHEEL FULL BODY HCU MALE AND FEMALE BELOW 40				
TOTAL T3	ECLIA	96.63	ng/dl	80-200
TOTAL T4	ECLIA	8.12	ug/dl	4.5-11.7
TSH	ECLIA	3.10	μIU/mL	0.27-4.2

--- END OF REPORT ---

PRAKASH SHAHU
Verified By



Dr. ALKA THOOL
Consultant Pathologist
M.B.B.S, MD PATH

Partial Reproduction of Report not permitted. This Report Relates to Sample received by Laboratory
* B.R.I - BIOLOGICAL REFERENCE INTERVAL ** Test not in Scope of Accreditation

DEPARTMENT OF LABORATORY MEDICINE

CLINICAL PATHOLOGY

Final Report

Patient Name : Mr HARISHCHANDRA PATE	Order Date : 09/12/2023 10:59 AM
Age / Sex : 35 Years / Male	Sample Collection : 09/12/2023 11:09 AM
UHID : WHN2.0000319632	Report Date : 09/12/2023 05:08 PM
Primary Consultant : DR. WOCKHARDT DOCTOR	Specimen : Urine
Order No. : 37689	
Bill No. : OCR3/24/0004533	

<u>PARAMETER</u>	<u>METHOD</u>	<u>RESULT</u>	<u>UNIT</u>	<u>B.R.I</u>
MEDIWHEEL FULL BODY HCU MALE AND FEMALE BELOW 40				
Urine Routine				
Physical Examination				
Colour		Pale Yellow		
Appearance		Clear		
Urinalyser (Roche UriSys 1100)				
Specific Gravity		1.025		1.003 - 1.035
Reaction (pH)		6		
Leukocytes, microscopy		Occasional	/hpf	
Erythrocytes, microscopy		15	/hpf	
Nitrite, urinalyser		neg		
Protein, urinalyser		neg		
Glucose, urinalyzer		neg		
Ketone, urinalyser		neg		
Urobilinogen urinalyser		neg		
Billirubin uirnalyser		neg		

--- END OF REPORT ---

JAMILUDDIN SIDDIQUI
Verified By


Dr. ALKA THOOL
 Consultant Pathologist
 M.B.B.S, MD PATH

Partial Reproduction of Report not permitted. This Report Relates to Sample received by Laboratory
 * B.R.I : BIOLOGICAL REFERENCE INTERVAL ** Test not in Scope of Accreditation

DEPARTMENT OF RADIODIAGNOSTICS

Patient Name : Mr HARISHCHANDRA PATE
Age/Sex : 35 Yrs / Male
UHID : WHN2.0000319632
Reporting Date : 09/12/2023 01:23 PM
Bill No. : OCR3/24/0004533
Order Date : 09/12/2023 10:59 AM
Referred by :
Order No. : 14640

USG ABDOMEN WITH PELVIS :

Real time sonography of the abdomen and pelvis was performed using the 3.5 MHz transducer.

The liver is normal in size and shows bright echotexture suggesting fatty infiltration. No focal parenchymal lesion noted. Intrahepatic biliary tree and venous radicles are normal.

The portal vein and CBD appear normal in course and calibre.

The gall bladder is normal in size with a normal wall thickness and there are no calculi noted within.

The pancreas is normal in size and echotexture. No evidence of focal lesion or calcification or duct dilatation seen.

The spleen is normal in size and echotexture.

Both kidneys are normal in size, position and echogenecity.

Cortical thickness and corticomedullary differentiation are normal.


No hydronephrosis or calculi noted.

The urinary bladder is partially distended.

There is no evidence of ascites.

Impression :

Grade I fatty infiltration of liver.


DR. VISHAL GAJBHIYE
M.B.B.S., M.D.
CONSULTANT - RADIOLOGIST

DEPARTMENT OF RADIODIAGNOSTICS

Patient Name : Mr HARISHCHANDRA PATE
Age/Sex : 35 Yrs / Male
UHID : WHN2.0000319632
Reporting Date : 09/12/2023 01:10 PM
Bill No. : OCR3/24/0004533
Order Date : 09/12/2023 10:59 AM
Referred by :
Order No. : 14640

CHEST X-RAY PA VIEW :

Both lung fields are clear.

The costophrenic angles and domes of diaphragm appear normal.

No hilar or mediastinal lesion seen.

Cardiac silhouette is within normal limits.

Visualised bony thorax and soft tissues appear normal.

Impression:

Normal Chest X-Ray.



DR. VISHAL GAJBHIYE
M.B.B.S., M.D.
CONSULTANT - RADIOLOGIST