

FINAL REPORT

Bill No. :	AFDHC220000451	Bill Date :	22-08-2022 10:00
Patient Name :	MR. PIYUSH RAJ	UHID :	AFD000014292
Age / Gender :	30 Yrs 8 Mth / MALE	Patient Type :	OPD
Ref. Consultant :	SELF	Ward / Bed :	/
Sample ID :	AFD22014370	Current Ward / Bed :	/
		Receiving Date & Time :	22-08-2022 11:18
		Reporting Date & Time :	22-08-2022 13:03

HAEMATOLOGY REPORTING

Test (Methodology)	Flag	Result	UOM	Biological Reference Interval
--------------------	------	--------	-----	-------------------------------

Sample Type: EDTA Whole Blood

MEDIWHEEL PKG FOR MALE BELOW 40YRS

CBC -1 (COMPLETE BLOOD COUNT)

TOTAL LEUCOCYTE COUNT (Flow Cytometry)		5.8	thousand/cumm	4 - 11
RED BLOOD CELL COUNT (Hydro Dynamic Focussing)		4.7	million/cumm	4.5 - 5.5
HAEMOGLOBIN (SLS Hb Detection)		13.5	g/dL	13 - 17
PACK CELL VOLUME (Cumulative Pulse Height Detection)		40.1	%	40 - 50
MEAN CORPUSCULAR VOLUME		85.1	fL	83 - 101
MEAN CORPUSCULAR HAEMOGLOBIN		28.7	pg	27 - 32
MEAN CORPUSCULAR HAEMOGLOBIN CONCENTRATION		33.8	g/dL	31.5 - 34.5
PLATELET COUNT (Hydro Dynamic Focussing)		167	thousand/cumm	150 - 400
RED CELL DISTRIBUTION WIDTH (S.D - RDW) (Particle Size Distribution)	H	51.9	fL	39 - 46
RED CELL DISTRIBUTION WIDTH (C.V.)	H	15.7	%	11.6 - 14

DIFFERENTIAL LEUCOCYTE COUNT

NEUTROPHILS		51	%	40 - 80
LYMPHOCYTES		39	%	20 - 40
MONOCYTES		9	%	2 - 10
EOSINOPHILS		1	%	1 - 5
BASOPHILS		0	%	0 - 1
ESR (Westergren)		6	mm 1st hr	0 - 10

**** End of Report ****

IMPORTANT INSTRUCTIONS

CL - Critical Low, CH - Critical High, H - High, L - Low

Test marked with * is not under NABL scope.



DR. RICHA KAUSHIK MISHRA

MBBS, DNB
CONSULTANT

LABORATORY REPORT



FINAL REPORT

Bill No.	: AFDHC220000451	Bill Date	: 22-08-2022 10:00
Patient Name	: MR. PIYUSH RAJ	UHID	: AFD000014292
Age / Gender	: 30 Yrs 8 Mth / MALE	Patient Type	: OPD
Ref. Consultant	: SELF	Ward / Bed	: /
Sample ID	: AFD22014393	Current Ward / Bed	: /
		Receiving Date & Time	: 22-08-2022 13:18
		Reporting Date & Time	: 22-08-2022 15:45

If PHC : _____

CLINICAL PATH REPORTING

Test (Methodology)	Flag	Result	UOM	Biological Reference Interval
Sample Type: Urine				
MEDIWHEEL PKG FOR MALE BELOW 40YRS				
URINE, ROUTINE EXAMINATION				

PHYSICAL EXAMINATION

QUANTITY	COLOUR	TURBIDITY
40 mL	Pale yellow	Clear
		Pale Yellow

CHEMICAL EXAMINATION

PH	5.0		
PROTEINS	Negative		5.0 - 8.5
SUGAR	Negative		Negative
SPECIFIC GRAVITY, URINE	1.010		Negative
			1.005 - 1.030

MICROSCOPIC EXAMINATION

LEUCOCYTES	1-2	/HPF	0 - 5
RBC'S	Nil		
EPITHELIAL CELLS	1-2		
CASTS	Nil		
CRYSTALS	Nil		

**** End of Report ****

IMPORTANT INSTRUCTIONS

CL - Critical Low, CH - Critical High, H - High, L - Low

Test marked with * is not under NABL scope


FINAL REPORT

Bill No.	AFDHC220000451	Bill Date	22-08-2022 10:00
Patient Name	MR. PIYUSH RAJ	UHID	AFD000014292
Age / Gender	30 Yrs 8 Mths / MALE	Patient Type	OPD IF PHC
Ref. Consultant	SELF	Ward / Bed	/
Sample ID	AFD22014371	Current Ward / Bed	/
		Receiving Date & Time	22-08-2022 11:18
		Reporting Date & Time	23-08-2022 10:04

BLOOD BANK REPORTING

Test (Methodology)	Flag	Result	UOM	Biological Reference Interval
Sample Type: EDTA Whole Blood				
MEDIWHEEL PKG FOR MALE BELOW 40YRS				
BLOOD GROUP (ABO & RH)				
ABO GROUP		"AB"		
RH TYPE		POSITIVE		

Forward grouping done by slide method.

**** End of Report ****
IMPORTANT INSTRUCTIONS

 CL - Critical Low, CH - Critical High, H - High, L - Low
 Test marked with * is not under NABL scope.


DR. RICHA KAUSHIK MISHRA
 MBBS, DNB
 CONSULTANT

FINAL REPORT

 Bill No. : AFDHC220000451
 Patient Name : MR. PIYUSH RAJ
 Age / Gender : 30 Yrs B Mth / MALE
 Ref. Consultant : SELF
 Sample ID : AFD22014401

 Bill Date : 22-08-2022 10:00
 UHID : AFD000014292
 Patient Type : OPD **If PHC** :
 Ward / Bed : /
 Current Ward / Bed : /
 Receiving Date & Time : 22-08-2022 14:39
 Reporting Date & Time : 22-08-2022 15:38

Sample Type: Plasma, Serum

MEDIWHEEL PKG FOR MALE BELOW 40YRS

GLUCOSE-PLASMA (FASTING) (UV Hexokinase)	88.1	mg/dL	70 - 100
------------------------------------------	------	-------	----------

 Note: A diagnosis of diabetes mellitus is made if fasting blood glucose exceeds 126 mg/dL.
 (As per American Diabetes Association recommendation)

GLUCOSE-PLASMA (POST PRANDIAL) (UV Hexokinase)	91.0	mg/dL	70 - 140
------------------------------------------------	------	-------	----------

 Note: A diagnosis of diabetes mellitus is made if 2 hour post load glucose exceeds 200 mg/dL.
 (As per American Diabetes Association recommendation)

KFT/RFT- KIDNEY/RENAL PANEL 1

BLOOD UREA (Urease-G.U.D.Kinetic)	29	mg/dL	15 - 45
CREATININE-SERUM (Modified Jaffe's Kinetic)	1.0	mg/dL	0.9 - 1.3
SODIUM-SERUM (Indirect Ion-Selective Electrode)	143	m.mol/L	135 - 145
POTASSIUM-SERUM (Indirect Ion-Selective Electrode)	4.2	m.mol/L	3.5 - 5.1
CHLORIDE-SERUM (Indirect Ion-Selective Electrode)	104	m.mol/L	98 - 107

**** End of Report ****
IMPORTANT INSTRUCTIONS

 CL - Critical Low, CH - Critical High, H - High, L - Low
 Test marked with * is not under NABL scope.


DR. RICHA KAUSHIK MISHRA
 MBBS, DNB
 CONSULTANT

FINAL REPORT

Bill No.	: AFBCB220002657	Bill Date	: 22-08-2022 11:59
Patient Name	: MR. PIYUSH RAJ	UHID	: AFD000014292
Age / Gender	: 30 Yrs 8 Mth / MALE	Patient Type	: <input type="checkbox"/> If PHC <input type="checkbox"/>
Ref. Consultant	: SELF	Ward / Bed	: /
Sample ID	: AFB22266360	Current Ward / Bed	: /
		Receiving Date & Time	: 22-08-2022 14:44
		Reporting Date & Time	: 23-08-2022 12:39

HAEMATOLOGY REPORTING

Test (Methodology)	Flag	Result	UOM	Biological Reference Interval
--------------------	------	--------	-----	-------------------------------

Sample Type: EDTA Whole Blood

***GLYCATED HAEMOGLOBIN (HBA1C)**

HBA1C (HPLC)		5.5	%	4.27 - 6.07
--------------	--	-----	---	-------------

INTERPRETATION:

HbA1c %	Degree of Glucose Control
>8%	Action suggested due to high risk of developing long term complications like Retinopathy, Nephropathy, Cardiopathy and Neuropathy
7.1 - 8.0	Fair Control
<7.0	Good Control

- Note:
1. A three monthly monitoring is recommended in diabetics.
 2. Since HbA1c concentration represents the integrated values for blood glucose over the preceding 6 - 10 weeks and is not affected by daily glucose fluctuation, exercise and recent food intake, it is a more useful tool for monitoring diabetics.

**** End of Report ****
IMPORTANT INSTRUCTIONS

CL - Critical Low, CH - Critical High, H - High, L - Low

Test marked with * is not under NABL scope

FINAL REPORT

Bill No.	: AFDHC220000451	Bill Date	: 22-08-2022 10 00
Patient Name	: MR. PIYUSH RAJ	UHID	: AFD000014292
Age / Gender	: 30 Yrs 8 Mth / MALE	Patient Type	: OPD If PHC :
Ref. Consultant	: SELF	Ward / Bed	: /
Sample ID	: AFD22014372	Current Ward / Bed	: /
		Receiving Date & Time	: 22-08-2022 11 18
		Reporting Date & Time	: 22-08-2022 12 59

BIOCHEMISTRY REPORTING

Test (Methodology)	Flag	Result	UOM	Biological Reference Interval
--------------------	------	--------	-----	-------------------------------

Sample Type: Serum

MEDIWHEEL PKG FOR MALE BELOW 40YRS
KFT/RFT- KIDNEY/RENAL PANEL 1

BLOOD UREA <small>Urease-GLDH Kinetic</small>		29	mg/dL	15 - 45
CREATININE-SERUM <small>(Modified Jaffe s Kinetic)</small>		1.0	mg/dL	0.9 - 1.3
SODIUM-SERUM <small>(Indirect Ion-Selective Electrode)</small>		143	m.mol/L	135 - 145
POTASSIUM-SERUM <small>(Indirect Ion-Selective Electrode)</small>		4.2	m.mol/L	3.5 - 5.1
CHLORIDE-SERUM <small>(Indirect Ion-Selective Electrode)</small>		104	m.mol/L	98 - 107

**** End of Report ****
IMPORTANT INSTRUCTIONS

CL - Critical Low, CH - Critical High, H - High, L - Low

Test marked with * is not under NABL scope.


DR. RICHA KAUSHIK MISHRA

MBBS, DNB

CONSULTANT

FINAL REPORT

Bill No. :	AFBCB220002657	Bill Date :	22-08-2022 11:59
Patient Name :	MR. PIYUSH RAJ	UHID :	AFD000014292
Age / Gender :	30 Yrs 8 Mth / MALE	Patient Type :	IF PHC :
Ref. Consultant :	SELF	Ward / Bed :	/
Sample ID :	AFB22266361	Current Ward / Bed :	/
		Receiving Date & Time :	22-08-2022 14:44
		Reporting Date & Time :	22-08-2022 16:53

SEROLOGY REPORTING

Test (Methodology)	Flag	Result	UOM	Biological Reference Interval
--------------------	------	--------	-----	-------------------------------

Sample Type: Serum

***THYROID PROFILE (FT3+FT4+TSH)**

FREE-TRI IODO THYRONINE (FT3) (ECLIA)		3.00	pg/mL	2.0-4.4
FREE -THYROXINE (FT4) (ECLIA)		1.18	ng/dL	0.9-1.7
THYROID STIMULATING HORMONE (TSH) (ECLIA)		1.29	mIU/L	0.27-4.20

**** End of Report ****
IMPORTANT INSTRUCTIONS

 CL - Critical Low, CH - Critical High, H - High, L - Low
 Test marked with * is not under NABL scope.


DR. UMA R
 MD, PATHOLOGY
 Sr. Consultant & Head of the Deptt.

FINAL REPORT

Bill No. :	AFDHC220000451	Bill Date :	22-08-2022 10:00
Patient Name :	MR. PIYUSH RAJ	UHID :	AFD000014292
Age / Gender :	30 Yrs 8 Mth / MALE	Patient Type :	OPD If PHC :
Ref. Consultant :	SELF	Ward / Bed :	/
Sample ID :	AFD22014401	Current Ward / Bed :	/
		Receiving Date & Time :	22-08-2022 14:39
		Reporting Date & Time :	22-08-2022 15:38

BIOCHEMISTRY REPORTING

Test (Methodology)	Flag	Result	UOM	Biological Reference Interval
--------------------	------	--------	-----	-------------------------------

Sample Type: Plasma, Serum

MEDIWHEEL PKG FOR MALE BELOW 40YRS

CHOLESTROL-TOTAL (CHO-P00)		108	mg/dL	0 - 160
HDL CHOLESTROL Enzymatic Inhibition	L	39	mg/dL	>40
CHOLESTROL-LDL DIRECT Enzymatic Selective Protection		66	mg/dL	0 - 100
S.TRYGLYCERIDES (GPO - P00)		55	mg/dL	0 - 160
NON-HDL CHOLESTROL		69.0	mg/dL	0 - 125
TOTAL CHOLESTROL / HDL CHOLESTROL		2.8		½Average Risk <3.3 Average Risk 3.3-4.4 2 Times Average Risk 4.5-7.1 3 Times Average Risk 7.2-11.0
LDL CHOLESTROL / HDL CHOLESTROL		1.7		½Average Risk <1.0 Average Risk 1.0-3.6 2 Times Average Risk 3.7-6.3 3 Times Average Risk 6.4-8.0
CHOLESTROL-VLDL	L	9	mg/dL	10 - 35

Comments:

- Disorders of Lipid metabolism play a major role in atherosclerosis and coronary heart disease.
- There is an established relationship between increased total cholesterol & LDL cholesterol and myocardial infarction.
- HDL cholesterol level is inversely related to the incidence of coronary artery disease.
- Major risk factors which adversely affect the lipid levels are:
 - Cigarette smoking.
 - Hypertension.
 - Family history of premature coronary heart disease.
 - Pre-existing coronary heart disease.

LIVER FUNCTION TESTS (LFT)

BILIRUBIN-TOTAL (DPO)		0.59	mg/dL	0.2 - 1.0
BILIRUBIN-DIRECT (DPO)		0.13	mg/dL	0 - 0.2
BILIRUBIN-INDIRECT		0.46	mg/dL	0.2 - 0.8
S.PROTEIN-TOTAL (Biuret)		7.2	g/dL	6 - 8.1
ALBUMIN-SERUM (Dye Binding-Bromocresol Green)		4.2	g/dL	
S.GLOBULIN		3.0	g/dL	2.8-3.8
A/G RATIO	L	1.40		1.5 - 2.5
ALKALINE PHOSPHATASE (IFCC AMP BUFFER)	L	45.4	IU/L	53 - 128
ASPARTATE AMINO TRANSFERASE (IFCC)		25.5	IU/L	10 - 42
ALANINE AMINO TRANSFERASE (IFCC)		31.1	IU/L	10 - 40
GAMMA-GLUTAMYLTRANSFERASE (IFCC)		13.0	IU/L	11 - 50
LACTATE DEHYDROGENASE (IFCC; L-P)		205.8	IU/L	0 - 248

**** End of Report ****
IMPORTANT INSTRUCTIONS





Name Mu. Piyush Raj Age 30/M Date 22/8/22

	Sphere	Cylinder	Axis	Add.	BCVA
Right (OD)	-	+0.25	90°	-	6/6
Left (OS)	-	+0.25	90°	-	6/6
			PD	63	



P)
AFD000014292
22-08-2022 09:49:44
DR. UPASANA /
OPHTHALMOLOGY

Asian Fidelis Multispeciality Hospital

RPS Savana City, Sector-88, Faridabad, Haryana-121002
Tel: +91-0129-4333000 • E-mail: cem@asianfidelis.com

Blue filter

Routine Checkup

Screen time 9-10 hours

Past / Family History :

History Given By :

Clinical Findings :

BP (mm Hg)
Pulse
RR
Ht/Length
Wt-
Pain Score (1-10)

Any known Allergies

*VA 6/6
6/6
NV 6/6
6/6*

ALS *m* *os*
(N) *(N)*
wpf *OD OS*
O.G.COR.
H.N.R.R.

Provisional Diagnosis :

*glaucoma suspect
↓ evaluation*

C.V.S.

*+0.25 * 90° - 6/6*
*Acc! +0.25 * 55° - 6/6*

DR. UPASANA, MBBS, DOMS, FAEH, Consultant-OPHTHALMOLOGY, Reg. No: MCI 09/35142

Note :
Nature of illness, prognosis, potential side effects of medication used, risk of allergic reaction, need for follow-up & monitoring has been explained to the Patient/attendants in their own language.

WHEN TO OBTAIN URGENT CARE : In case high grade fever, recurrent vomiting, profuse diarrhea, severe oral ulcers, skin rash breathlessness, dizziness, loss consciousness, bleeding from any site or new relevant/ alarming symptom

Investigations Advised:

- Di IBE (top).
ATT 22
24.
OP 7003.

(B2) - OCT
(ONH).
(B2) - (RNFL)
CCT.

Plan of Care:

(HFA) later

Treatment Advice:

- 20/20/20 rule / frequent blinking

- ~~Blue~~ glasses (blue filter).

Additional Screening:

Required

(If required, please contact, the dietician)

Not Required

Name of Doctor / Consultant:

[Signature]

Date:

Time:

QRS : 74 ms
QT / QTcBaz : 398 / 407 ms
PR : 130 ms
P : 82 ms
RR / PP : 954 / 952 ms
P / QRS / T : 62 / 58 / 29 degrees

*** Poor data quality, interpretation may be adversely affected
Normal sinus rhythm
Normal ECG

Technician:
Ordering Ph:
Referring Ph:
Attending Ph:



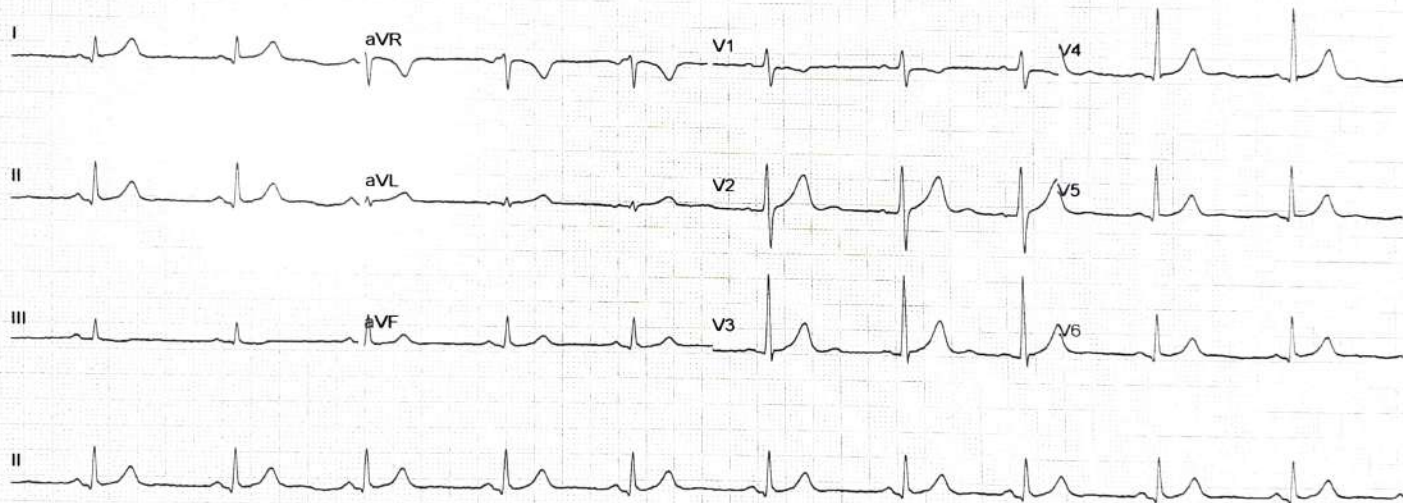

NON INVASIVE CARDIOLOGY

Patient Name	: MR. PIYUSH RAJ	IPD No.	:
Age	: 30 Yrs 8 Mth	UHID	: AFD000014292
Gender	: MALE	Bill No.	: AFDHC220000451
Ref. Doctor	: SELF	Bill Date	: 22-08-2022 10:00:04
Ward	:	Room No.	:
		Procedure Date	: 22-08-2022 11:04:10

ECHOCARDIOGRAPHY & COLOR DOPPLER REPORT

MEASUREMENTS	ABSOLUTE VALUE	NORMAL VALUE
Aortic Root Diameter	2.5 N	2.0-3.7cm < 2.2cm/M2
Aortic Valve Opening		1.5-2.6cm
Left Atrial Dimension	3.9 N	1.9-4.0cm < 2.2cm/M2
RV Dimensions	N	0.7-2.6cm
RV thickness	N	0.3-0.9cm
LV ED Dimension	4.3	3.7-5.6 cm < 3.2cm /M2
LV ES Dimension	3.3	2.2-4.0 cm
IVS thickness	ED - 0.8 ES-1.1	0.6-1.2cm
LVPW Thickness	ED - 0.6 ES-1.0	0.5-1.1cm
IVS/ LVPW Ratio	N	
Mitral Valve	DE-N EF -N	

INDICES OF LV FUNCTION		
EPSS		<9mm
FS%	30%	24-42%
	60%	60+/-6%

NON INVASIVE CARDIOLOGY

Patient Name	: MR. PIYUSH RAJ	IPD No.	:
Age	: 30 Yrs 8 Mth	UHID	: AFD000014292
Gender	: MALE	Bill No.	: AFDHC220000451
Ref. Doctor	: SELF	Bill Date	: 22-08-2022 10:00:04
Ward	:	Room No.	:
		Procedure Date	: 22-08-2022 11:04:10

IMAGING:

2D- imaging in PLAX.SAX and apical views revealed normal left ventricle. Movement of septum, posterior and lateral walls are normal. Global LVEF is 60%. Mitral valve opening is normal. No evidence of mitral valve prolapse is seen. Aortic valve has three cusps and its opening is not restricted. Tricuspid valve leaflets move normally. Pulmonary valve is normal. Interatrial and Interventricular septal are intact. No intracardiac mass or thrombus is seen. No pericardial pathology is observed.

MORPHOLOGICAL DATA

Mitral Valve : AML PML	Normal	Interatrial Septum	Intact
Aortic Valve	Normal	Interventricular Septum	Intact
Tricuspid Valve	Normal	Pulmonary Artery	Normal
Pulmonary Valve	Normal	Aorta	Normal
Right Ventricle	Normal	Right Atrium	Normal
Left Ventricle	Normal	Left Atrium	Normal

DOPPLER STUDY

	m/s	m/s	
MITRAL VELOCITY	E-0.7	A-0.5	MR 1/4
TRICUSPID VELOCITY	2.3 m/s		TR 1/4
AORTIC VELOCITY	1.2 m/s		AR 0/4
PULMONARY VELOCITY	1.0 m/s		PR 0/4
PA Pressure	25+RAP		



NON INVASIVE CARDIOLOGY

Patient Name	: MR. PIYUSH RAJ	IPD No.	:	
Age	: 30 Yrs 8 Mth	UHID	:	AFD000014292
Gender	: MALE	Bill No.	:	AFDHC220000451
Ref. Doctor	: SELF	Bill Date	:	22-08-2022 10:00:04
Ward	:	Room No.	:	
		Procedure Date	:	22-08-2022 11:04:10

COLOUR FLOW MAPPING

Trace mitral regurgitation.

Trace tricuspid regurgitation.

FINAL IMPRESSION

1. No RWMA, LVEF-60%.
2. Normal cardiac chamber dimension.
3. Normal cardiac valves.
4. Normal mitral inflow pattern.
5. No pulmonary artery hypertension.
6. No clot/mass/vegetation/PE

DR. MITHILESH KUMAR
 MD. DNB (Cardiology)
 Consultant Cardiologist



HMC-HN19723

For The perusal of a medical professional only

The content of this report is only an opinion based on images and is therefore subject to inherent technical limitations.

It is not the diagnosis & must be correlated clinically.

NOT FOR MEDICOLEGAL PURPOSES

.....End of Report.....

Prepare By.
 RAJNI.KAPOOR



DEPARTMENT OF RADIO-DIAGNOSIS & IMAGING

Report : XRAY

Patient Name	: MR. PIYUSH RAJ	IPD No.	:	
Age	: 30 Yrs 8 Mth	UHID	:	AFD000014292
Gender	: MALE	Bill No.	:	AFDHC220000451
Ref. Doctor	: SELF	Bill Date	:	22-08-2022 10 00.04
Ward	:	Room No.	:	
		Print Date	:	22-08-2022 15 31 19

CHEST PA VIEW:

Cardiac shadow appears normal.

Both lung fields appear clear.

Both domes of diaphragm and both CP angles are clear.

Both hila appear normal.

Soft tissues and bony cage appear normal.

Please correlate clinically.

.....End of Report.....

Prepare By.
BHANOO


DR. BHANOO CHAUDHARY, MBBS, MD
CONSULTANT

Note : The information in this report is based on interpretation of images. This report is not the diagnosis and should be correlated with clinical details and other investigation.

DEPARTMENT OF RADIO-DIAGNOSIS & IMAGING

Report : ULTRASOUND

Patient Name	: MR. PIYUSH RAJ	IPD No.	:
Age	: 30 Yrs 8 Mth	UHID	: AFD000014292
Gender	: MALE	Bill No.	: AFDHC220000451
Ref. Doctor	: SELF	Bill Date	: 22-08-2022 10 00 04
Ward	:	Room No.	:
		Print Date	: 22-08-2022 11 38 42

USG WHOLE ABDOMEN

FINDINGS:

- Liver is normal in size (longitudinal span 13.0 cm) and shows mild fatty infiltration. No evidence of any focal lesion is seen. No dilated intrahepatic biliary radicles are seen. Common duct and portal vein are normal in course and caliber.
- The gall bladder is well distended with normal wall thickness. No intraluminal calculi focal lesion seen. No pericholecystic pathology seen.
- Visualized Pancreas is normal in size and parenchymal echogenicity. Rest of the pancreas and retroperitoneal structures are obscured by overlying bowel gas shadows.
- Spleen is normal in size and echo pattern with no focal lesion.
- Both the kidneys are normal in size, shape and position. No evidence of any hydronephrosis is noted on either side. Normal corticomedullary differentiation is maintained bilaterally. The cortical thickness is within normal limits. The right kidney measures 9.0 x 4.0 cm. The left kidney measures 9.6 x 3.9 cm. No focal lesion/calculus noted in either kidney.
- The Urinary Bladder is well distended.
- Prostate is normal in size (21 cc), shape and echotexture.
- No ascites/retroperitoneal lymphadenopathy/pleural effusion.

IMPRESSION:

- **Grade I fatty liver changes.**

Please correlate clinically.

.....End of Report.....

Prepare By:
BHANOO


DR. BHANOO CHAUDHARY, MBBS, MD
CONSULTANT

Note : The information in this report is based on interpretation of images. This report is not the diagnosis and should be correlated with clinical details and other investigation.