

Patient Name: RAGINI KHOT GOSWAMI

Date and Time: 28th May 22 8:31 AM

Patient ID: 2214821293

Age **42 11 20**
years months days

Gender **Female**

Heart Rate **53bpm**

Patient Vitals

BP: NA

Weight: NA

Height: NA

Pulse: NA

Spo2: NA

Resp: NA

Others: _____

Measurements

QSRD: 86ms

QT: 454ms

QTc: 426ms

PR: 150ms

P-R-T: 49° 76° 72°



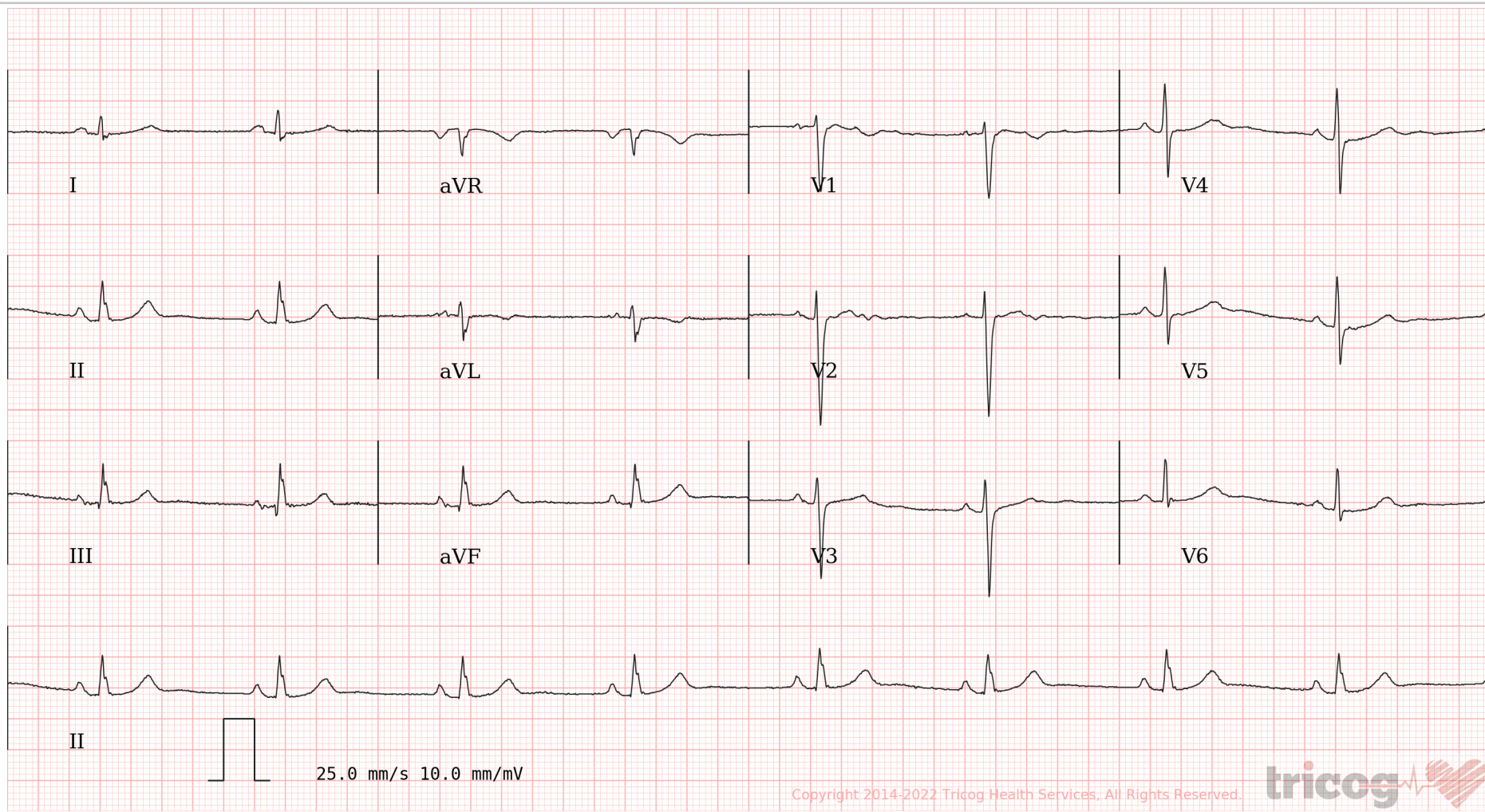

Copyright 2014-2022 Tricog Health Services, All Rights Reserved.



ECG Within Normal Limits: Sinus Bradycardia. Please correlate clinically.

REPORTED BY

Dr. Ajita Bhosale
M.B.B.S./P.G.D.C.C (DIP. Cardiology)
2013062200